



Integumentary system tract pathology

Francisco A. Uzal

California Animal Health and Food Safety Laboratory System,
San Bernardino Branch, UC Davis

Photographic credits

Noah's Arkives

Matt Sheley

Claudio Lecoq

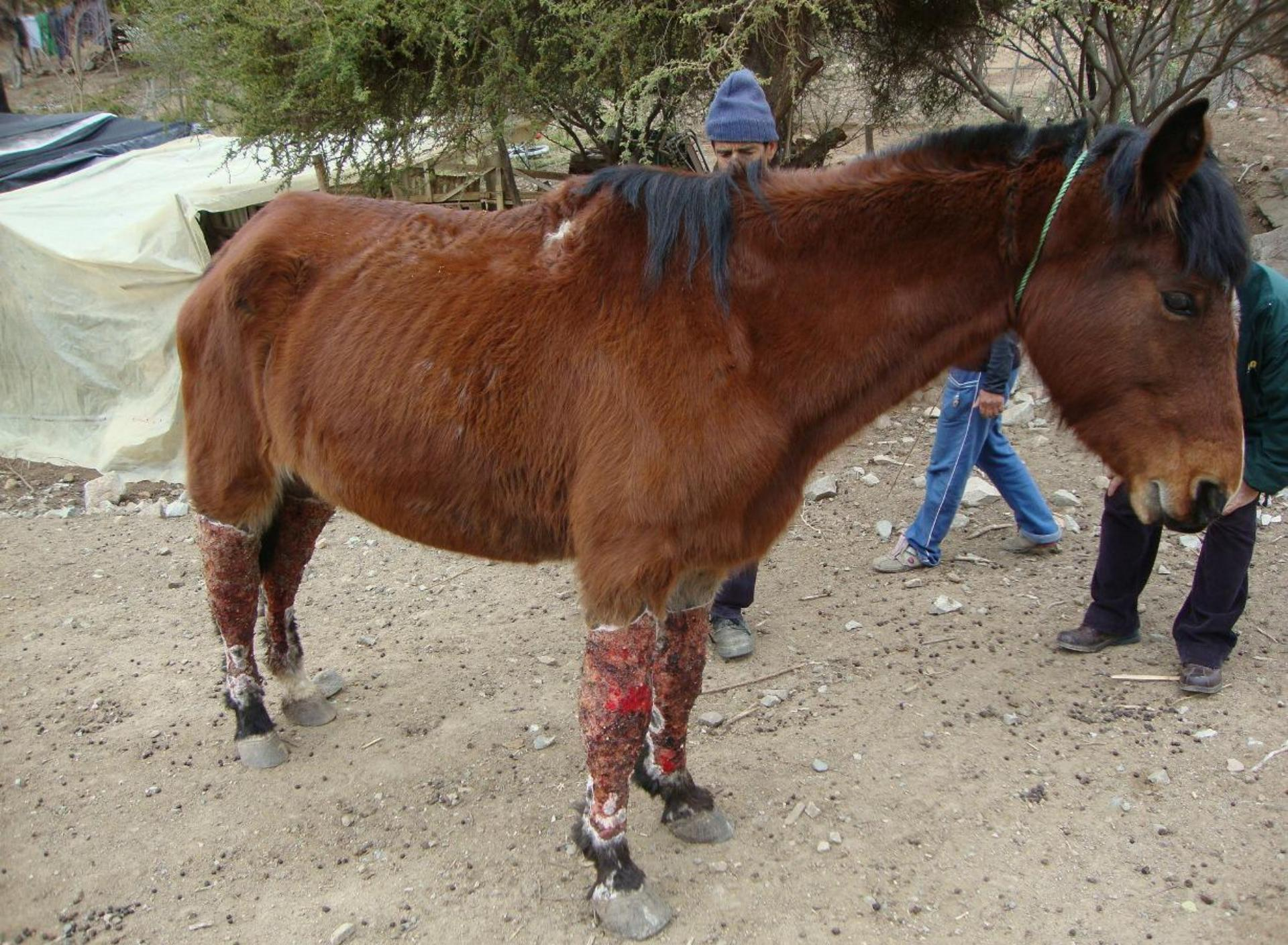

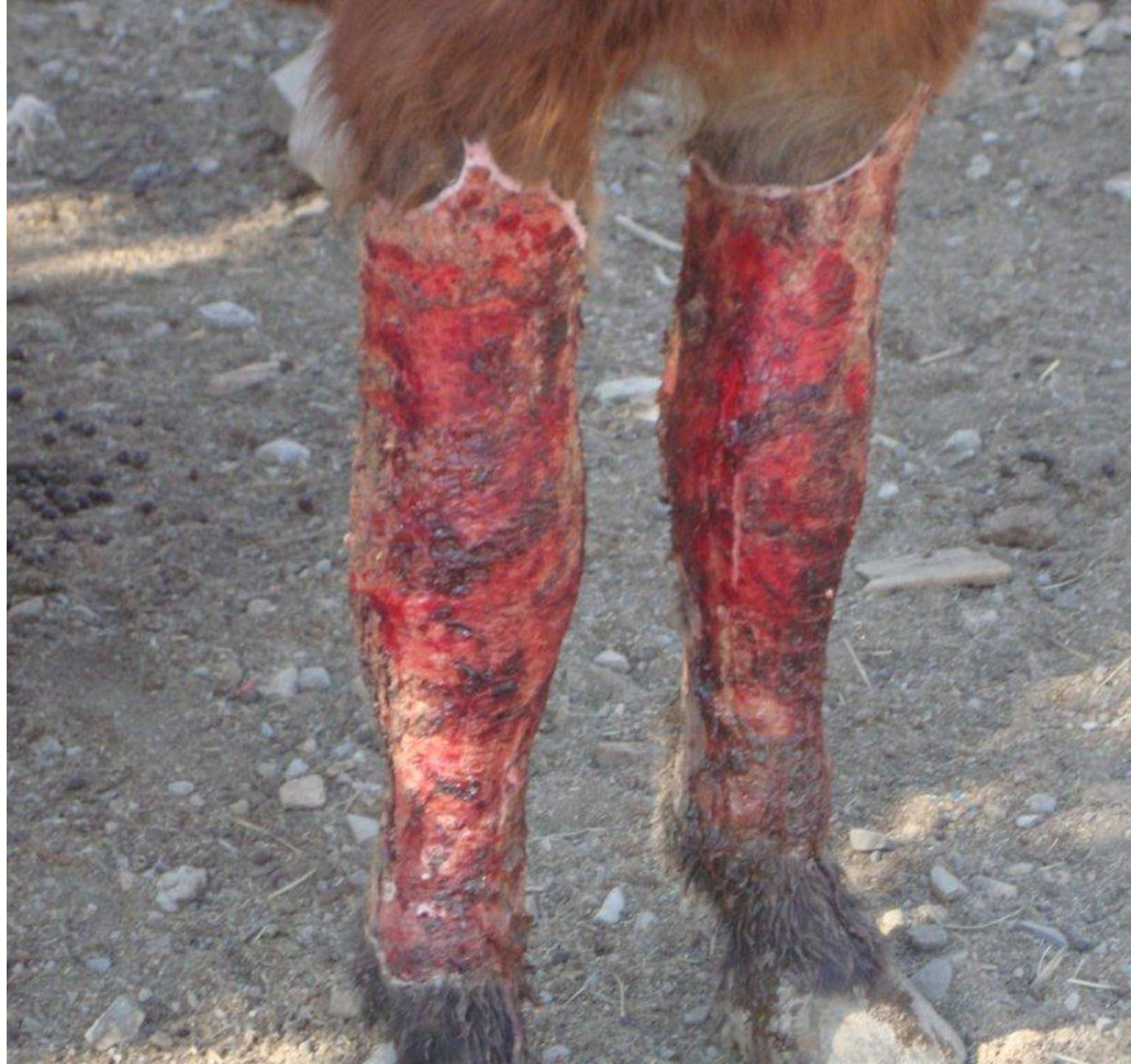

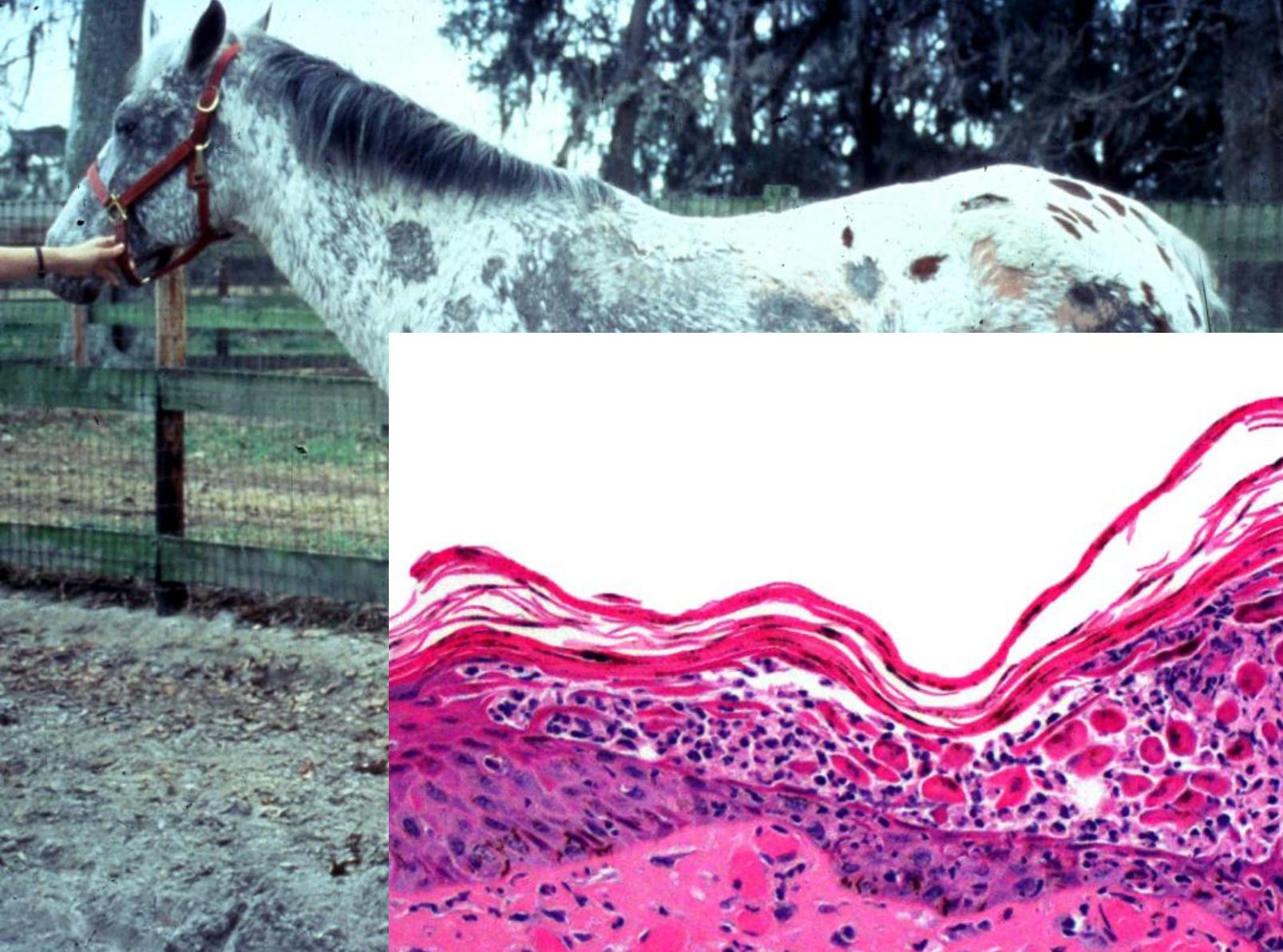

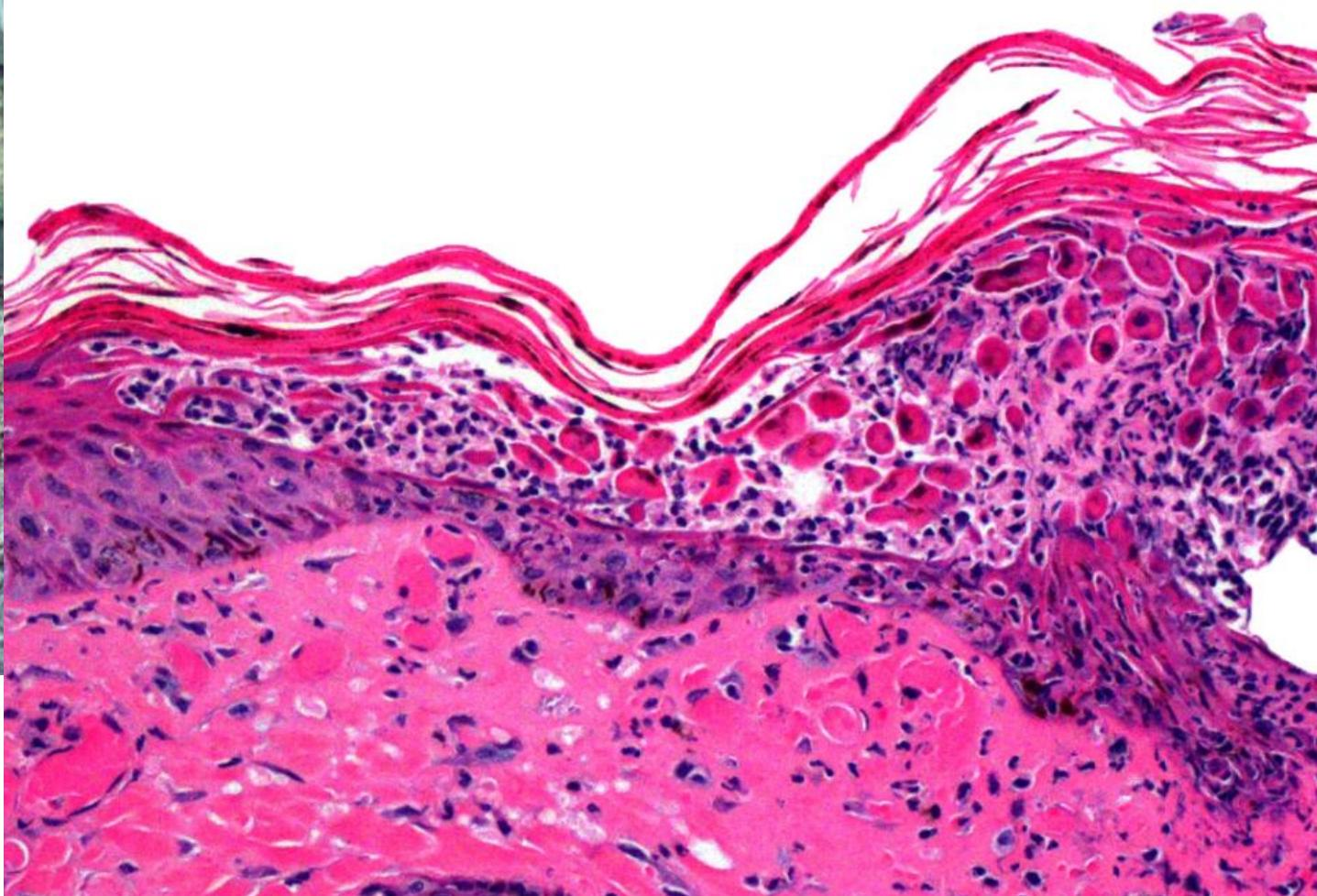

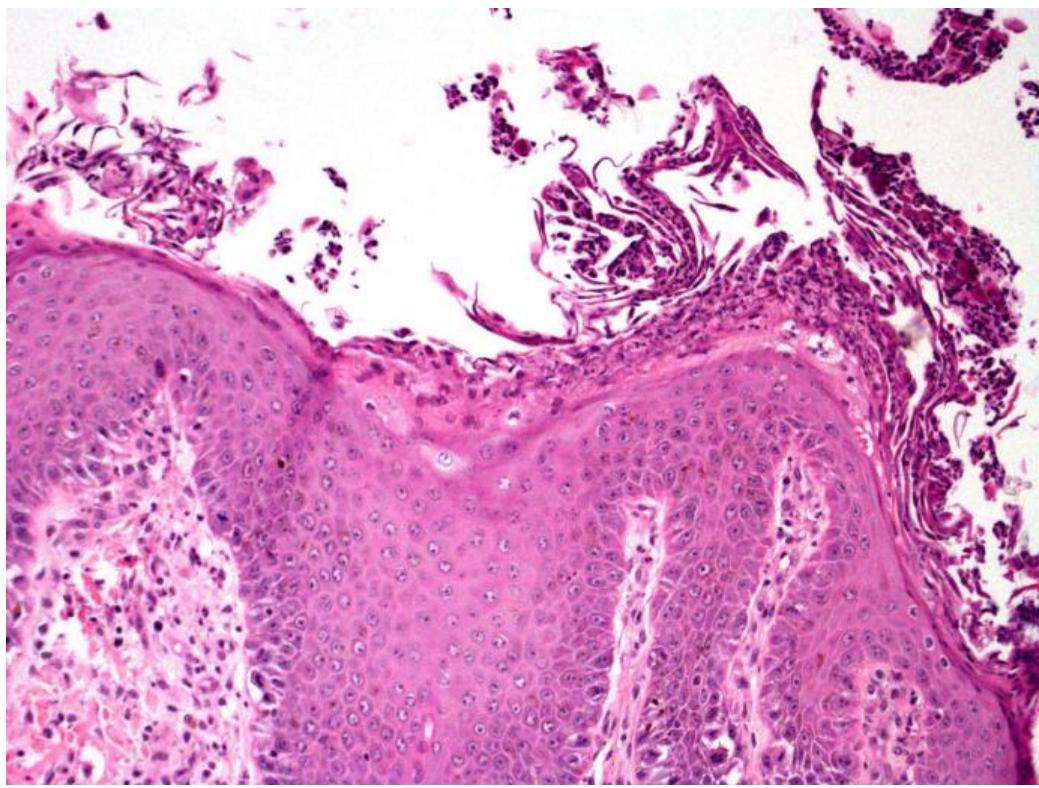

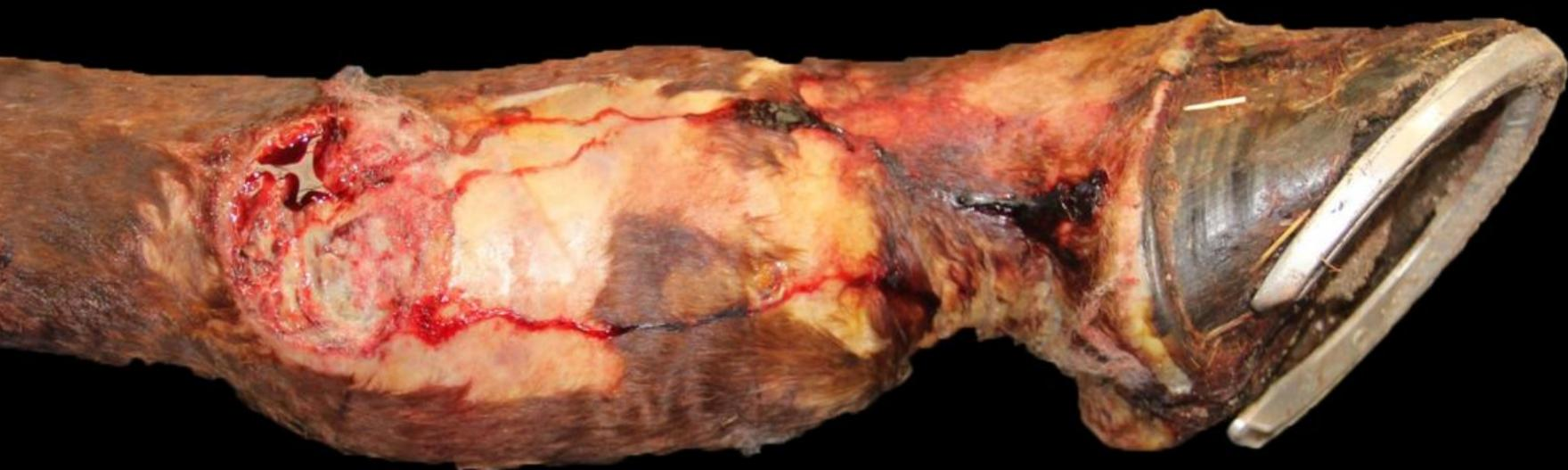

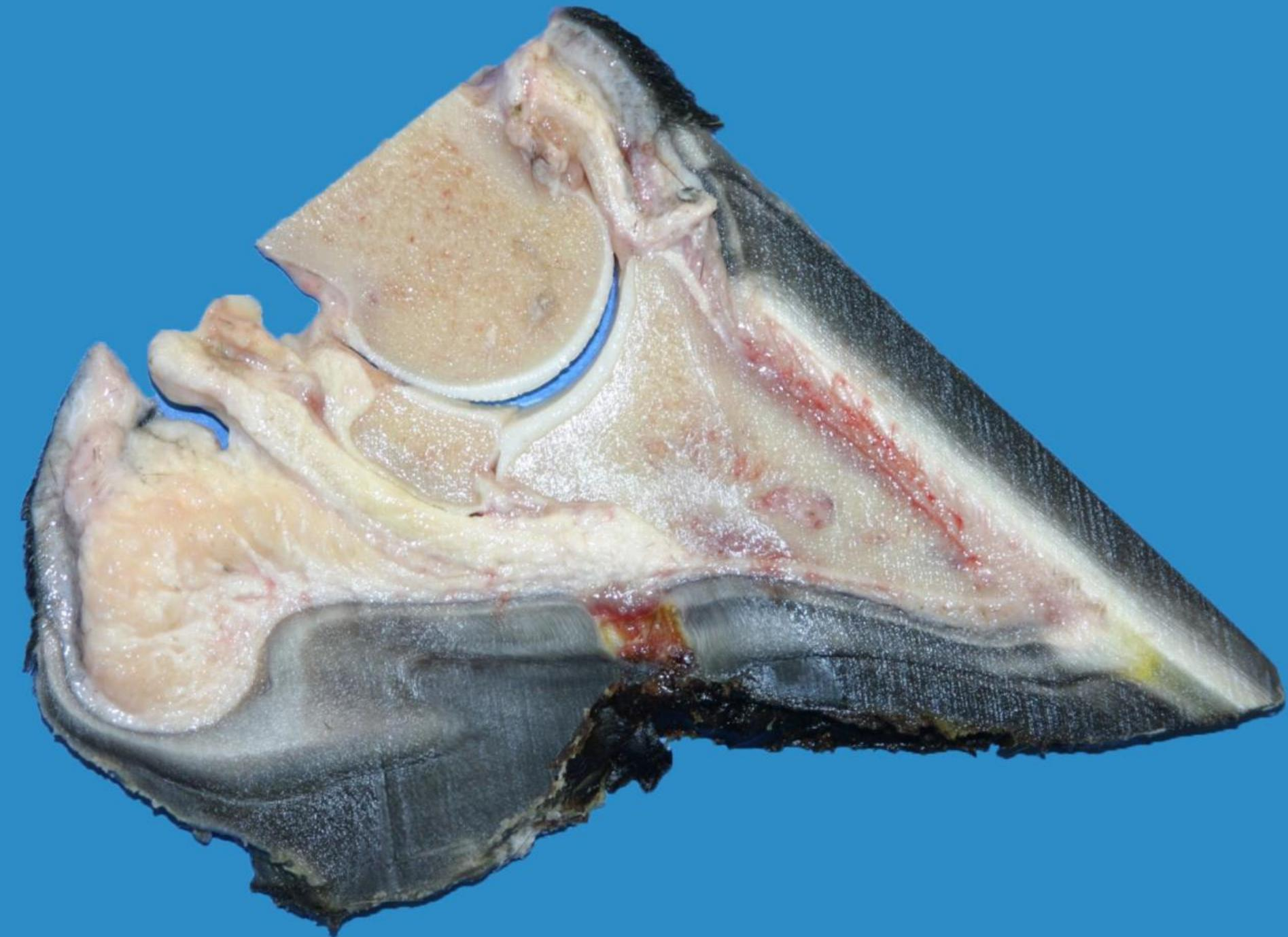

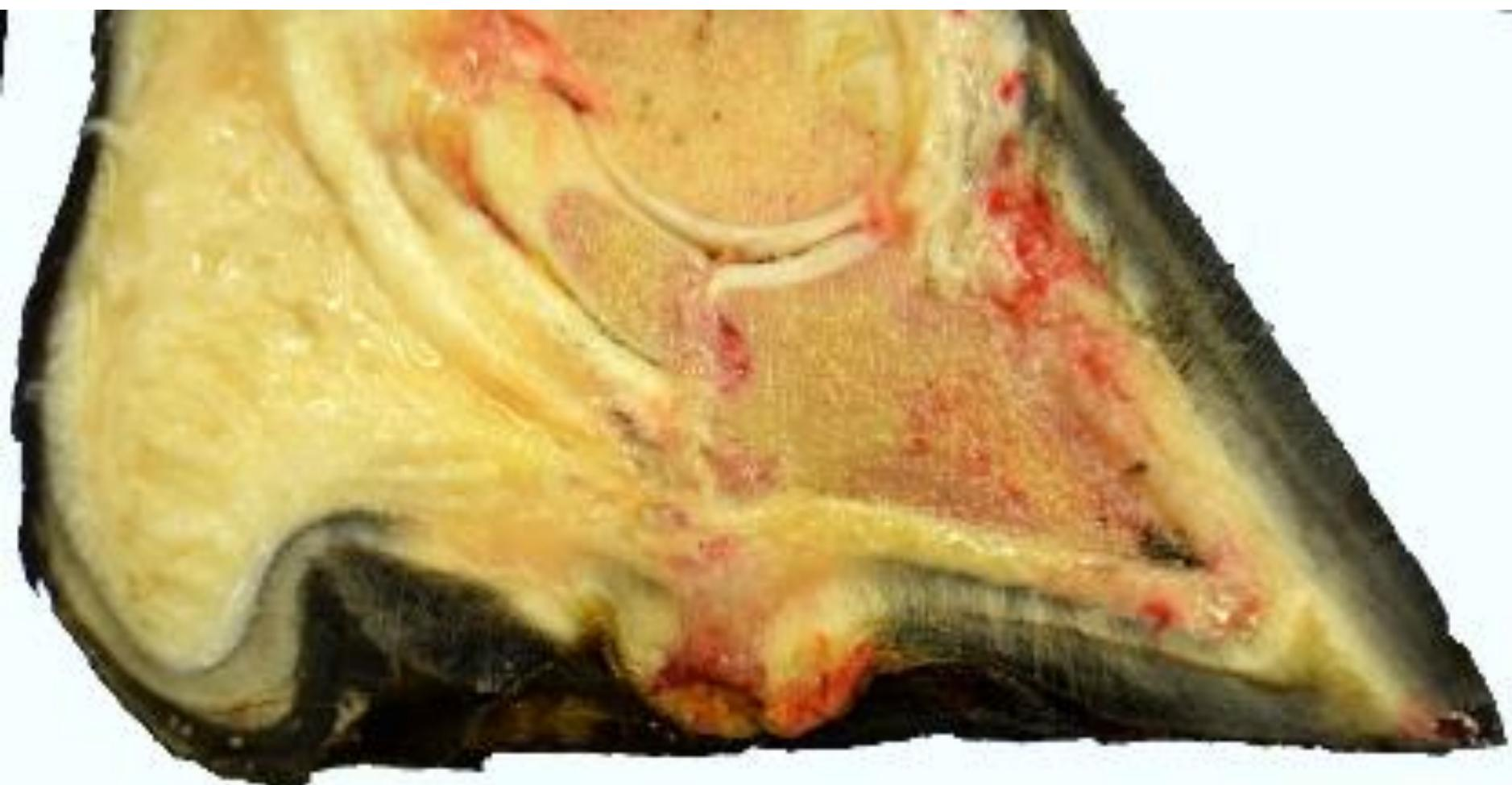

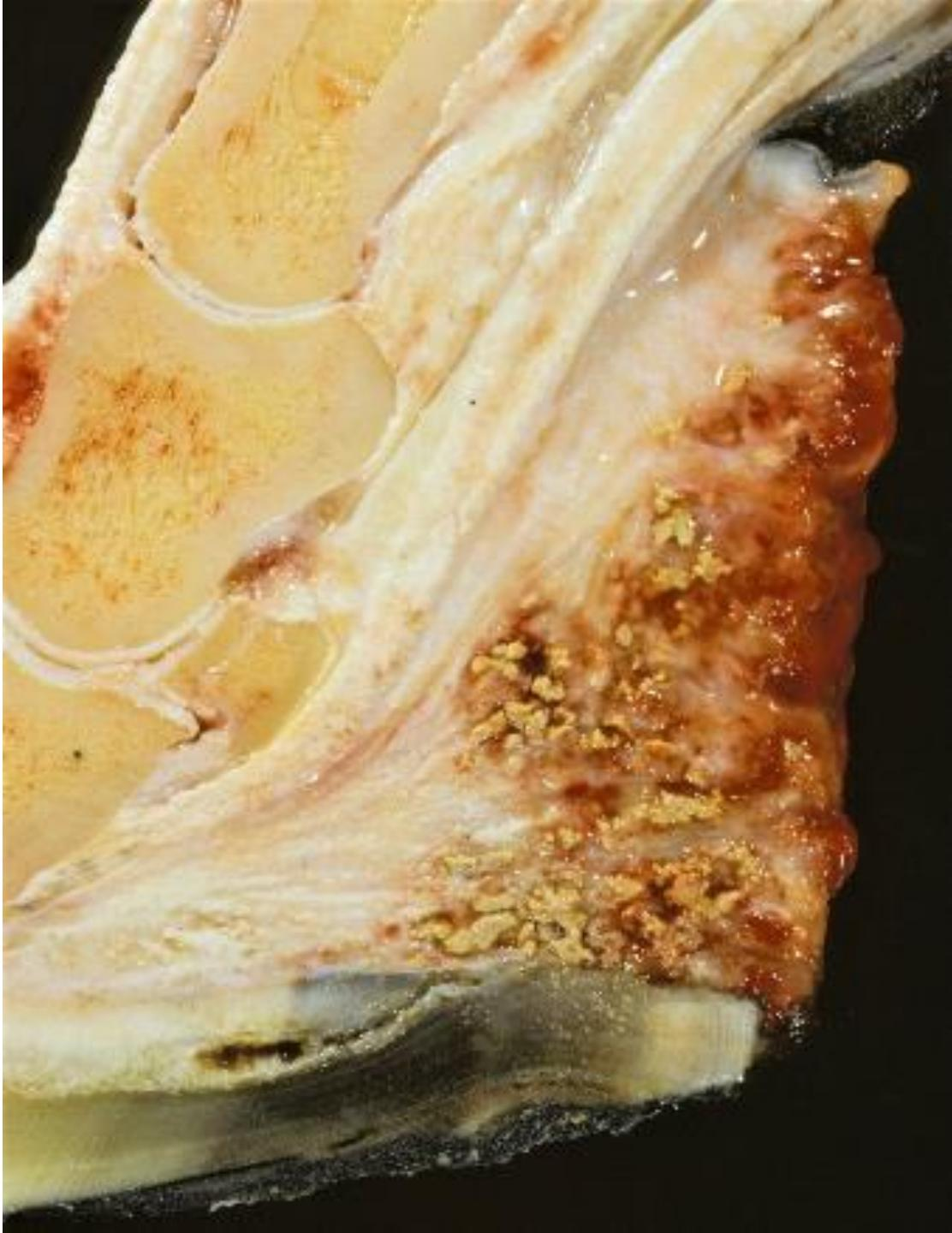

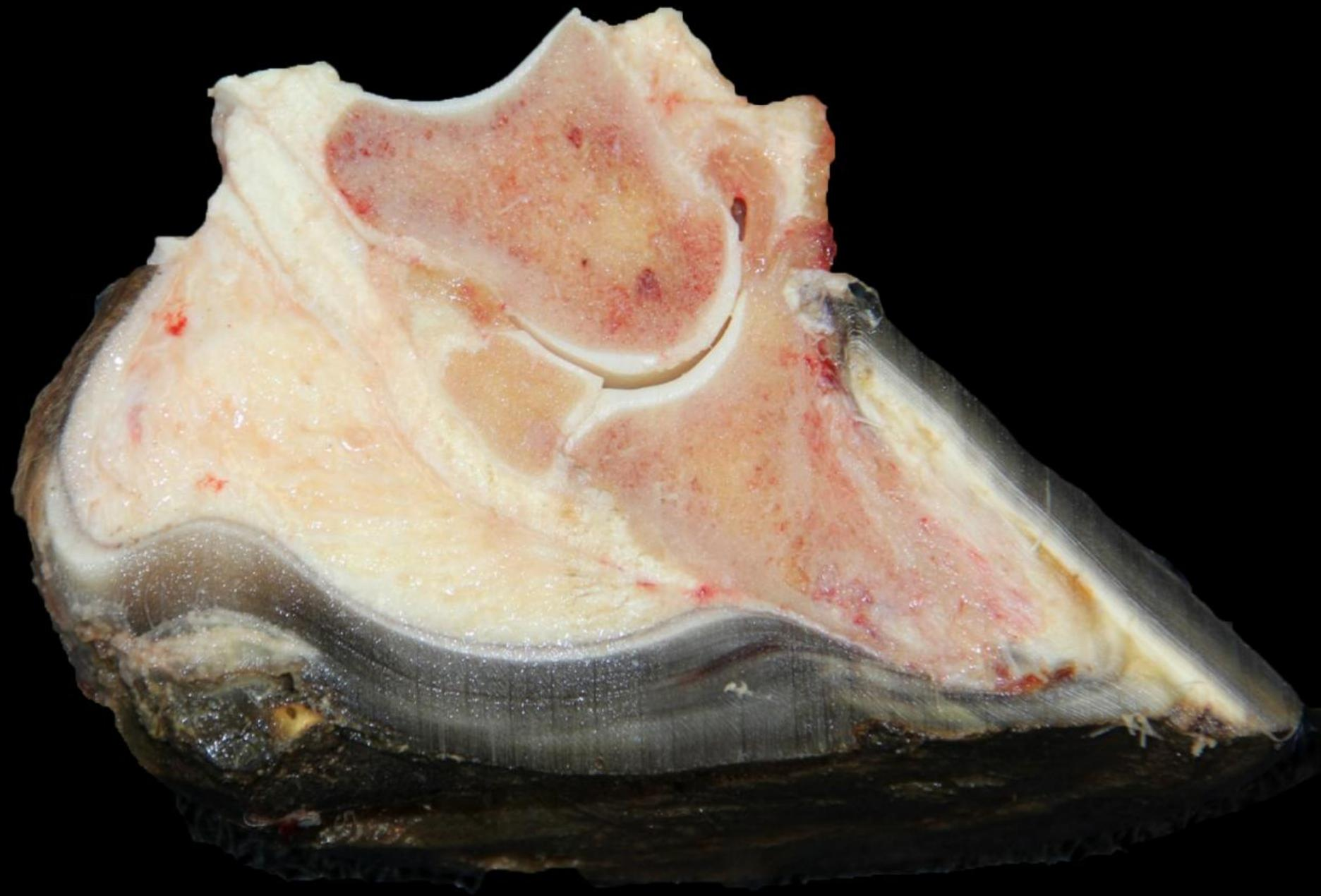

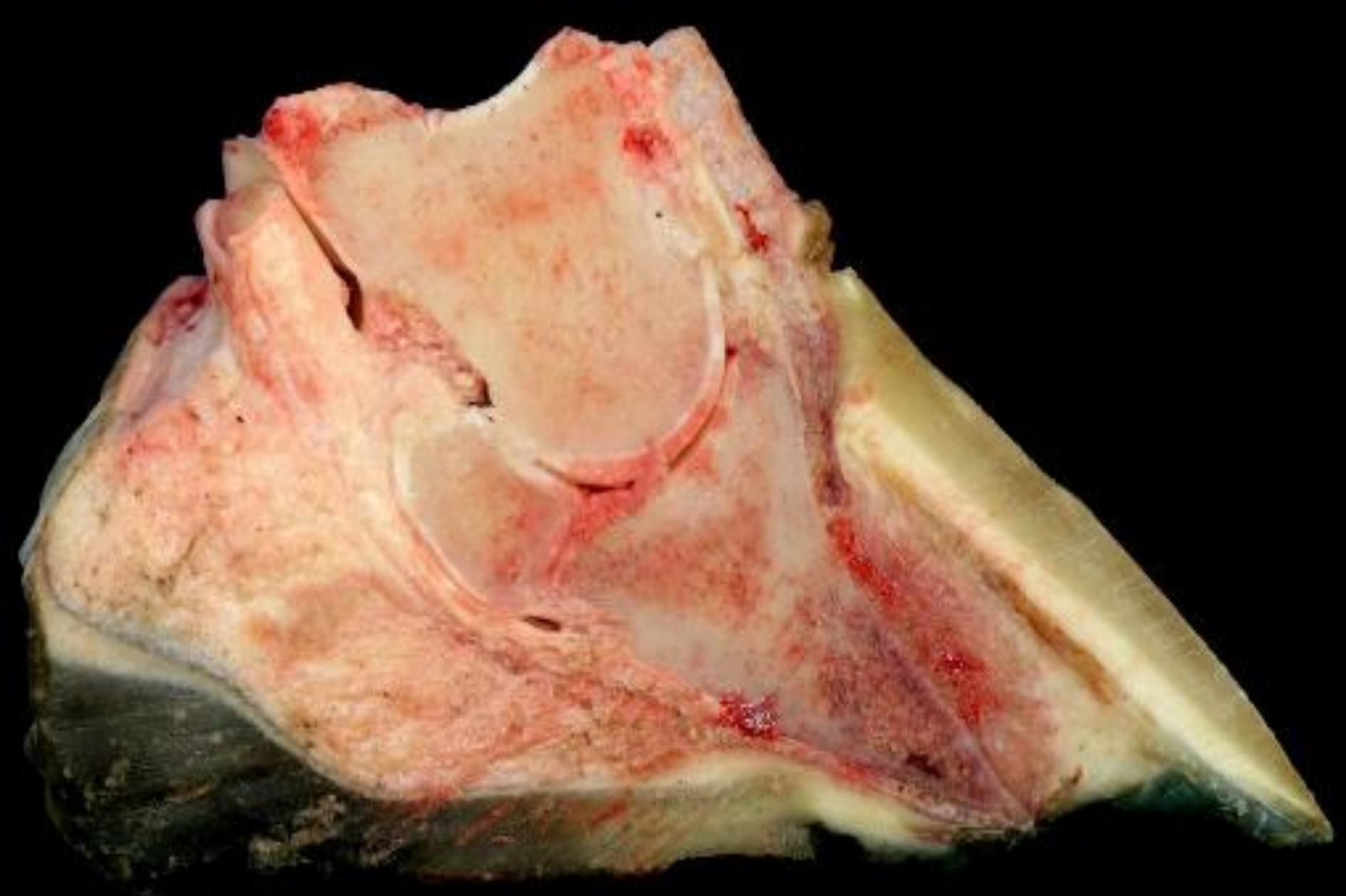

1 CM

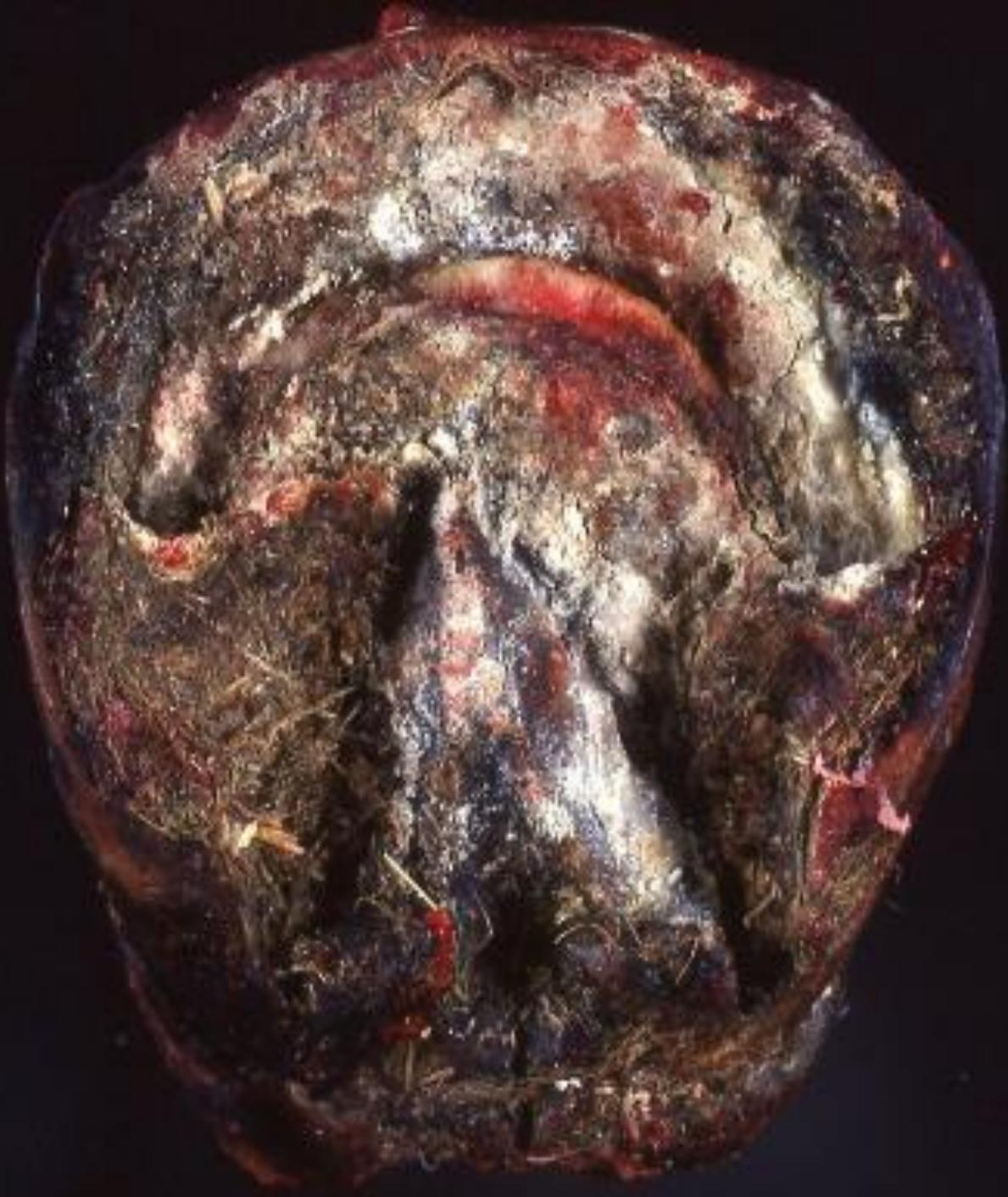

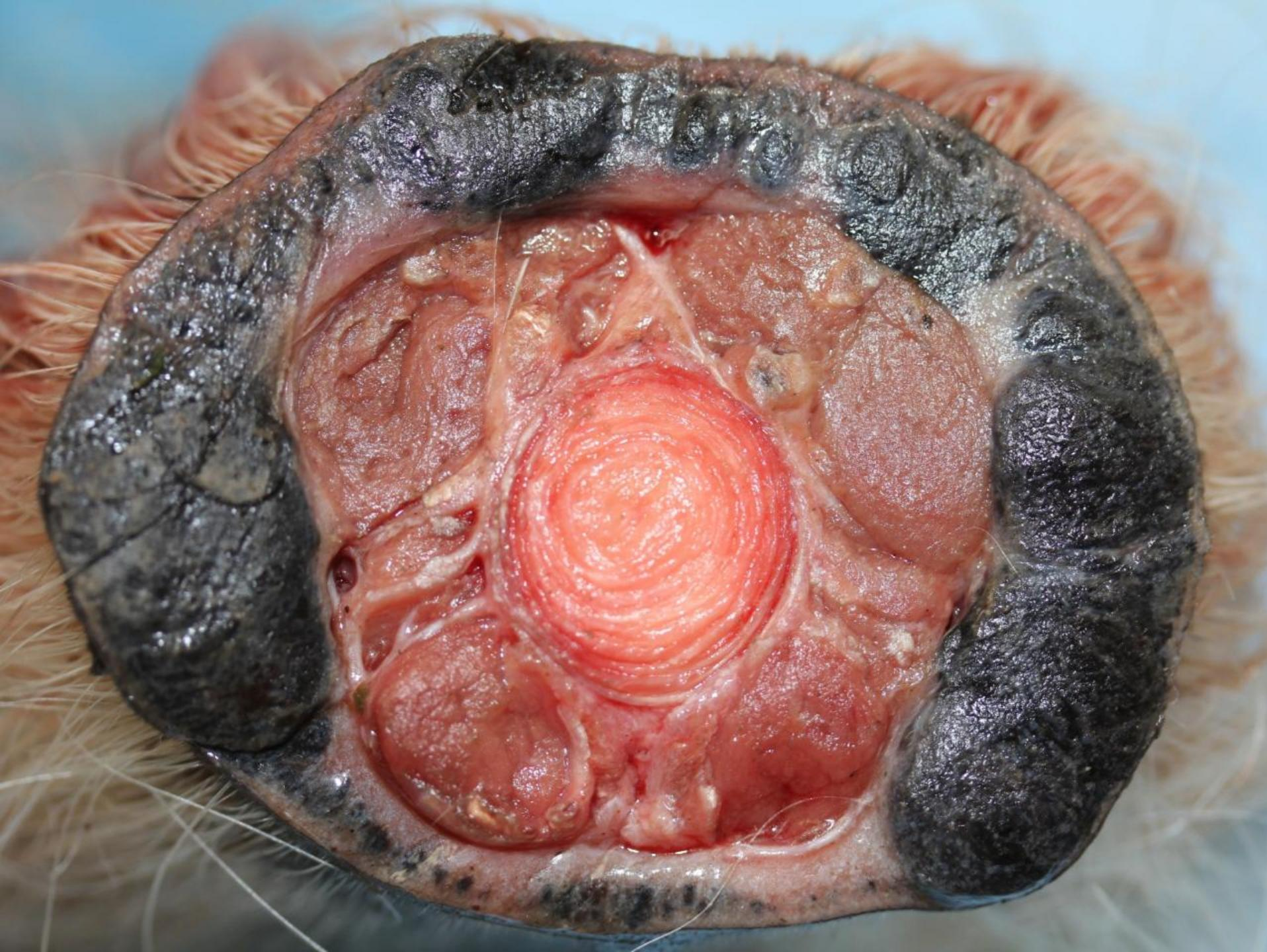

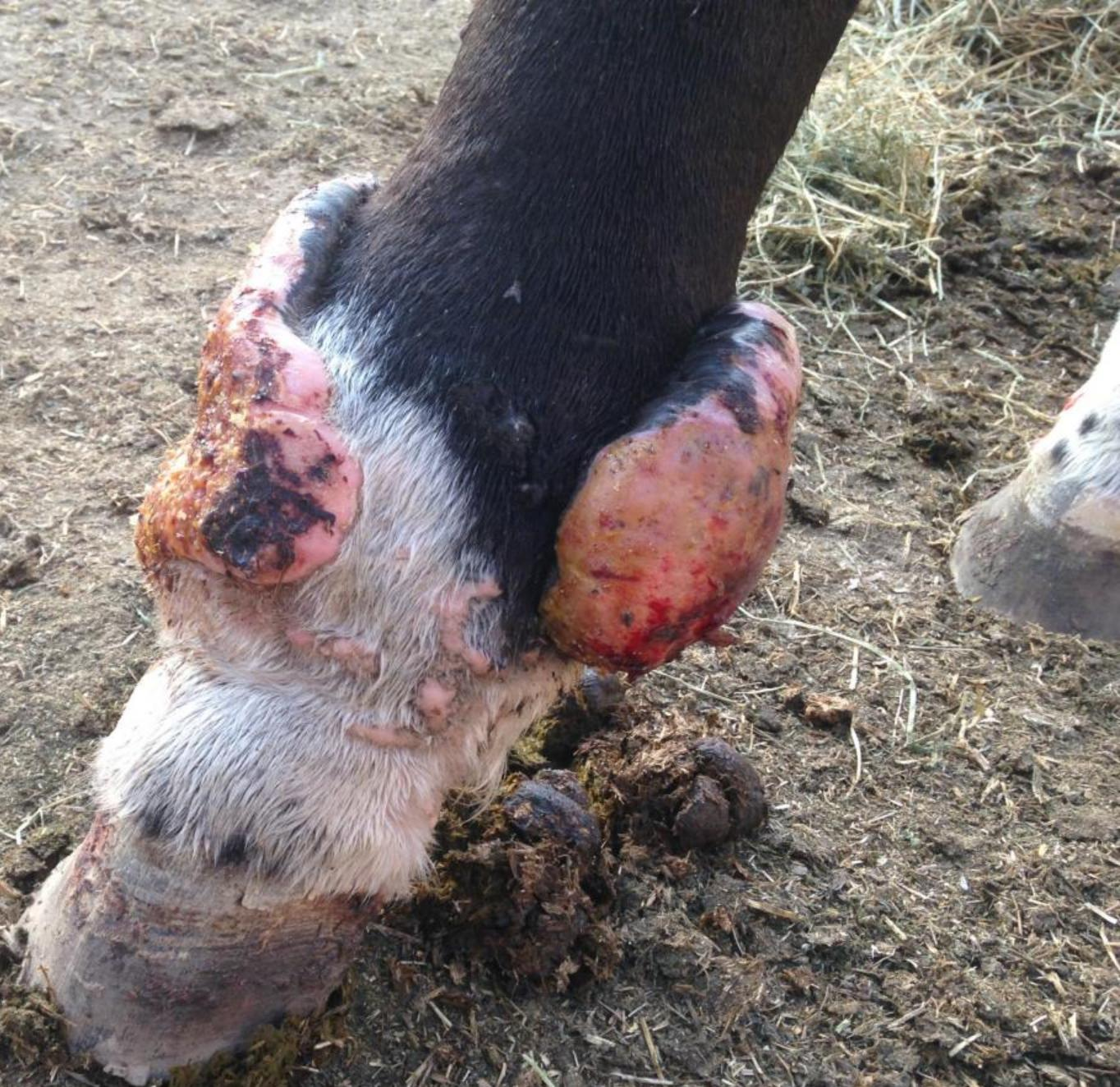

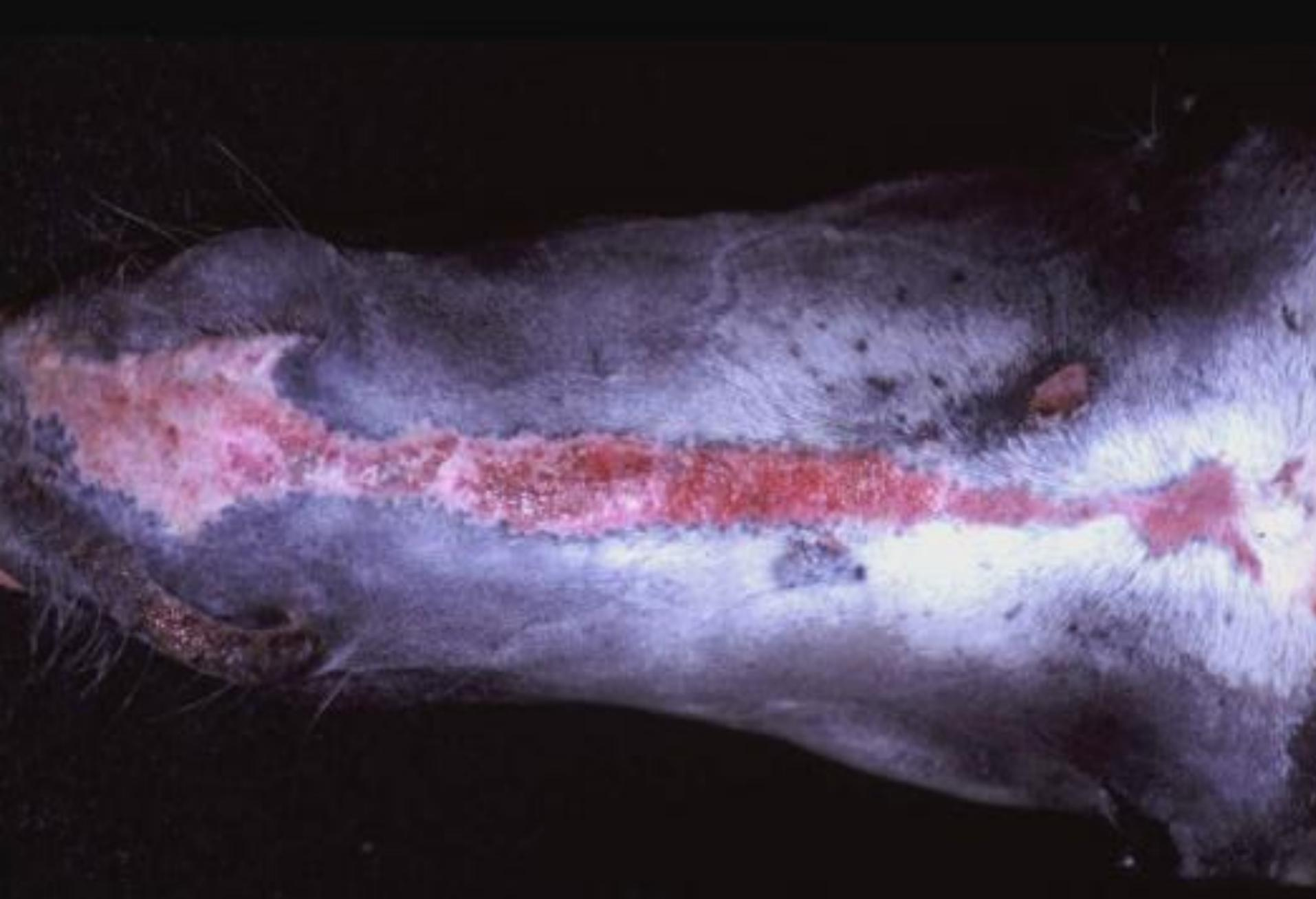

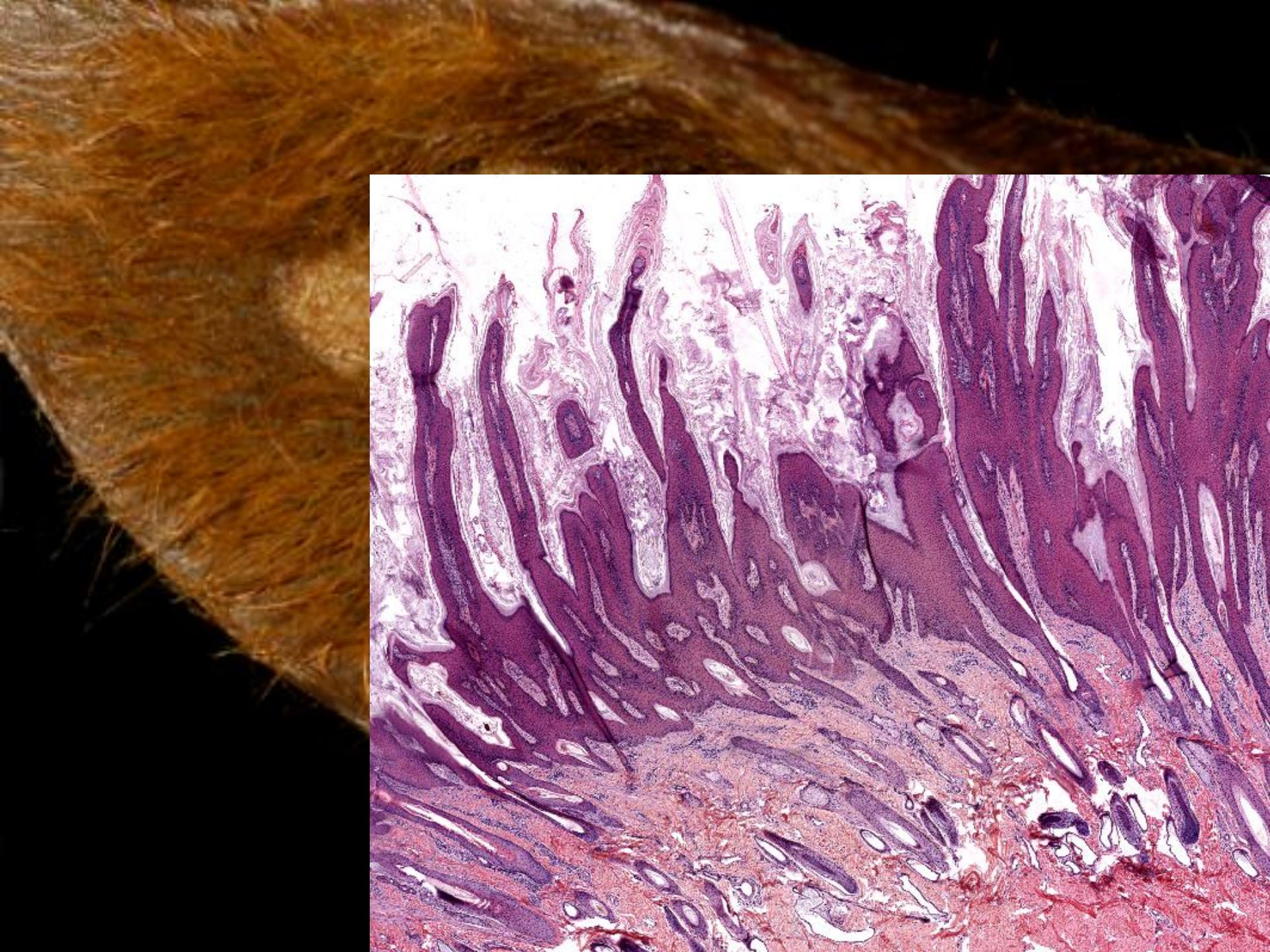

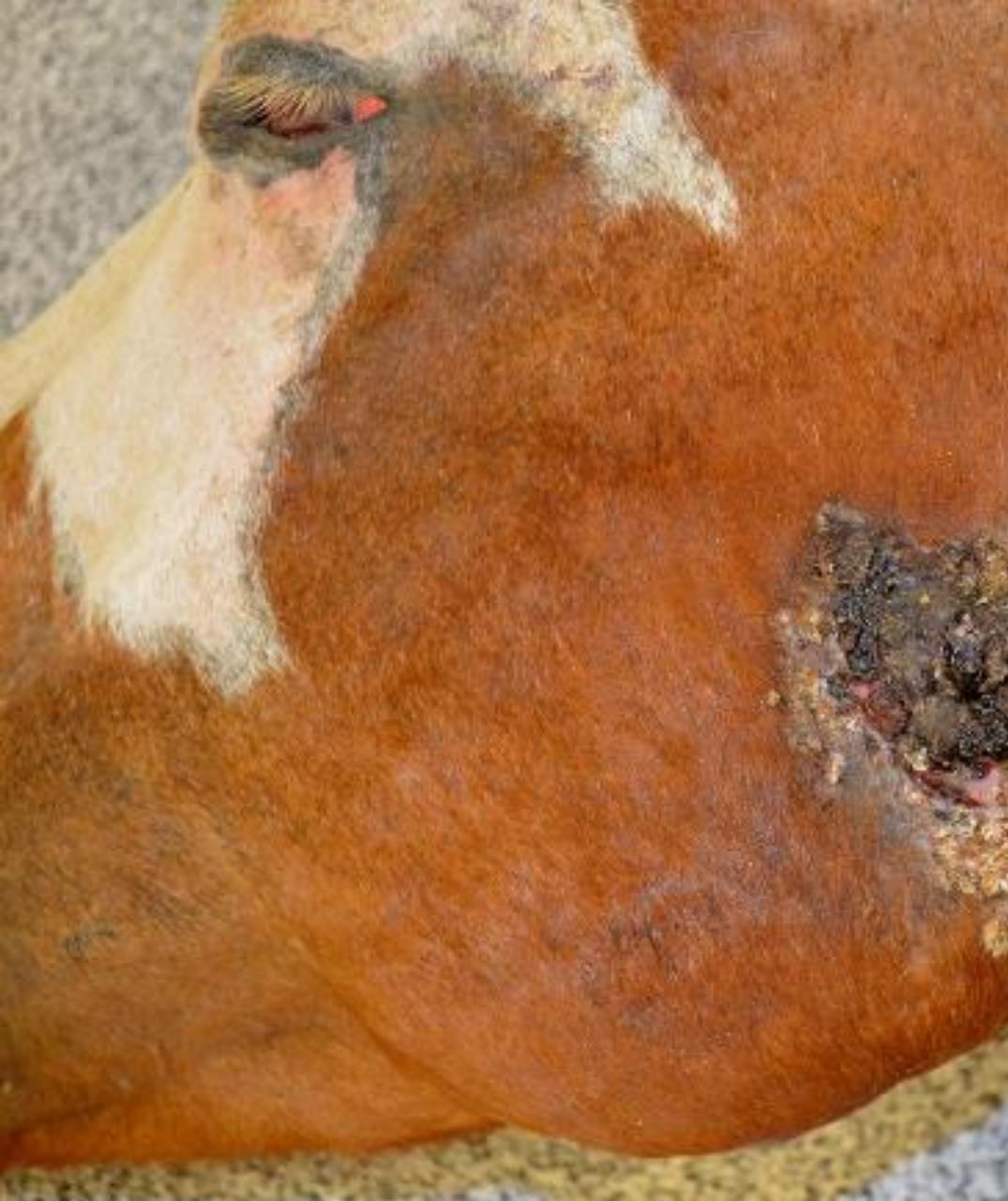

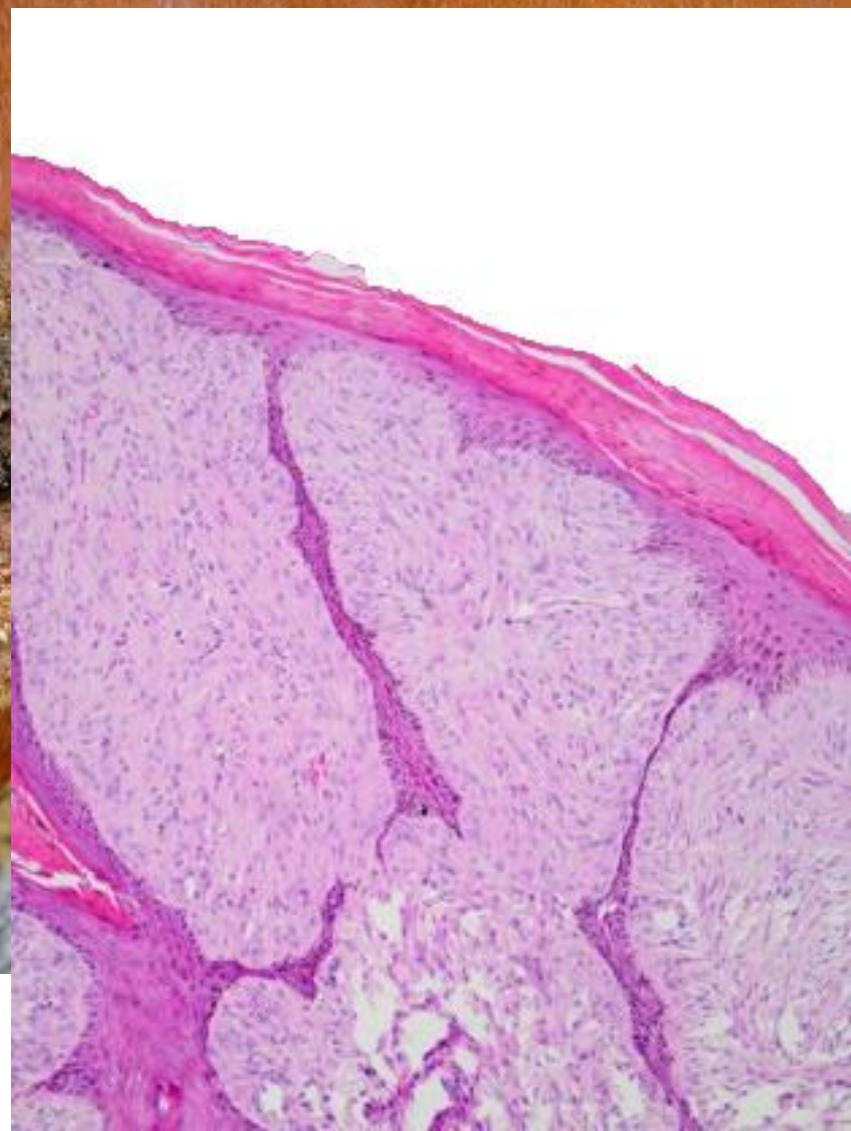

SITE DISTRIBUTION OF SARCOIDS IN HORSES

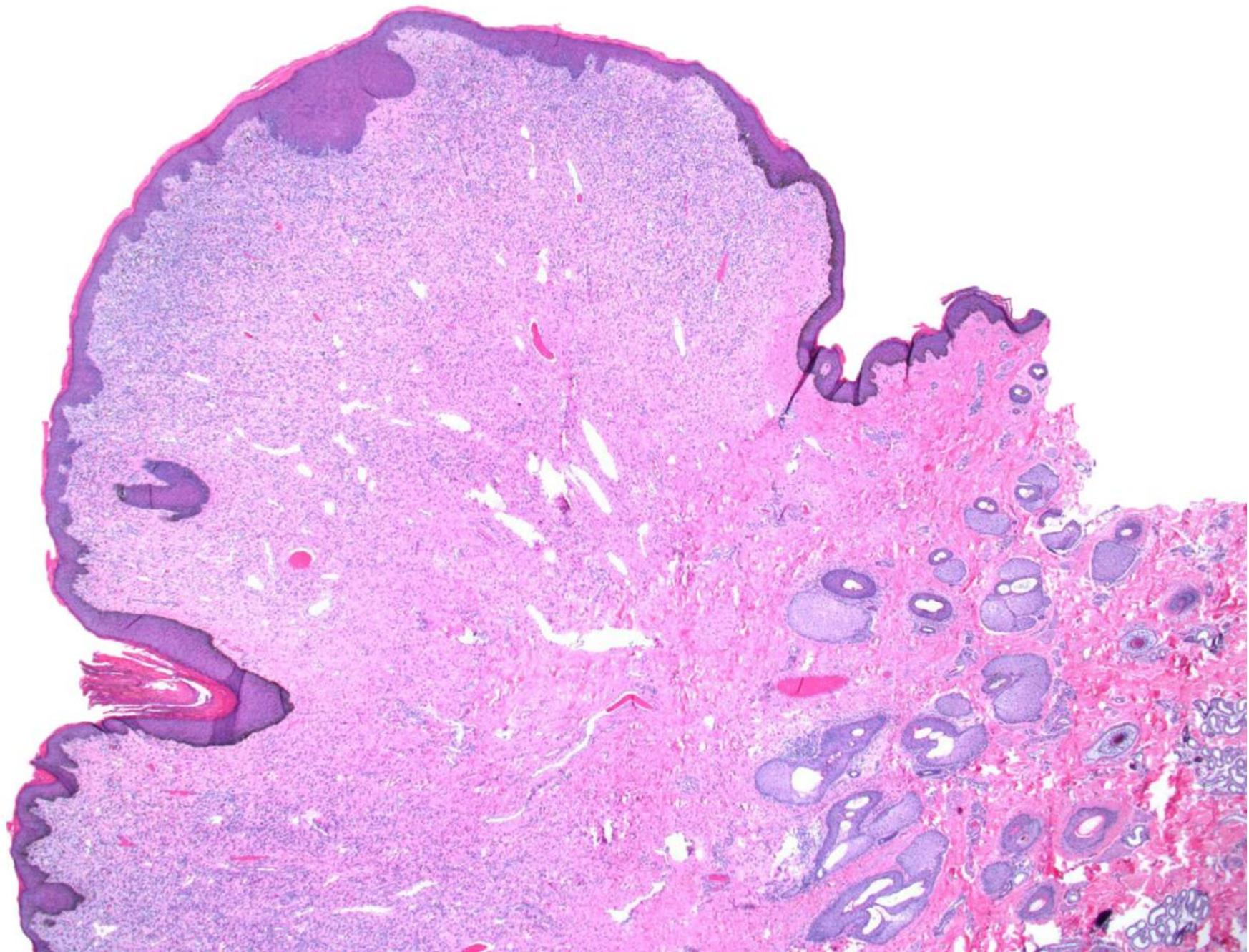

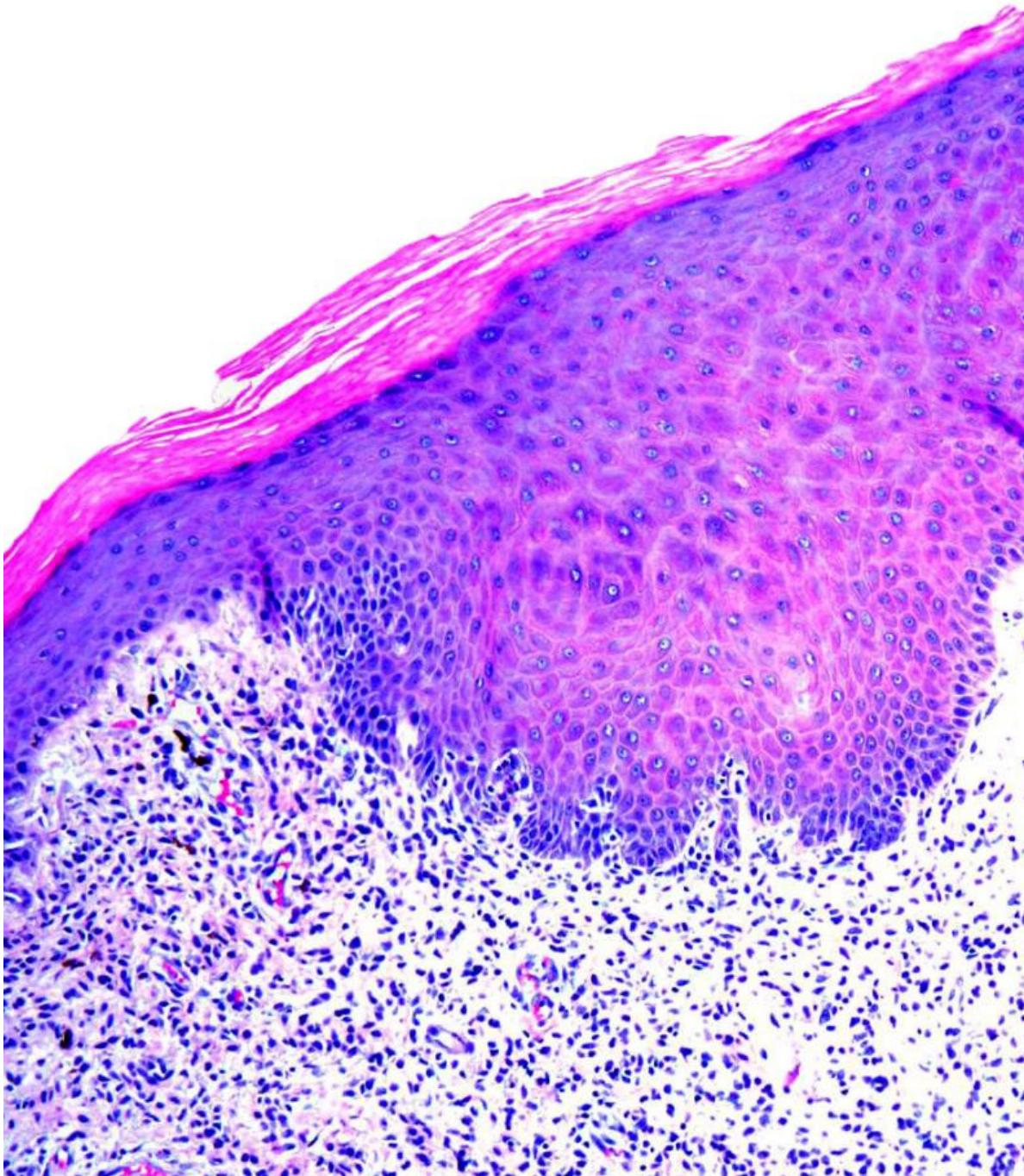

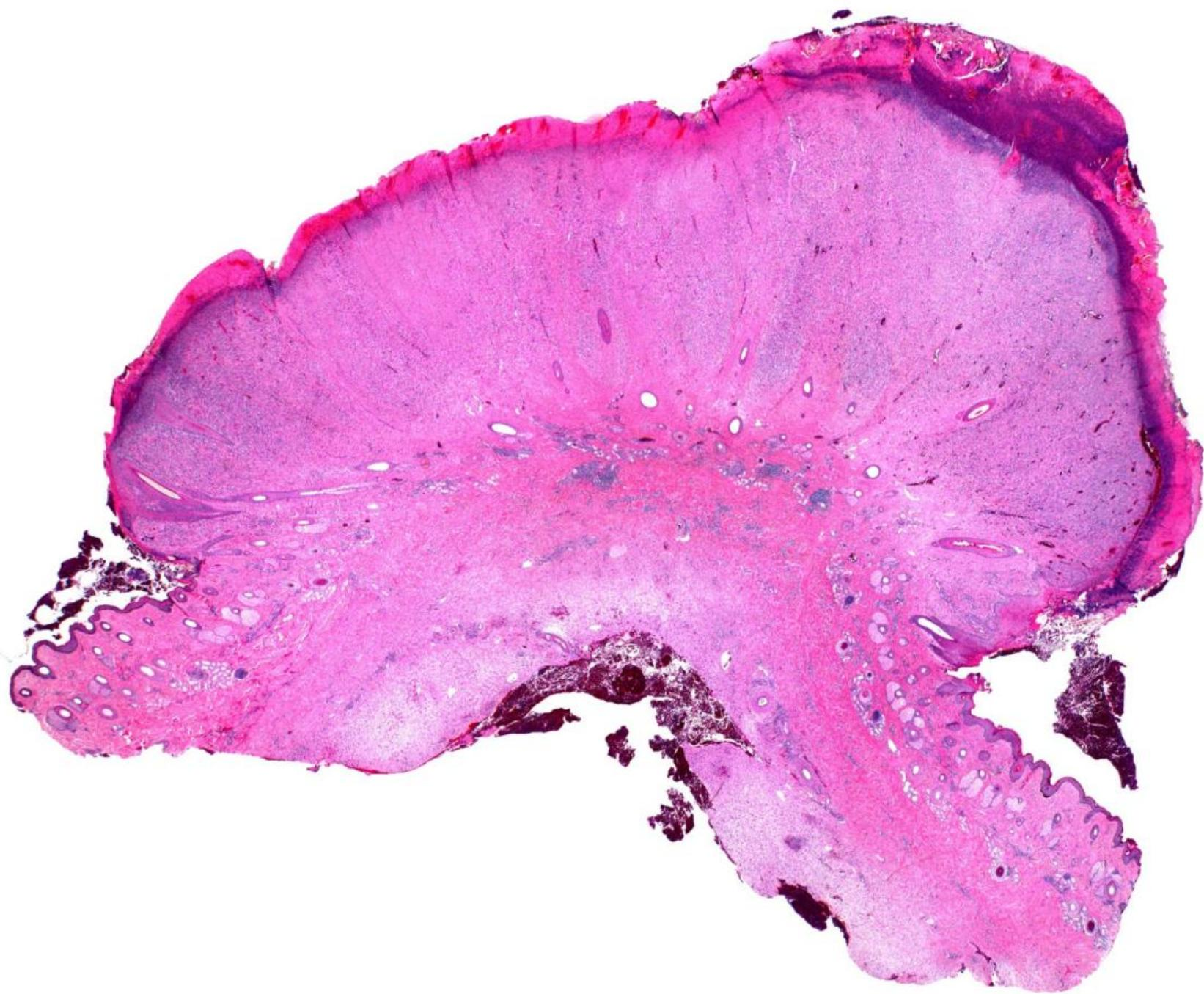

Desmin



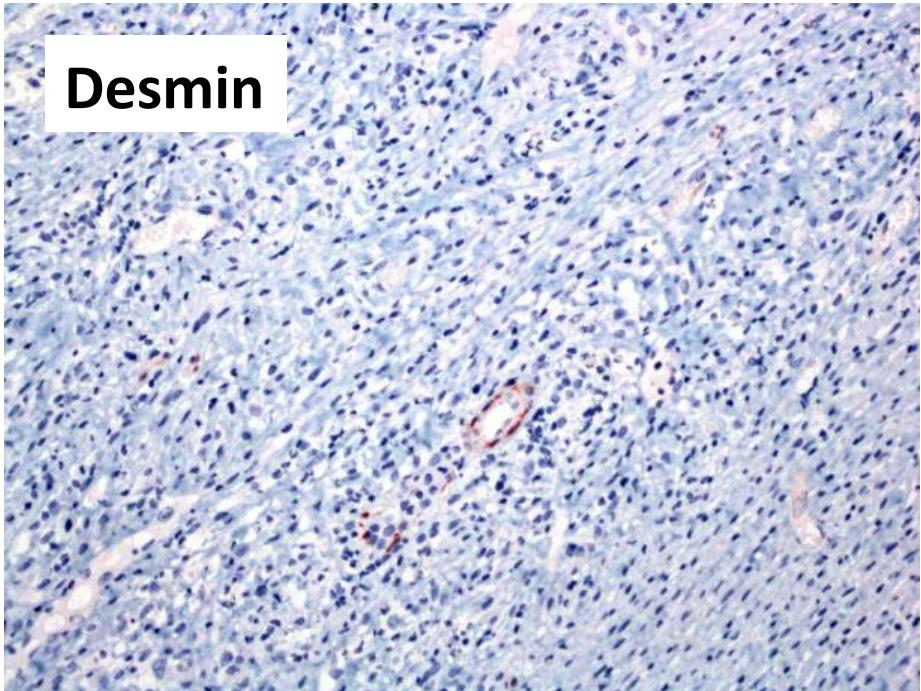

Factor 8



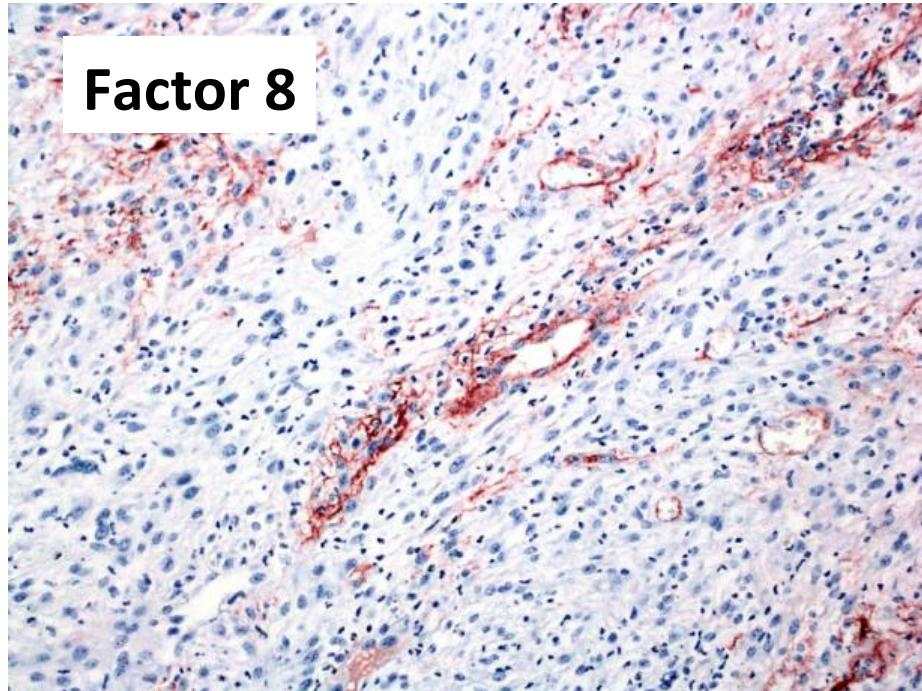

Laminin

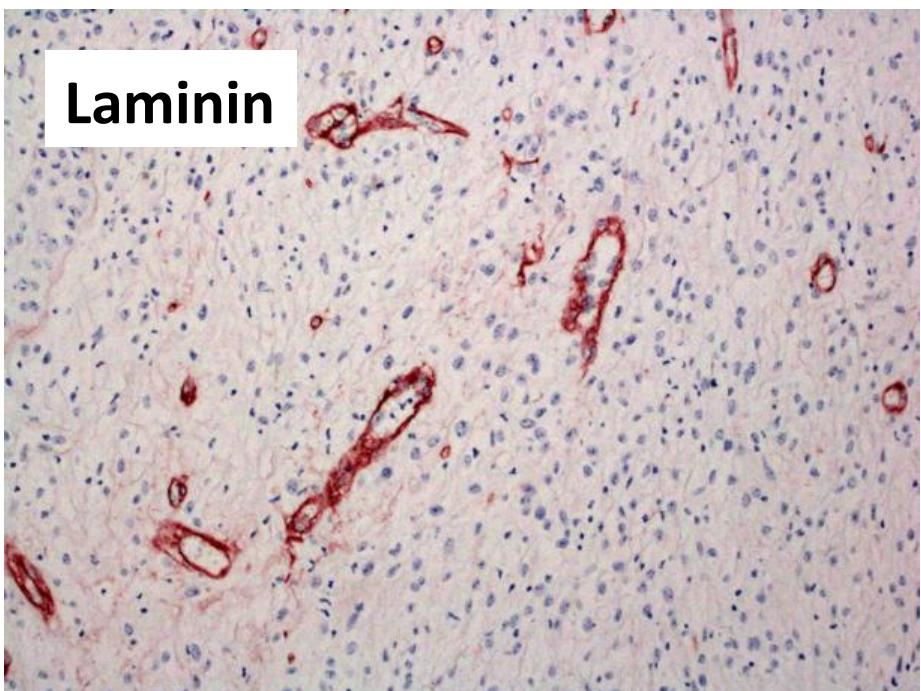

S100



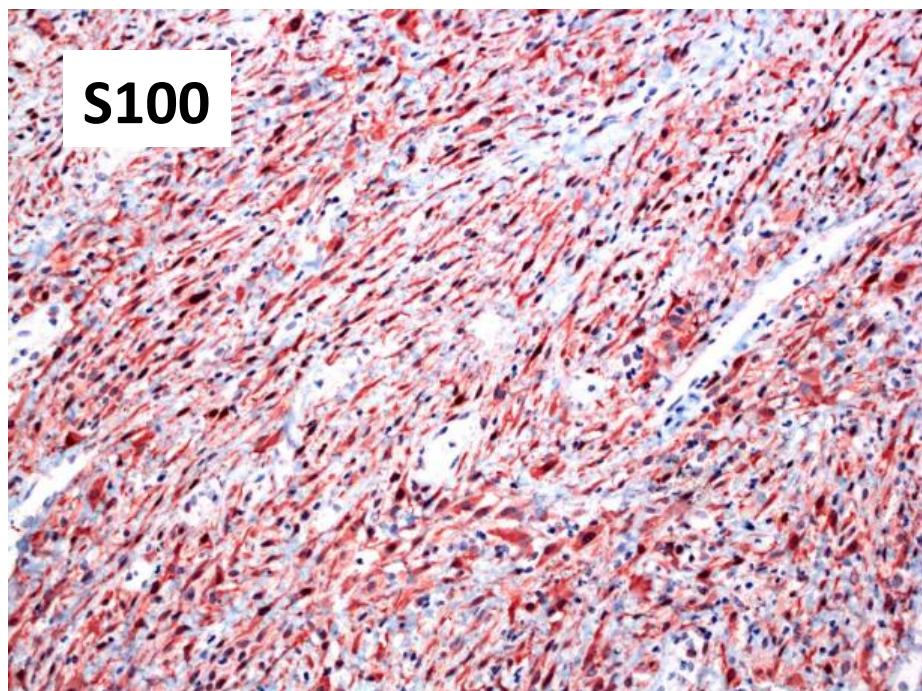

Sarcoid diagnosis confirmation?





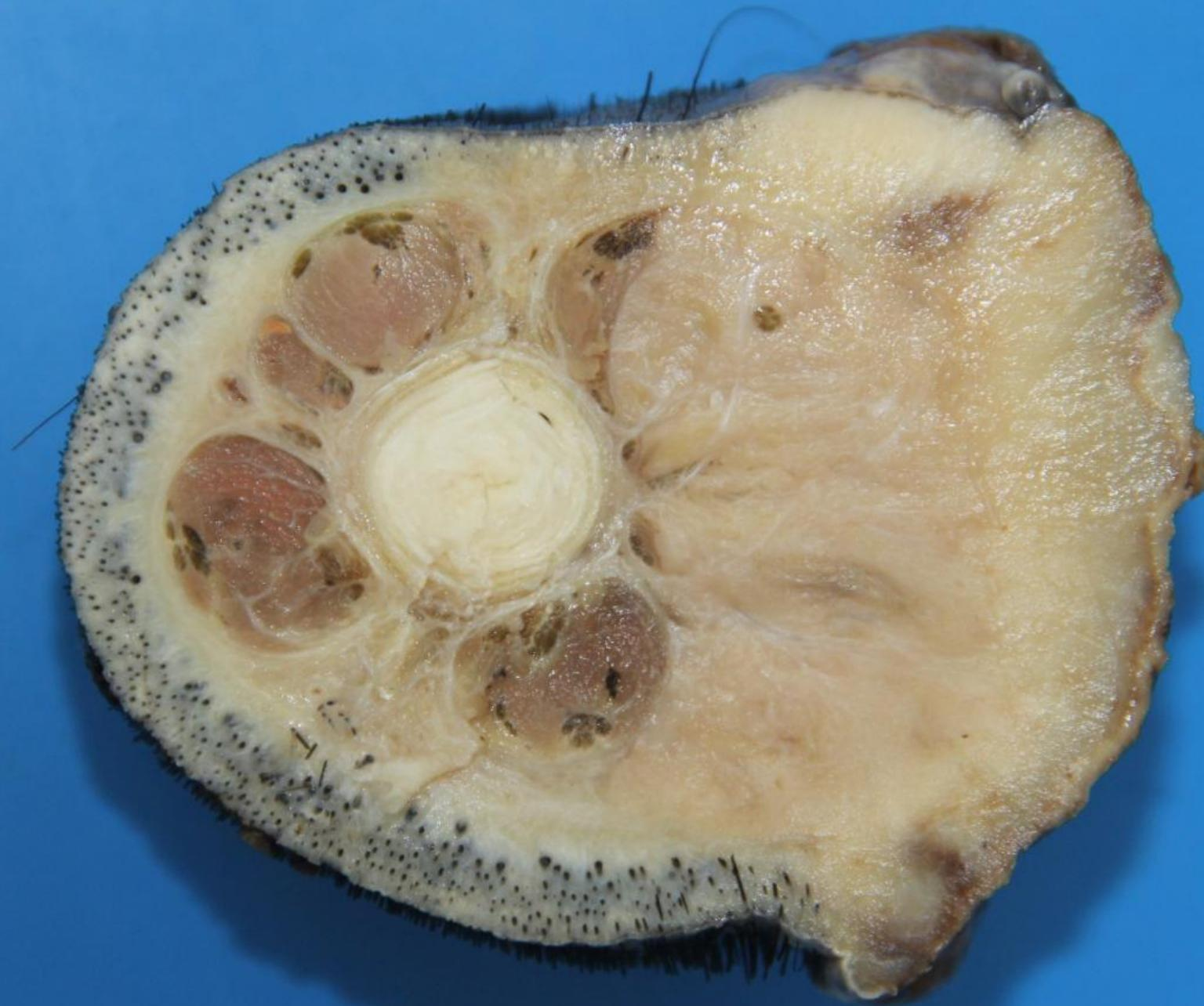

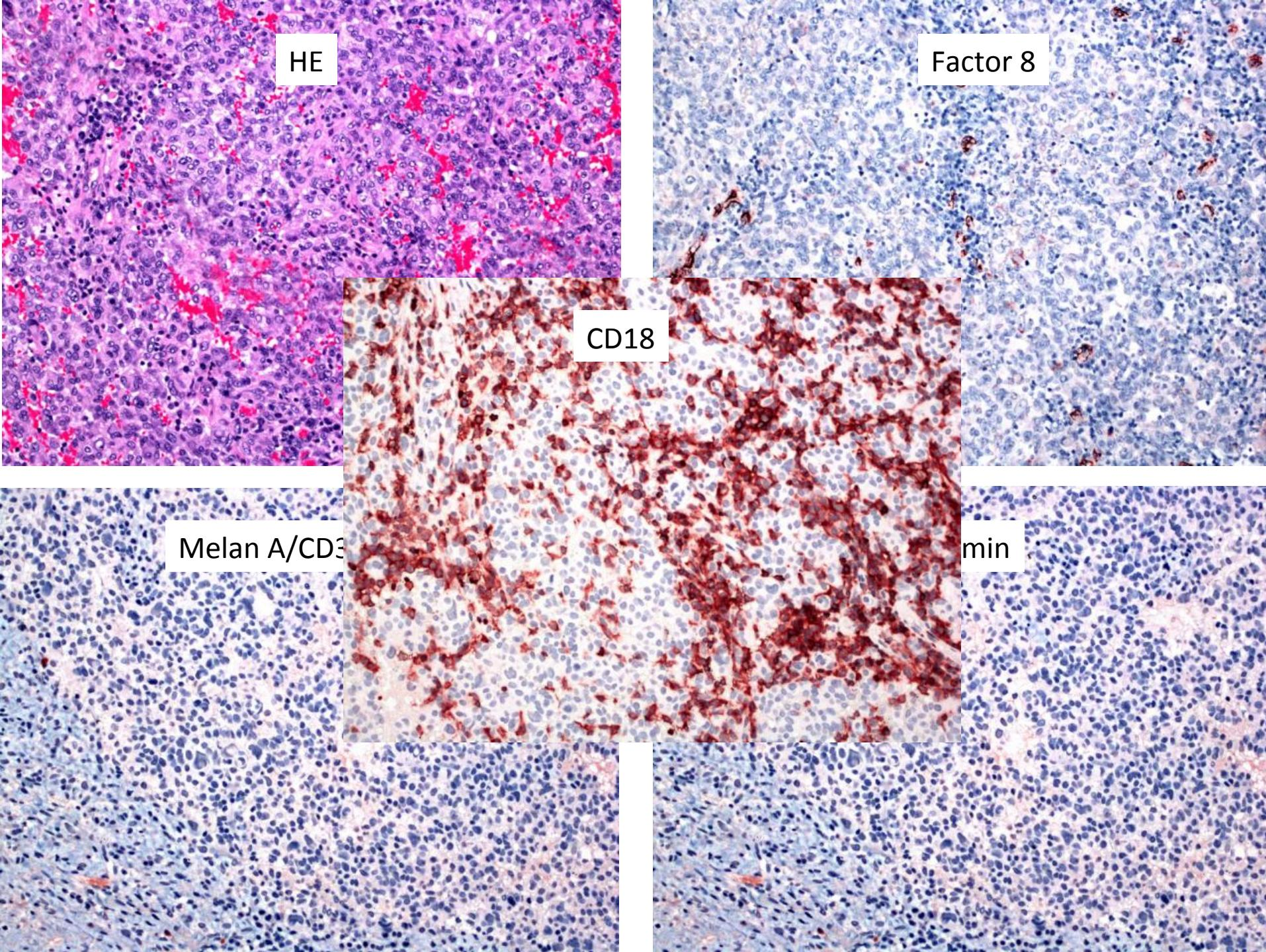

Your diagnosis?

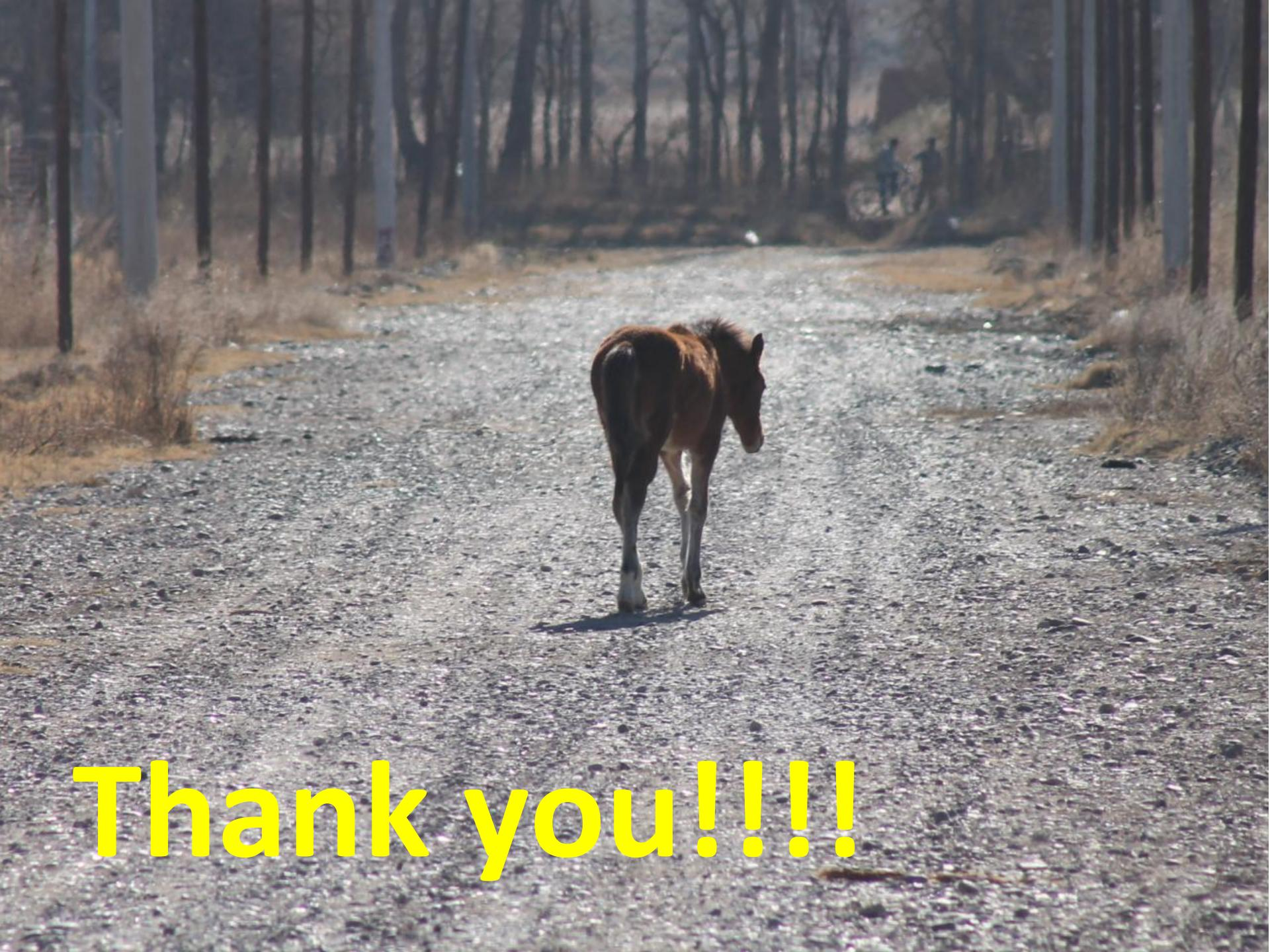

A photograph of a brown horse standing on a gravel road. The horse is facing away from the camera, towards a dense forest of tall, thin trees. In the background, two people are riding bicycles on a path through the trees. The ground is covered in gravel and some sparse vegetation.

Thank you!!!!