







# Introduction to alimentary system pathology

Francisco A. Uzal

California Animal Health and Food Safety Laboratory System, UCDavis

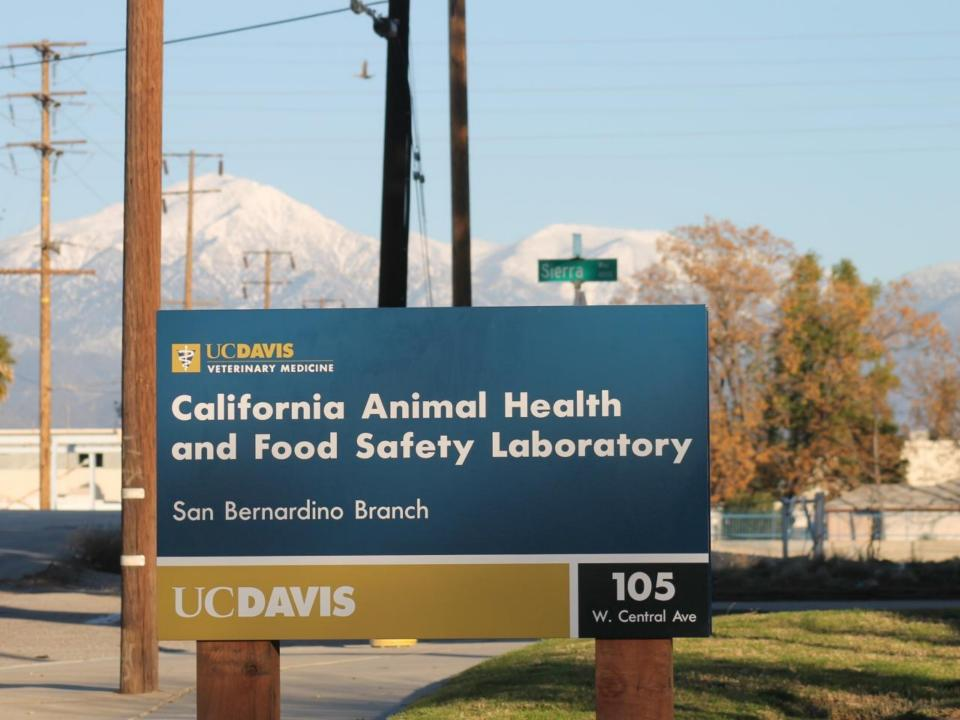

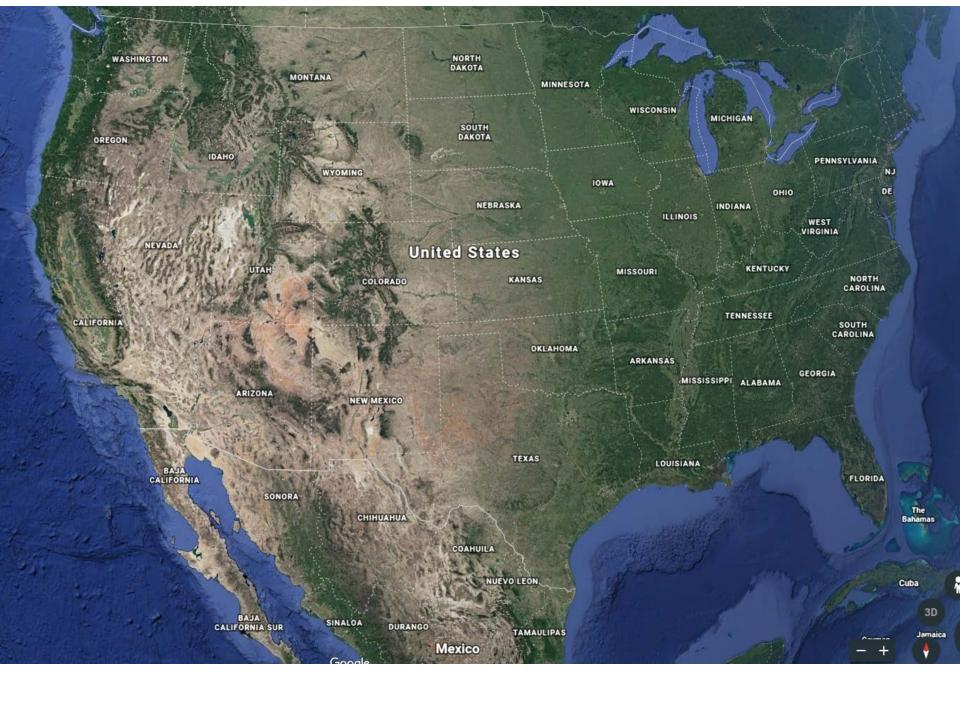

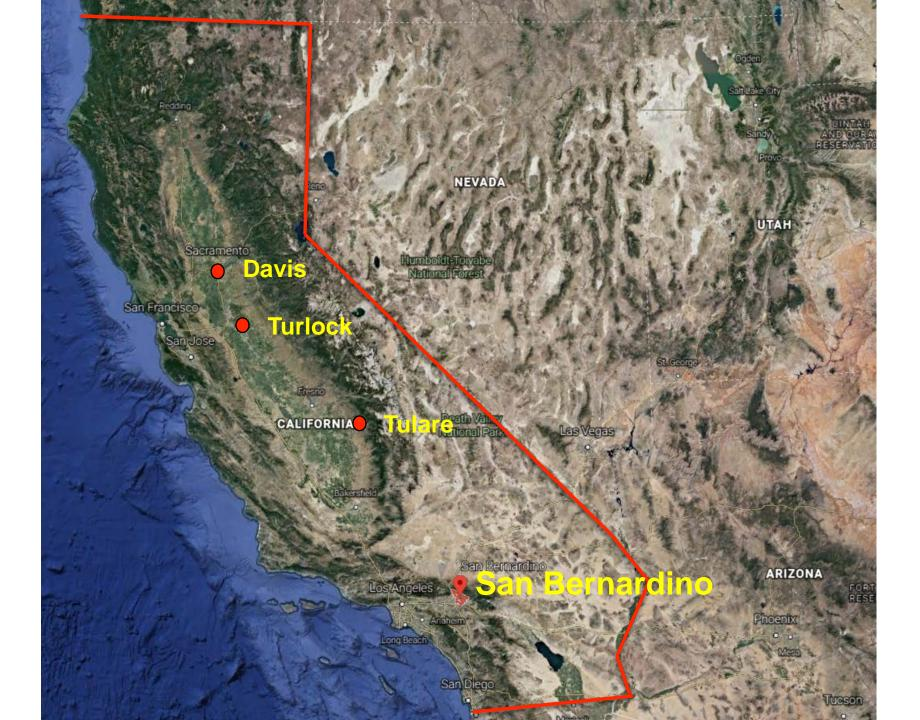

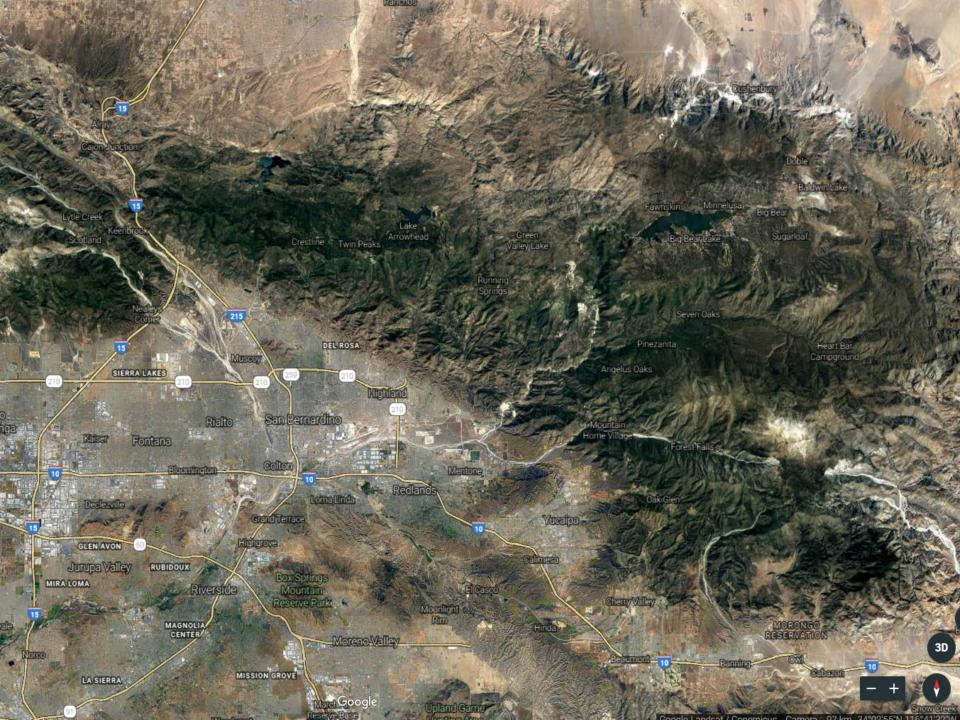

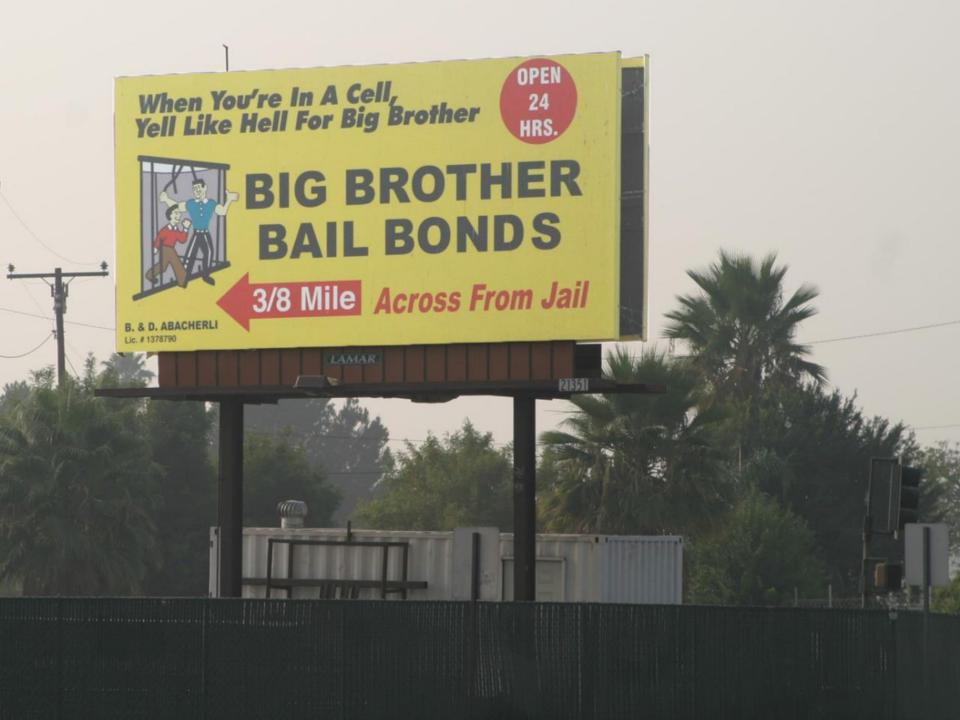

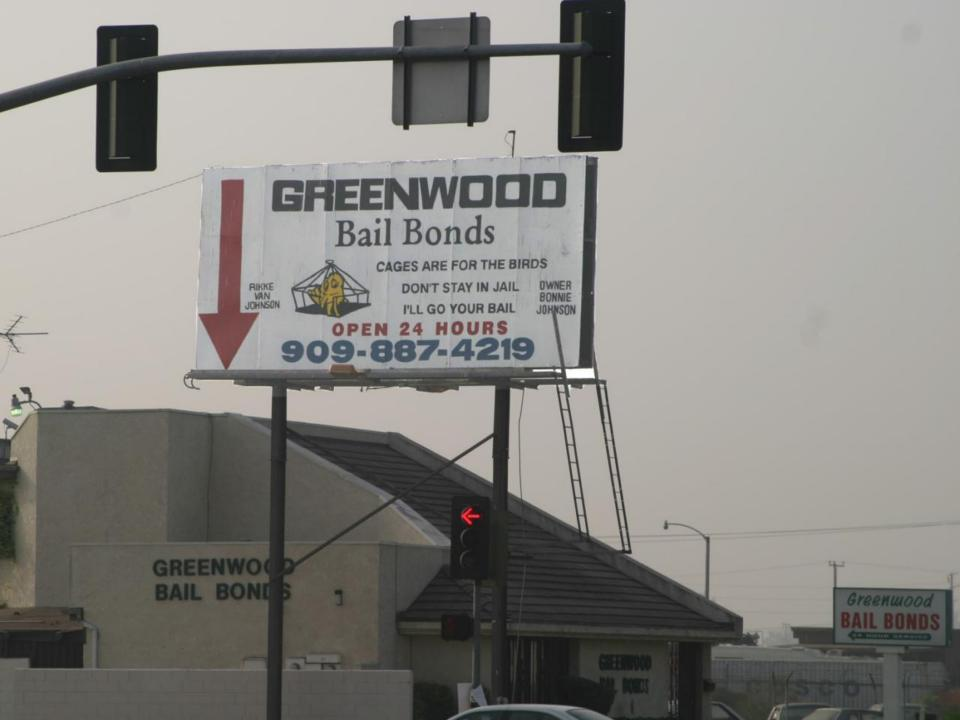

















#### Second major earthquake rattles Southern California in two days

Updated 6:20 AM; Posted Jul 5, 10:56 PM



Breaking news from The Oregonian/OregonLive



VIDEO

LIVE

SHOWS





#### Southern California reels from magnitude 7.1 quake

By JOHN ANTCZAK, ASSOCIATED PRESS LOS ANGELES — Jul 6, 2019, 4:05 AM ET











### **CAHFS** Mission

**Disease Control** 



Health Management



Food Safety



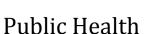

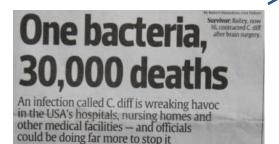



VETERINARY MEDICINE
California Animal Health and
Food Safety Laboratory System

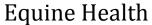



New Knowledge

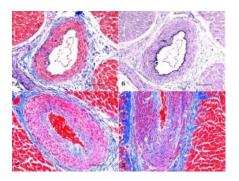









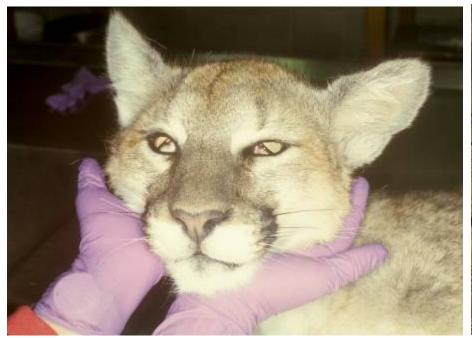



















## Pets – rare occasions

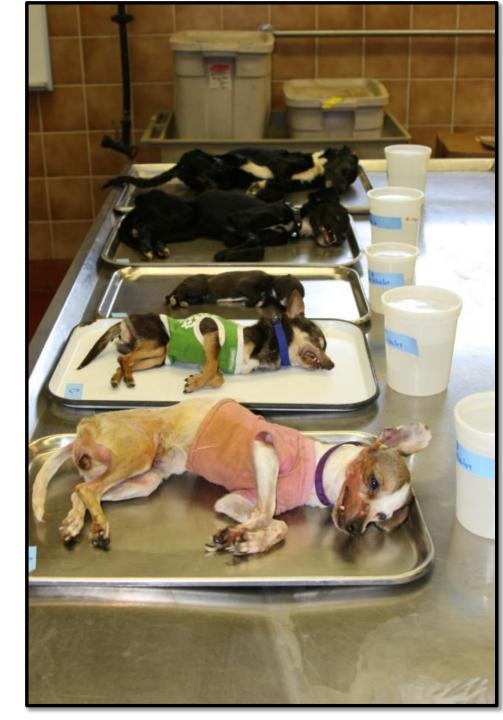

A-Normal anatomy and physiology

B-Main disease processes

C-Postmortem/incidental findings

# A-Normal anatomy and physiology

B-Main disease processes

C-Postmortem/incidental findings

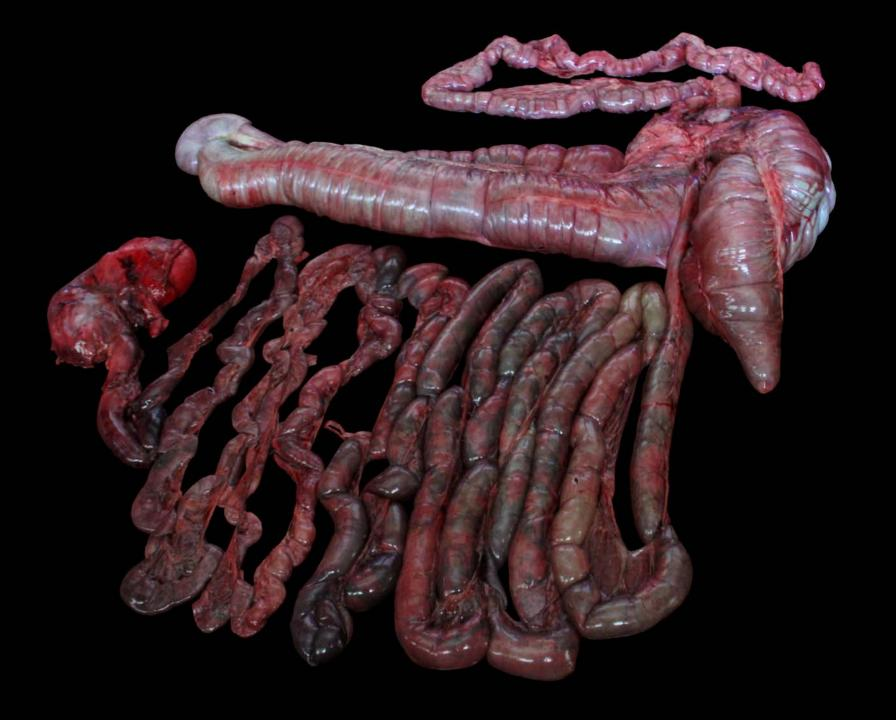

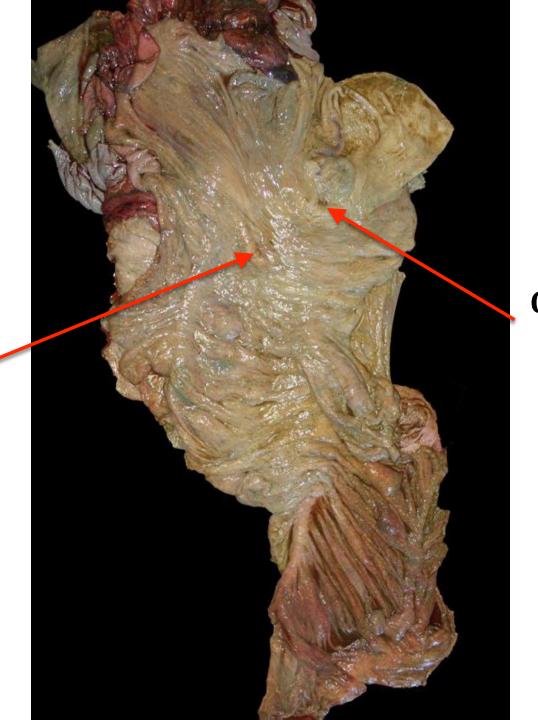

Ceco-colonic junction

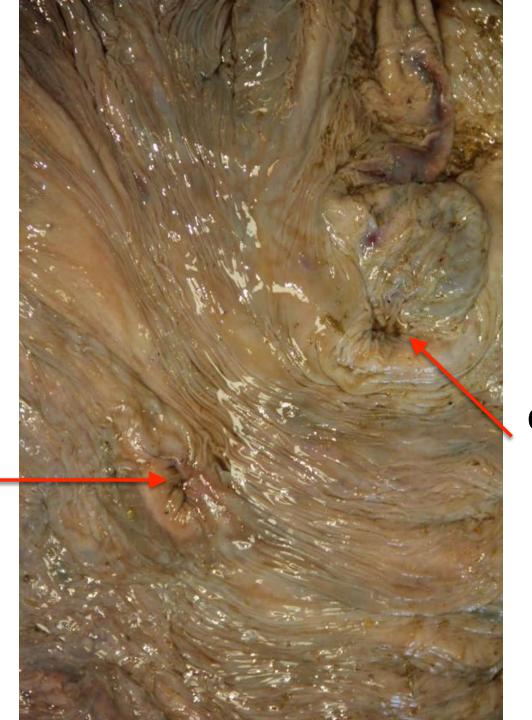

Ceco-colonic junction

### Small Intestine

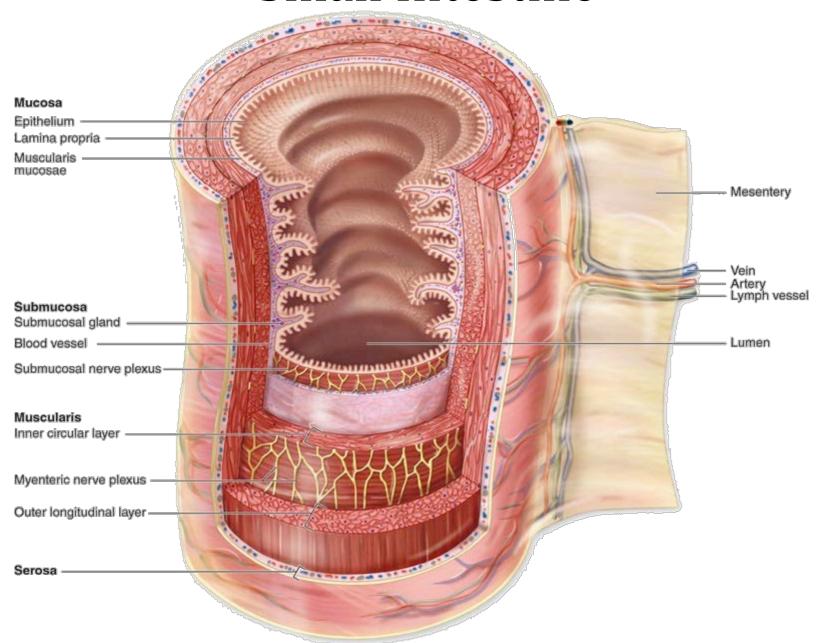

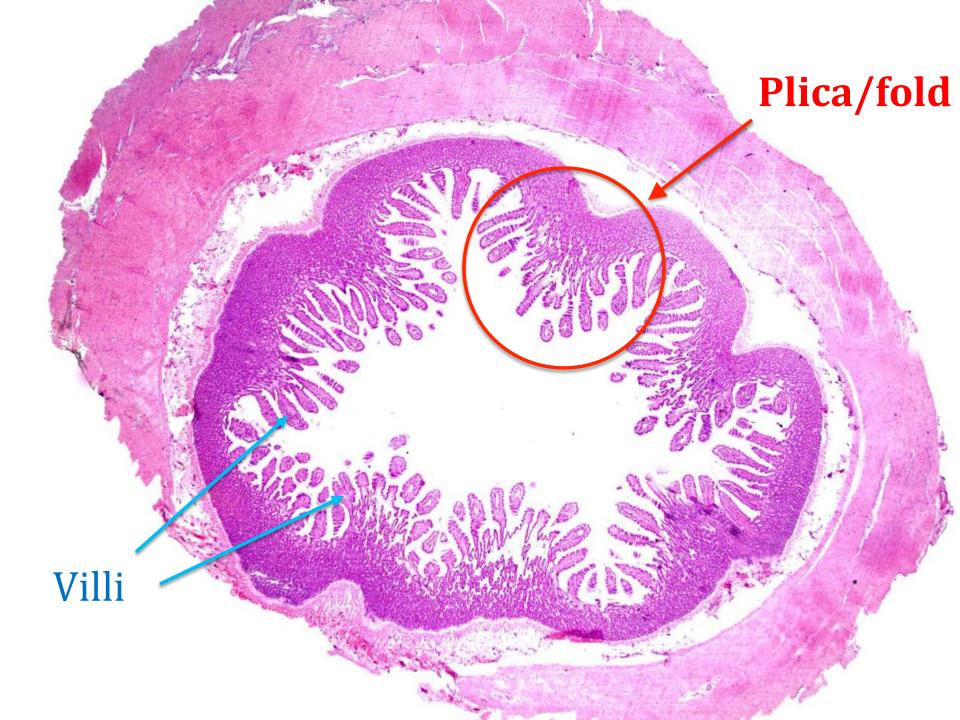

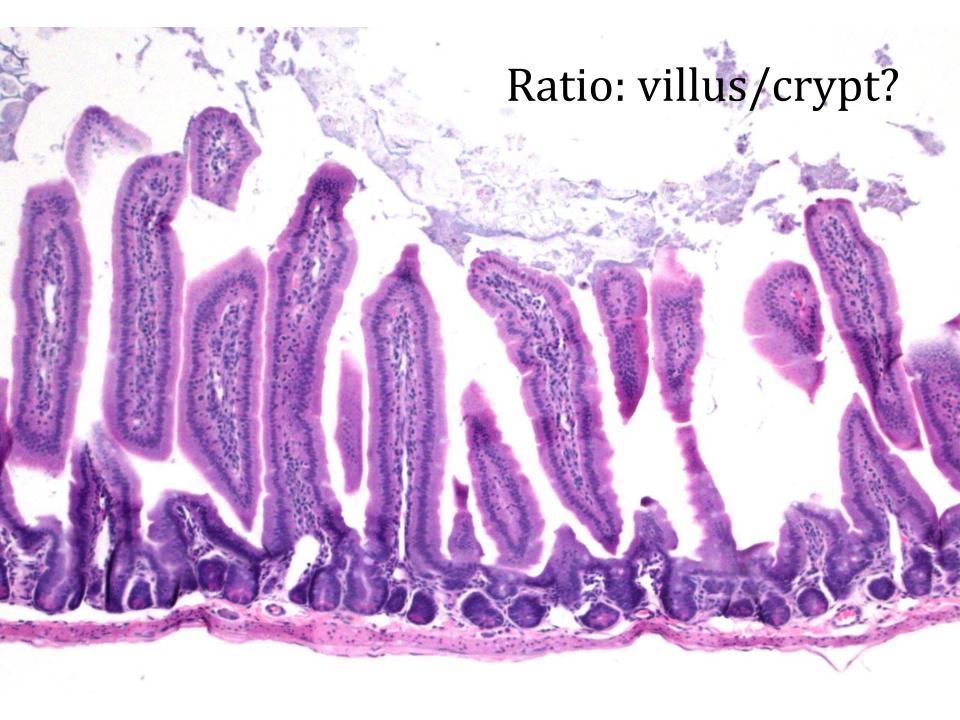

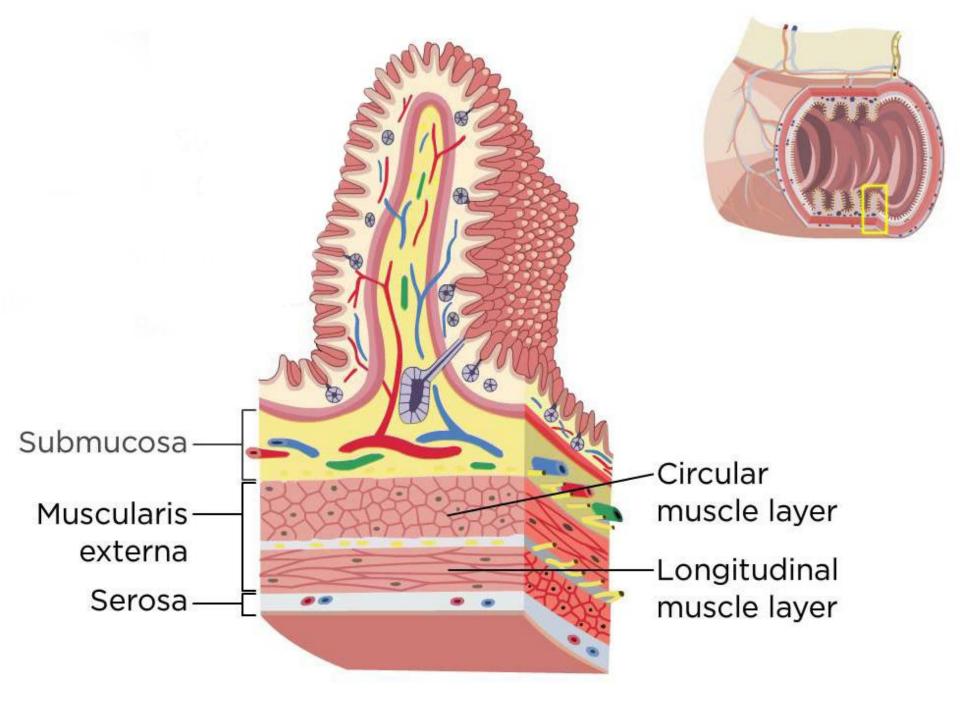

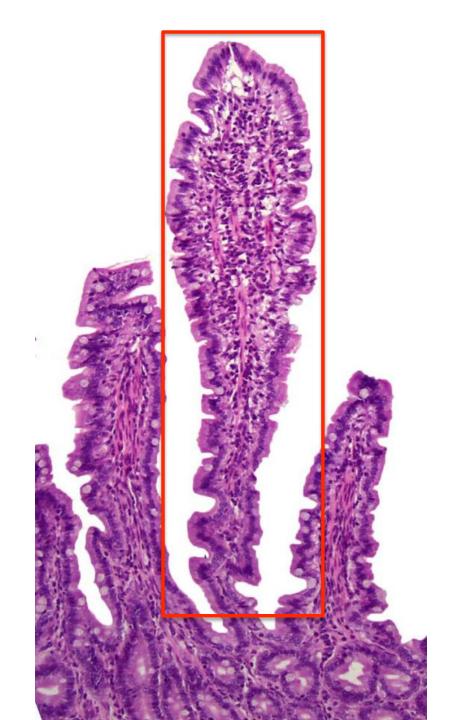

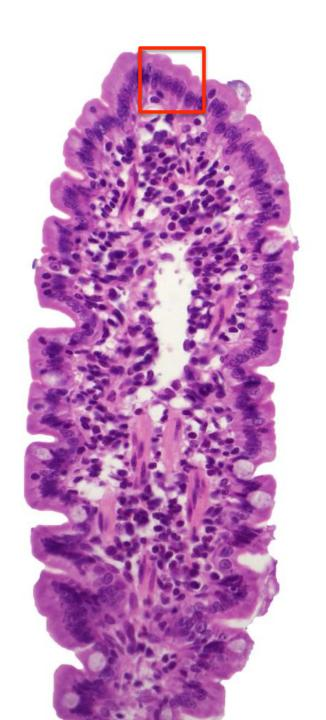

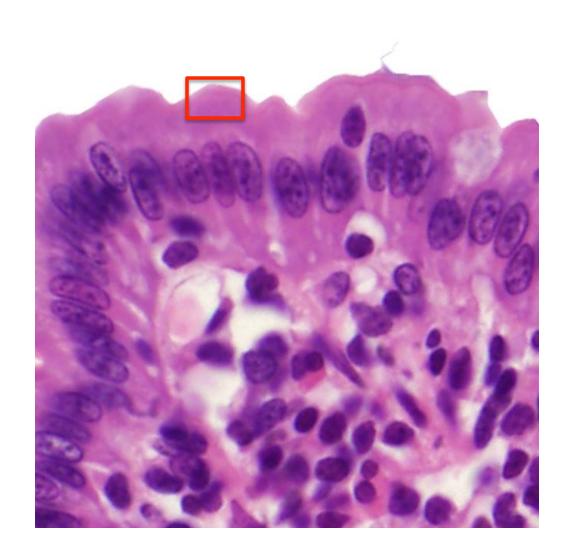

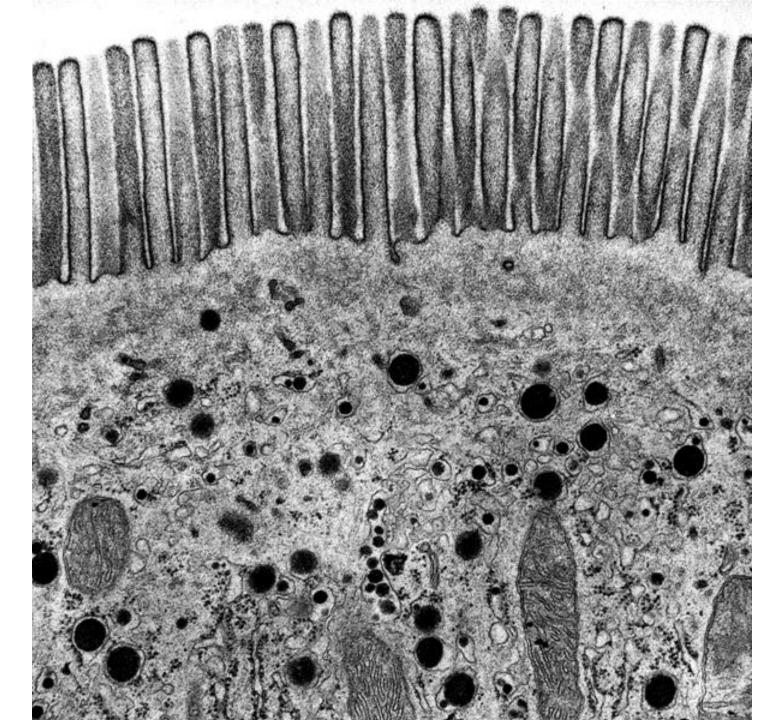

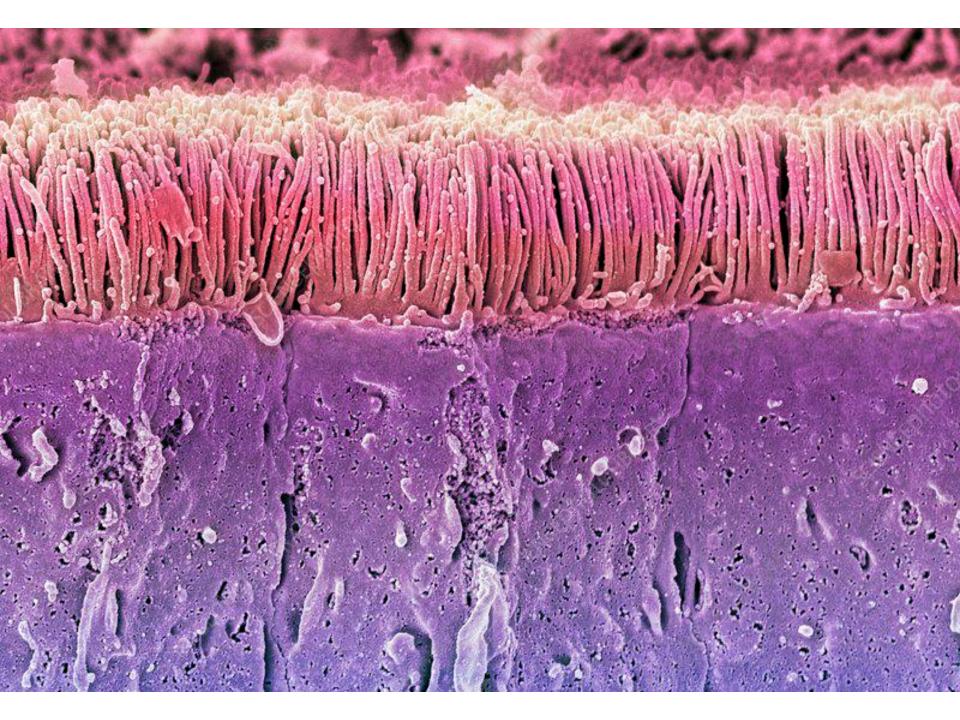



#### Large intestine

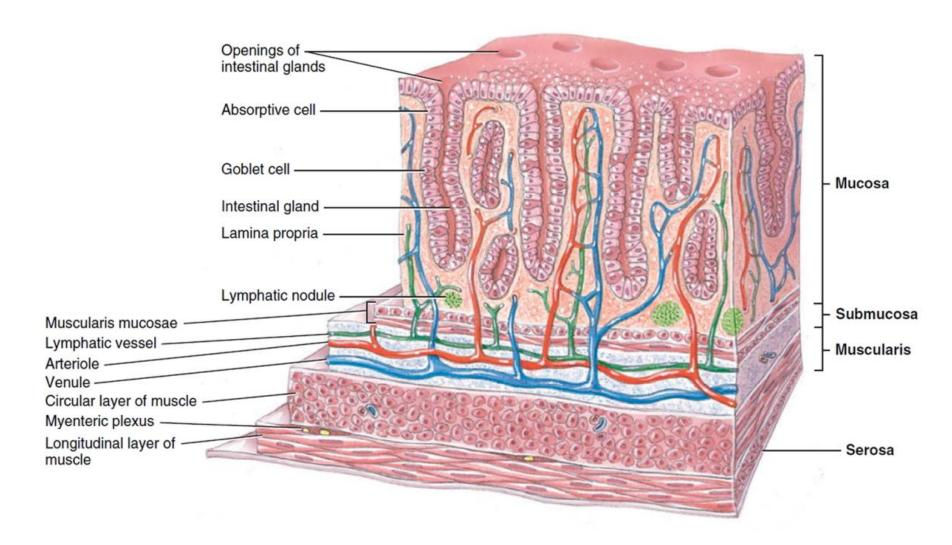

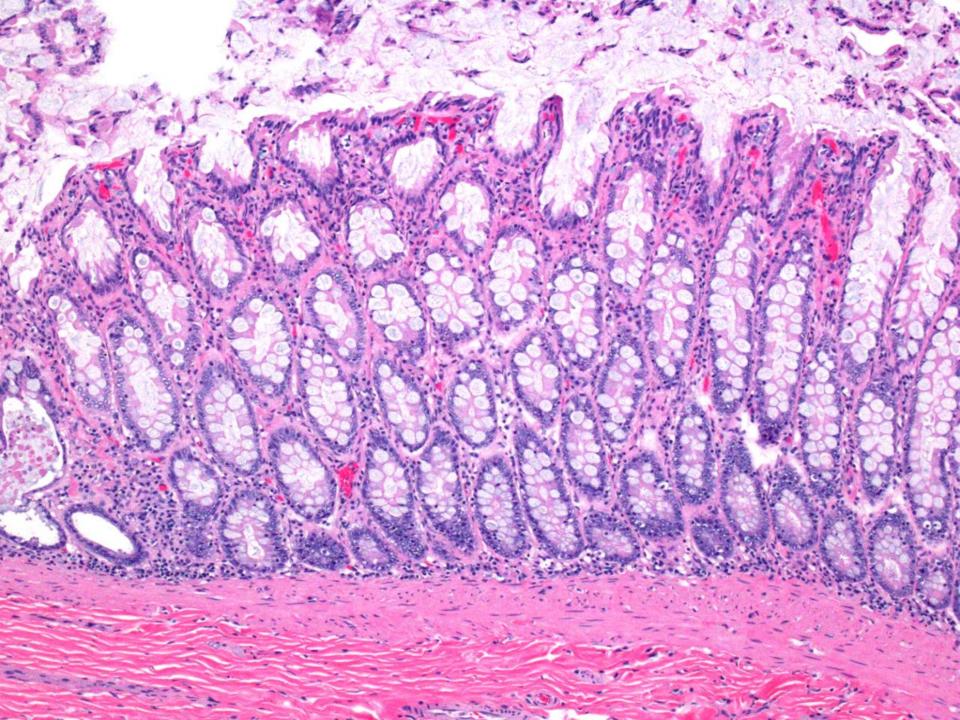

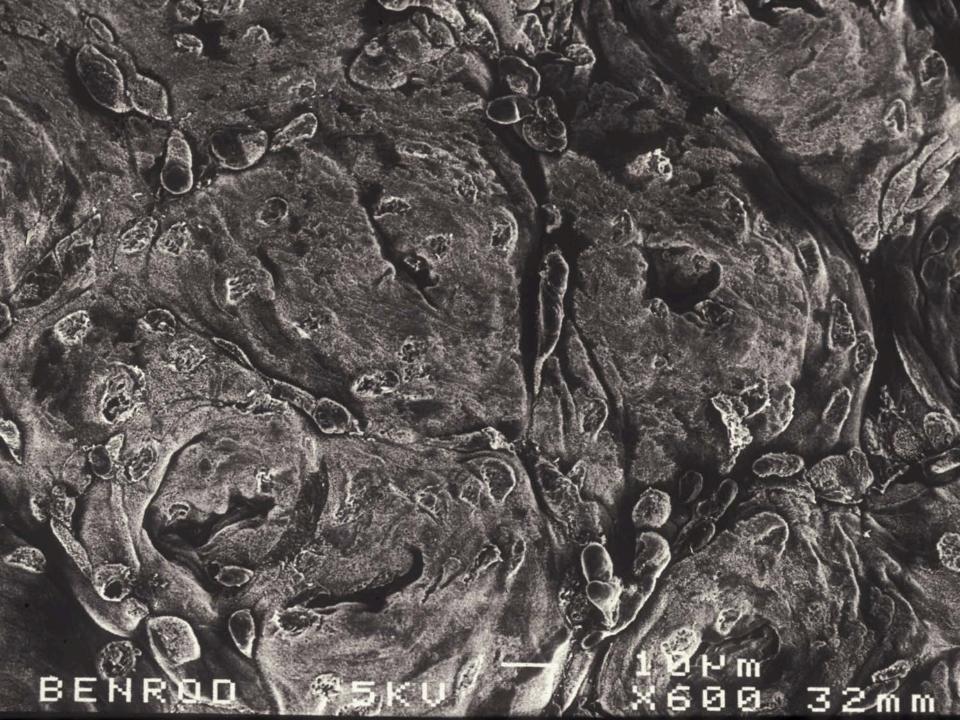

#### **FUNCTIONS**

- Absorption of nutrients/excretion of waste
- Mechanisms
  - Motility
  - Secretion
  - Digestion
  - Absorption
  - Immune surveillance and tolerance

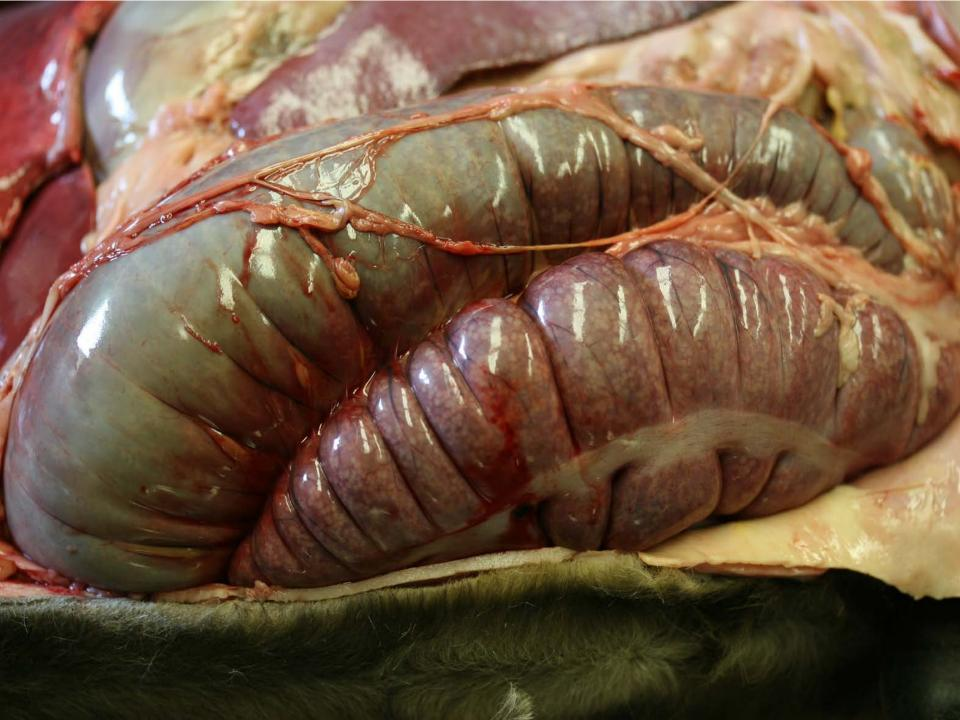

#### A-Normal anatomy and physiology

B-Main disease processes

C-Postmortem/incidental findings

# Main disease processes

- 1-Inflammation
- 2-Degeneration3-Growth disorders
- 4 Developmental

## Main disease processes

- 1-Inflammation
- 2-Degeneration
- 3-Growth disorders
- 4-Developmental

# Gastritis, enteritis, typhlitis, colitis, proctitis, anusitis

(combinations)

#### INFLAMMATION

- \* Suppurative
- \* Fibrinous
- \* Granulomatous
- \* Hemorrhagic
- \* Necrotizing
- \* Proliferative
- \* Ulcerative
- \* Catarrhal

Goat: Suppurative colitis

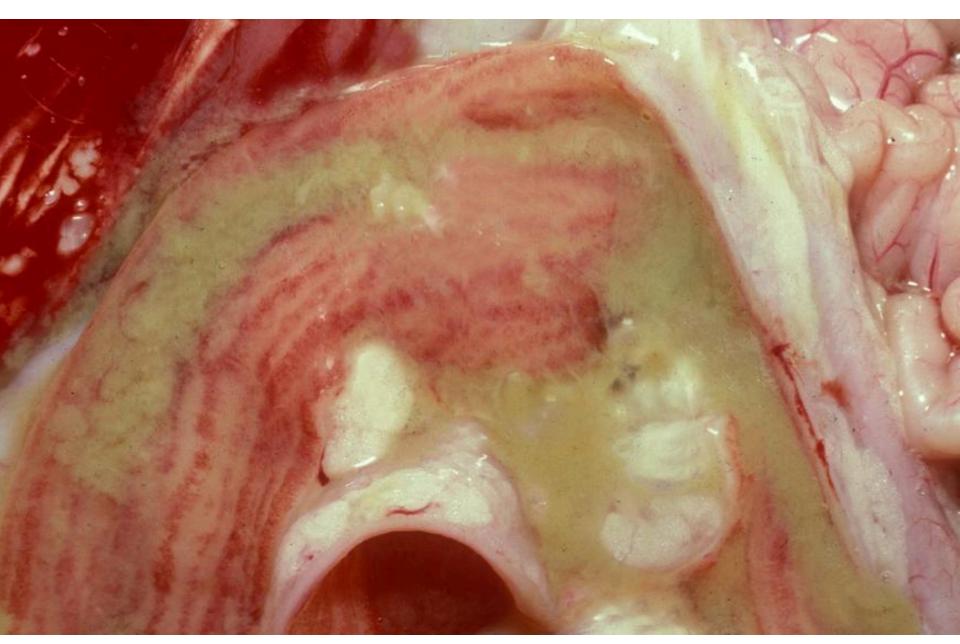

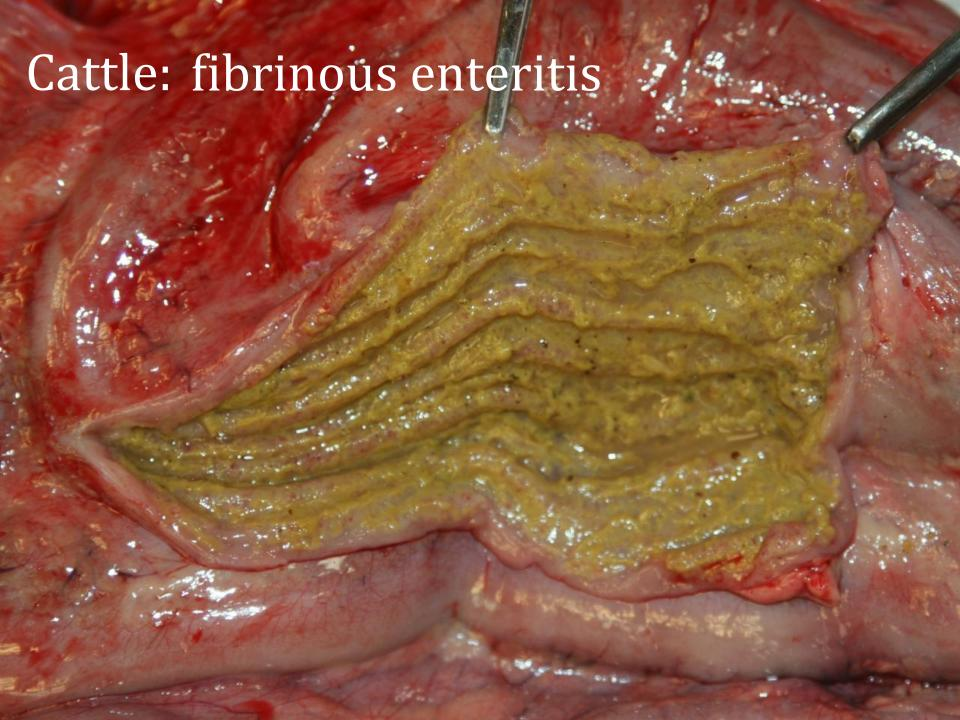

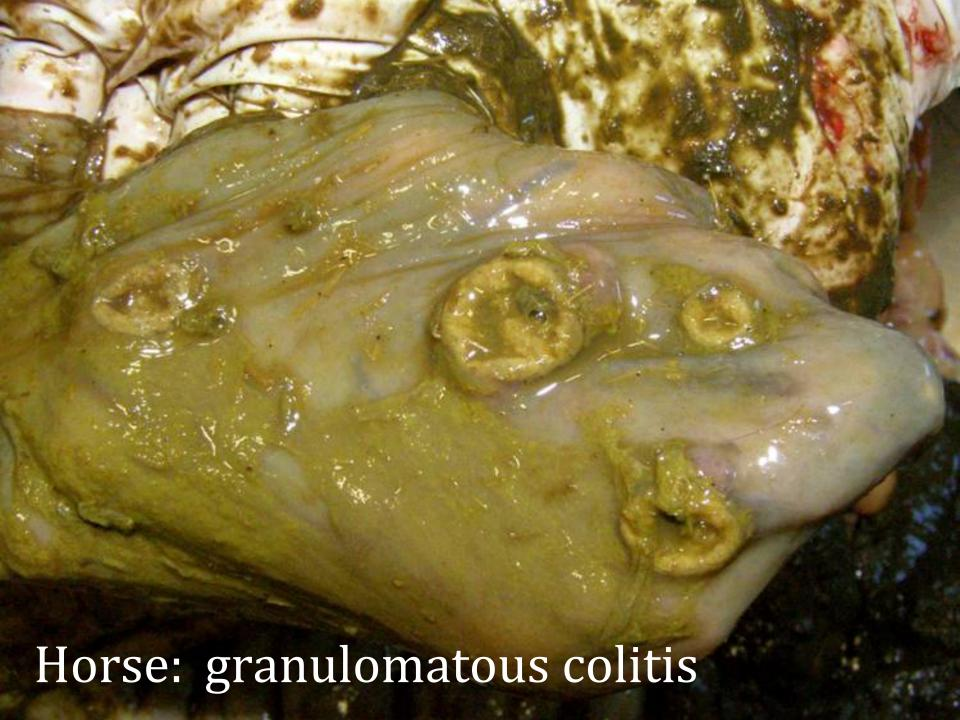

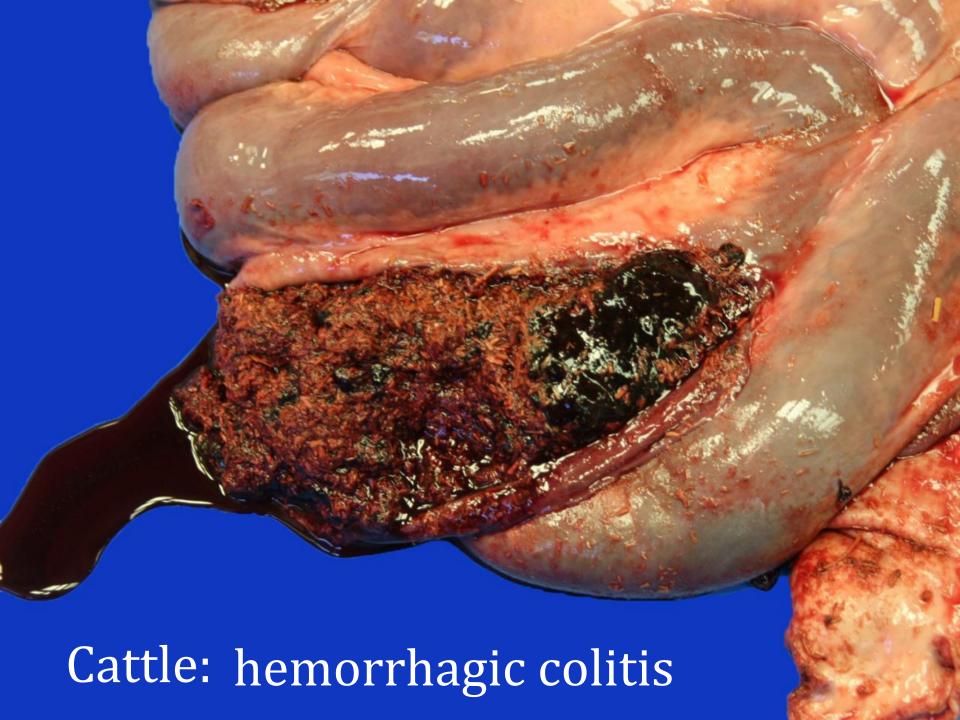

#### Foal: necrotizing enteritis

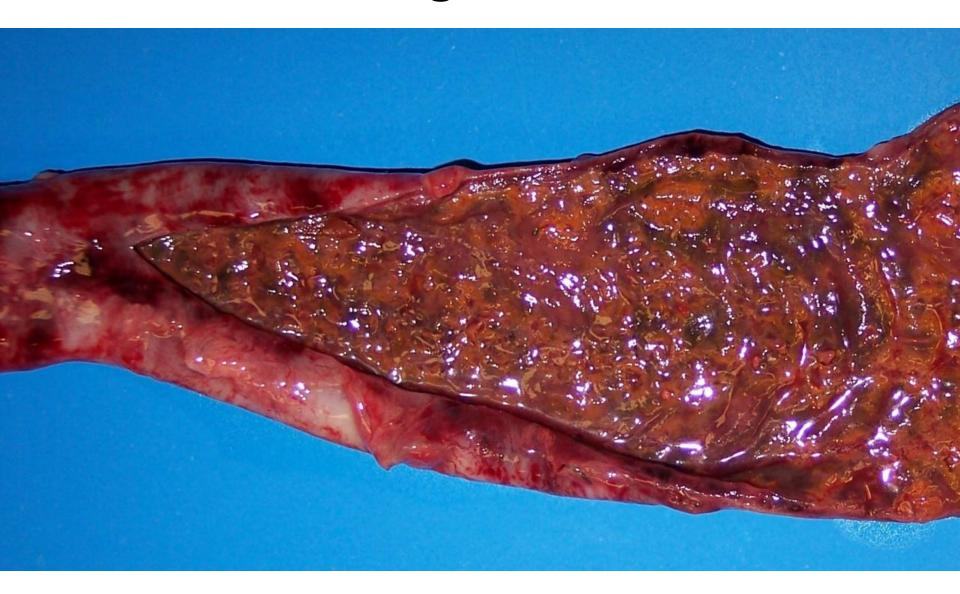

#### Foal: proliferative enteritis

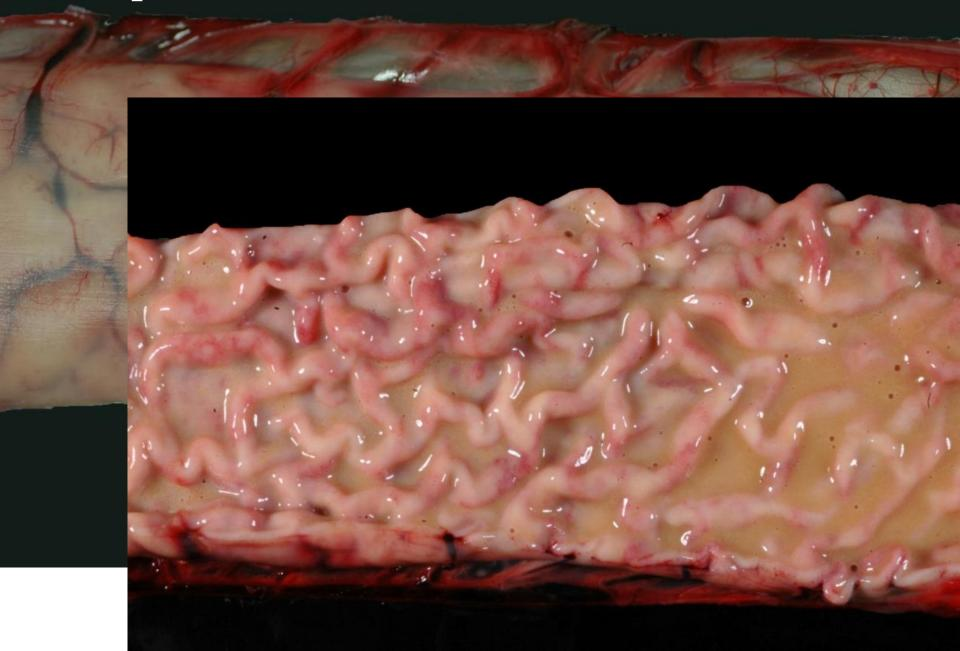

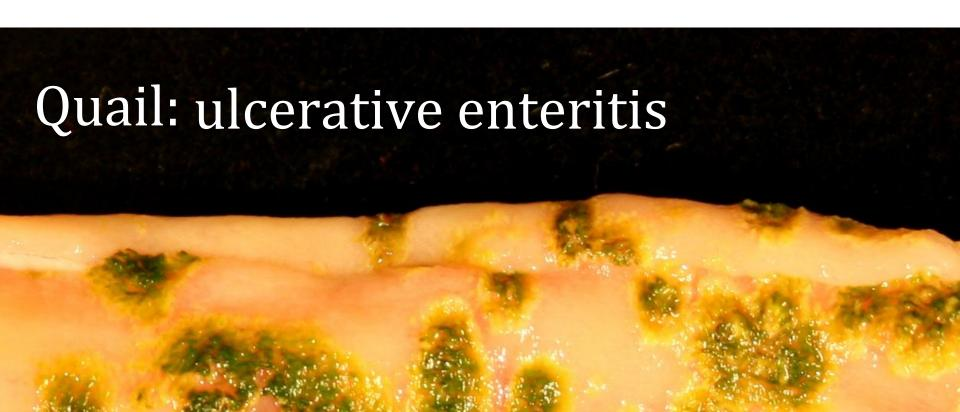

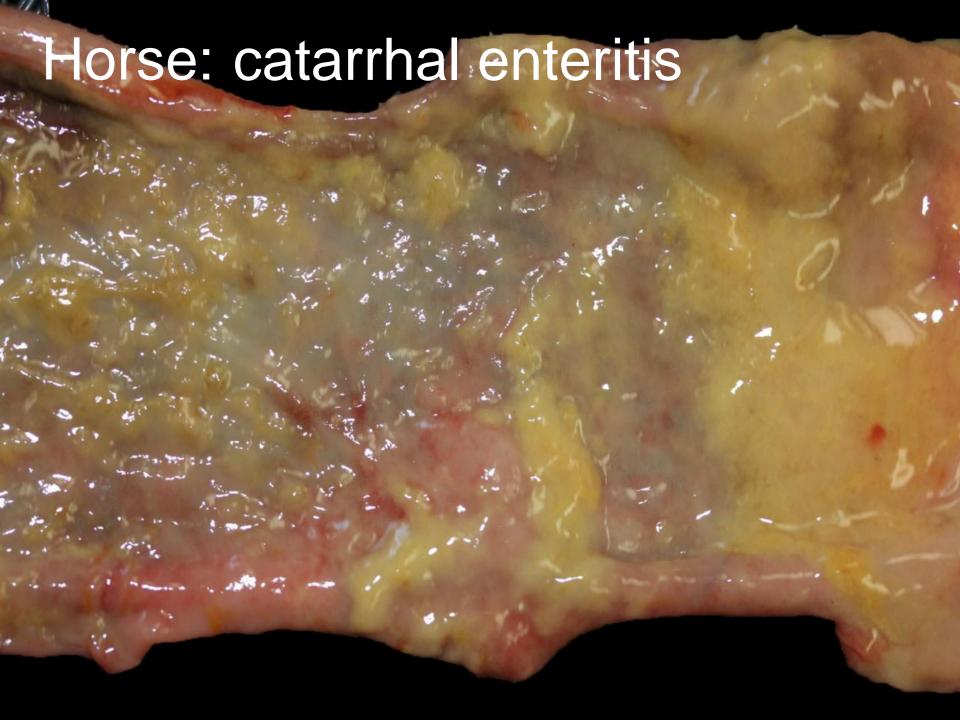

## Main disease processes

- 1-Inflammation
- 2-Degeneration/Necrosis
- 3-Growth disorders
- 4-Developmental

#### DEGENERATION/NECROSIS

1-Torsion/volvulus/entrapment/intussusception/ strangulation

2-Thrombosis /embolism

3-Mucosal pressure

4-Obstruction

#### DEGENERATION/NECROSIS

1-Torsion/volvulus/entrapment/intussusception/ strangulation

2-Thrombosis /embolism

3-Mucosal pressure

4-Obstruction

#### VOLVULUS/ TORSION

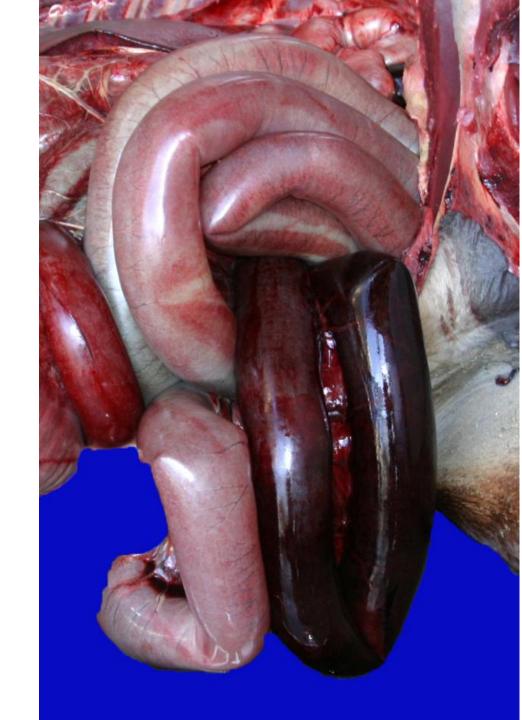

Horse: epiploic foramen entrapment

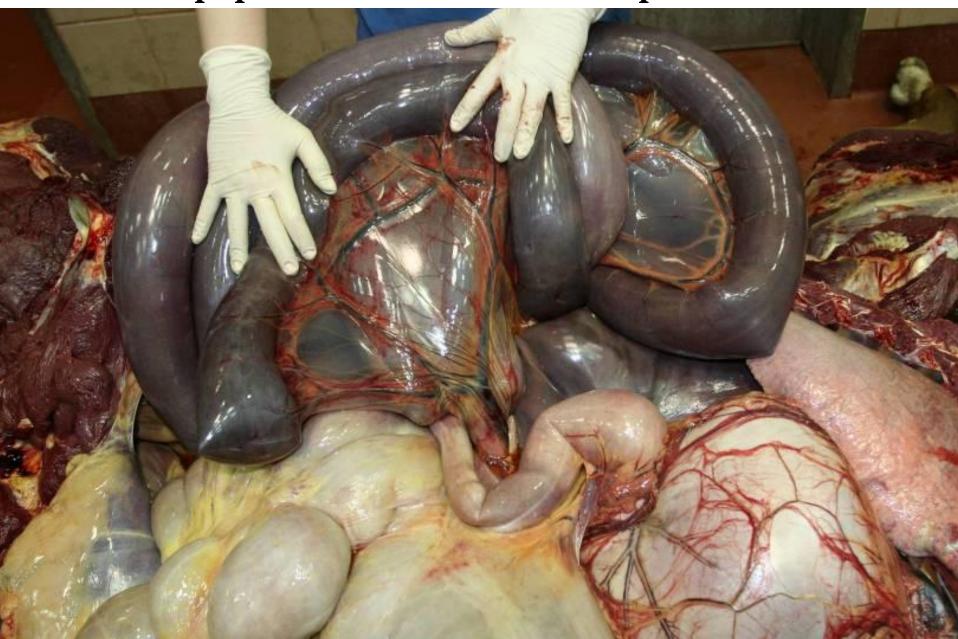

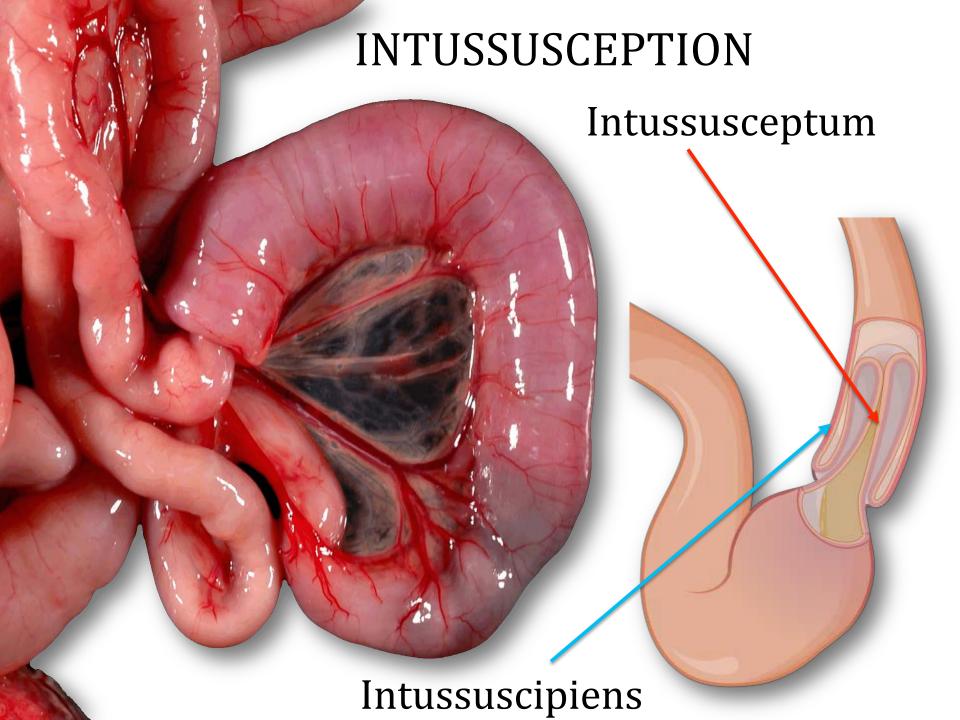

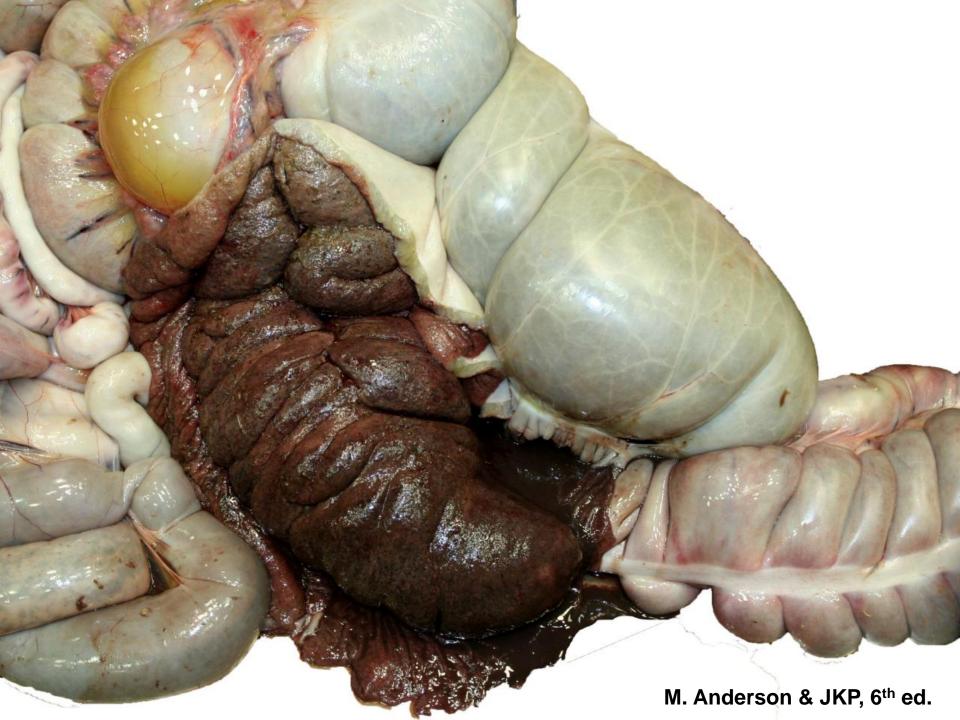

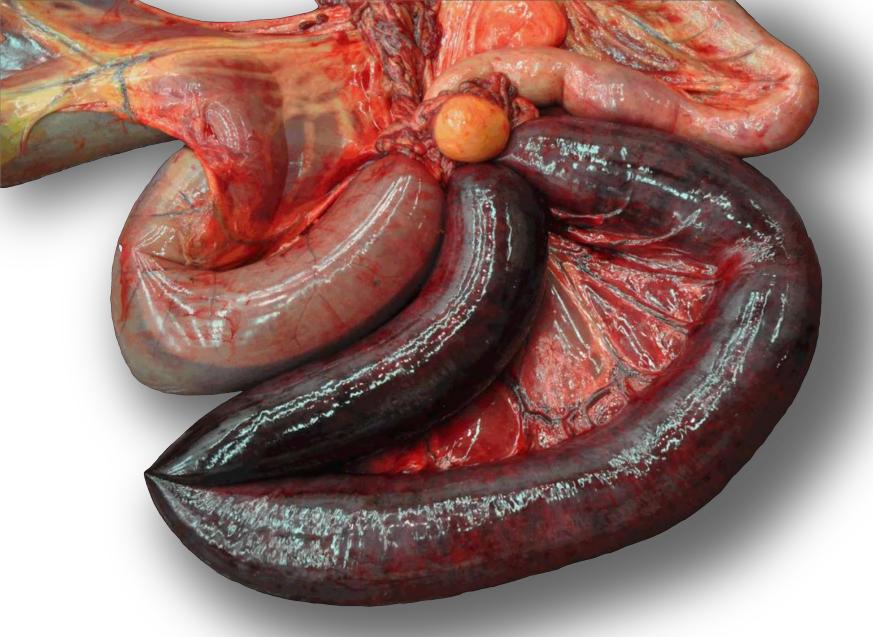

#### **STRANGULATION**

#### DEGENERATION/NECROSIS

1-Torsion/volvulus/entrapment/intussusception/ strangulation

2-Thrombosis /embolism

3-Mucosal pressure

4-Obstruction

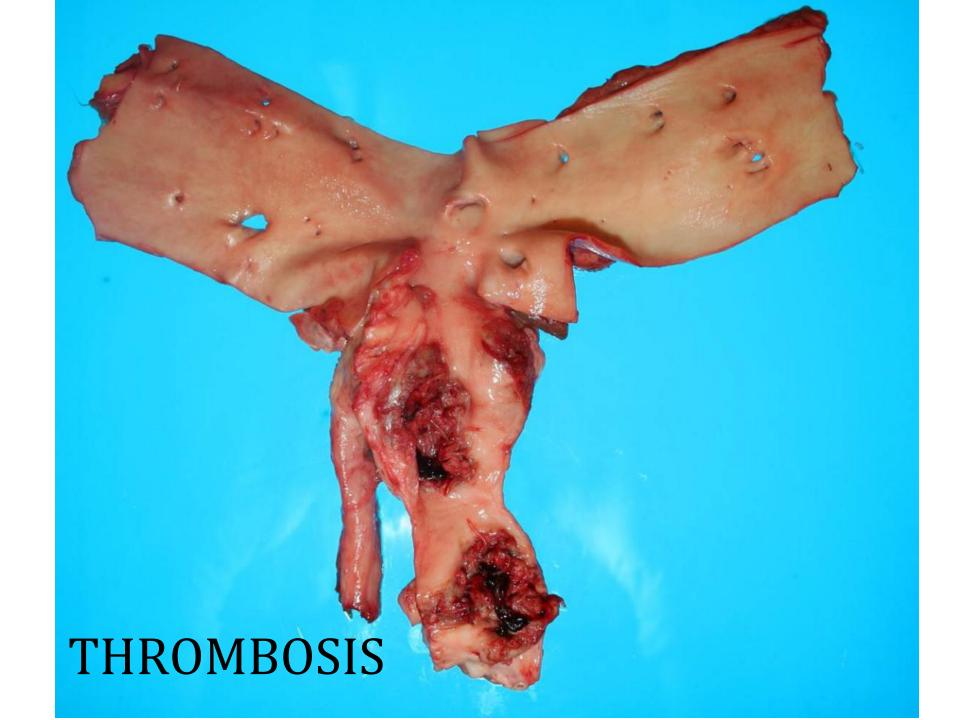

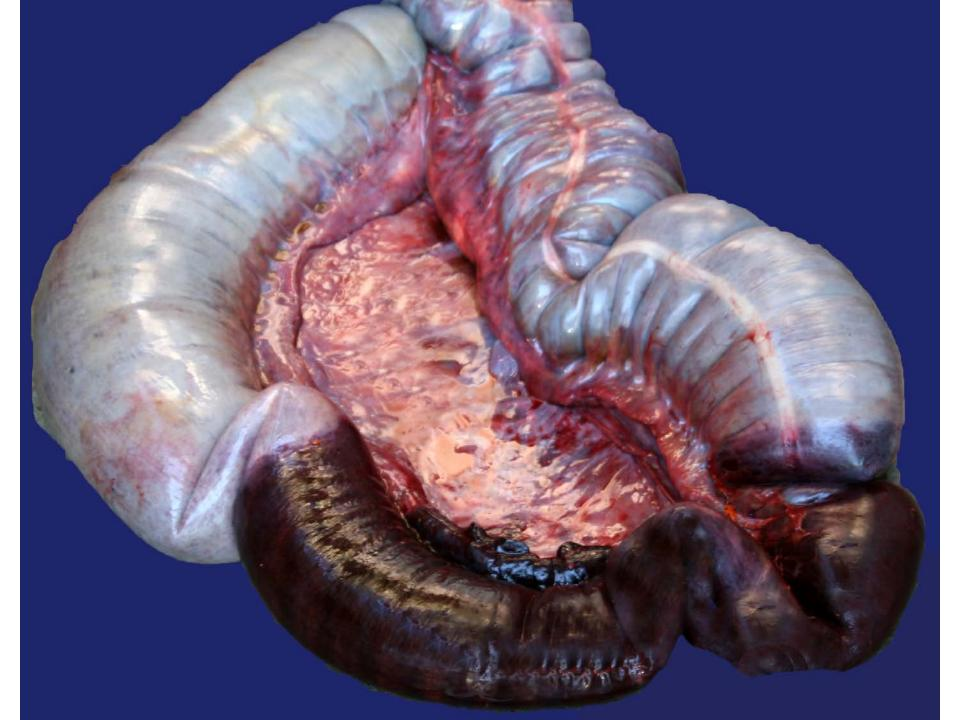

# DEGENERATION/NECROSIS

1-Torsion/volvulus/entrapment/intussusception/ strangulation

2-Thrombosis /embolism

3-Mucosal pressure

4-Obstruction

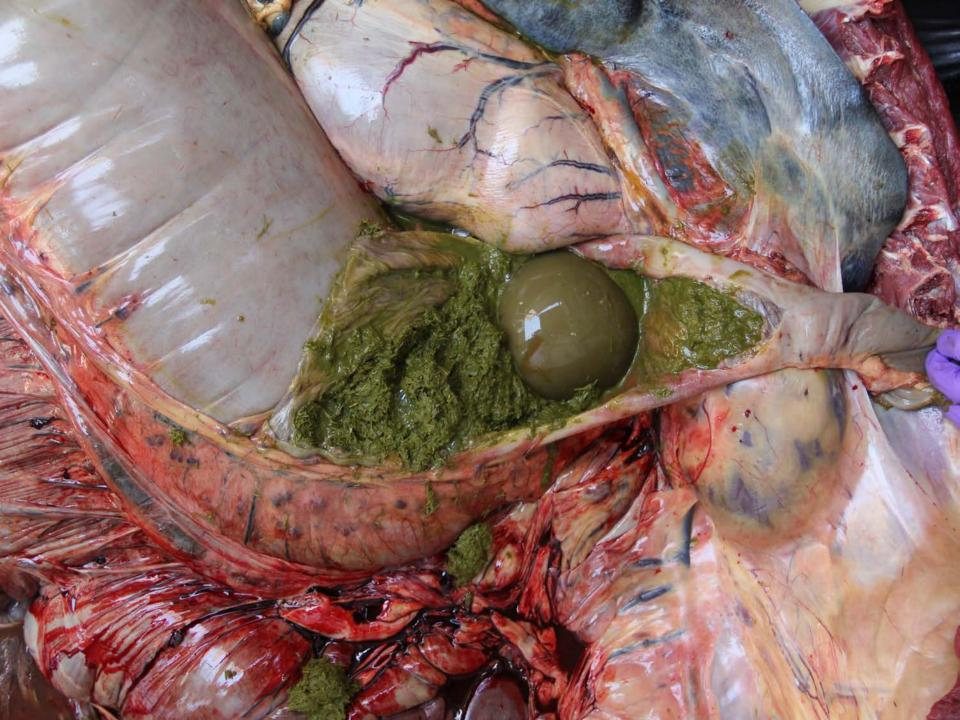



# DEGENERATION/NECROSIS

1-Torsion/volvulus/entrapment/intussusception/ strangulation

2-Thrombosis /embolism

3-Mucosal pressure

4-Obstruction

# OBSTRUCTION

\* Physical

\* Functional

# OBSTRUCTION

\* Physical

\* Functional

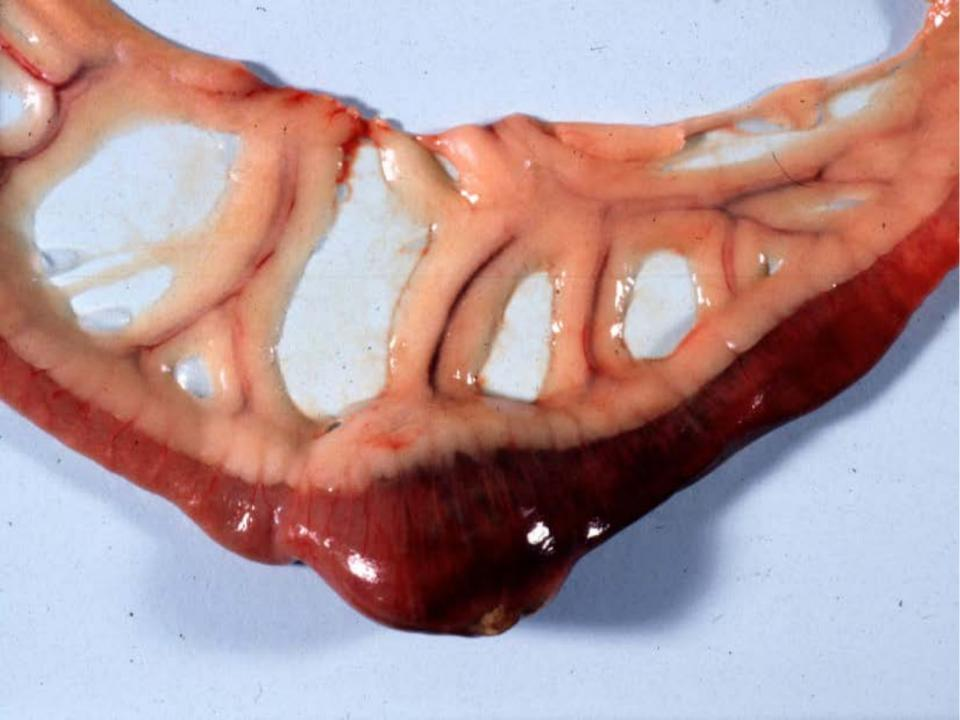

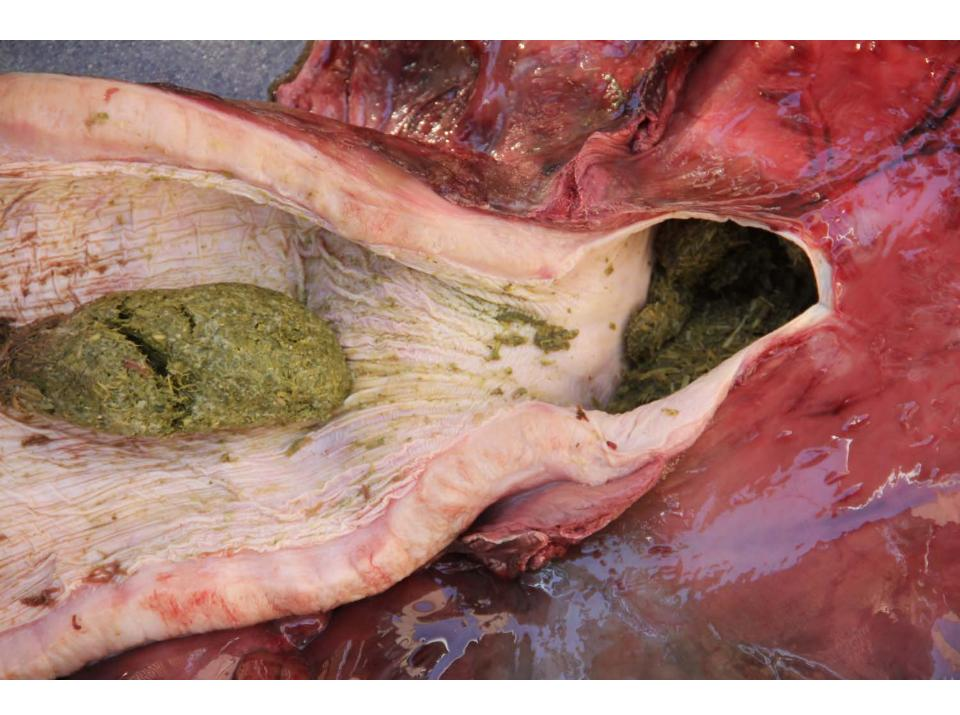

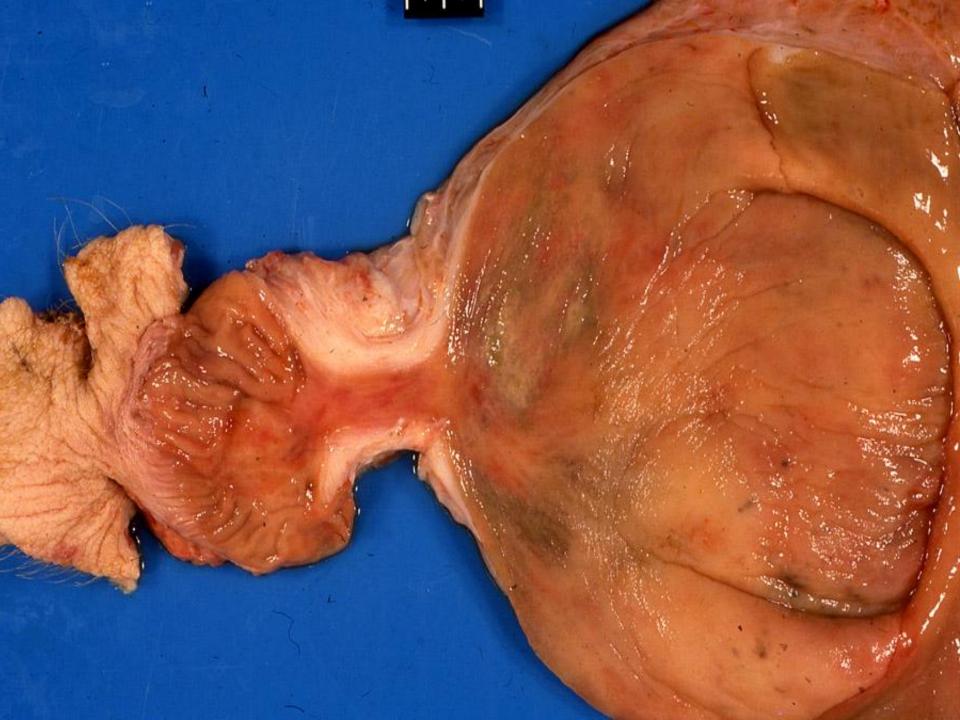

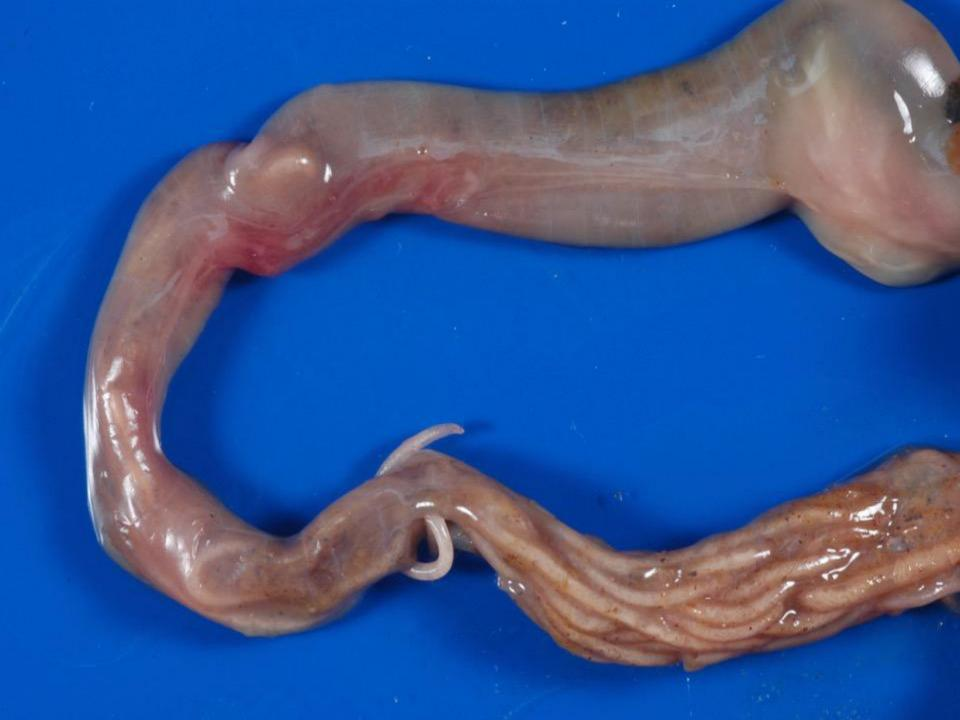

# OBSTRUCTION

\* Physical

\* Functional



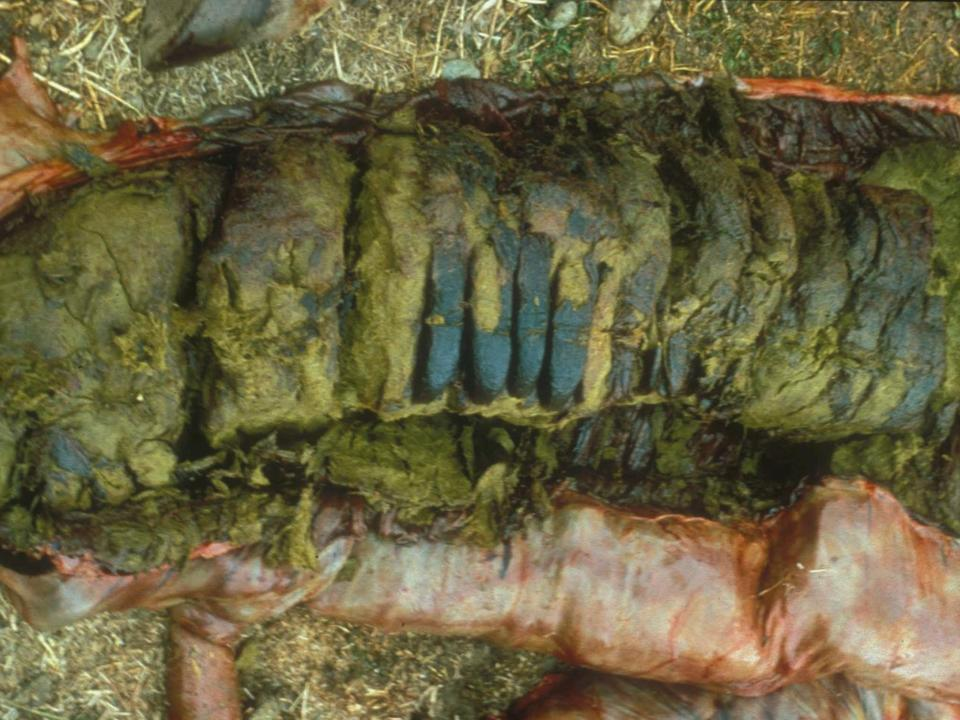

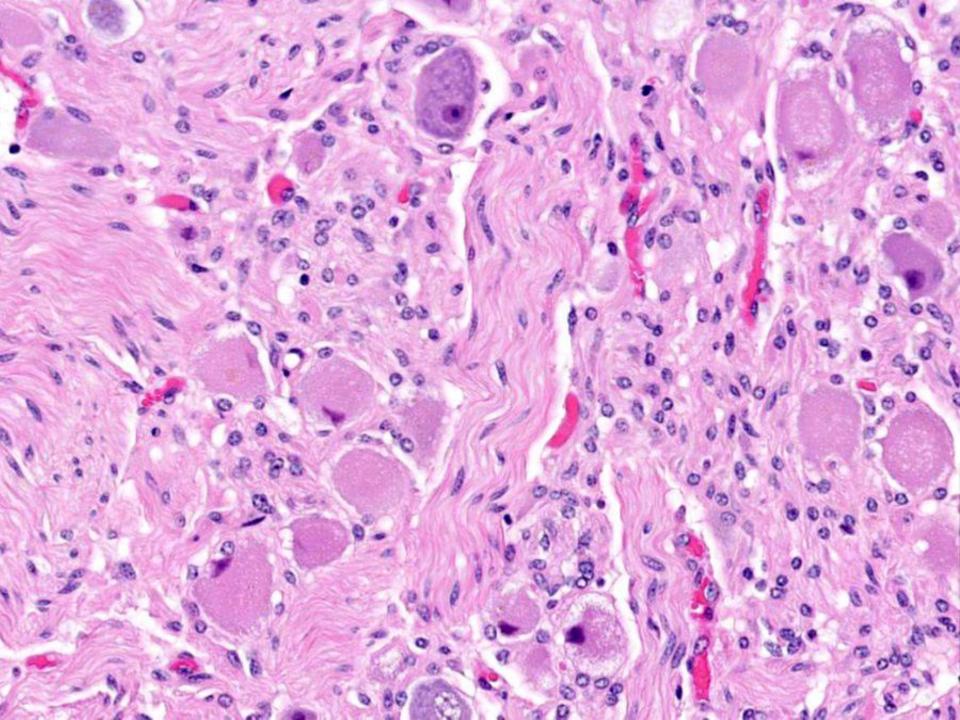

# Main disease processes

- 1-Inflammation
- 2-Degeneration
- 3-Growth disorders
- 4-Developmental

### **NEOPLASIA**

Primary

Metastasis (less common)

Adenomas, polyps

Carcinomas, adenocarcinomas

Neuroendocrine (carcinoids)

- Fibrosarcoma

Lymphosarcoma

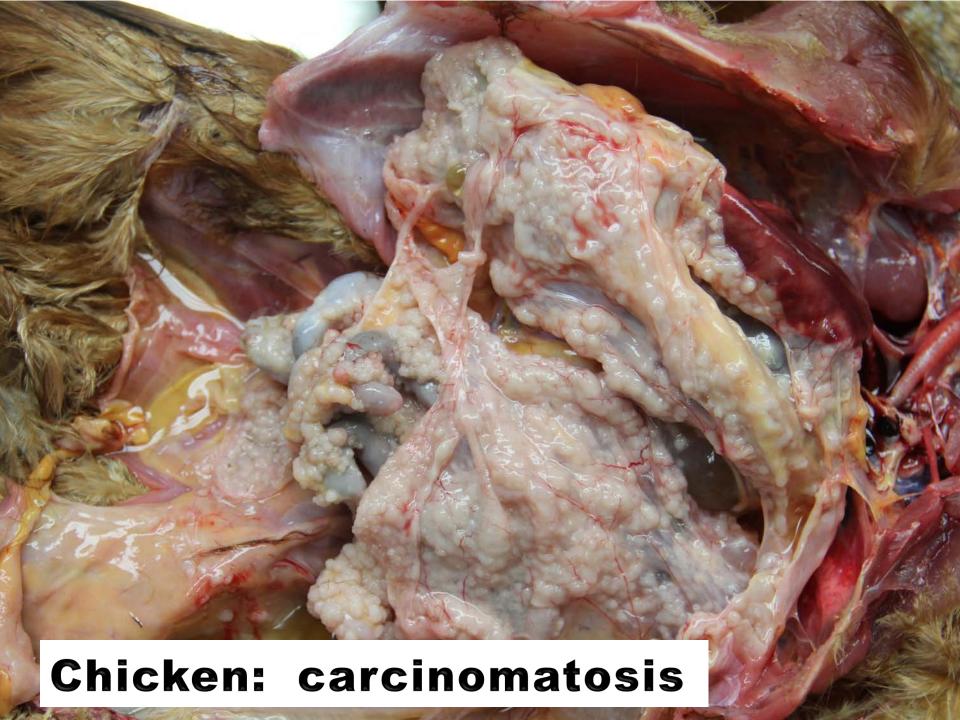

### Dog: carcinoma

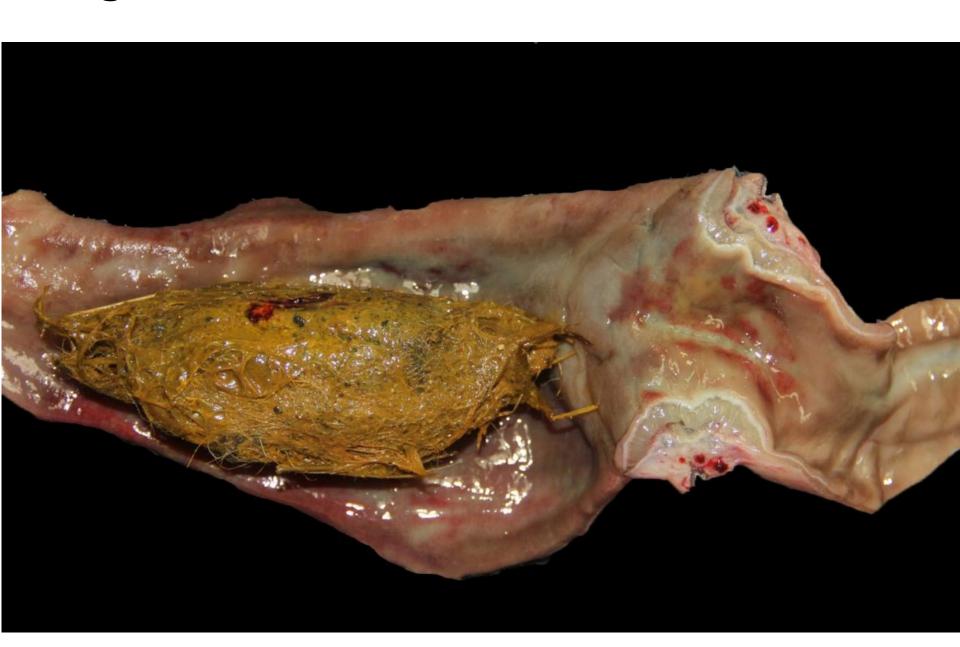

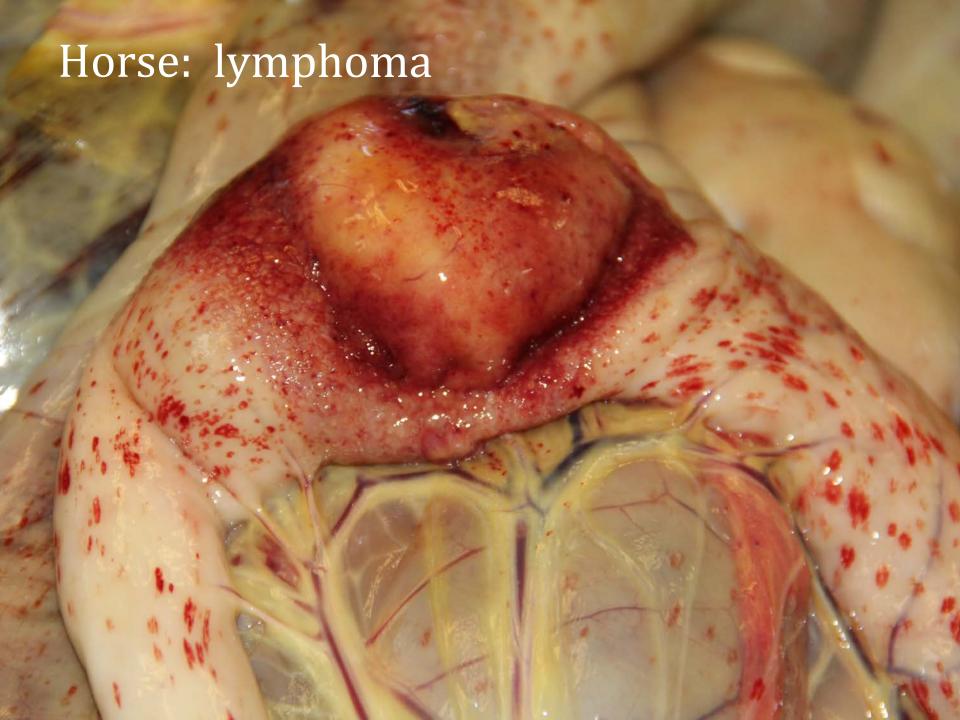

# Main disease processes

- 1-Inflammation
- 2-Degeneration
- 3-Growth disorders
- 4-Developmental

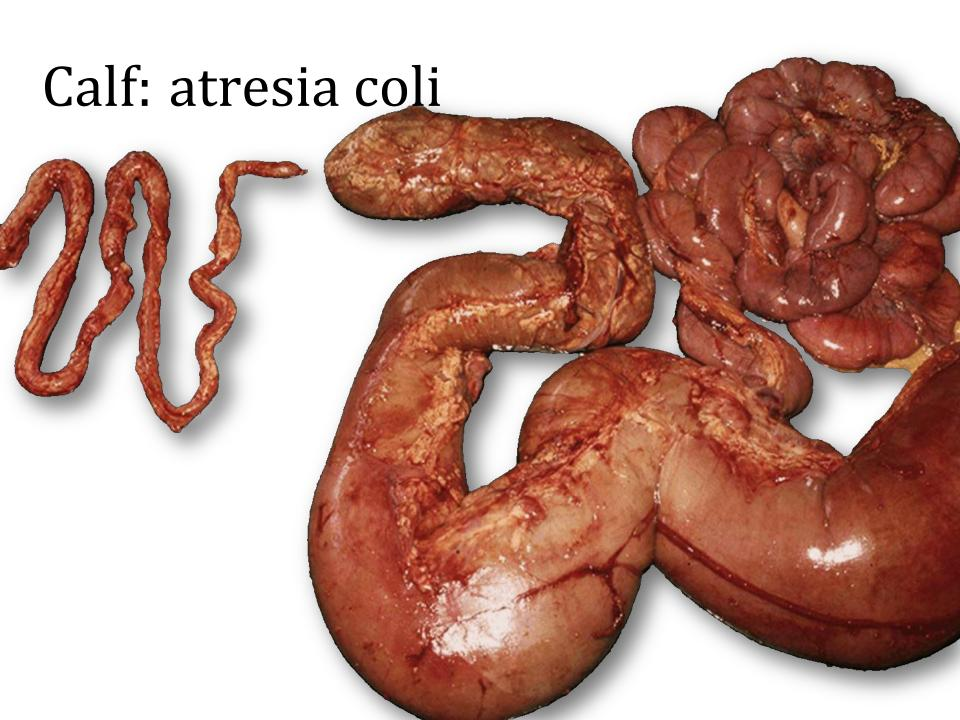

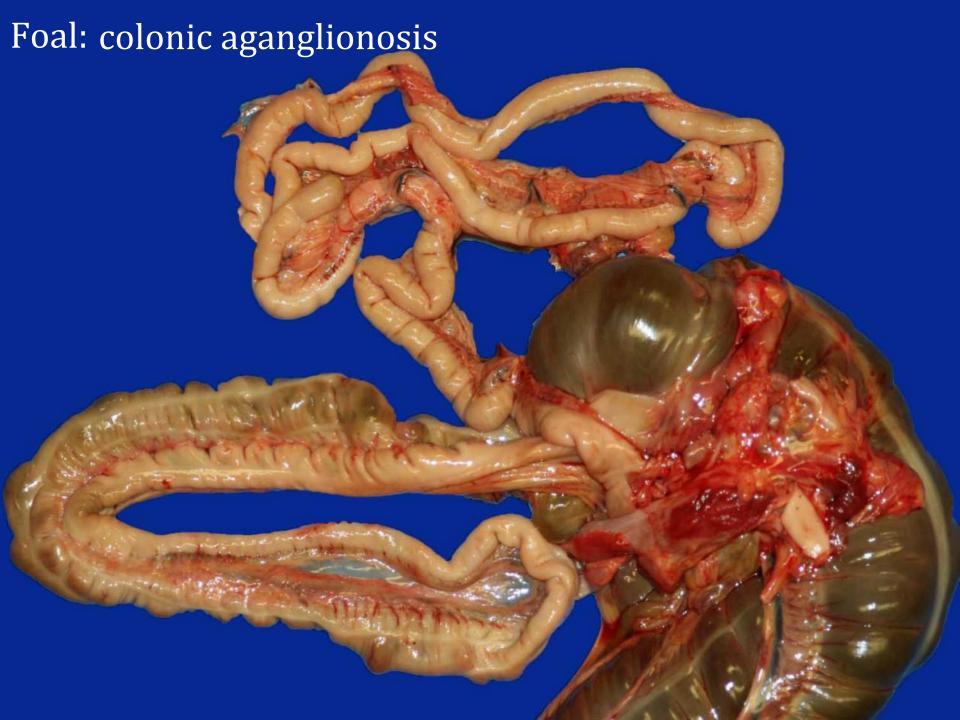

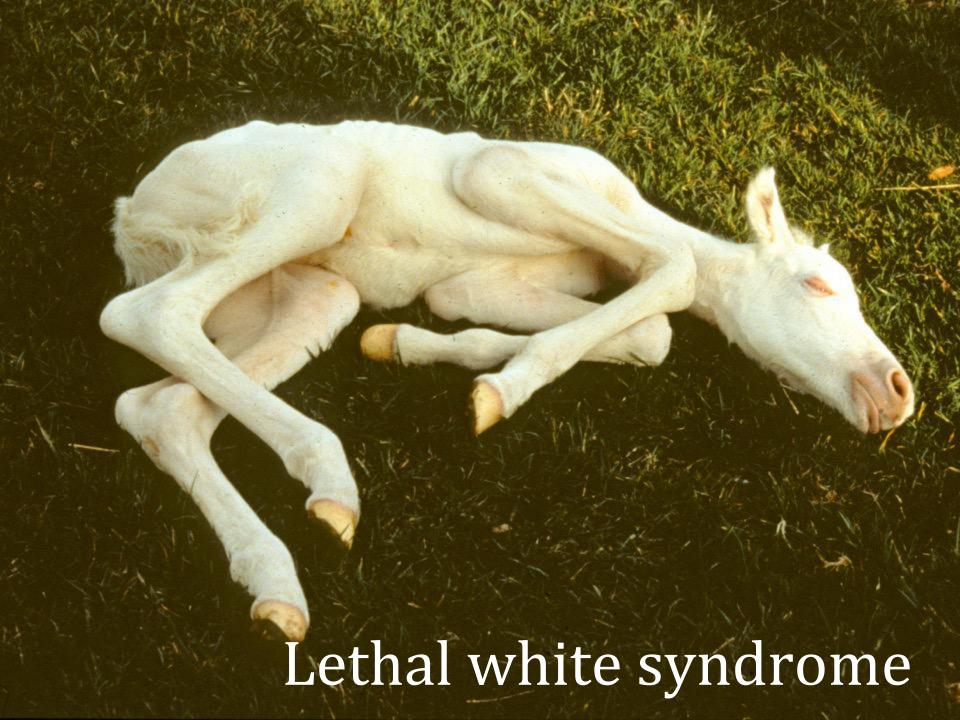

# Main disease processes

- 1-Inflammation
- 2-Degeneration3-Growth disorders
- 4 Developmental

#### COMMON RESPONSES OF THE INTESTINE TO DISEASE

- 1-Villus blunting/atrophy
- 2-Vilus fusion
- 3-Epithelial necrosis
- 4-Lamina propria necrosis
- 5-Thrombosis
- 6-Pseudomembranes
- 7-Volcano lesions
- 8-Submucosal edema
- 9-Dilated lymphatics
- 10-Hemorrhage
- 11-Crypt dilation/necrosis/cryptitis
- 12-Mucosal experplasia
- 13-Bacteria/parasites/fungi
- 14-Neoplasia

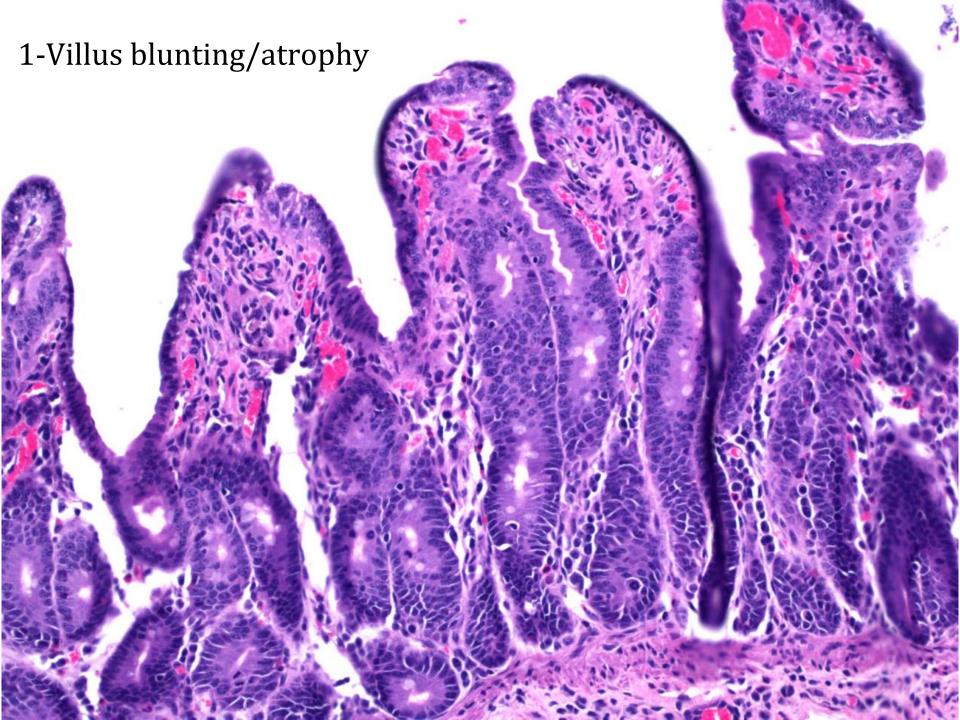

### 2-Vilus fusion

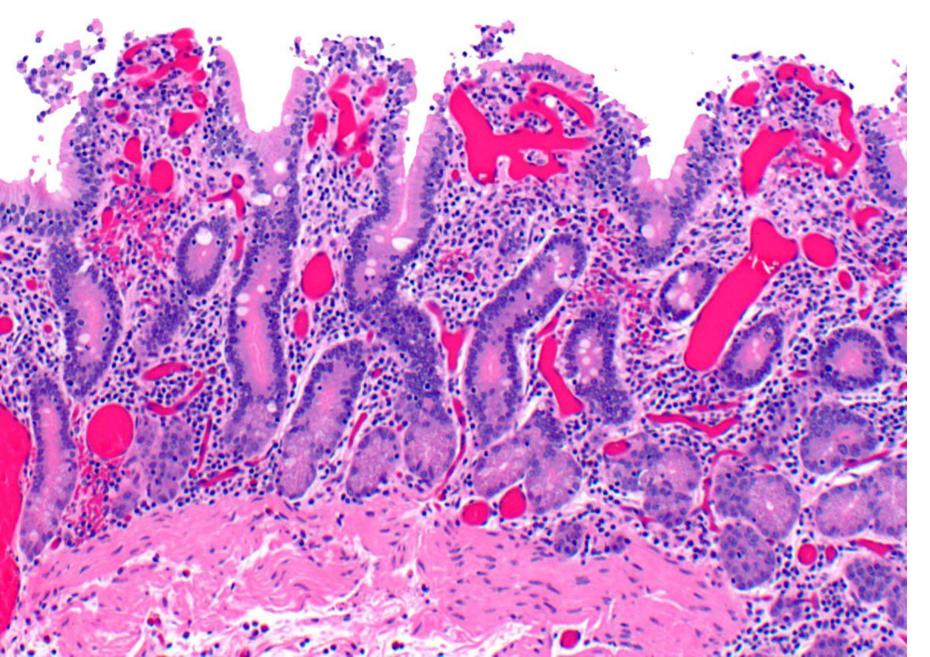

### 3-Epithelial necrosis

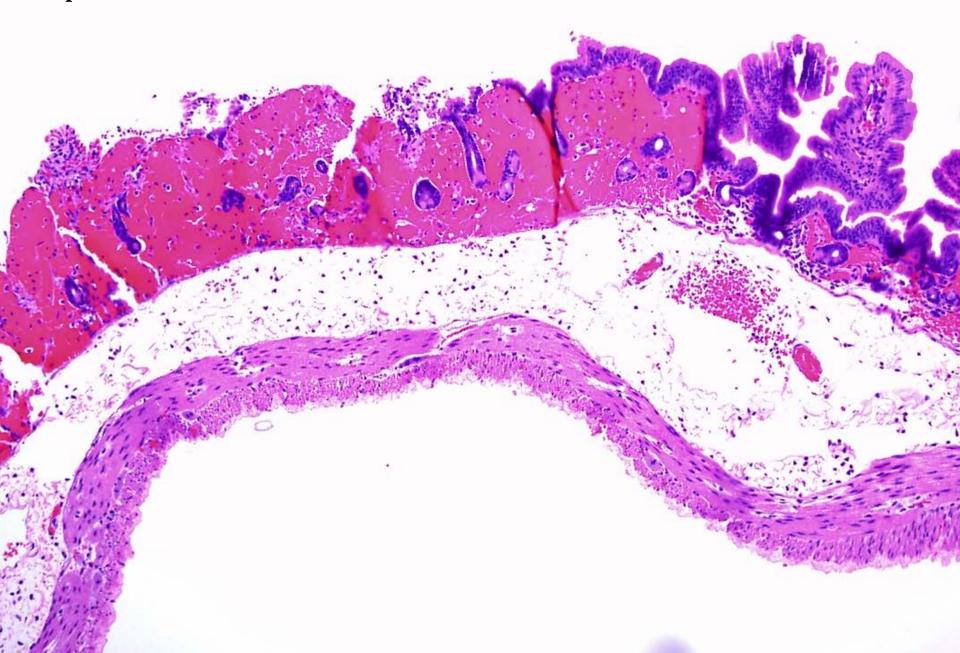

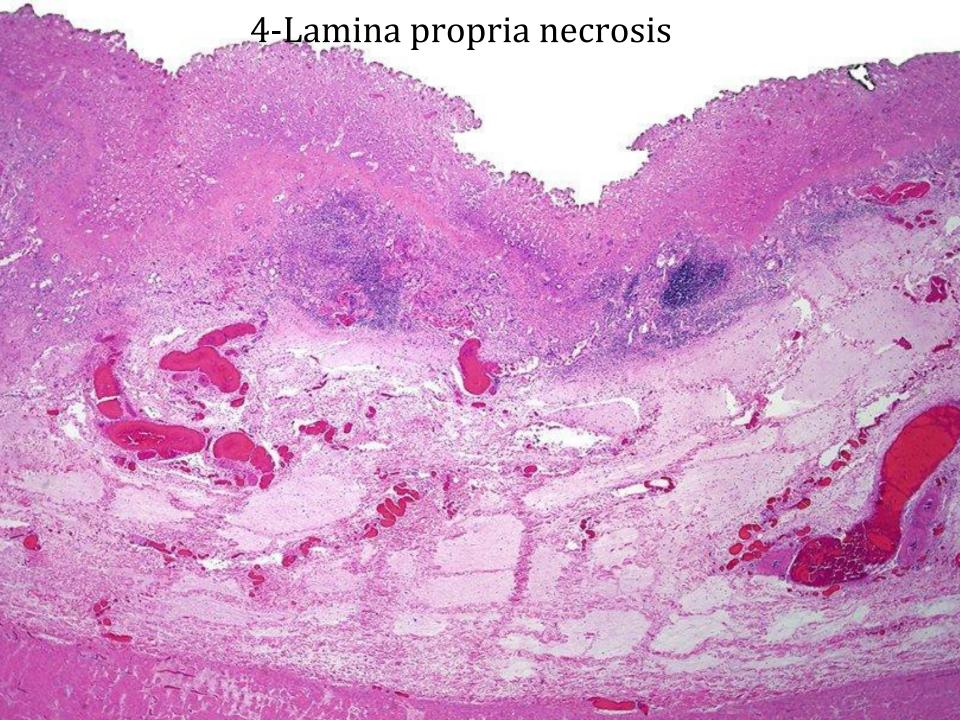

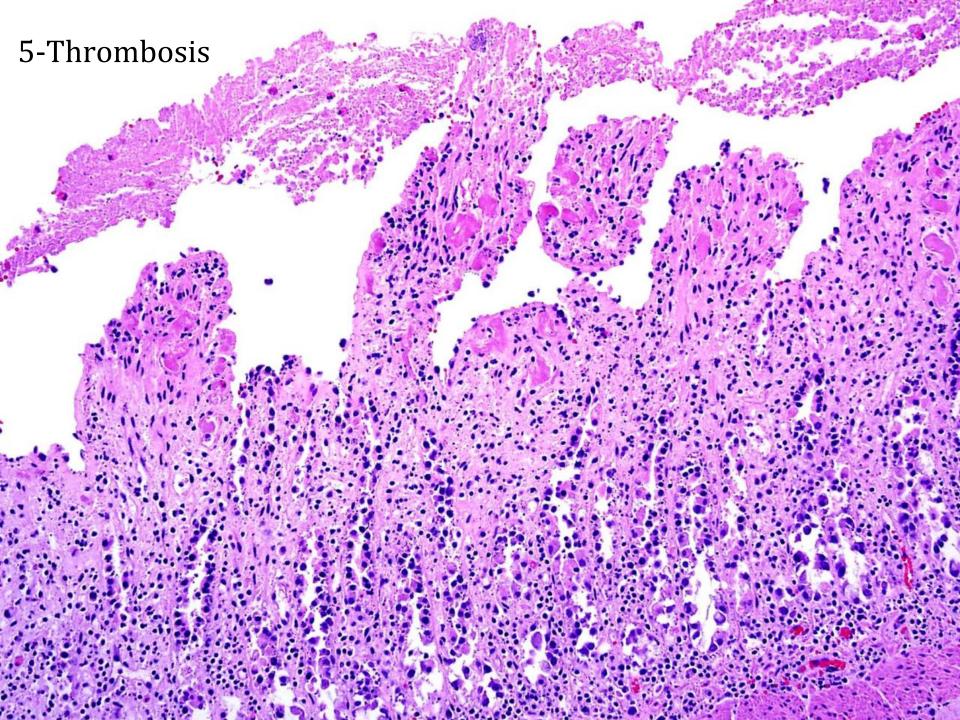

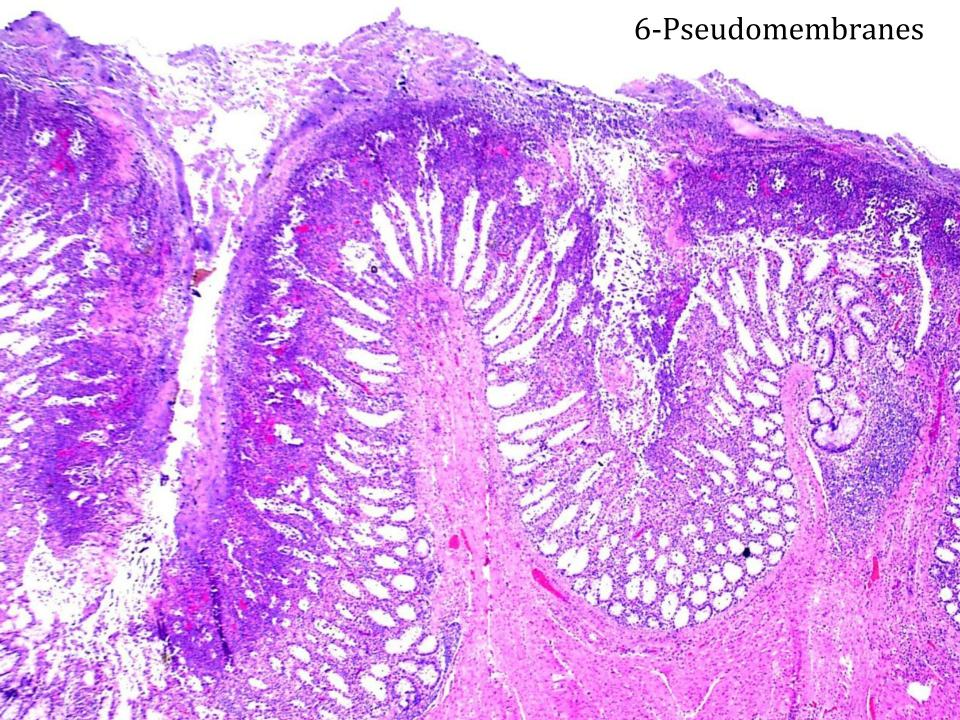

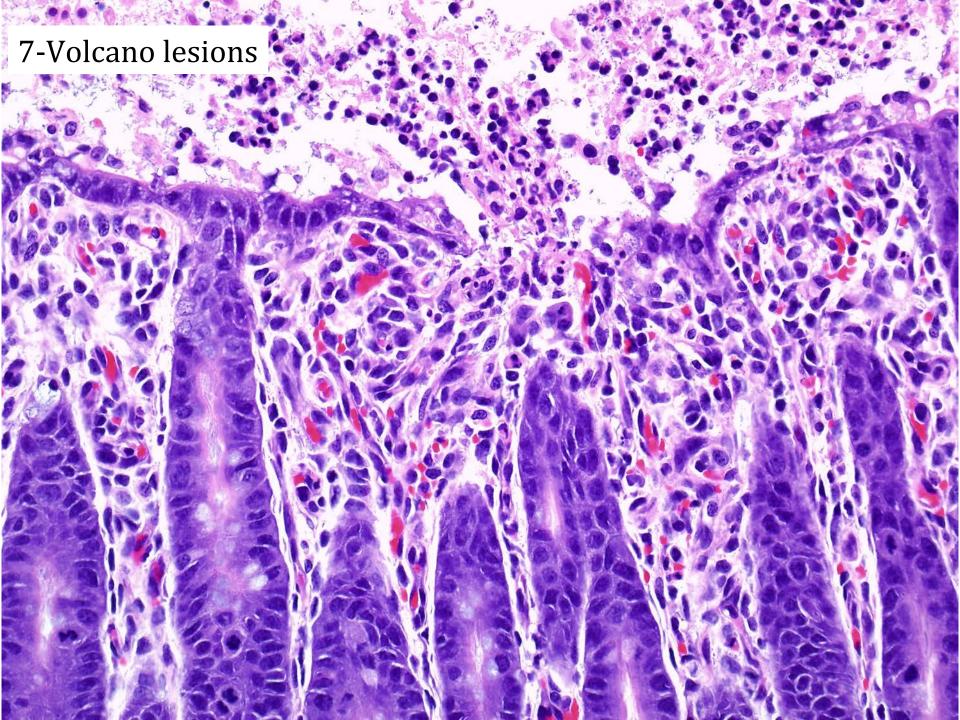

#### 8-submucosal edema

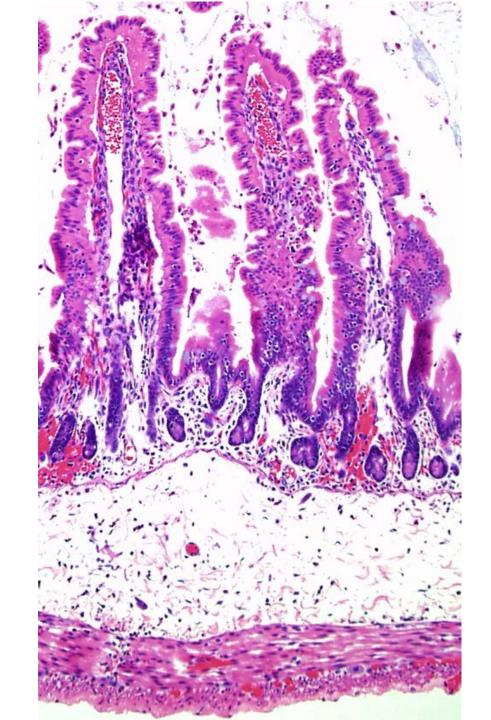

### 9-Dilated lymphatics

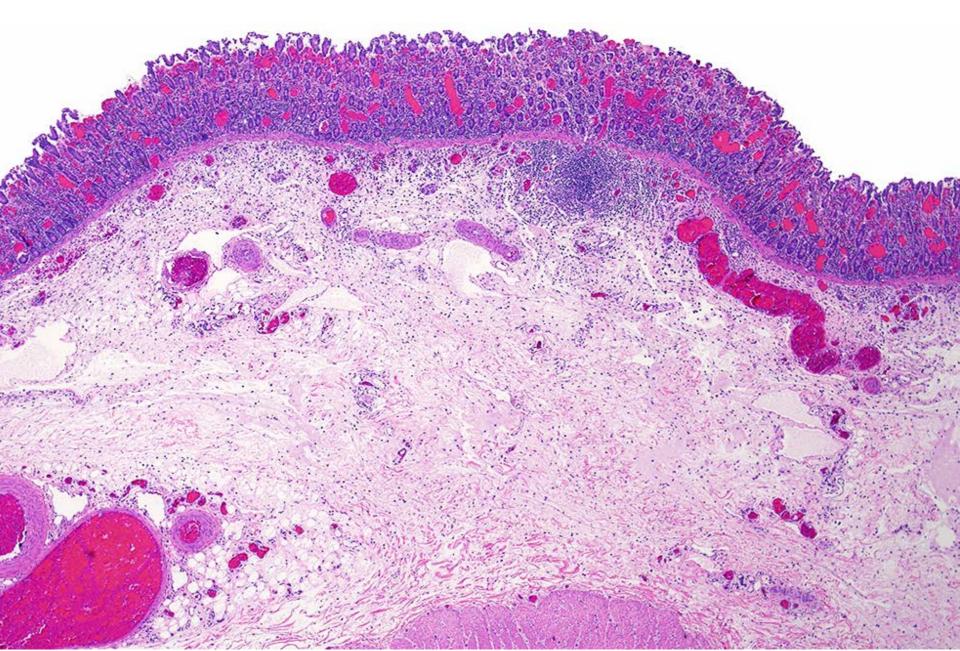

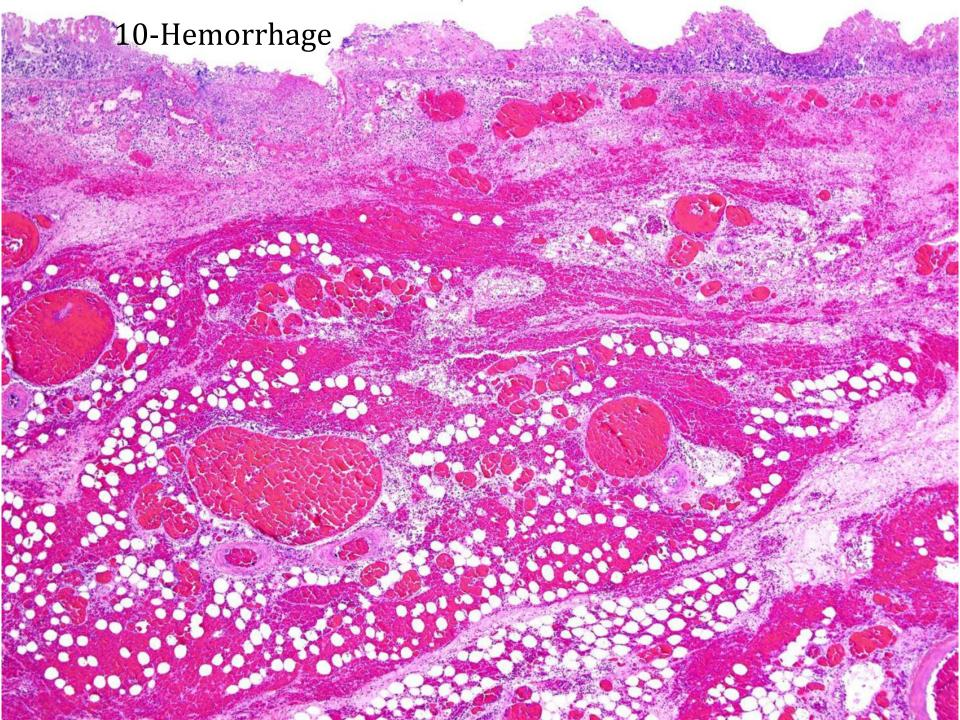

# 11-Crypt dilation/necrosis/cryptitis

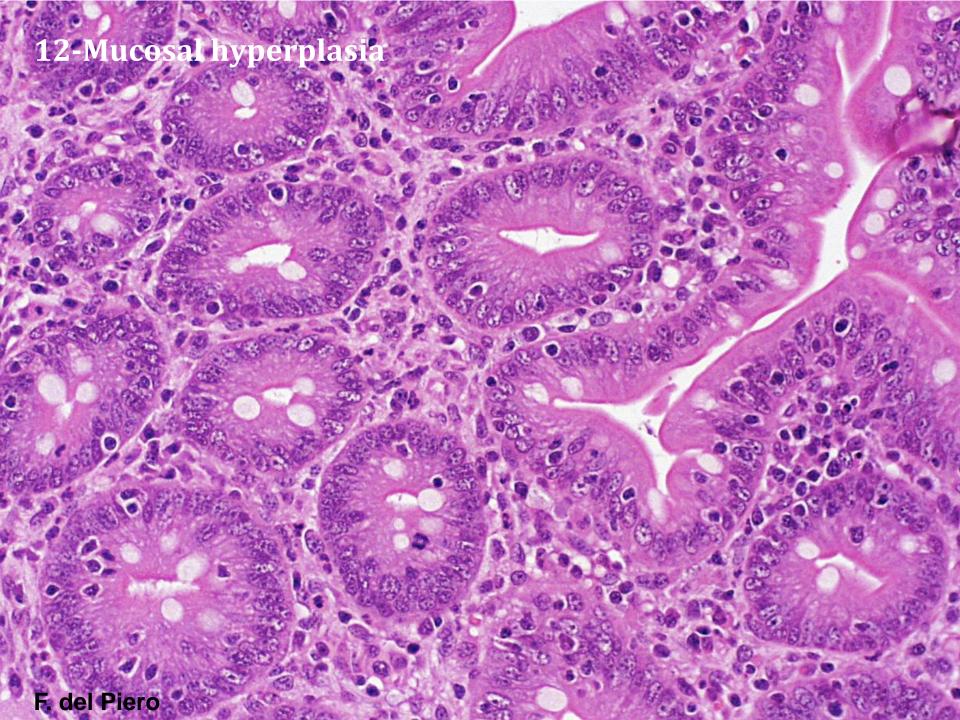

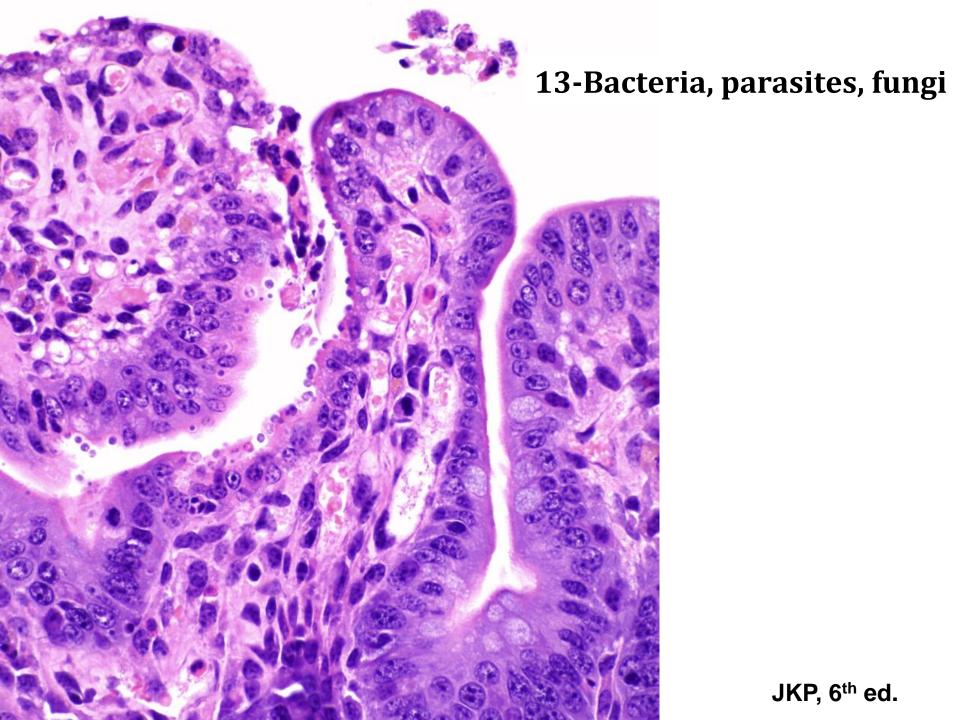

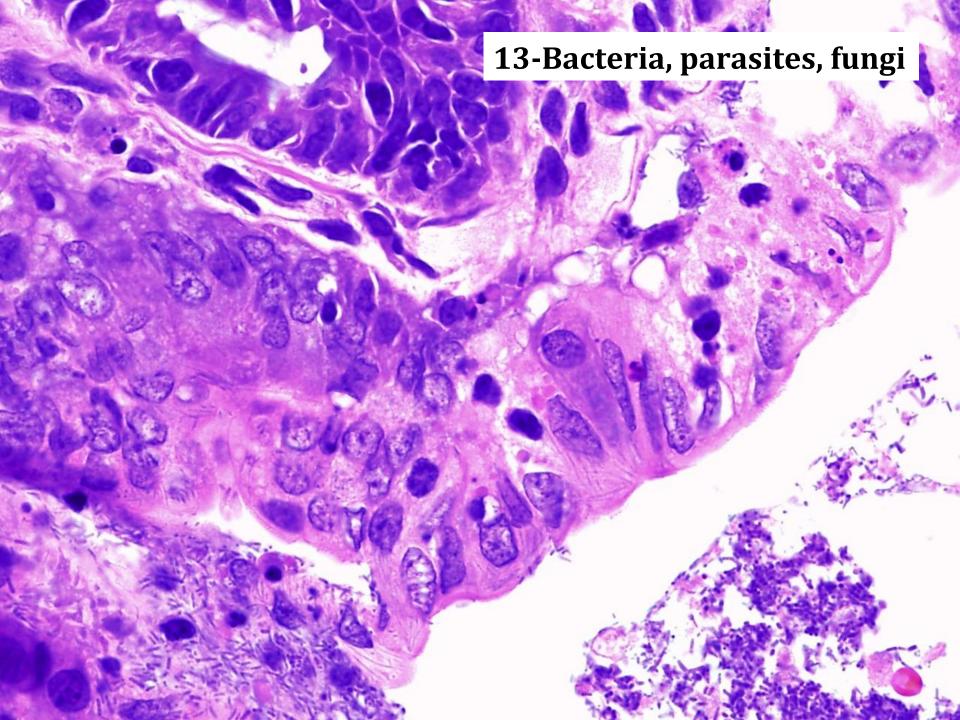

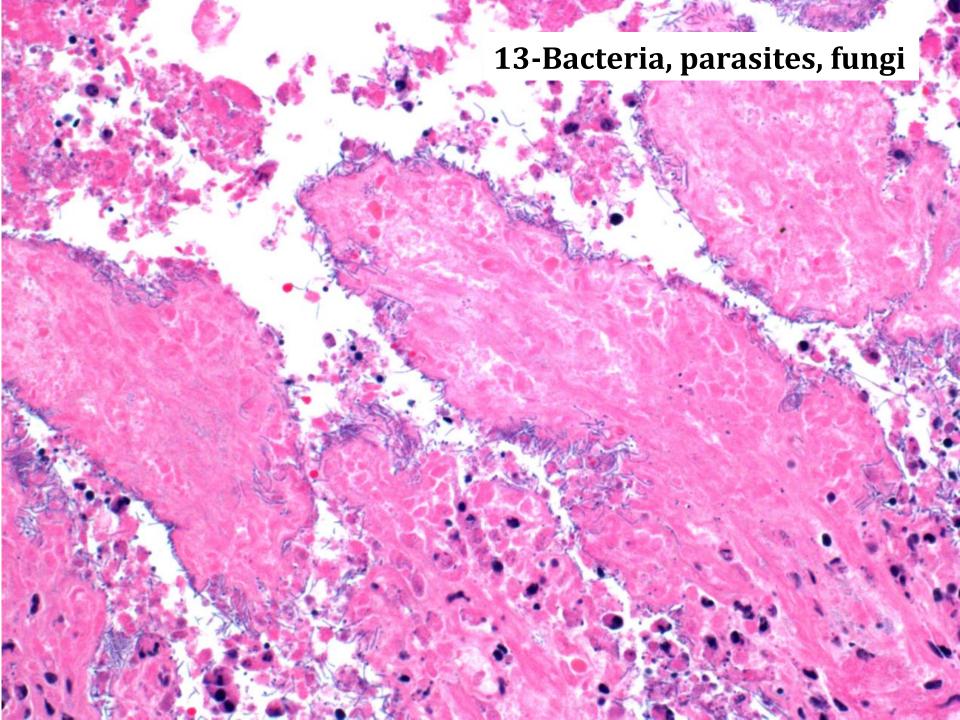

# 14-Neoplasia

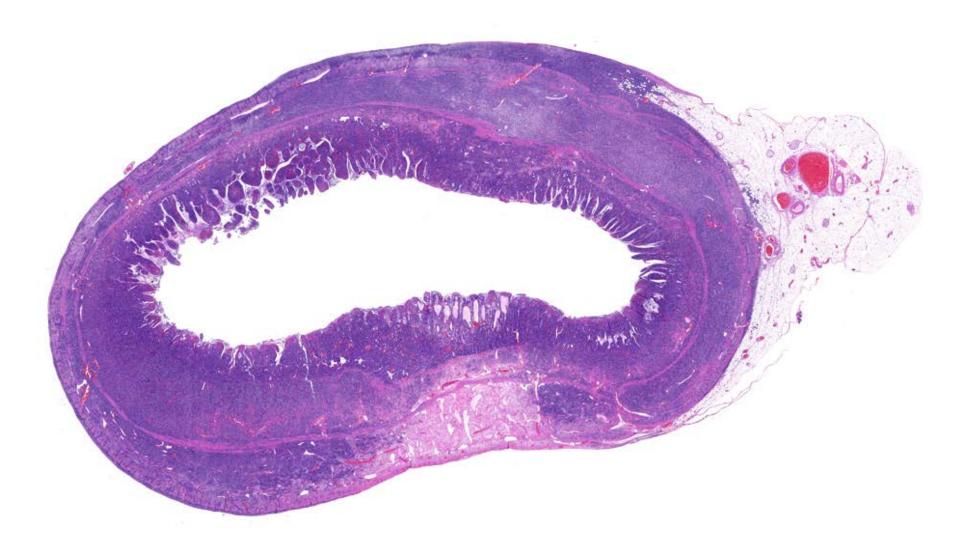

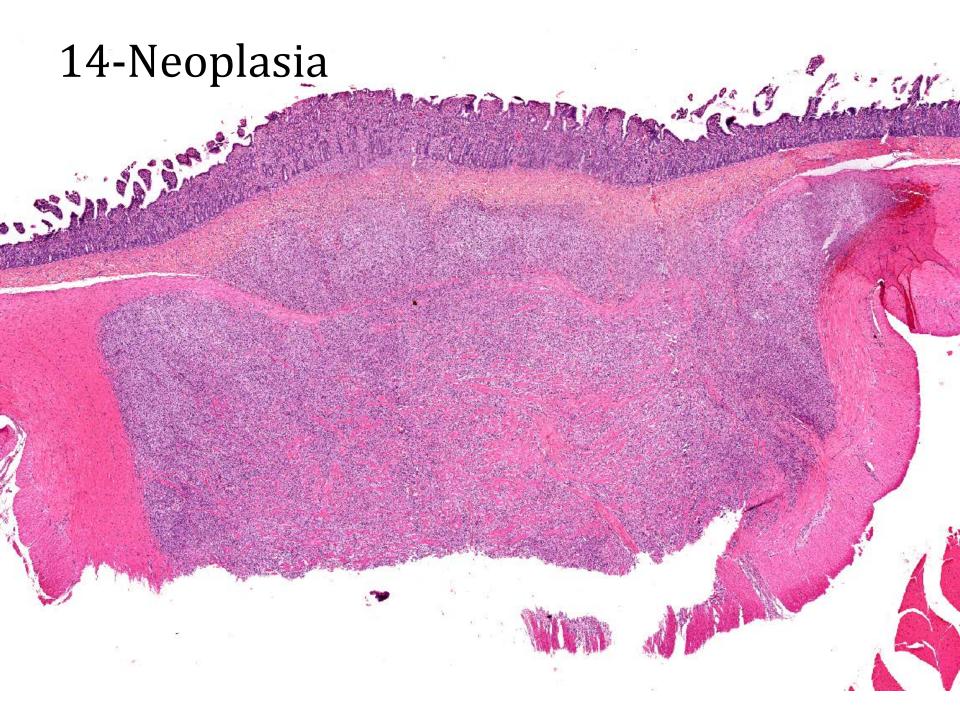

### COMMON RESPONSES OF THE INTESTINE TO DISEASE

- 1-Villus blunting/atrophy
- 2-Vilus fusion
- 3-Epithelial necrosis
- 4-Lamina propria necrosis
- 5-Thrombosis
- 6-Pseudomembranes
- 7-Volcano lesions
- 8-Submucosal edema
- 9-Dilated lymphatics
- 10-Hemorrhage
- 11-Crypt dilation/necrosis/cryptitis
- 12-Mucosal experplasia
- 13-Bacteria/parasites/fungi
- 14-Neoplasia

- 1-Livor mortis
- 2-Pseudomelanosis
- 3-Agonal intussusception
- 4-Hemomelasma ilei
- 5-Tiger-striping (yastric and large-intestine mucosa)
- 6-Lymphoid tissue
- 7-Post-mortem decomposition

### 1-Livor mortis

- 2-Pseudomelanosis
- 3-Agonal intussusception
- 4-Hemomelasma ilei
- 5-Tiger-striping (gastric and large-intestine mucosa)
- 6-Lymphoid tissue
- 7-Post-mortem decomposition

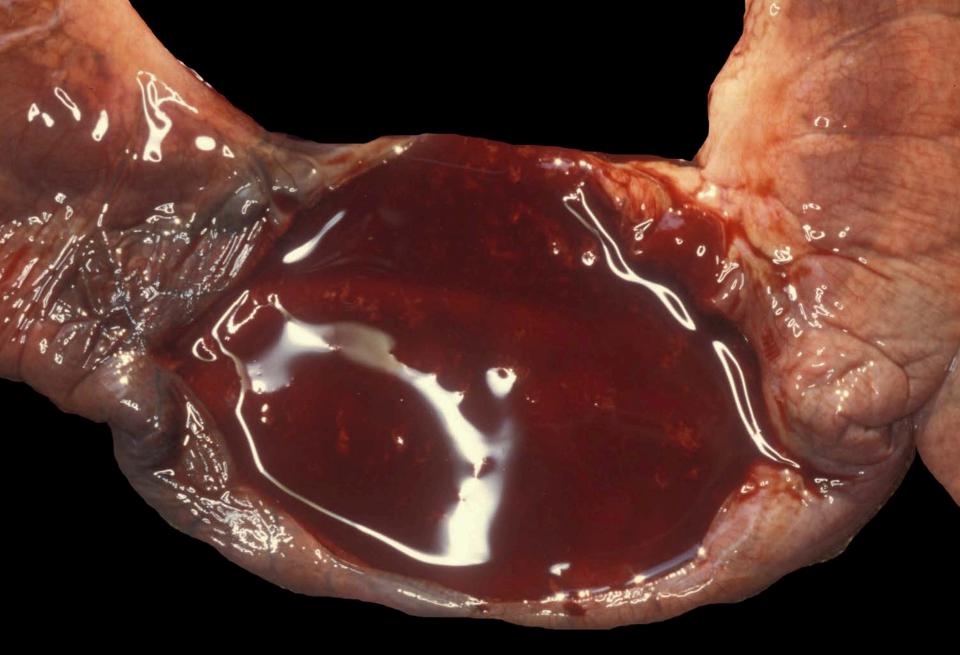

1-Livor mortis

2-Pseudomelanosis

3-Agonal intussusception

4-Hemomelasma ilei

5-Tiger-striping (gastric and large-intestine mucosa)

6-Lymphoid tissue

7-Post-mortem decomposition

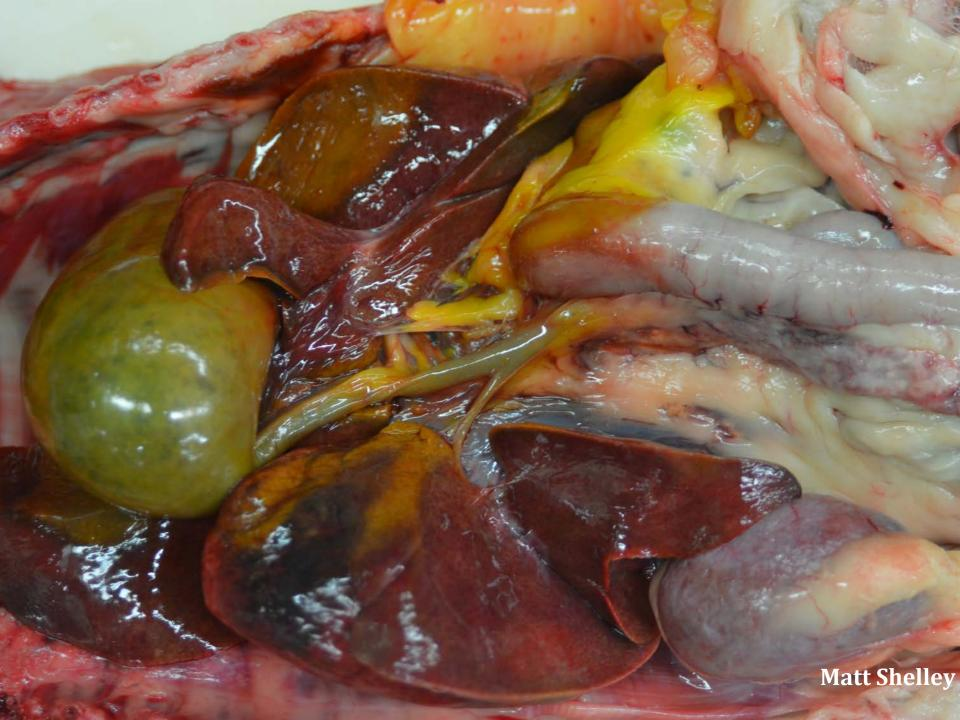

1-Livor mortis

2-Pseudomelanosis

3-Agonal intussusception

4-Hemomelasma ilei

5-Tiger-striping (gastric and large-intestine mucosa)

6-Lymphoid tissue

7-Post-mortem decomposition

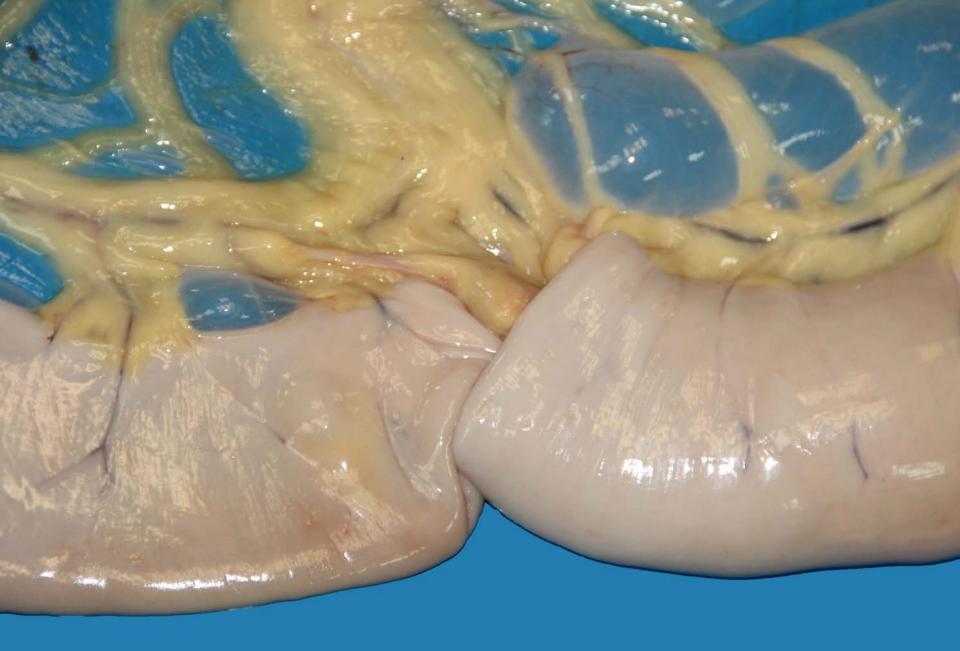

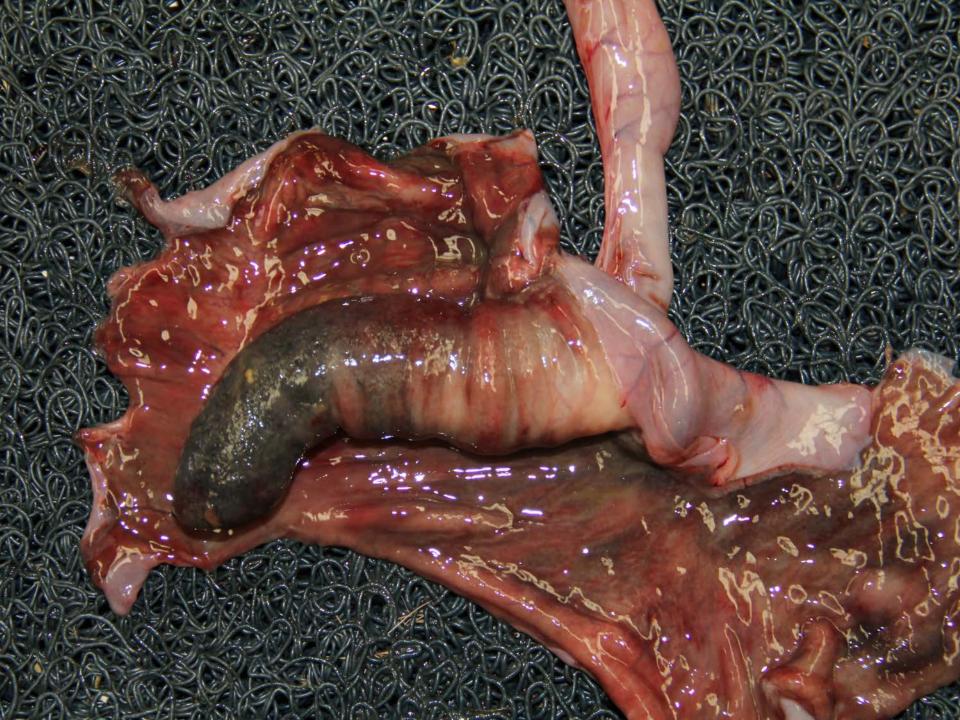

- 1-Livor mortis
- 2-Pseudomelanosis
- 3-Agonal intussusception
- 4-Hemomelasma ilei
- 5-Tiger-striping (gastric and large-intestine mucosa)
- 6-Lymphoid tissue
- 7-Post-mortem decomposition

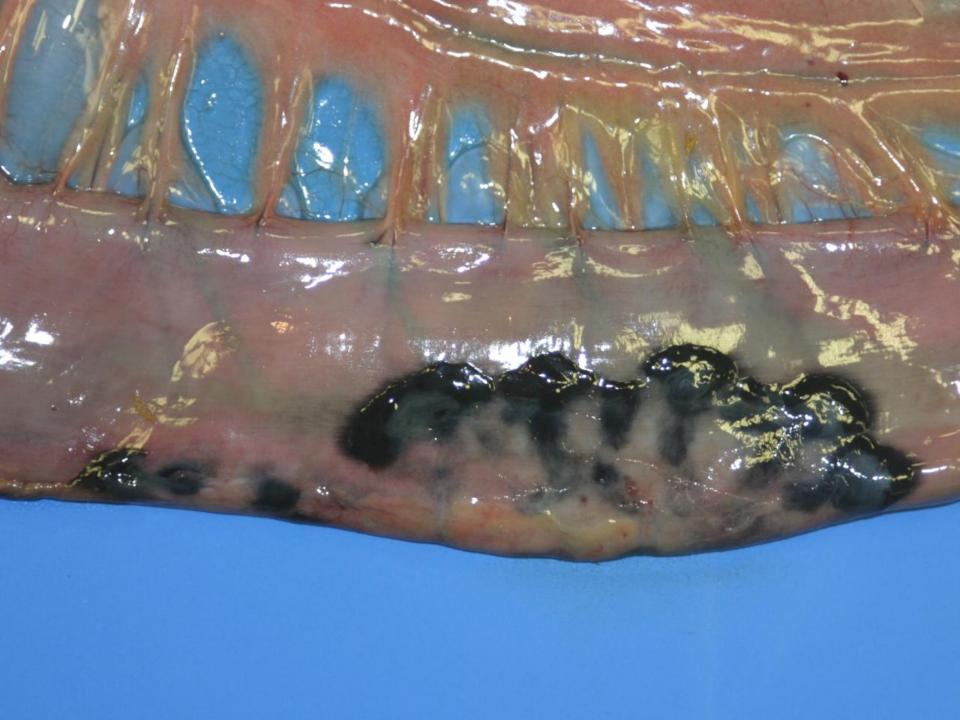

1-Livor mortis

2-Pseudomelanosis

3-Agonal intussusception

4-Hemomelasma ilei

5-Tiger-striping (gastric and large-intestine mucosa)

6-Lymphoid tissue

7-Post-mortem decomposition

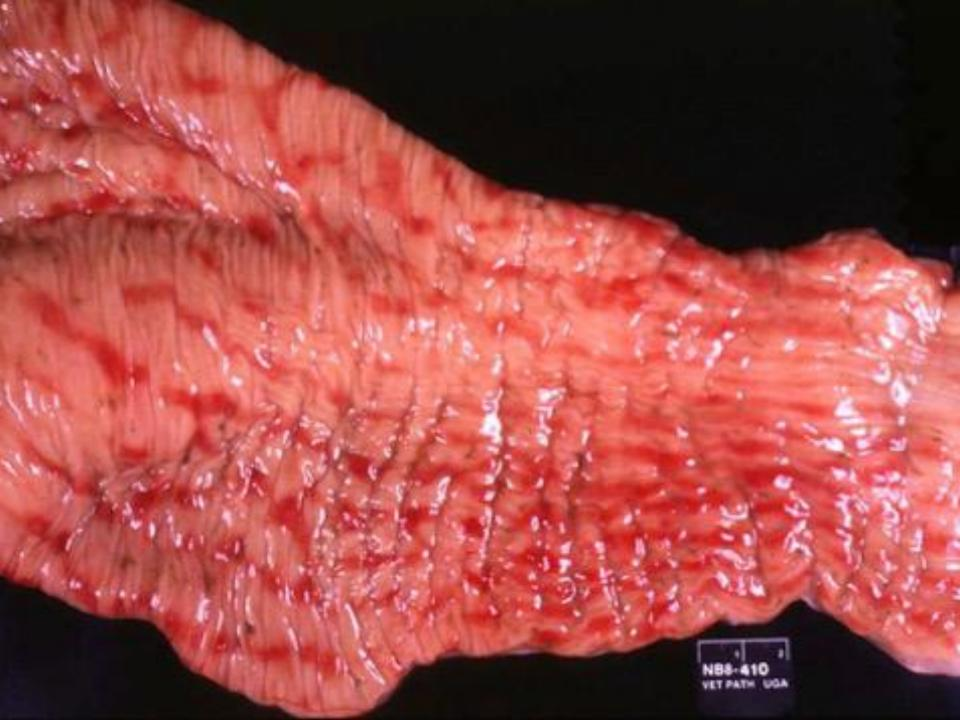

- 1-Livor mortis
- 2-Pseudomelanosis
- 3-Agonal intussusception
- 4-Hemomelasma ilei
- 5-Tiger-striping (gastric and large-intestine mucosa)
- 6-Lymphoid tissue
- 7-Post-mortem decomposition

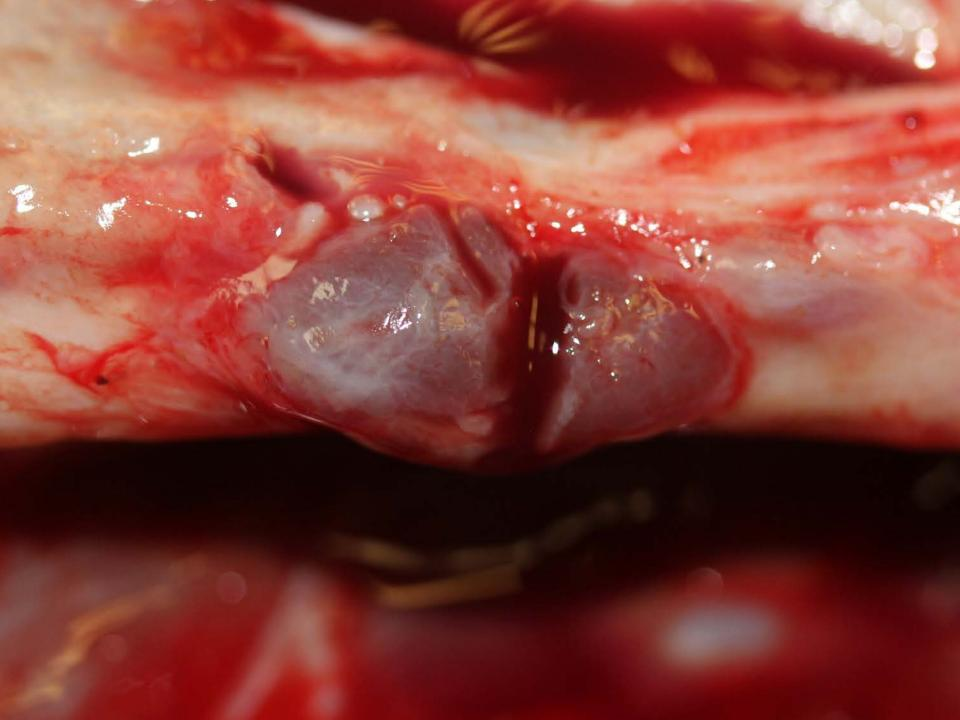

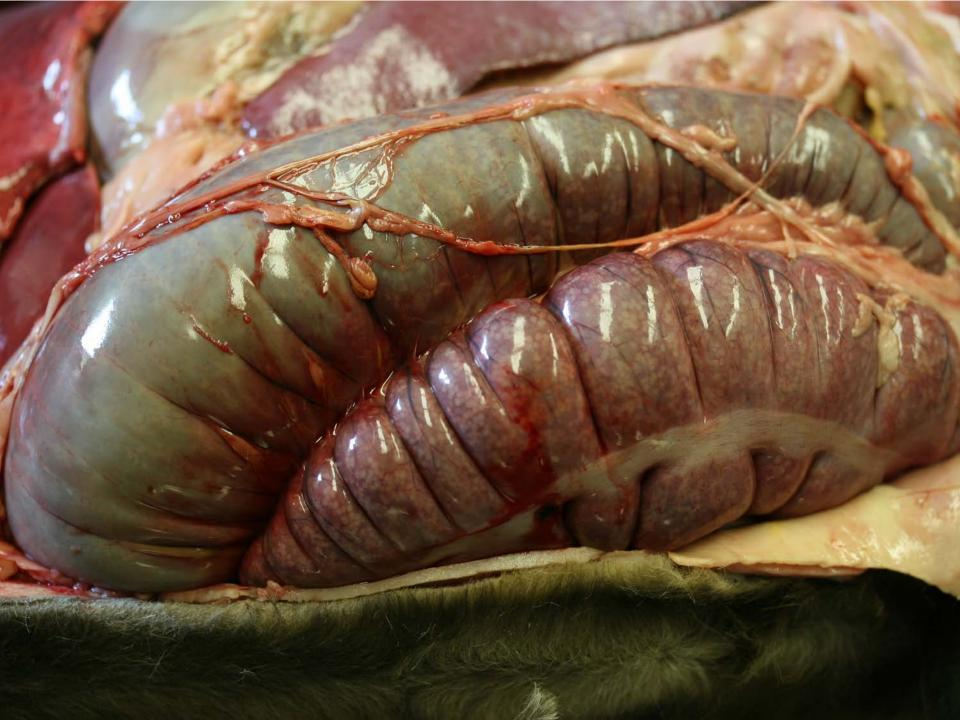

- 1-Livor mortis
- 2-Pseudomelanosis
- 3-Agonal intussusception
- 4-Hemomelasma ilei
- 5-Tiger-striping (gastric and large-intestine mucosa)
- 6-Lymphoid tissue
- 7-Post-mortem decomposition

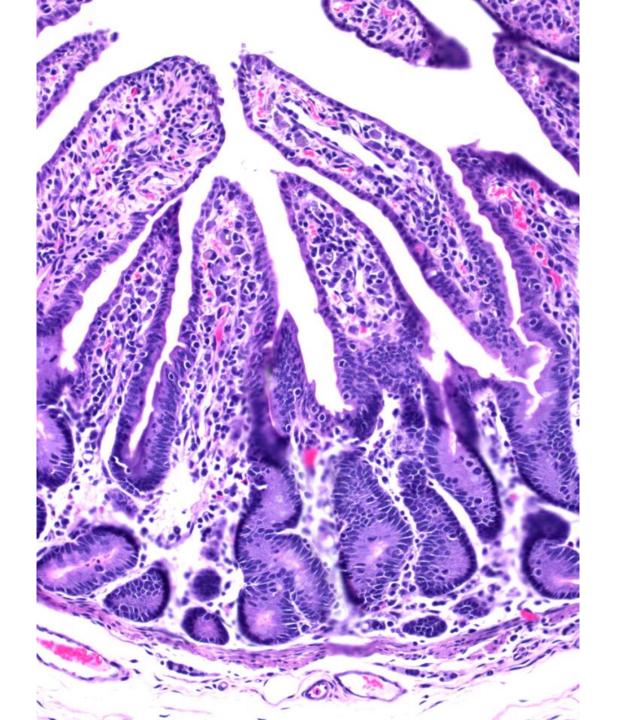

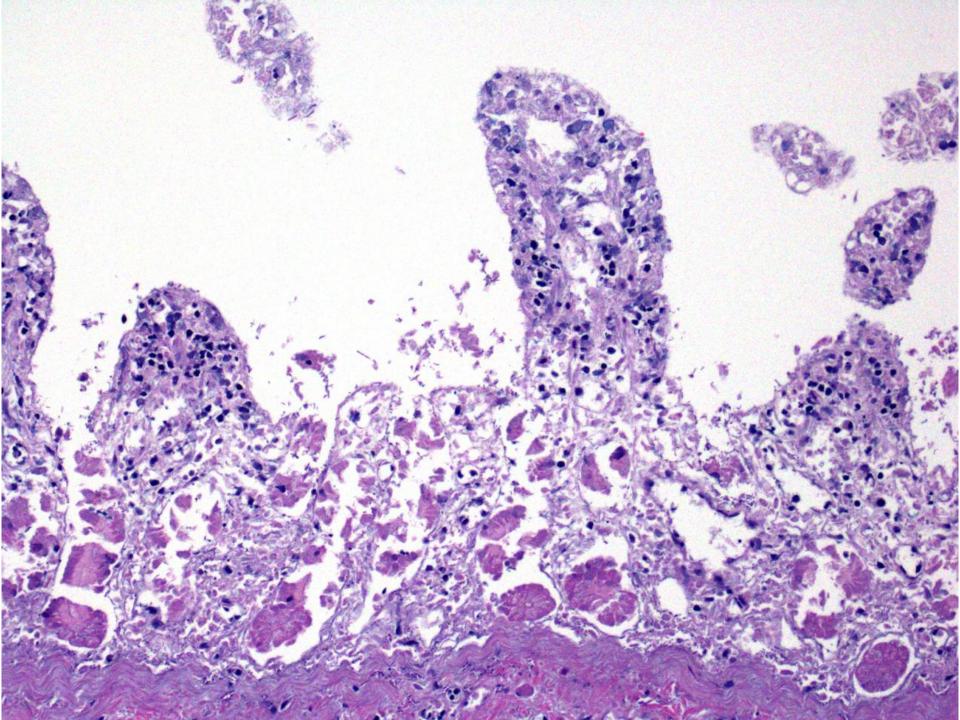

- 1-Livor mortis
- 2-Pseudomelanosis
- 3-Agonal intussusception
- 4-Hemomelasma ilei
- 5-Tiger-striping (gustric and large-intestine mucosa)
- 6 Lymphoid tissue
- 7-Post-mortem decomposition

