Sm intestine – fibrinous necrotizing (diphtheritic) enteritis –
BVD pestivirus and *Salmonella enterica*



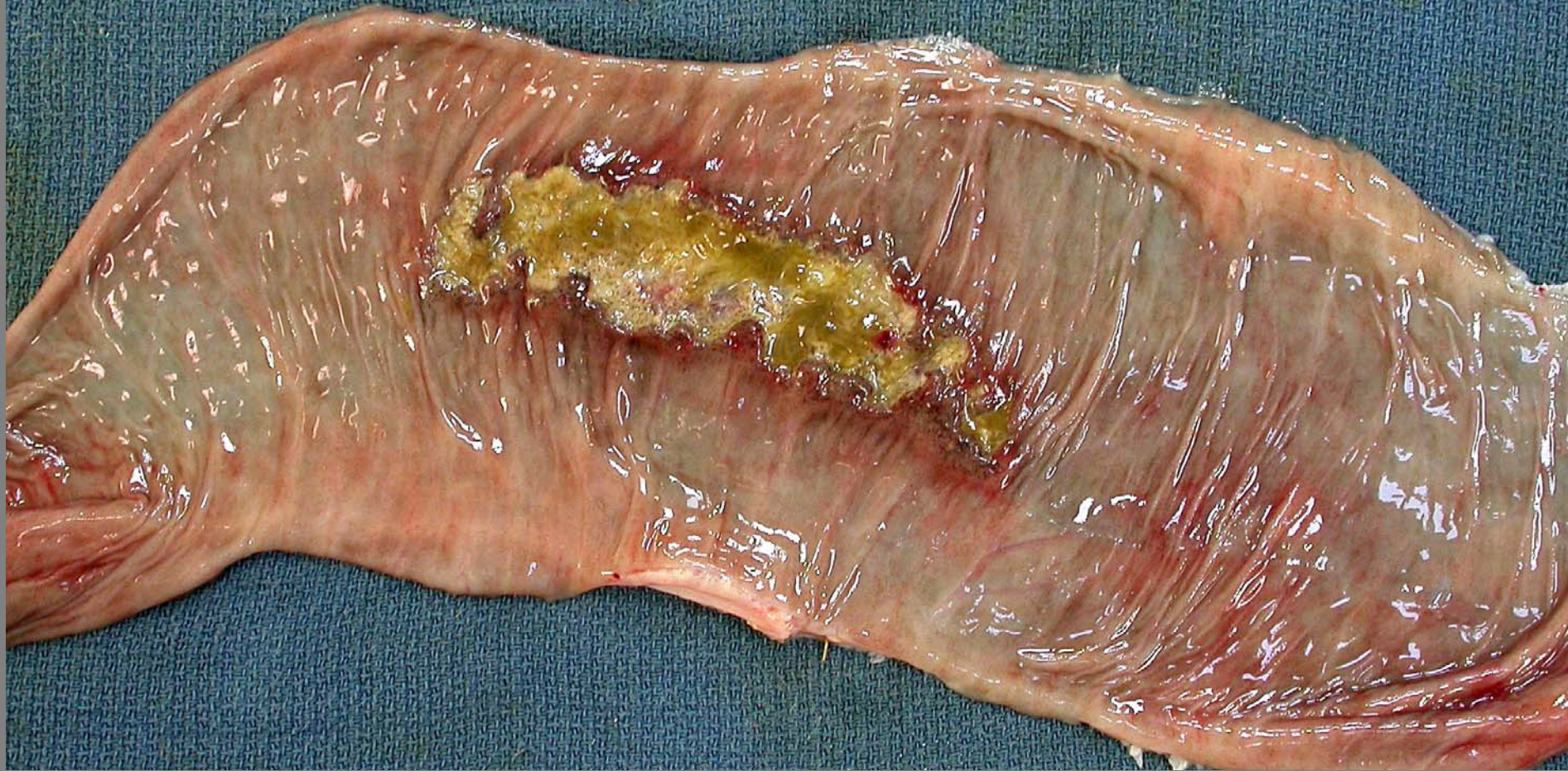

**Sm intestine – Payer's patch necrosis *Salmonella enterica*
(in S.Africa this is classic MCF – Dr. Jardine personal comm.)**



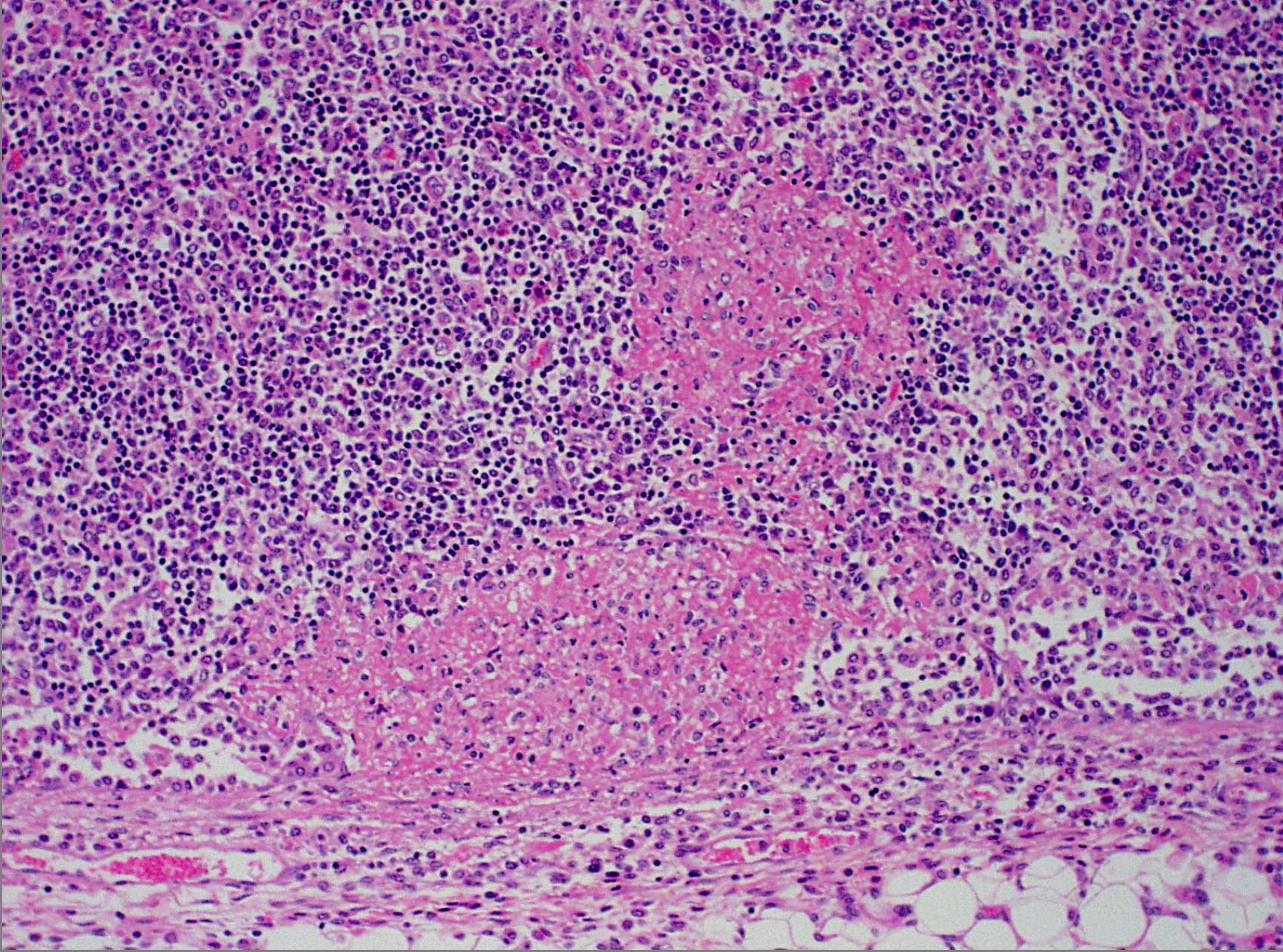

Mesenteric lymph node – necrosis - *Salmonella enterica*



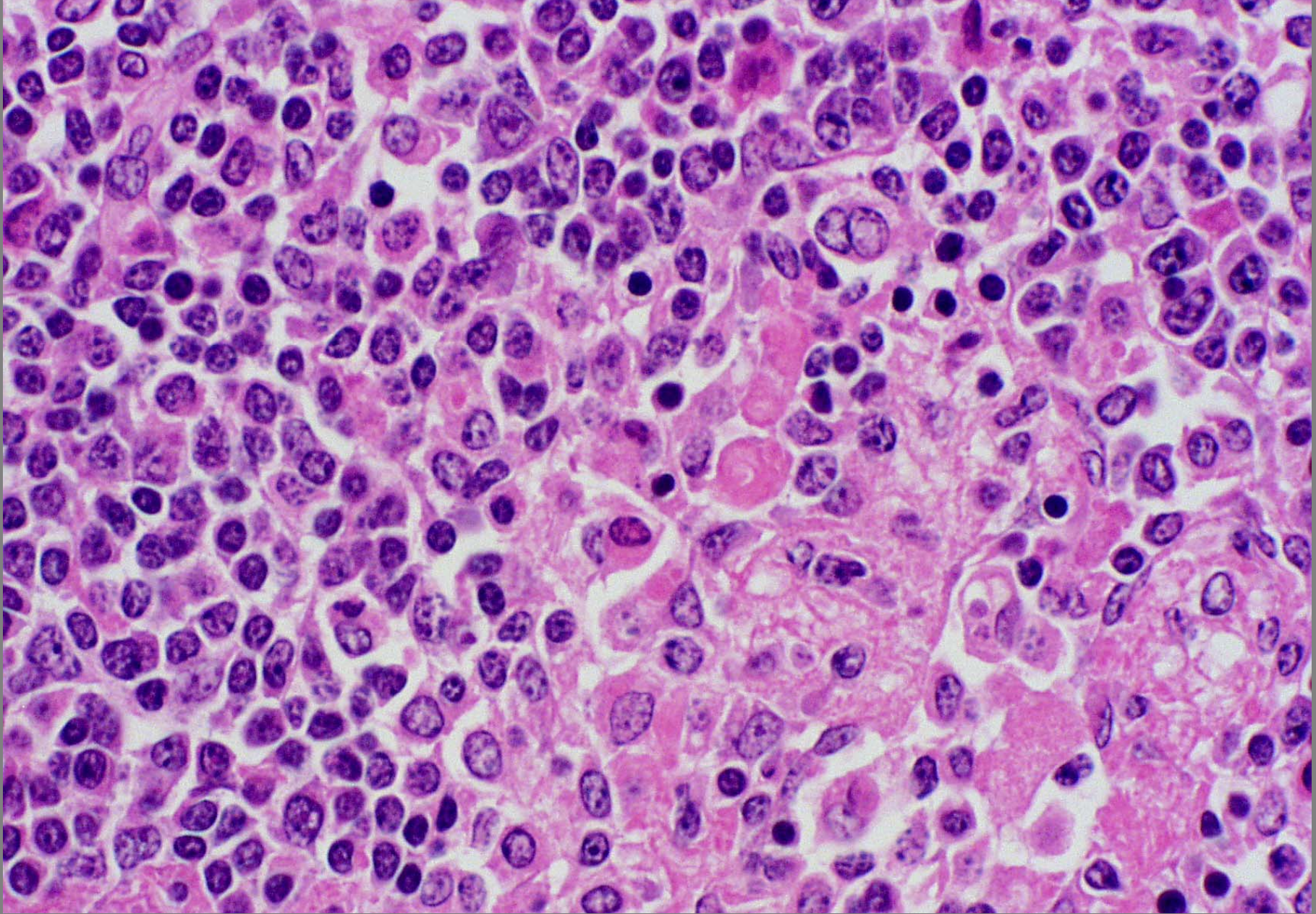

Mesenteric lymph node – reactive with fibrin - *Salmonella enterica*



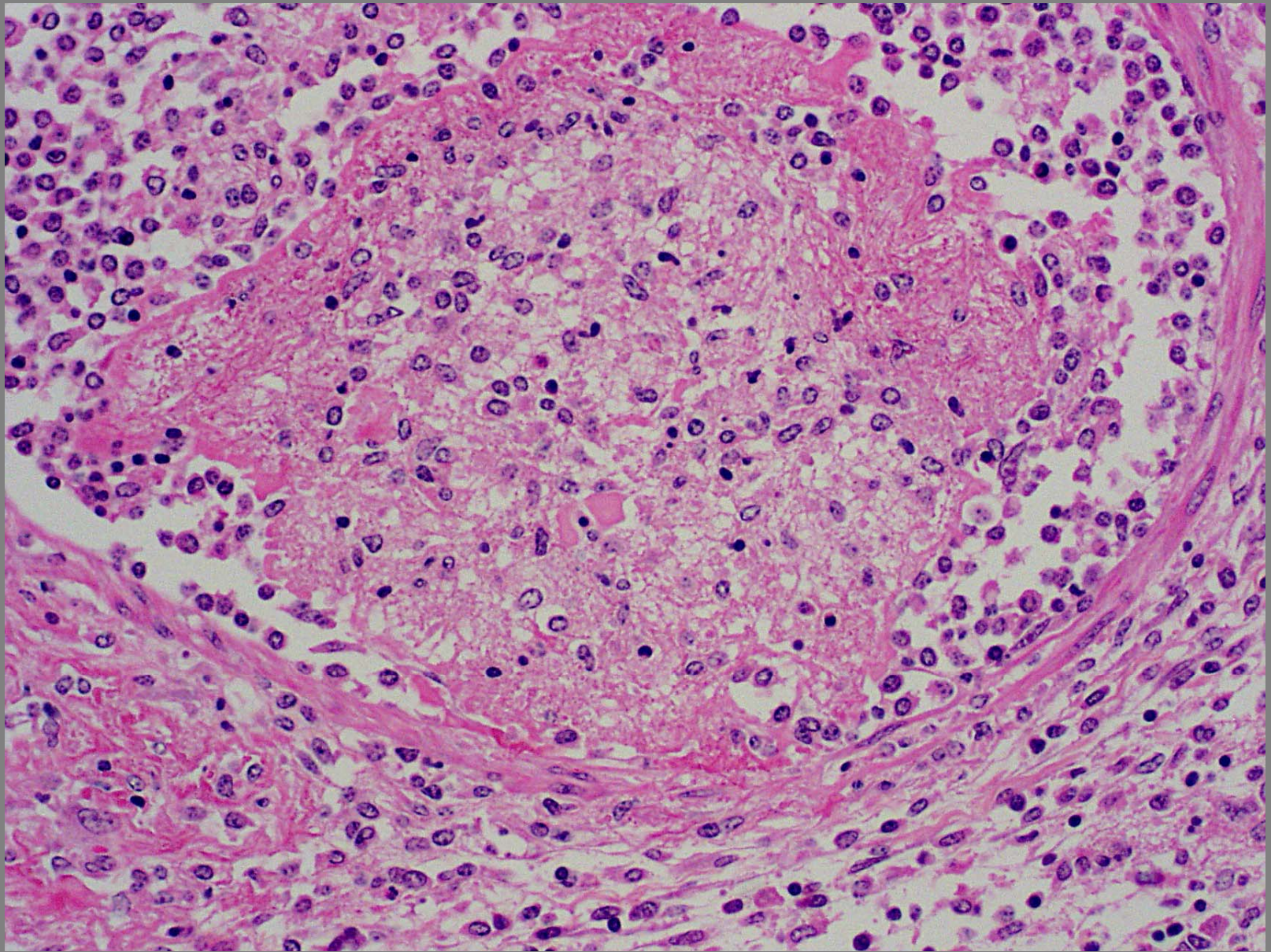

Mesenteric lymph node – lymphangitis and fibrin thrombus - *Salmonella enterica*