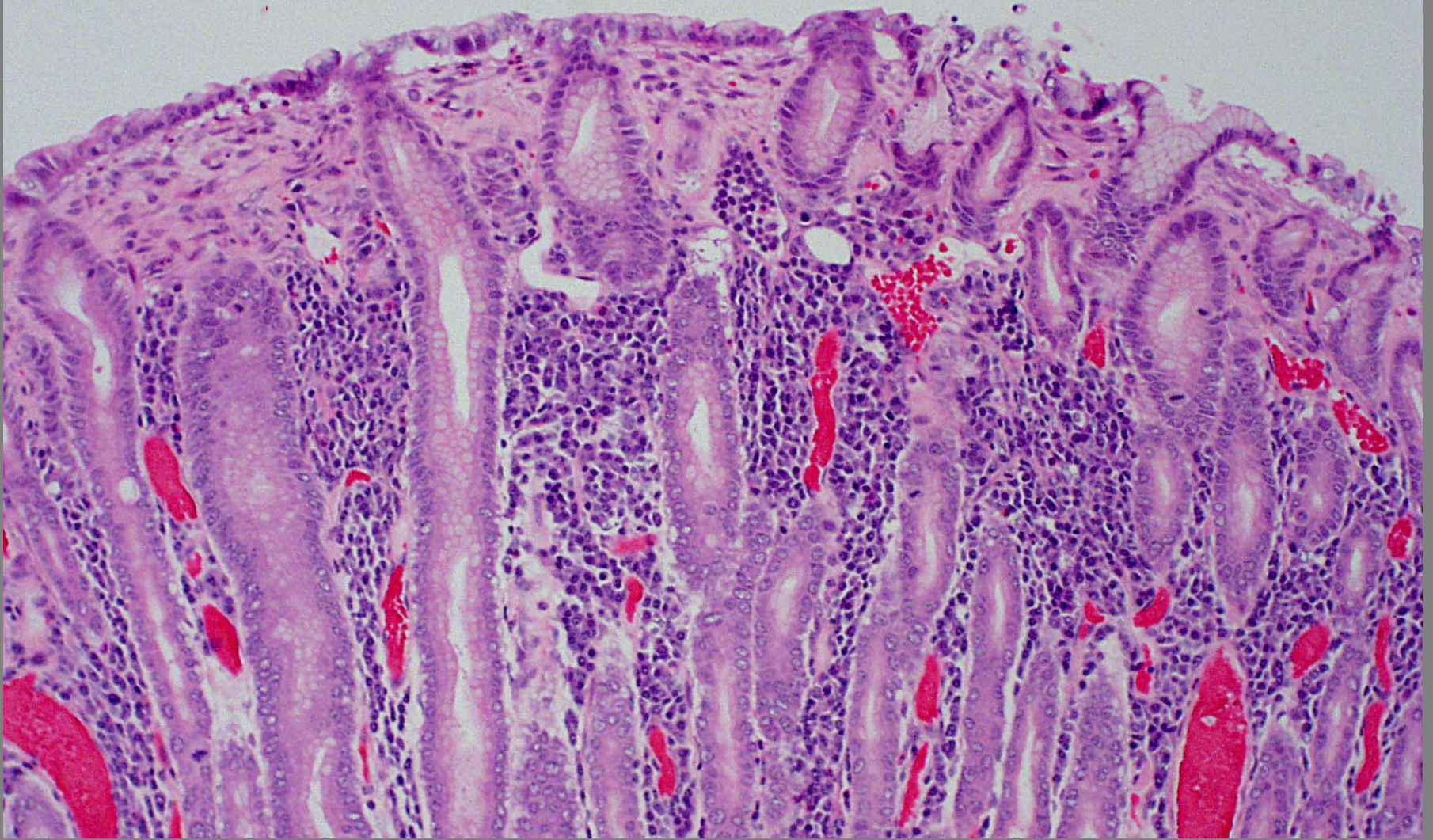
**Bison – abomasum – chronic hyperplastic,
lymphoplasmacytic abomasitis – *Ostertagia* spp.**



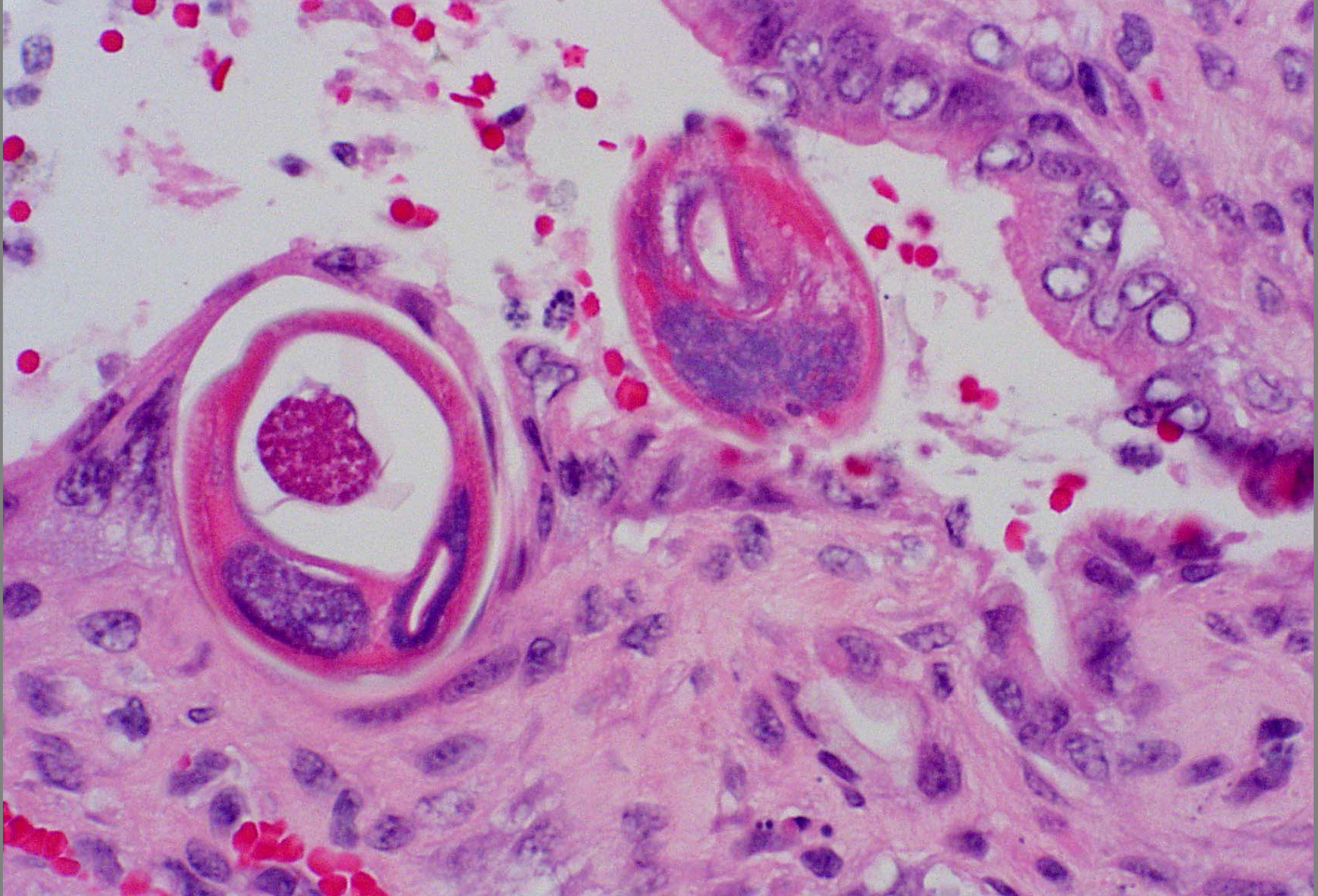

Bison – abomasum – chronic hyperplastic fibrosing abomasitis – *Ostertagia* spp.



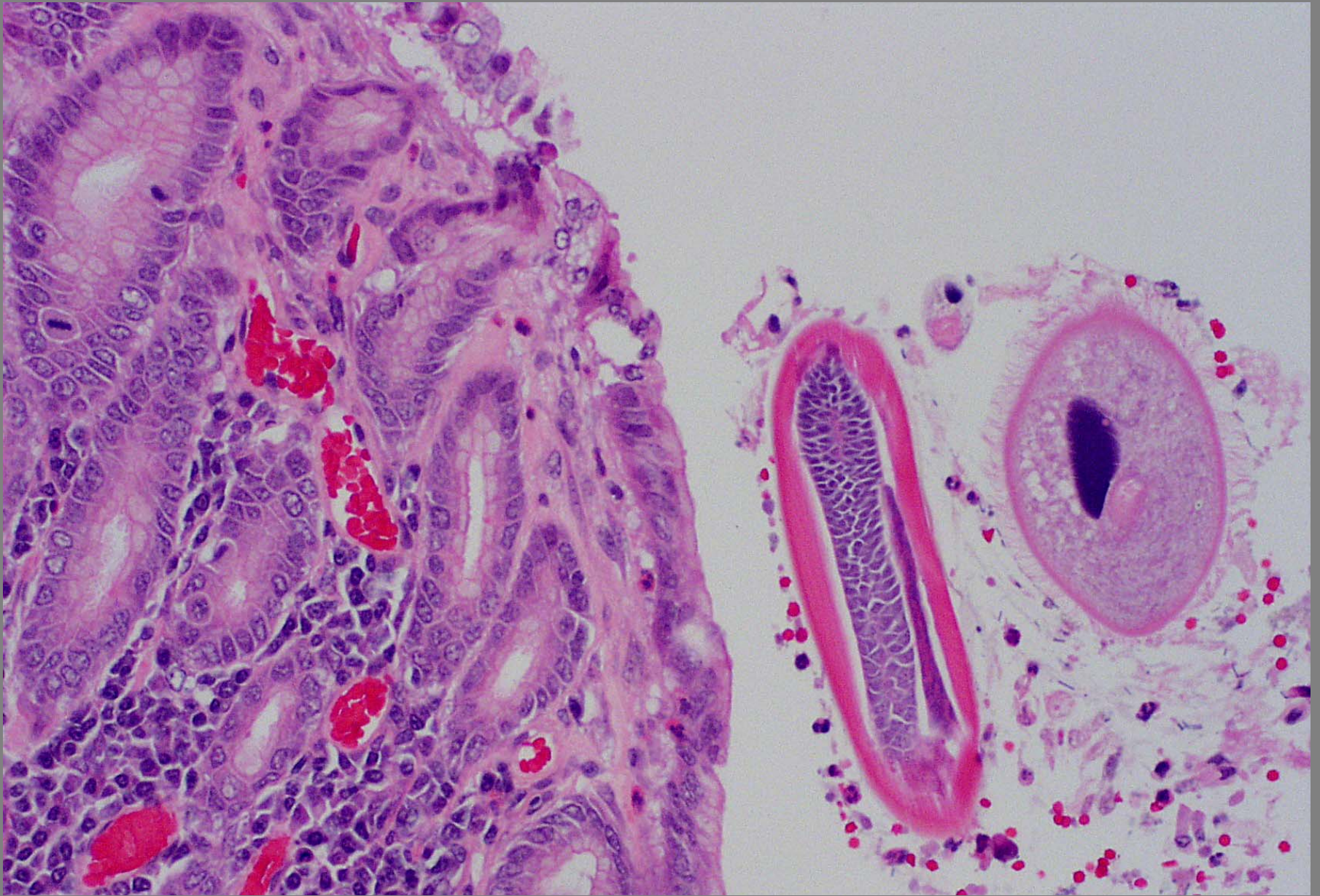

Bison – abomasum – chronic hyperplastic lymphoplasmacytic fibrosing abomasitis – *Ostertagia* spp.



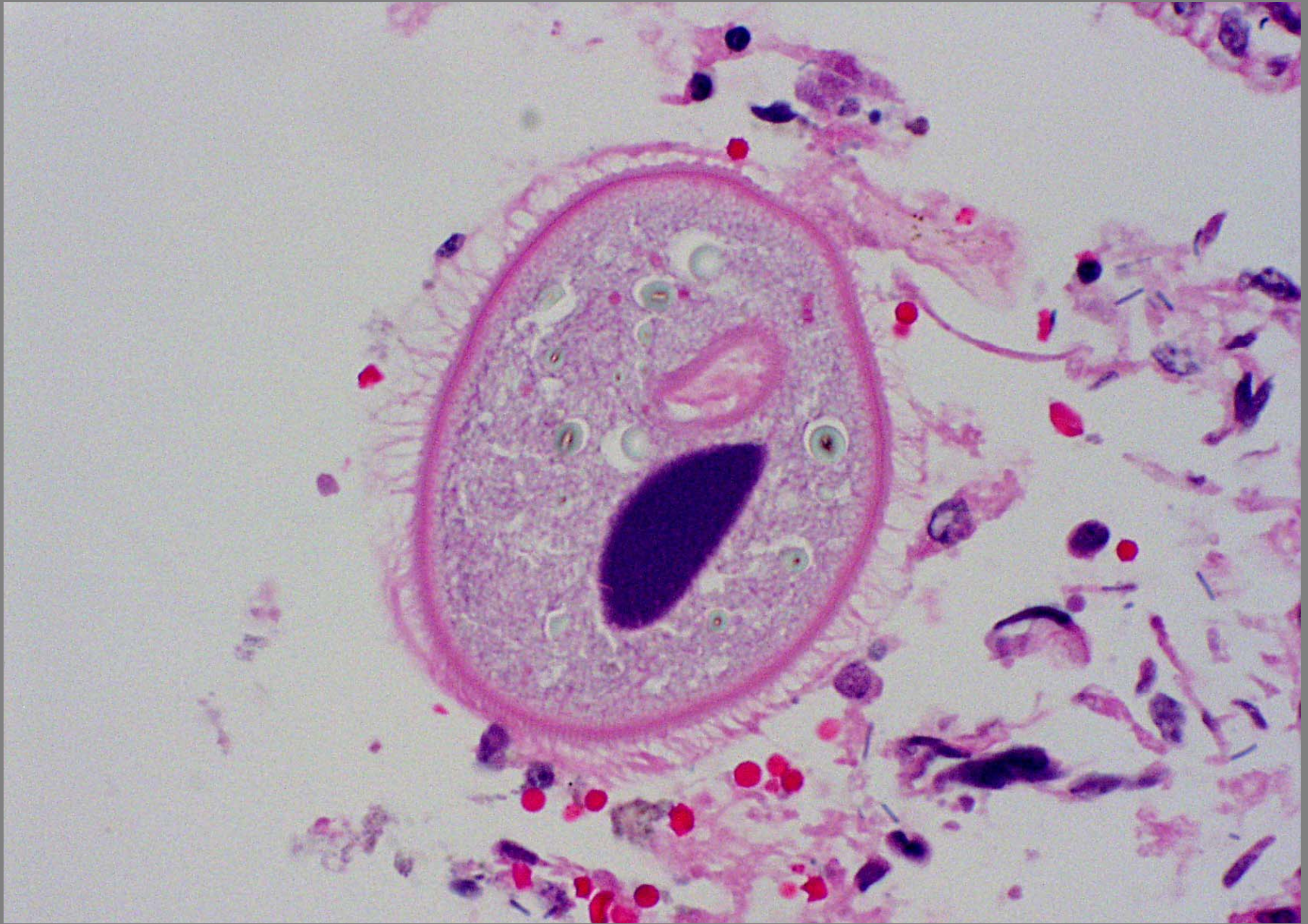

Bison – abomasum – innocent useful bystander...



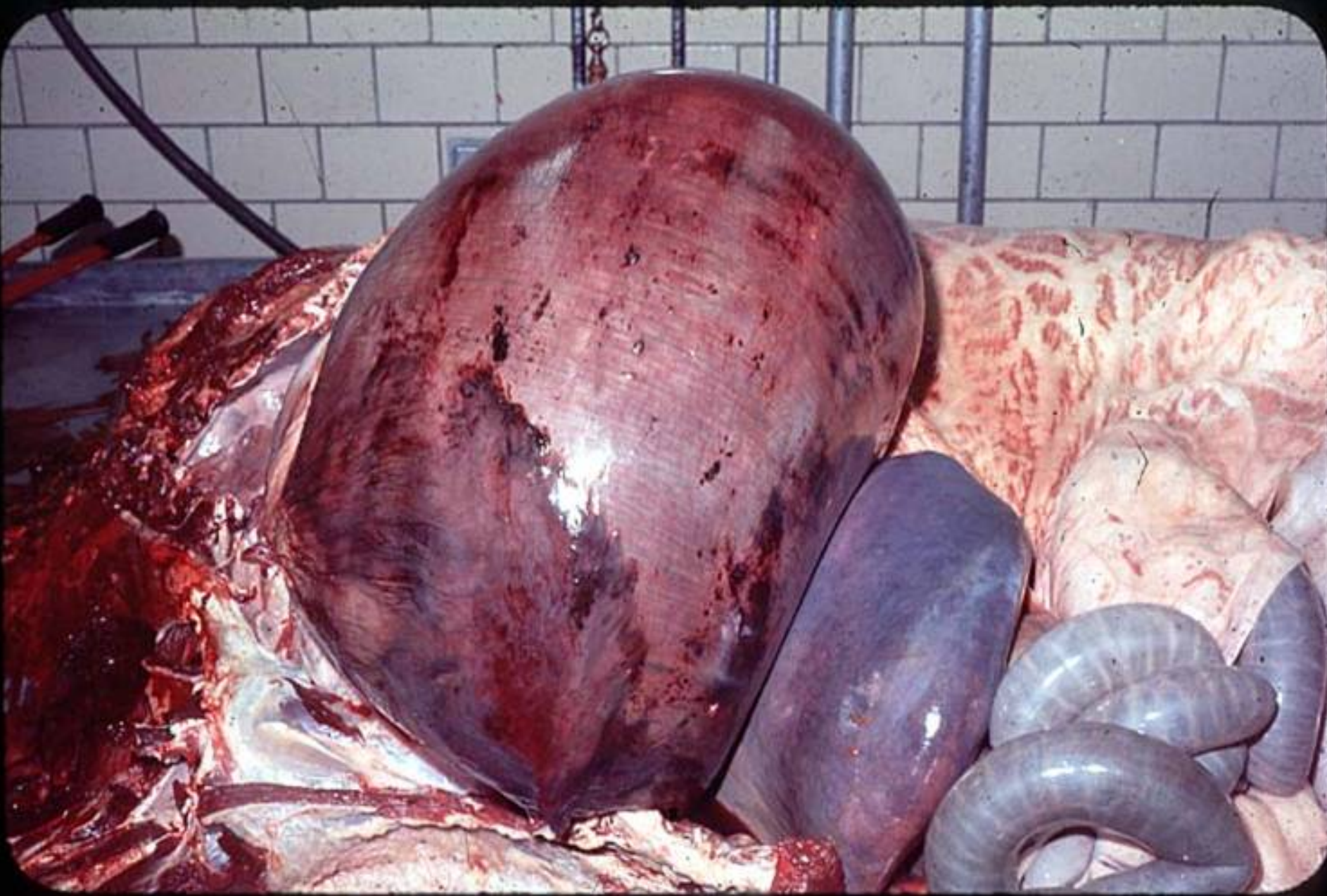

Abomasum – volvulus with ischemic hemorrhagic necrosis