Calf – abomasum – perforating ulcer



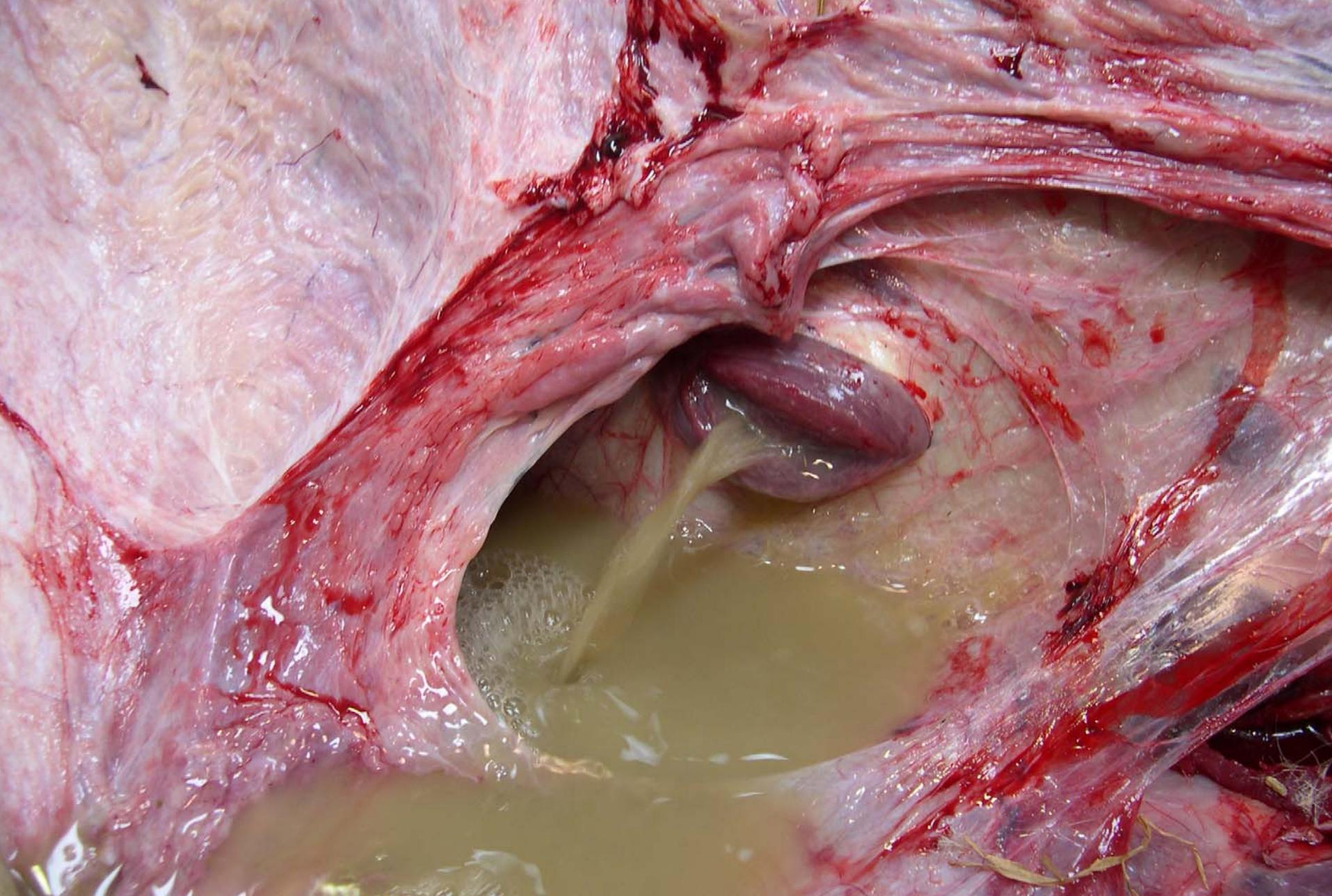

Septic peritonitis due to abomasal perforating ulcer



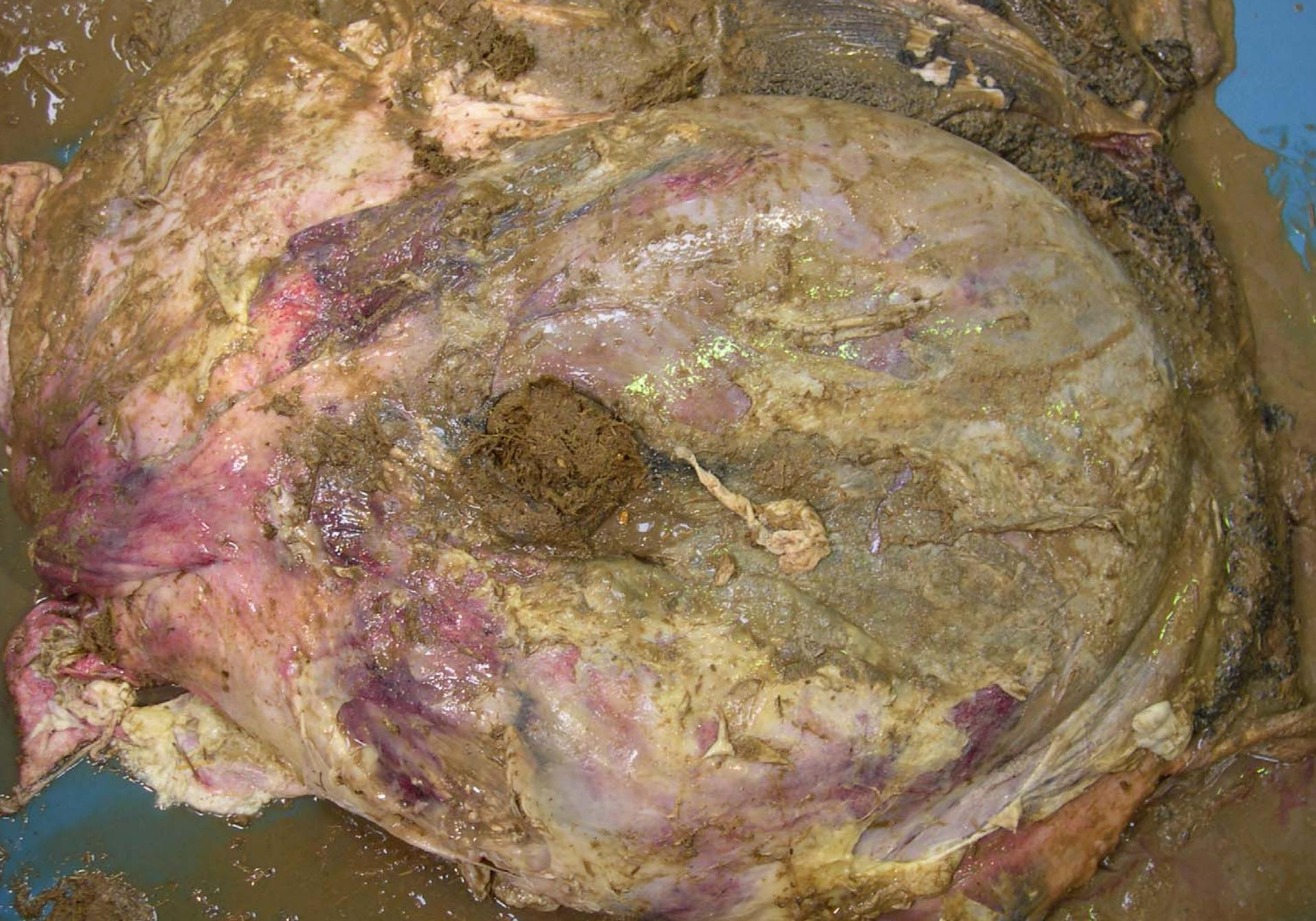

Abomasum perforating ulcer with septic fibrinous peritonitis



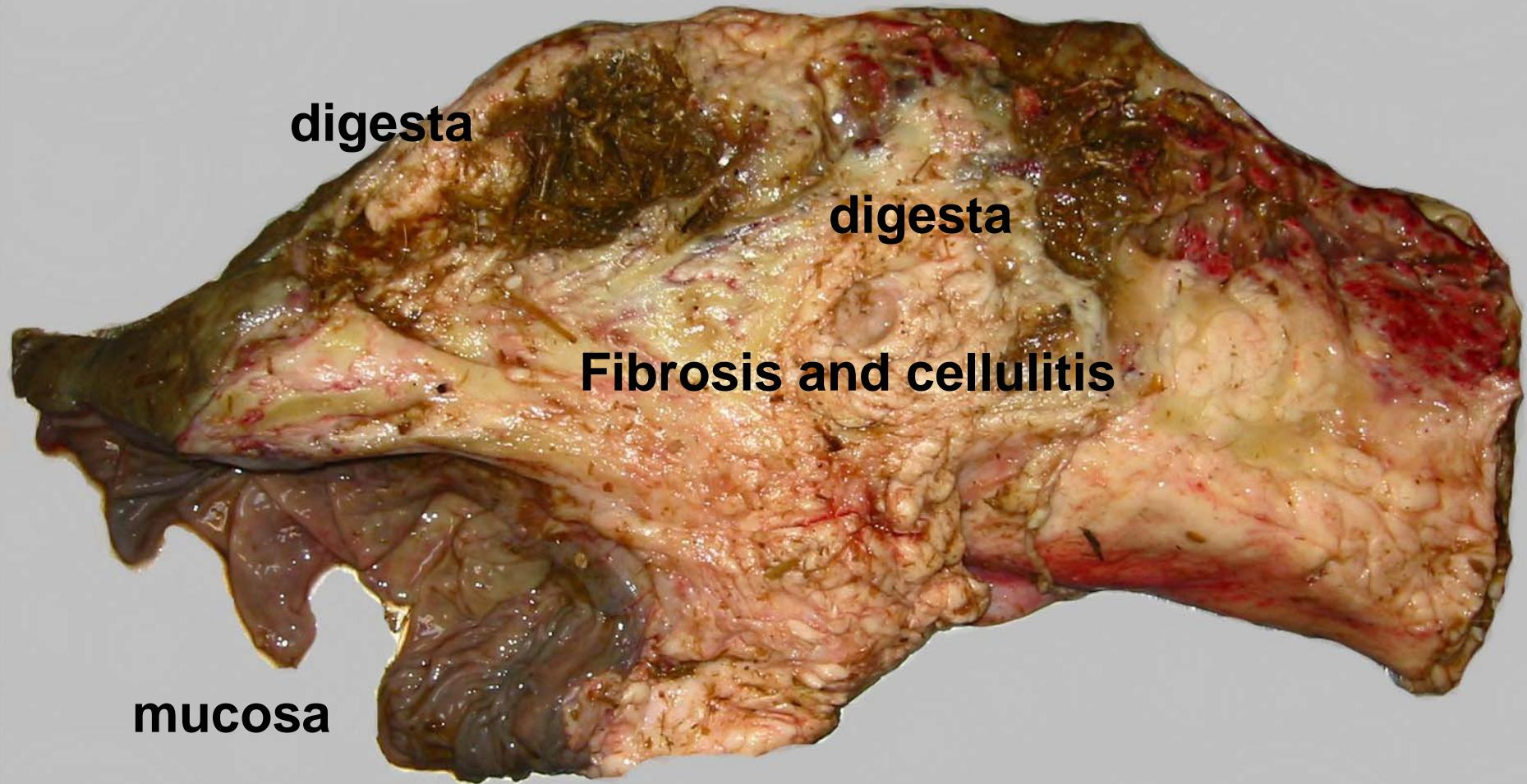

Periabomasal cellulitis with digesta pouch formation and septic peritonitis due to abomasal perforating ulcer



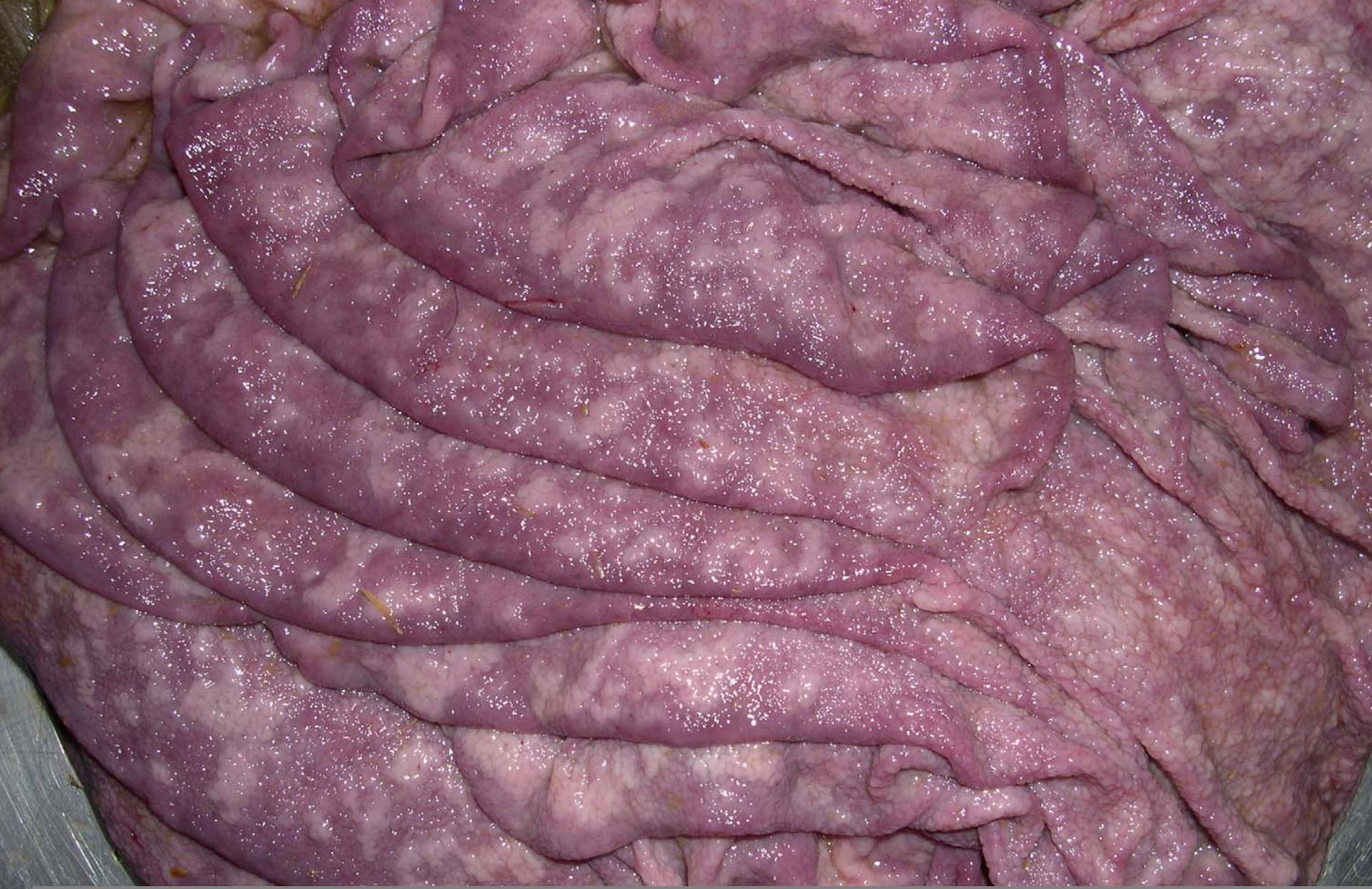

Bison – abomasum – chronic hyperplastic
abomasitis – *Ostertagia* spp.