Rectum – post ischemic stenosis – *Salmonella* spp. infection (presumptive)



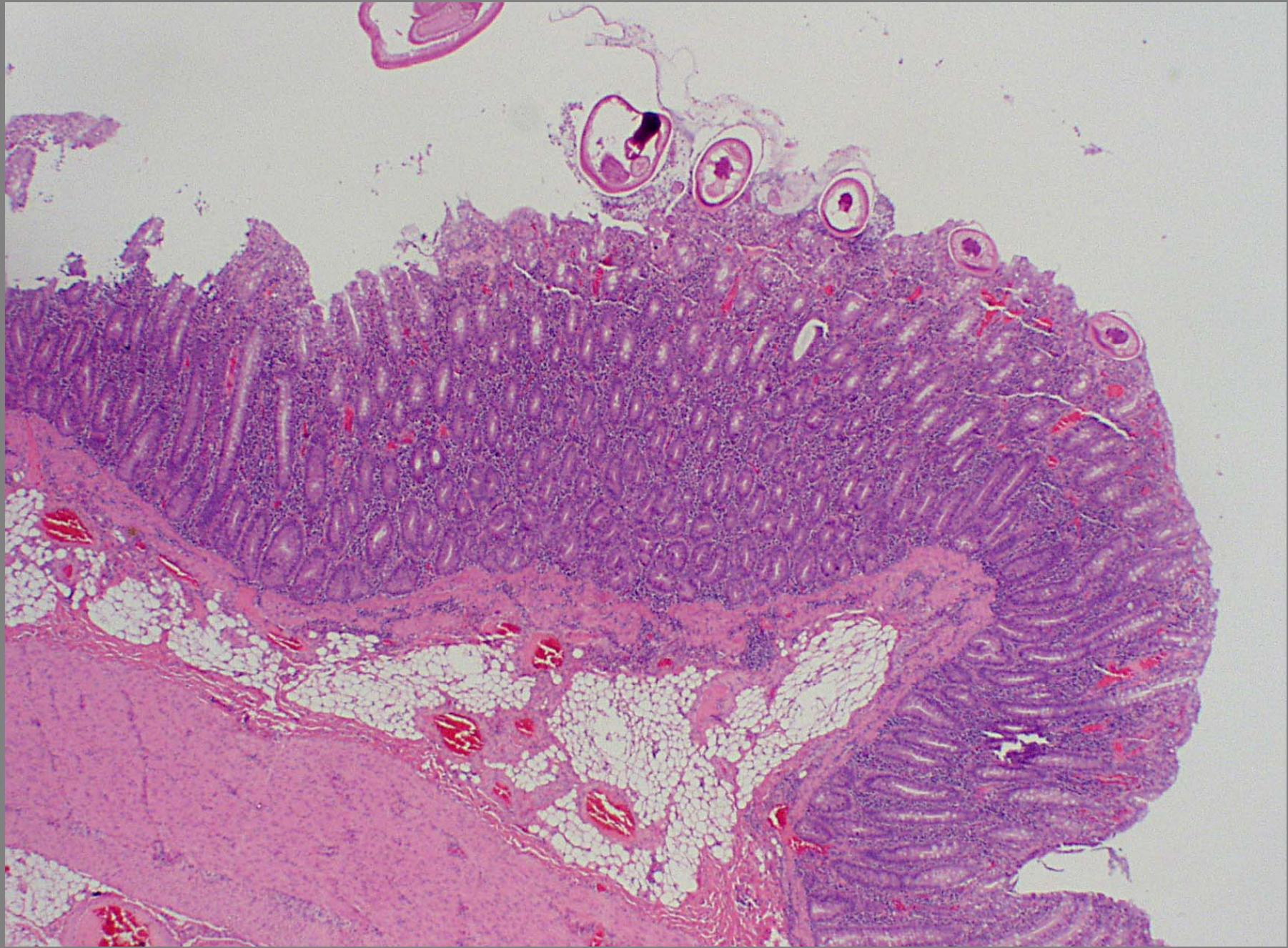

Cecum – typhlitis – *Trichuris suis*



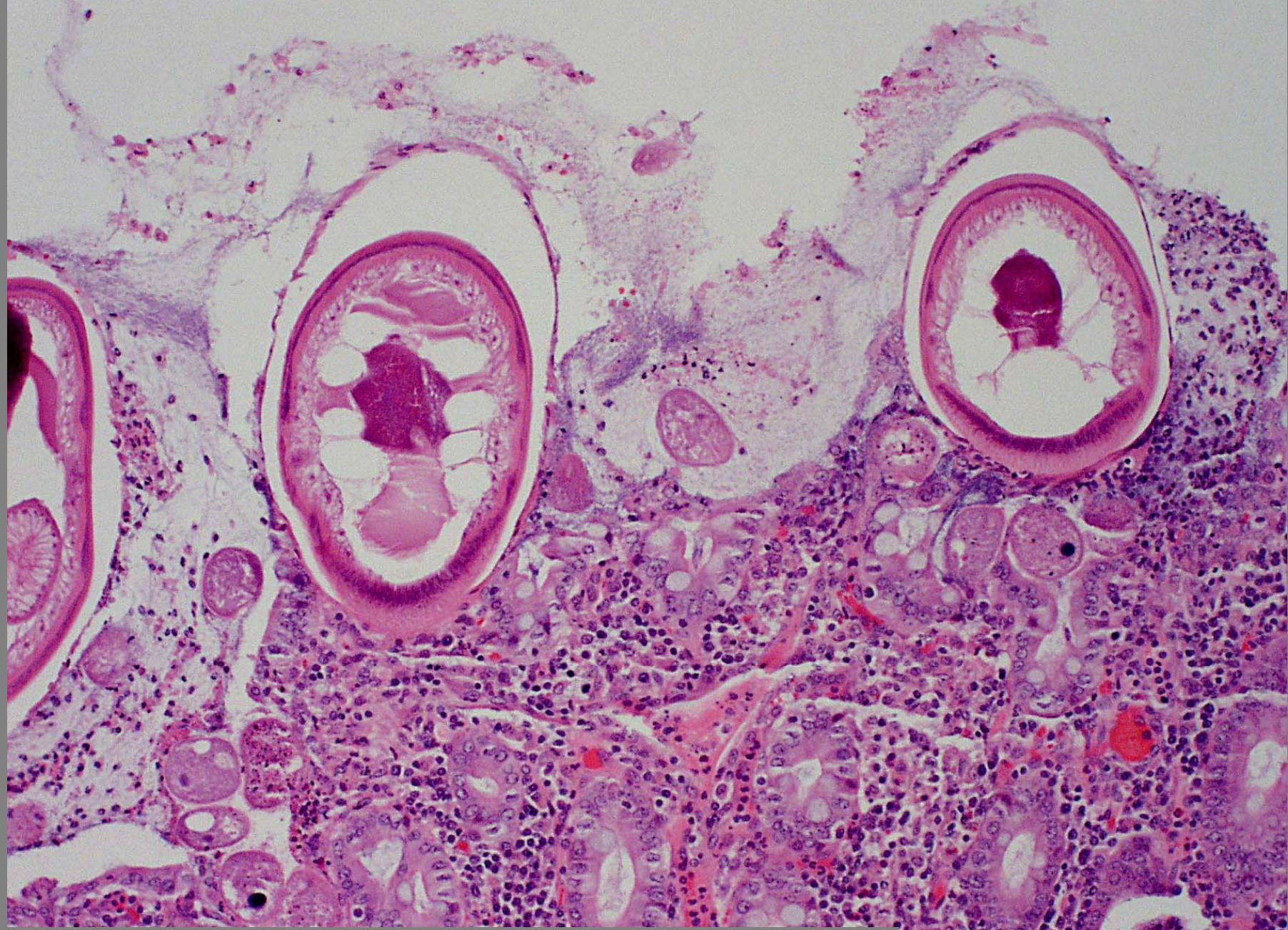

Cecum – typhlitis – *Trichuris suis*, *Balantidium coli*



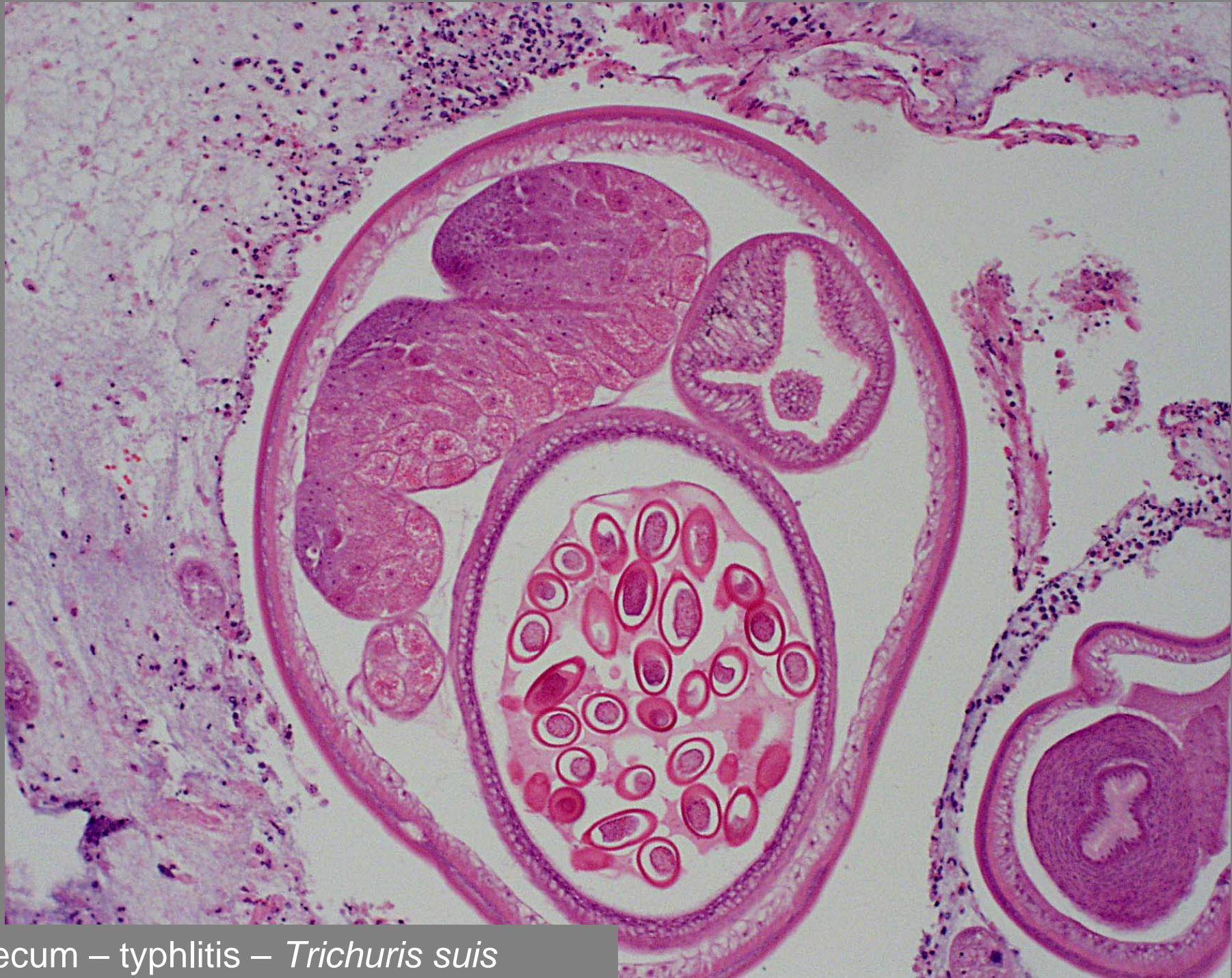

Cecum – typhlitis – *Trichuris suis*



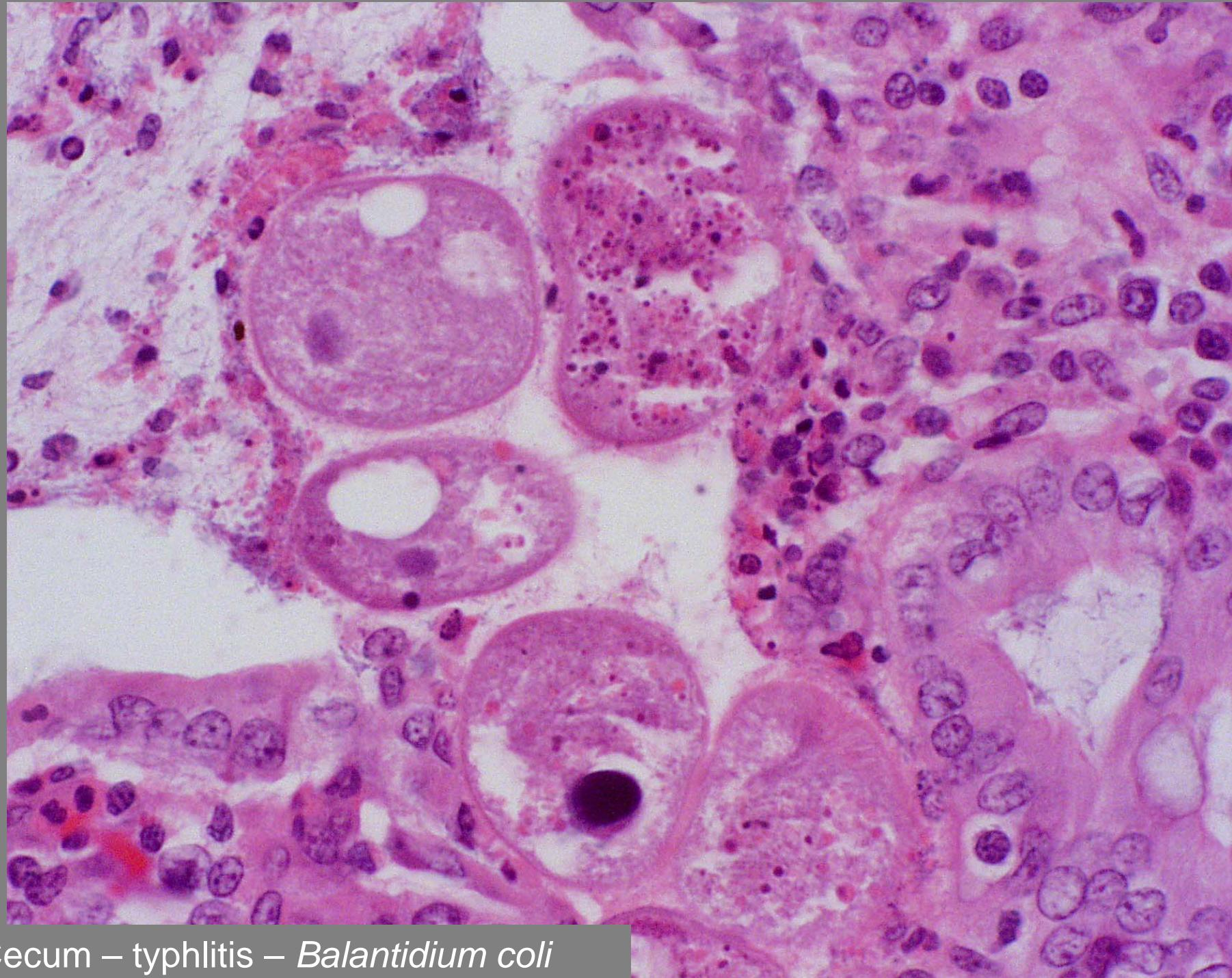

Cecum – typhlitis – *Balantidium coli*