



Veal calf – trichobezoars (pilobezoars, hairballs)



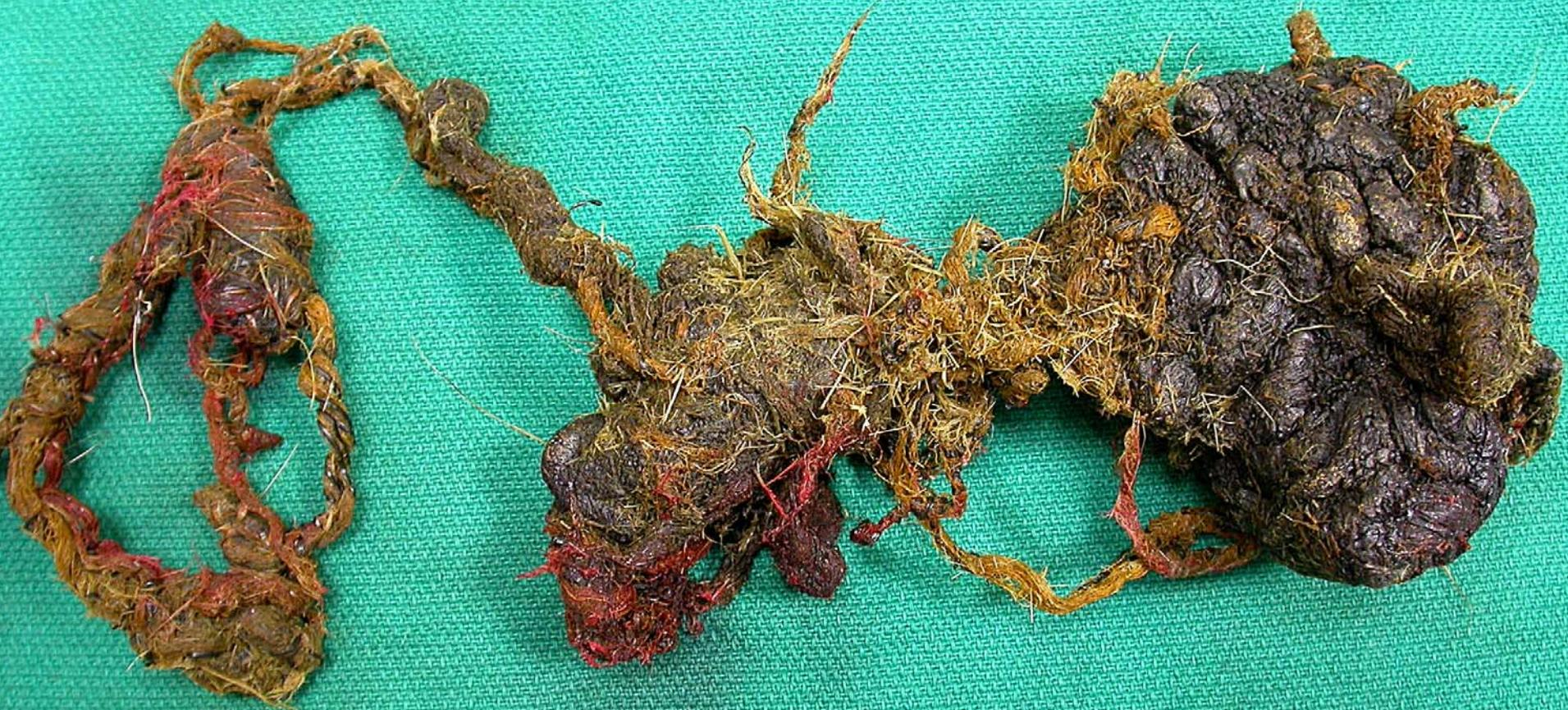

Intraruminal calcified rope with plastic



Japanese yew (*Taxus japonica*) - rumen



Castanospermum australe – intestinal
hemorrhages (enterotoxemia-like lesions)



Forestomachs – *Paramphistomum cervi* - adults