Small and large intestine – necrohemorrhagic enterotyphlocolitis – *Clostridium* spp.



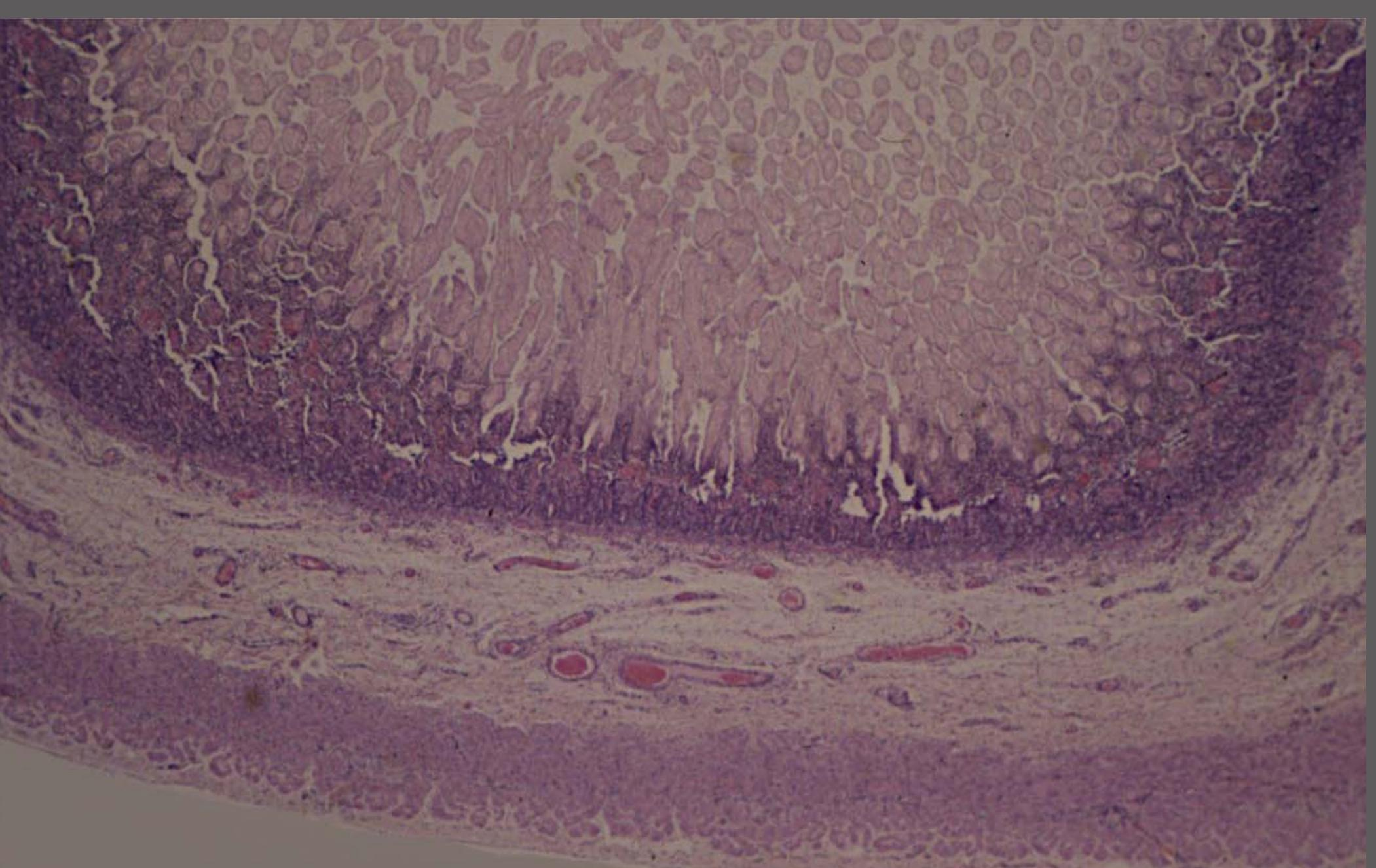

Small intestine – necrosis – *Clostridium* spp.



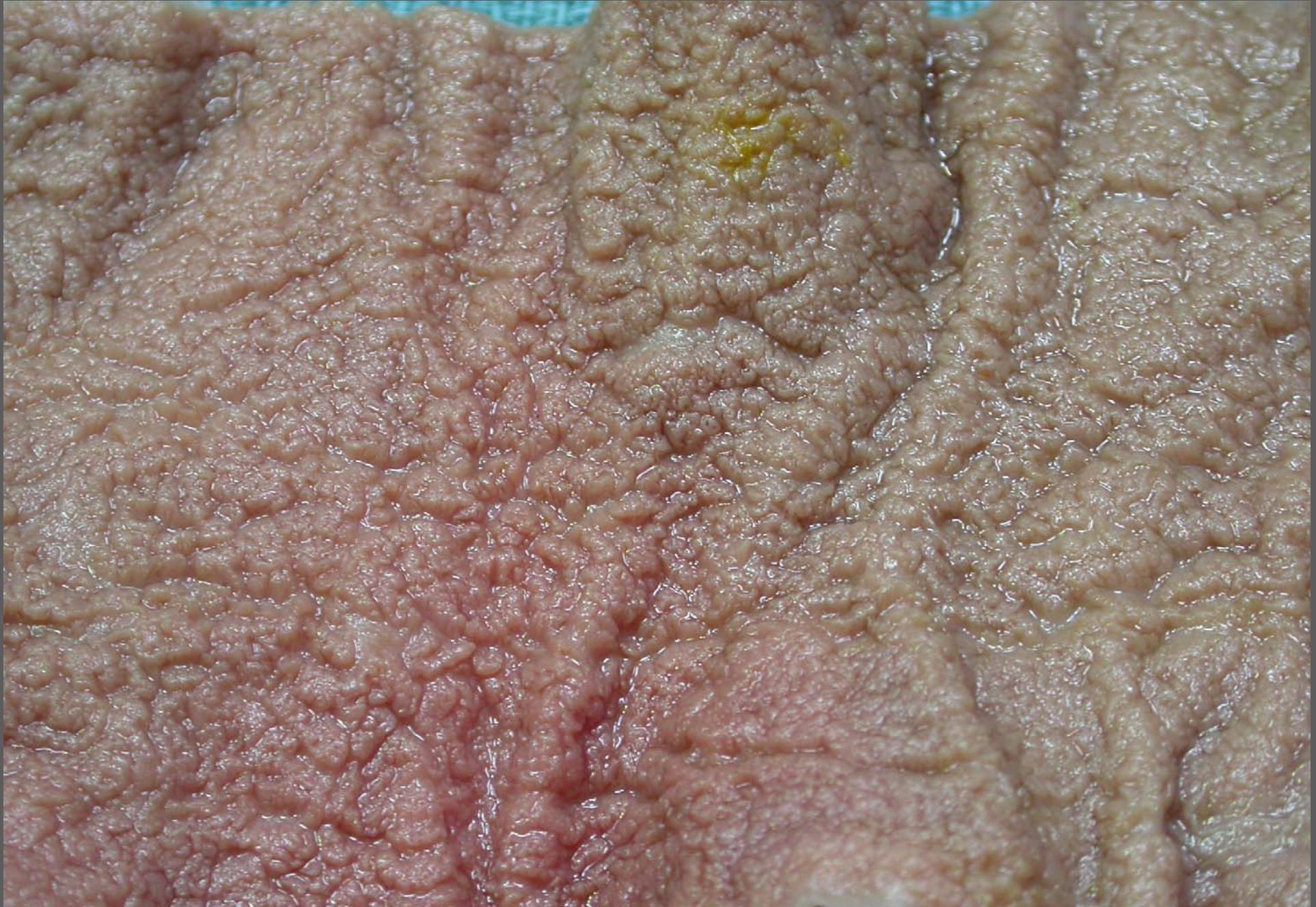

Small intestine – ileum – proliferative ileitis – *Lawsonia* spp.



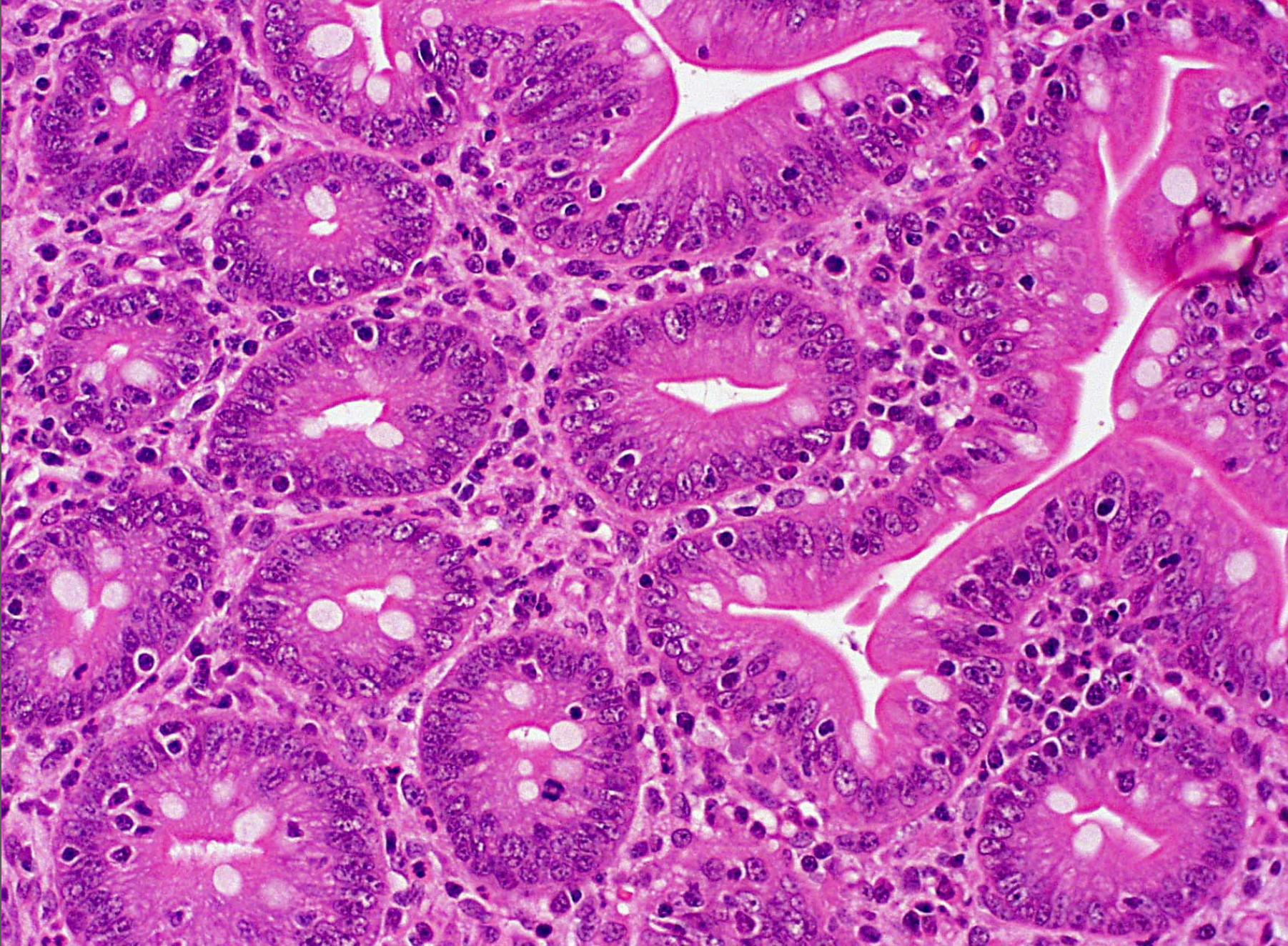

Small intestine – ileum – proliferative ileitis – *Lawsonia* spp.



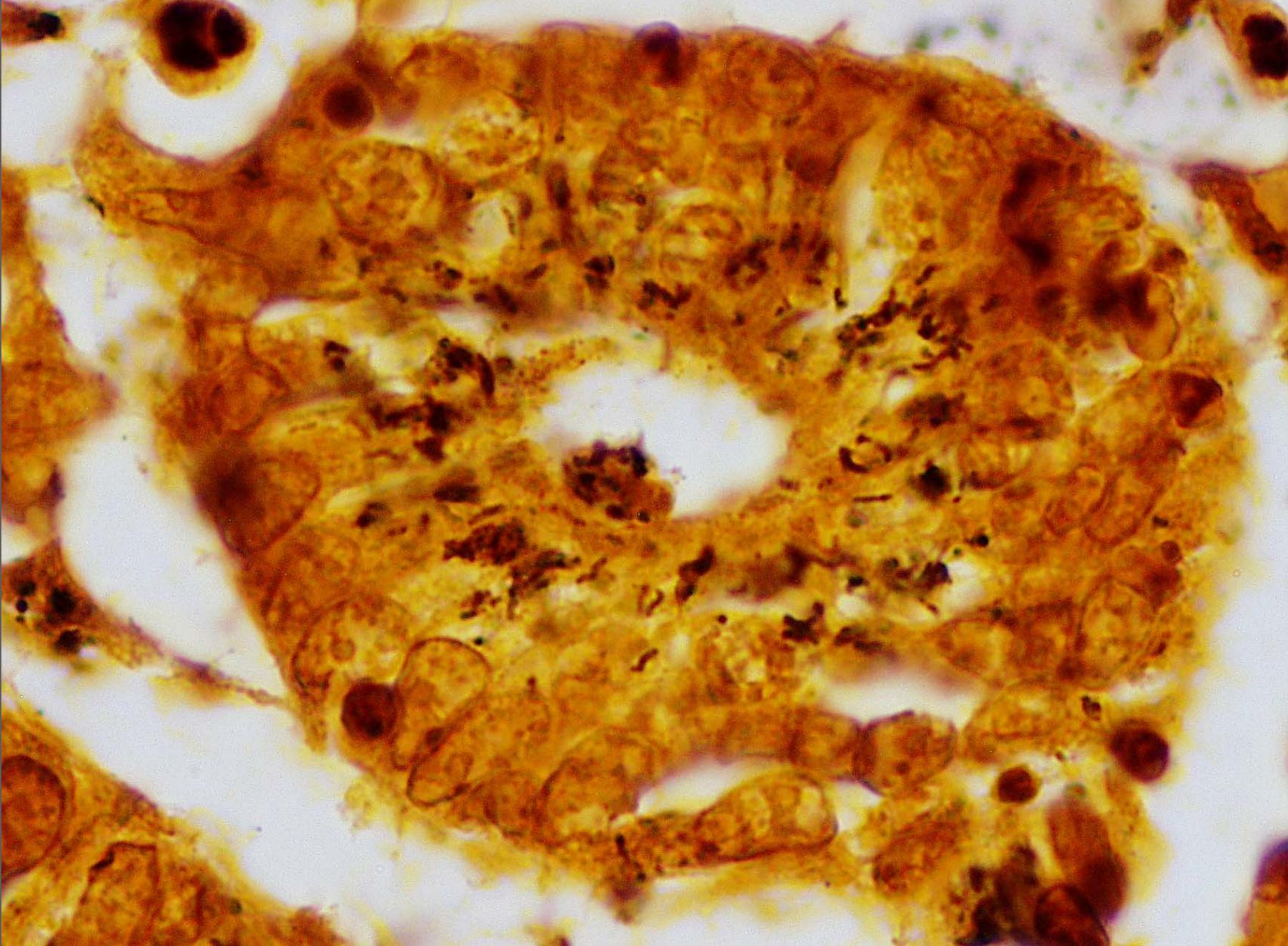

Small intestine – ileum – proliferative ileitis – *Lawsonia* spp.