



Stomach – clotted blood – guttural pouch mycosis exsanguination



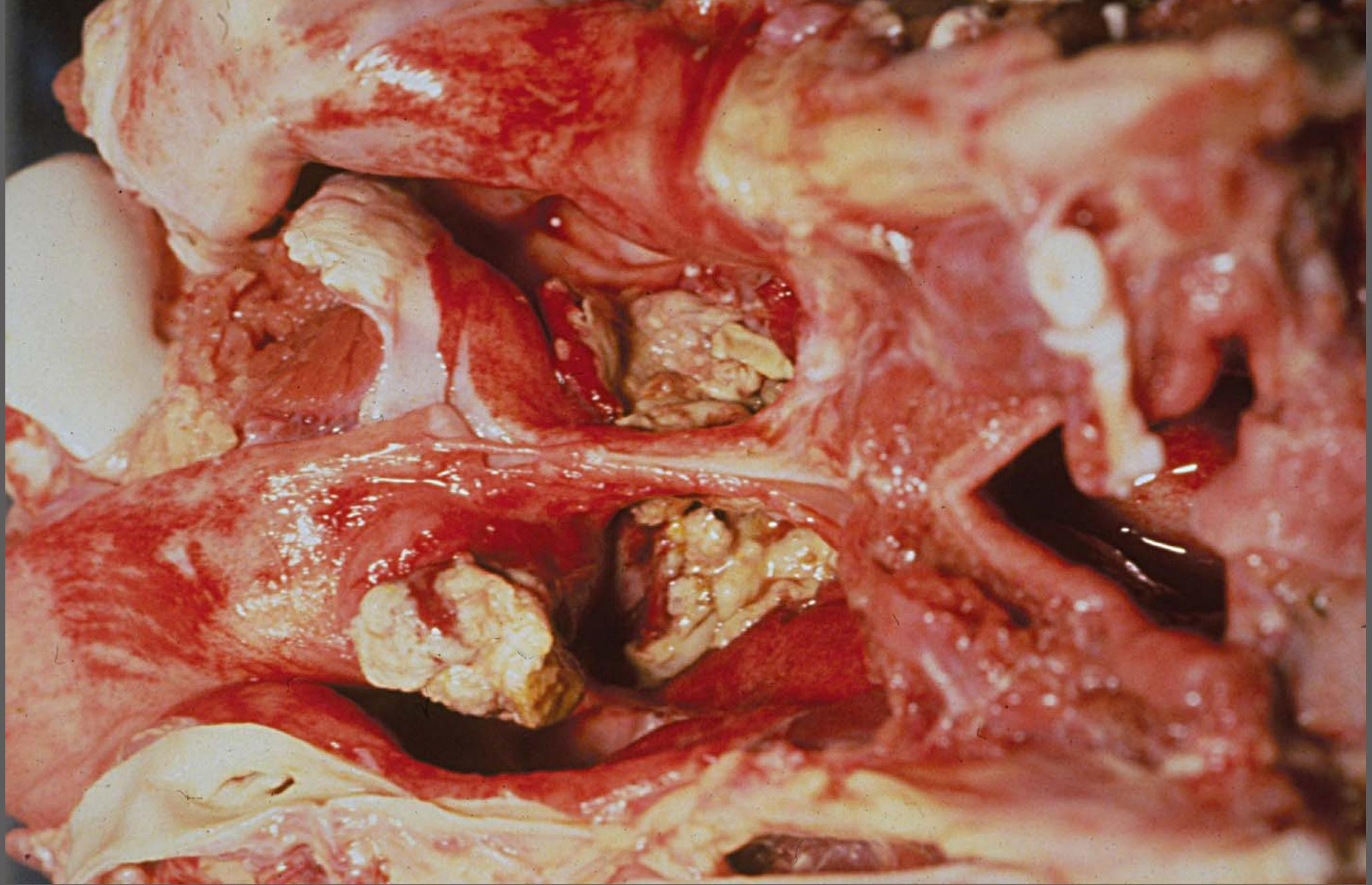

Guttural pouches – necrosis – mycotic – *Aspergillus nidulans*



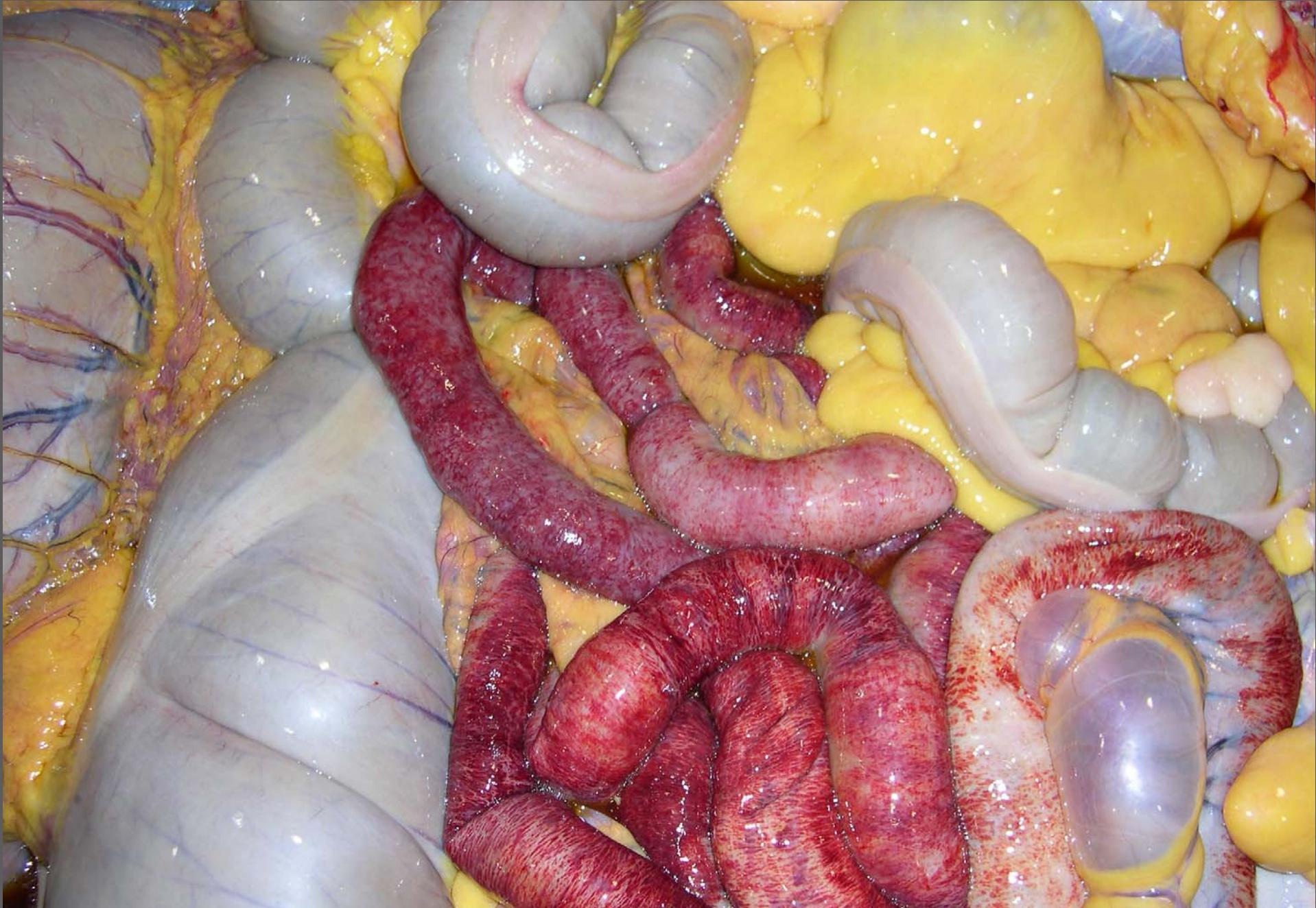

Small intestine – necrotizing anterior enteritis



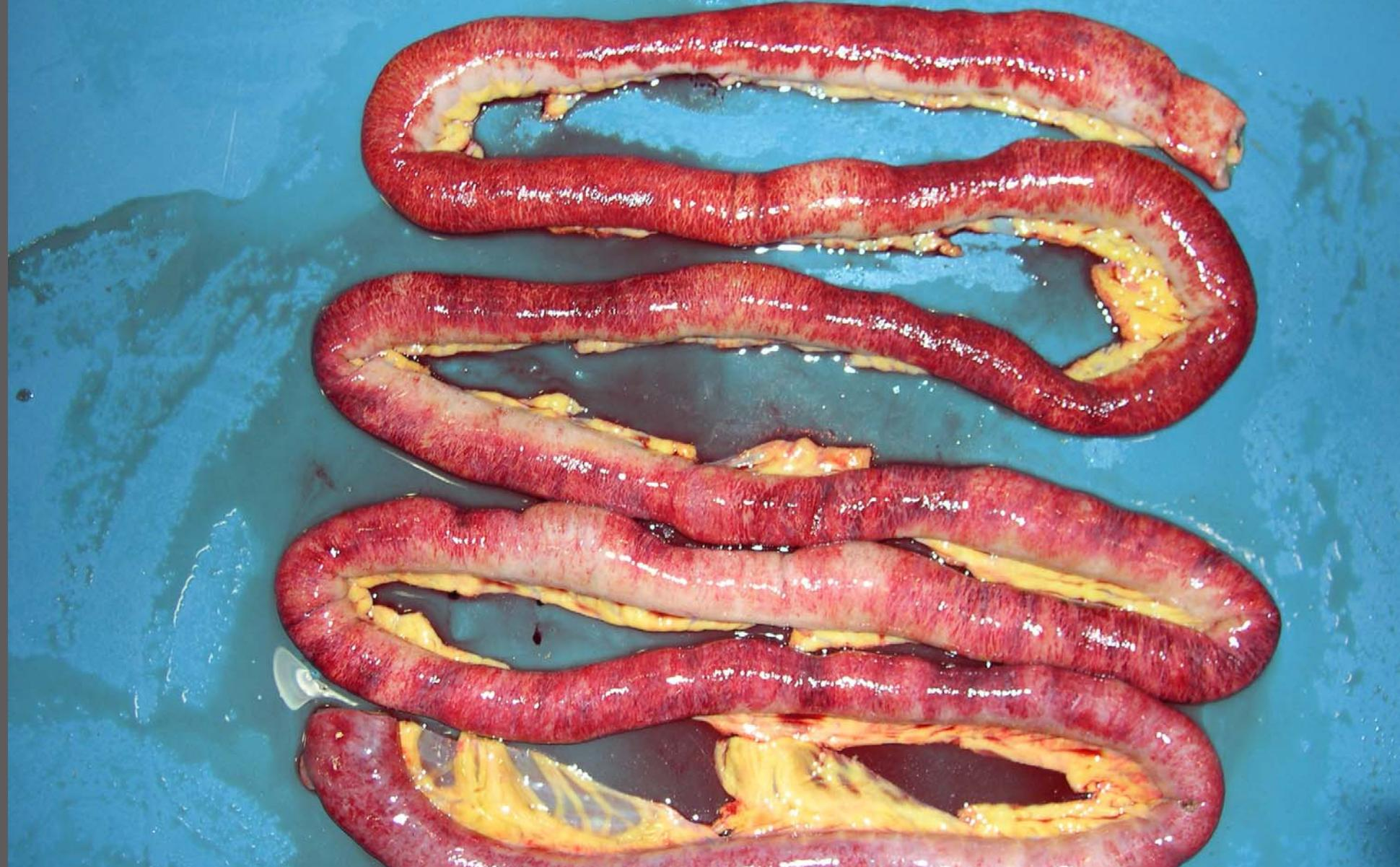

Small intestine – necrotizing anterior enteritis



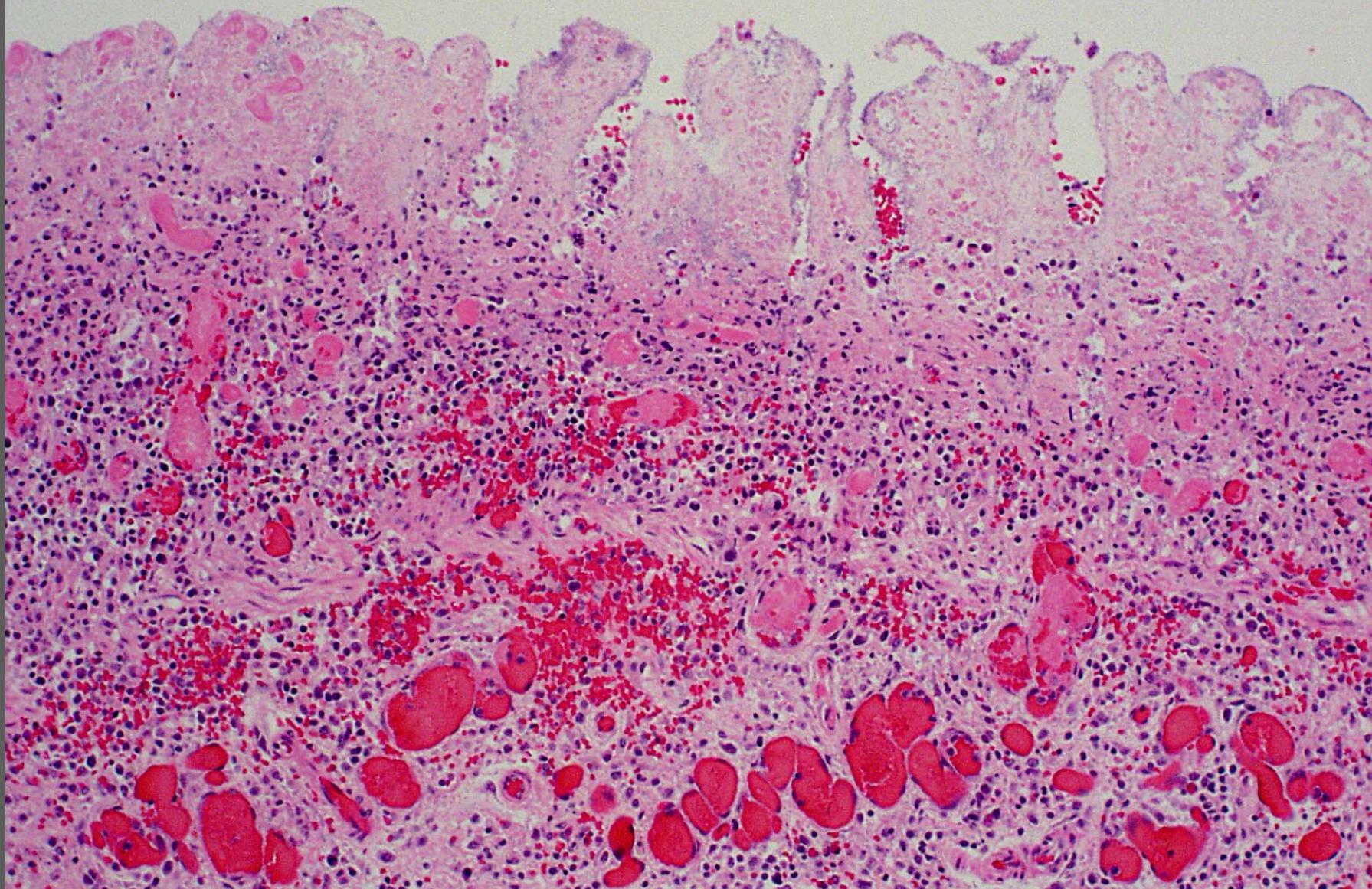

Small intestine – necrotizing anterior enteritis - *Salmonella*