Intestine – segmental necrohemorrhagic enteritis – *Clostridium* spp.



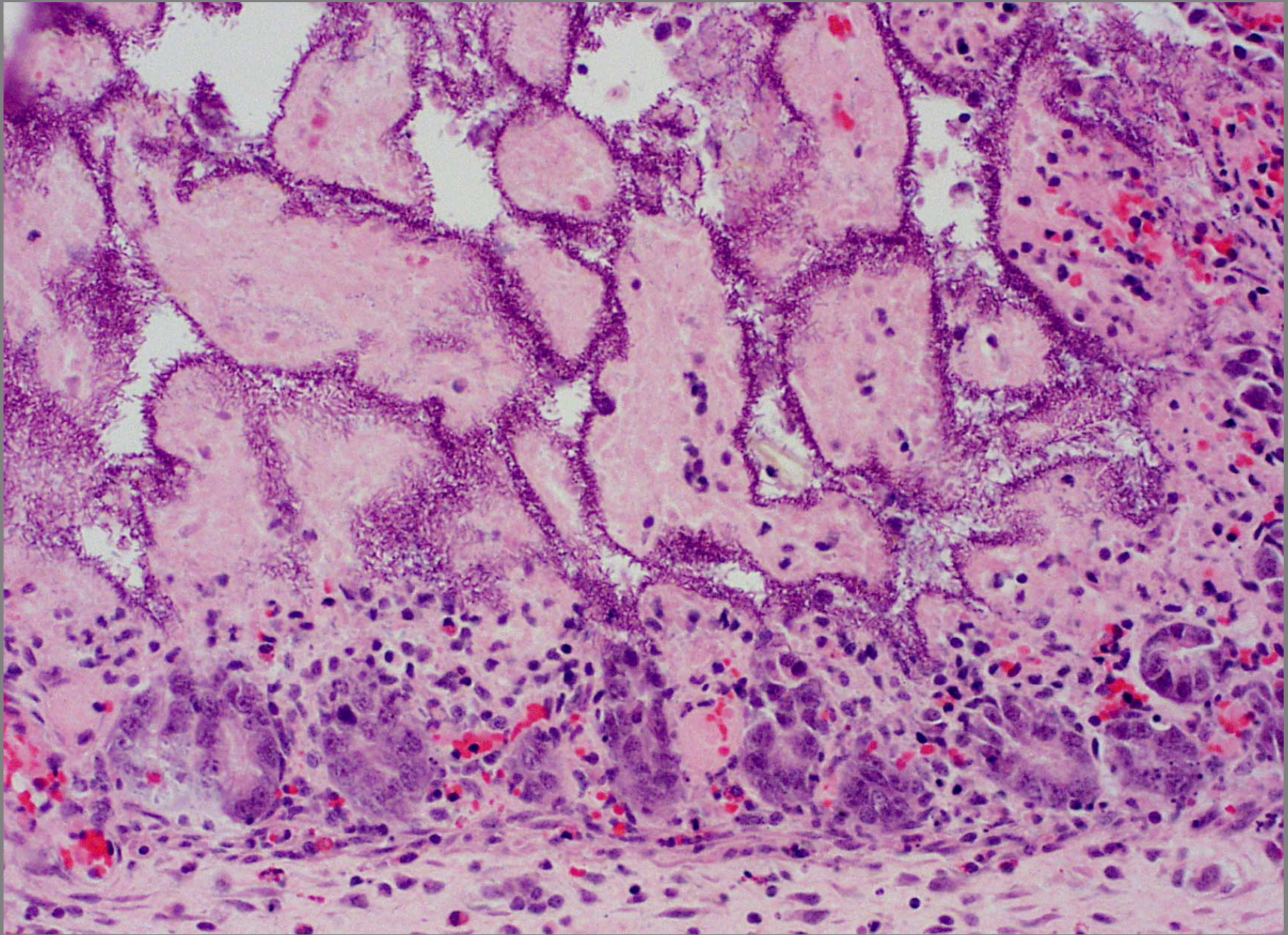

Intestine – acute necrosis with superficial intralesional bacilli– *Clostridium* spp.



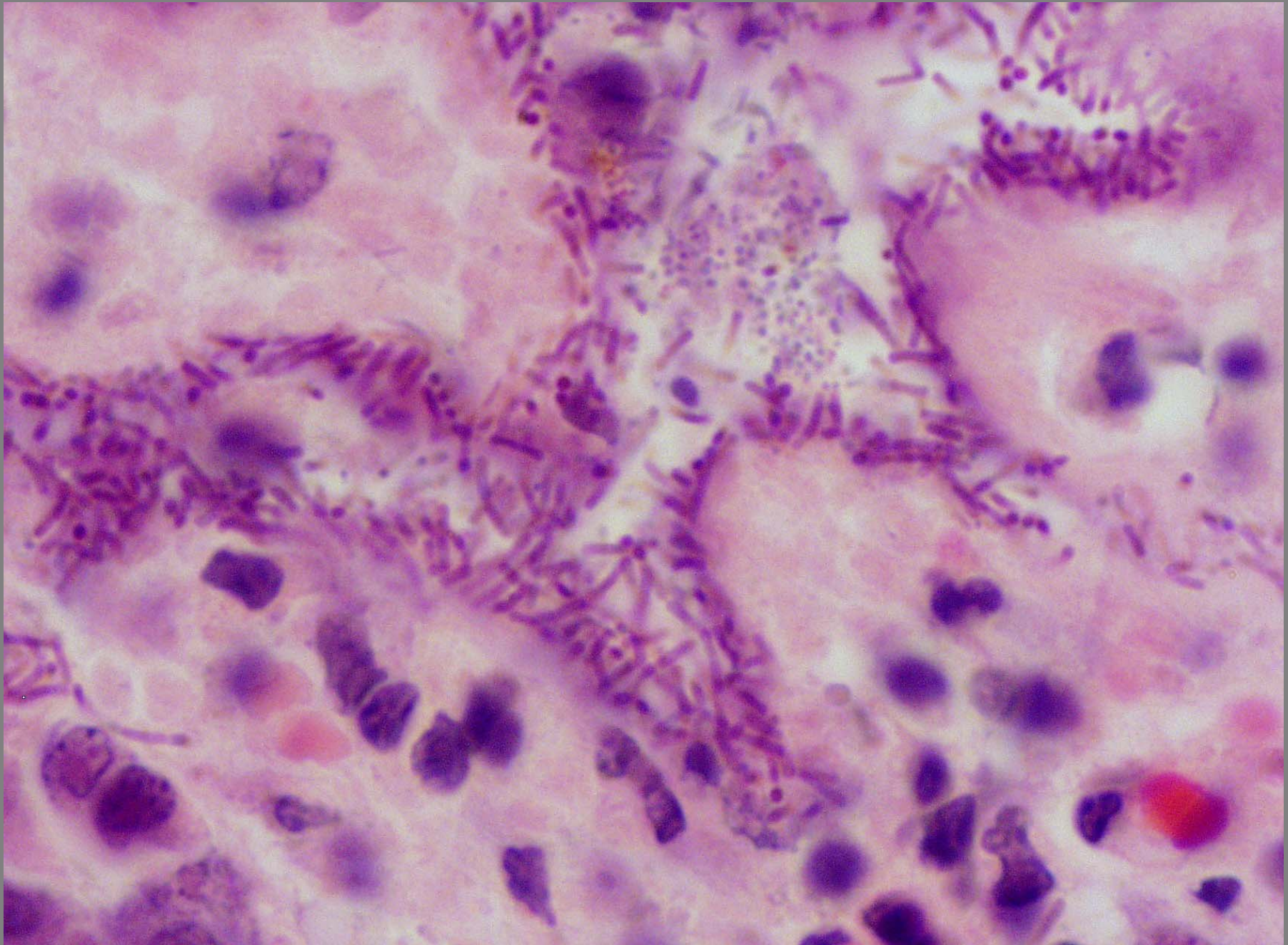

Intestine – acute necrosis with superficial intralesional bacilli– *Clostridium* spp.



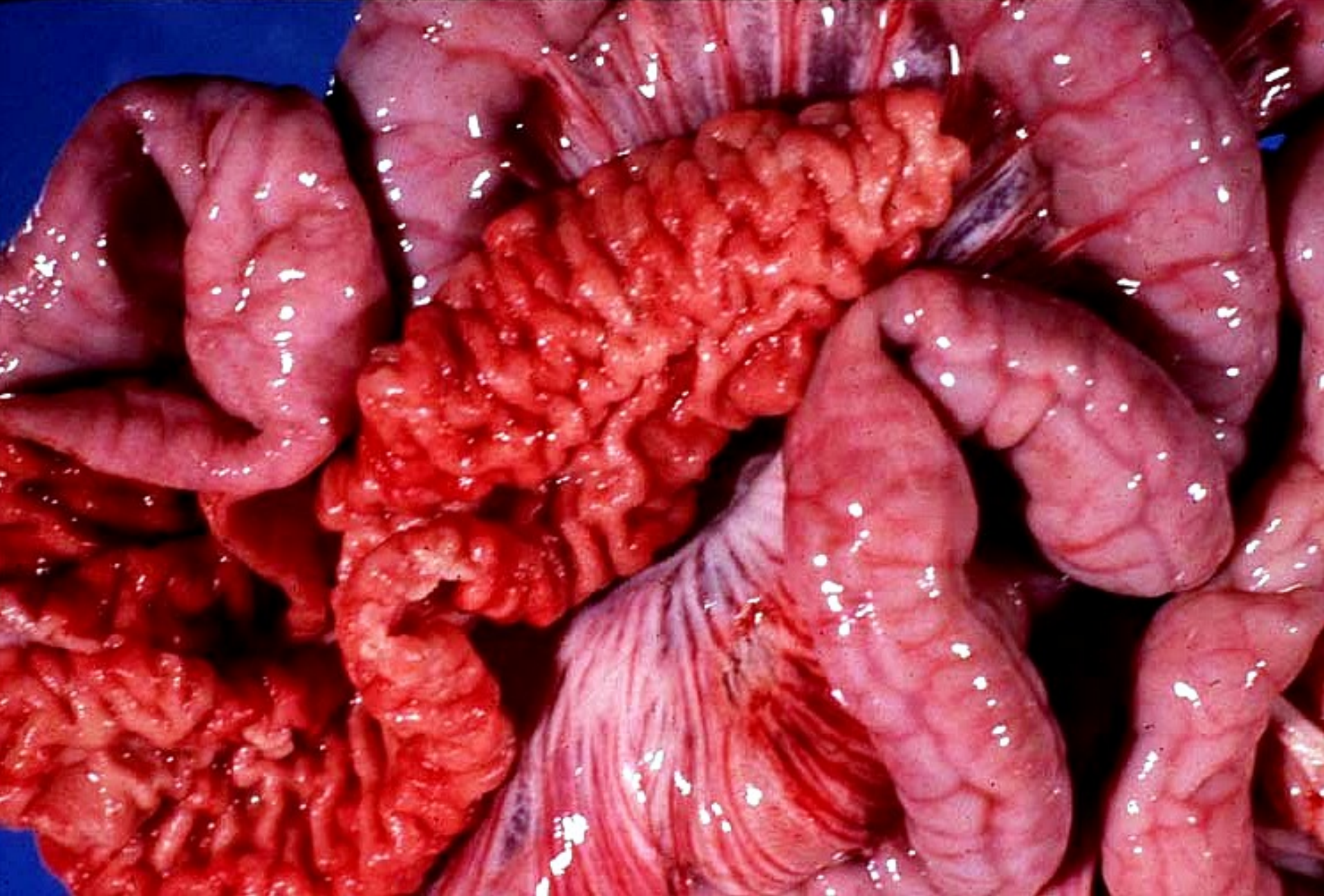

Intestine – proliferative distal ileitis – *Lawsonia intracellulare*



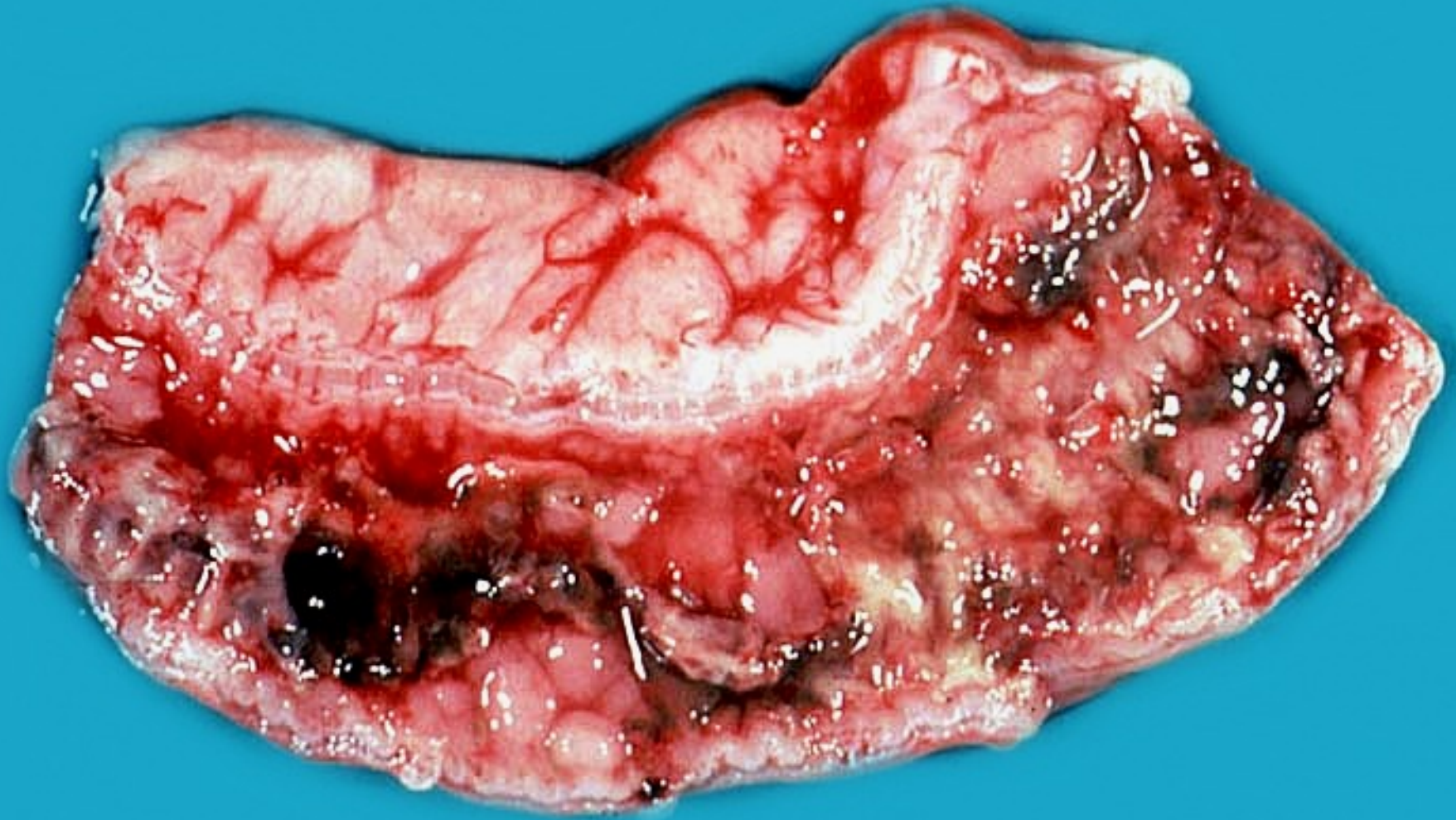

Intestine – proliferative hemorrhagic distal ileitis – *Lawsonia intracellulare*