Liver – hydropic degeneration, lipidosis and cholestasis secondary to intestinal displacement



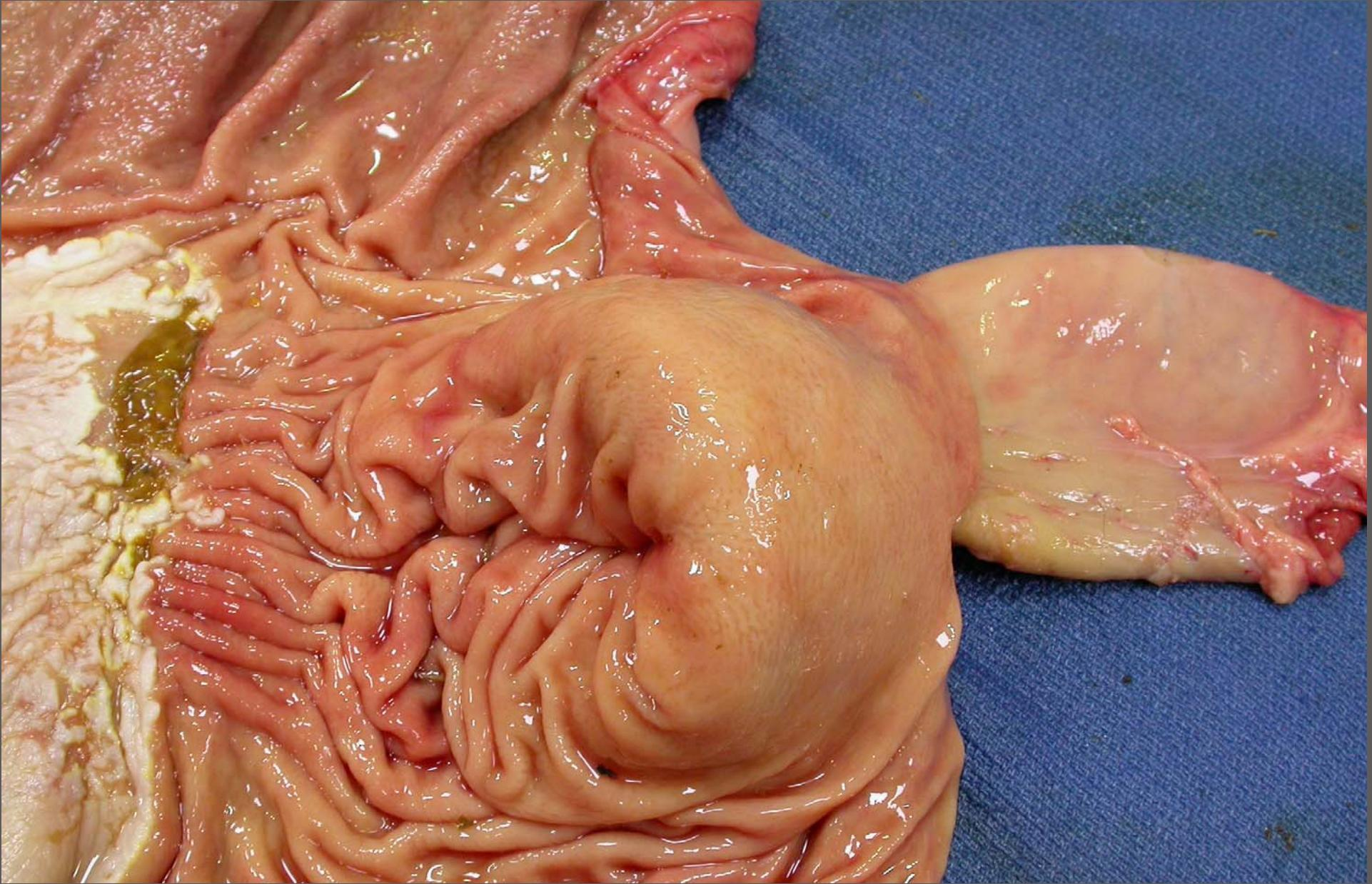

Stomach – Idiopathic pyloric muscular hypertrophy/hyperplasia - ulcer



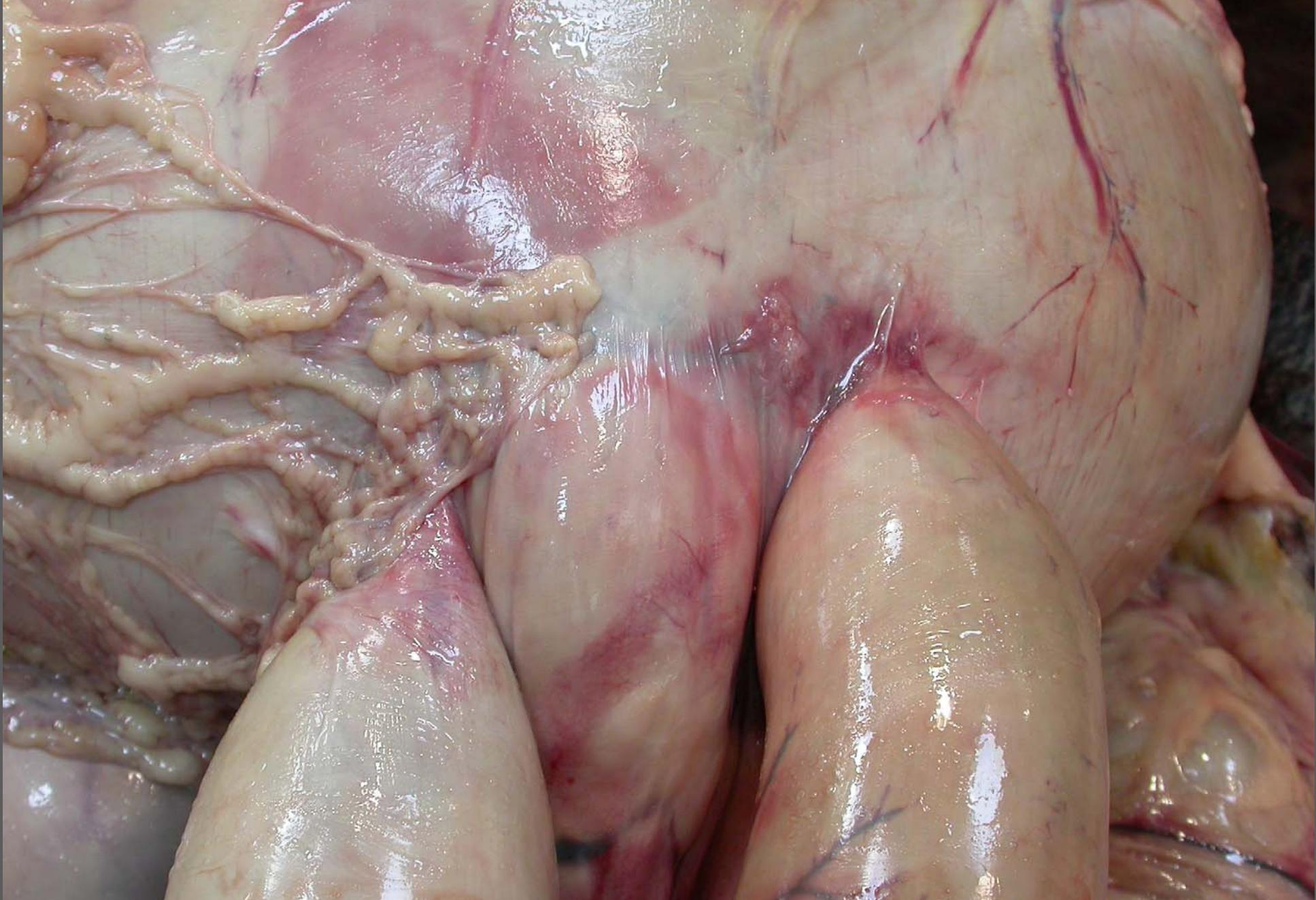

Stomach – surgical duodenogastric anastomosis



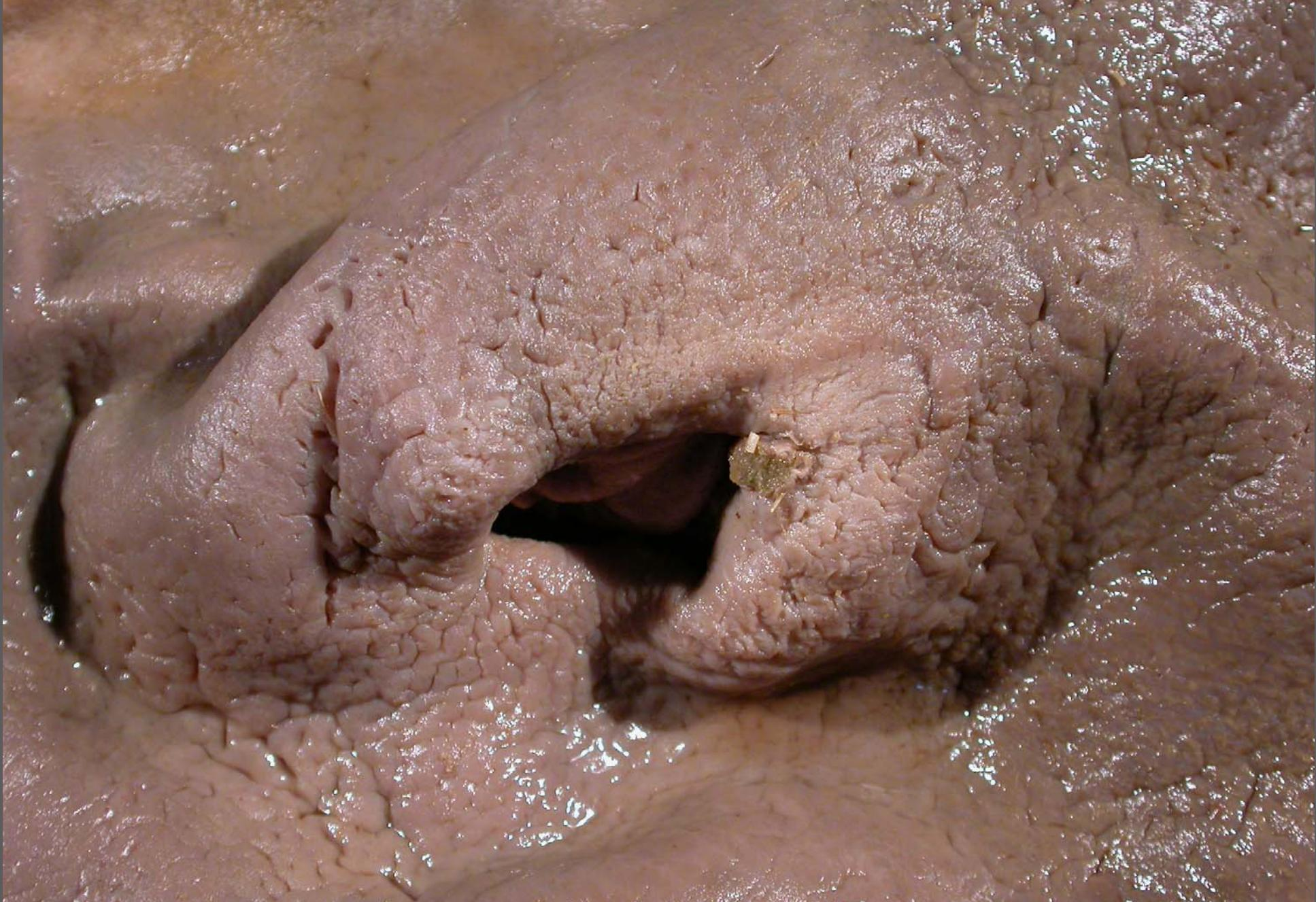

Stomach – surgical duodenogastric anastomosis



Stomach – *Gasterophilus intestinalis* larvae (bots)