



Fawn – small intestine – bacterial enteritis



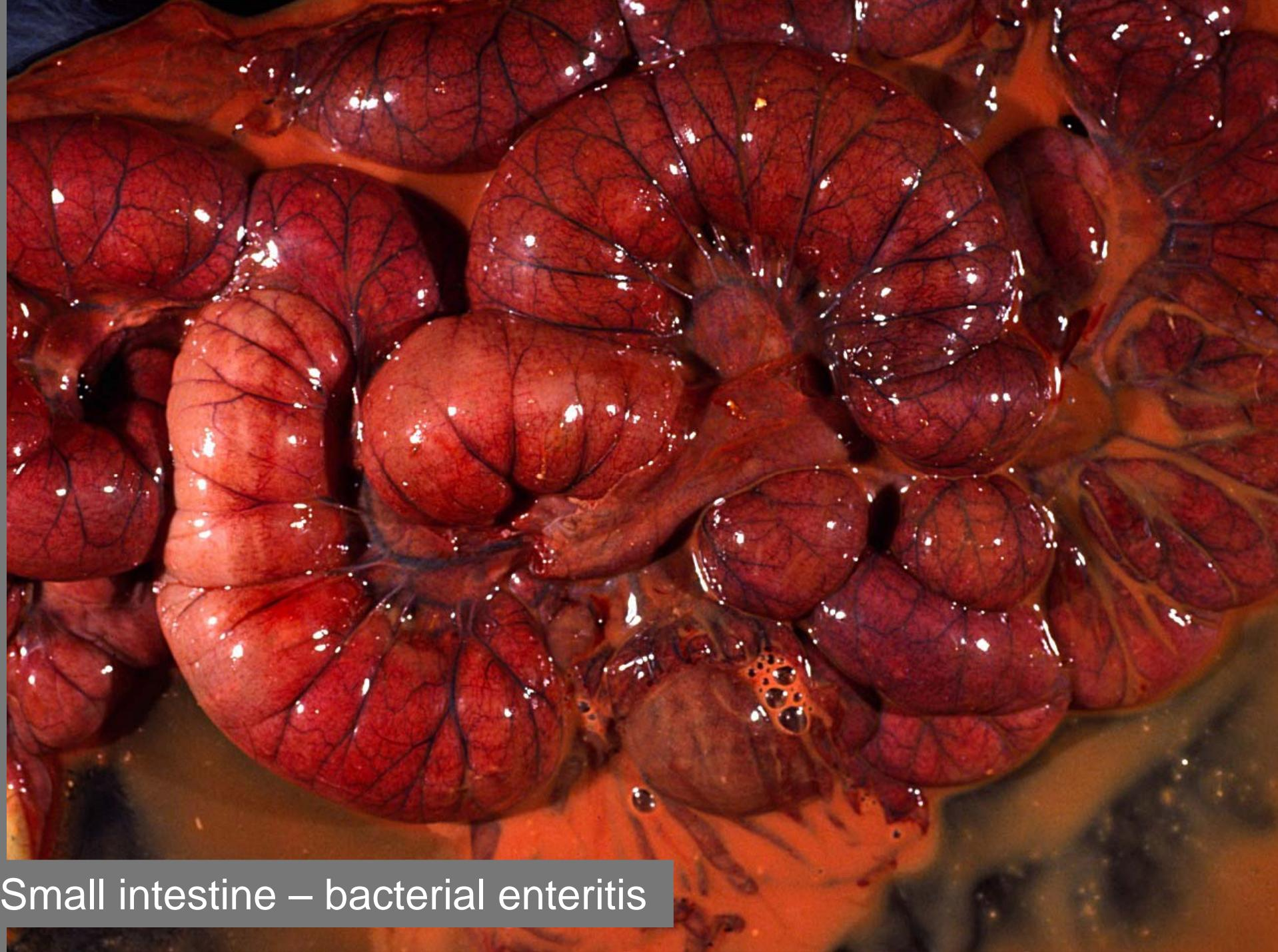

Small intestine – bacterial enteritis



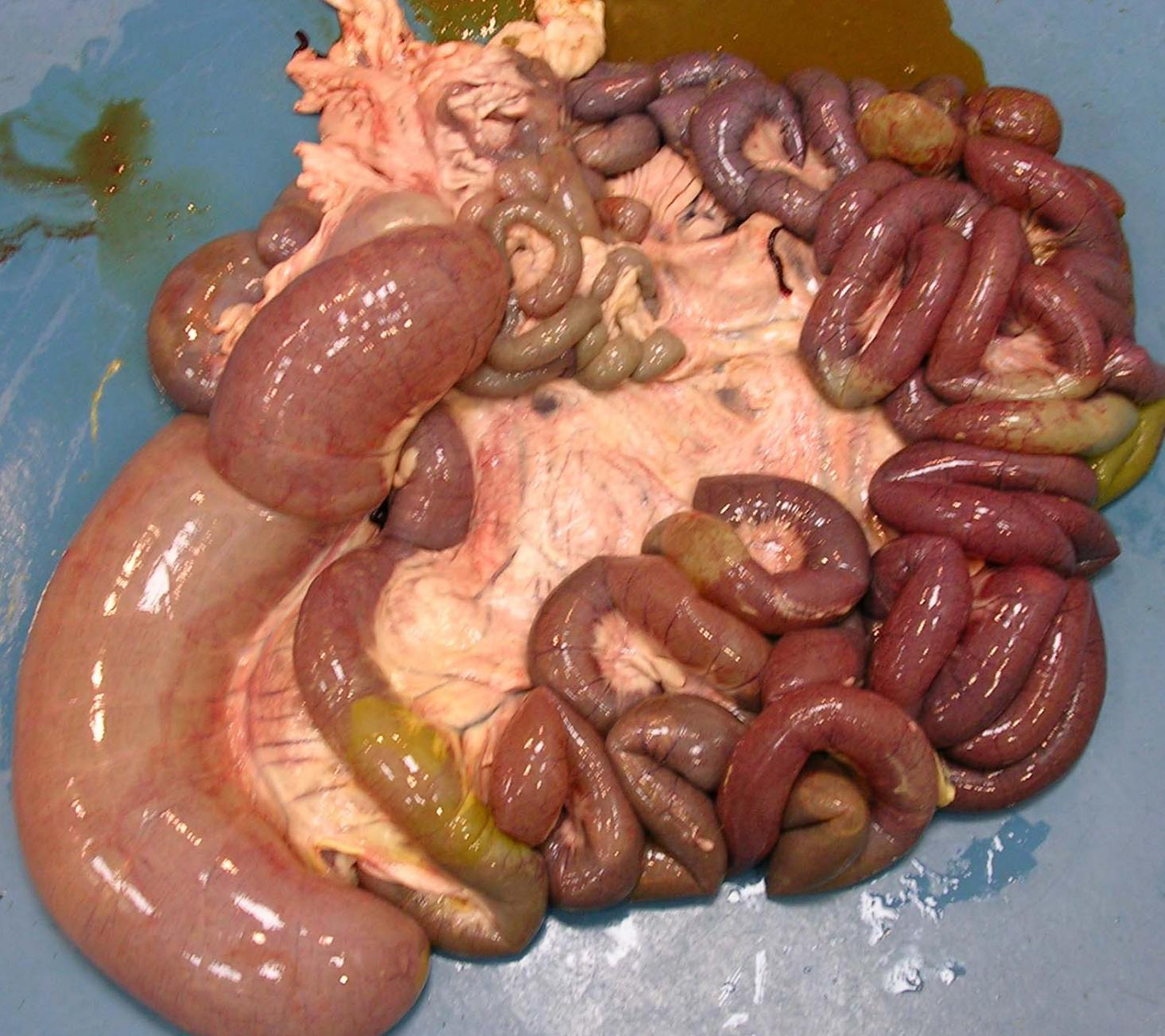

Sheep – intestine – bacterial enterophyllosis – Clostridium



Sheep – intestine – bacterial enterophyllosis – Clostridium



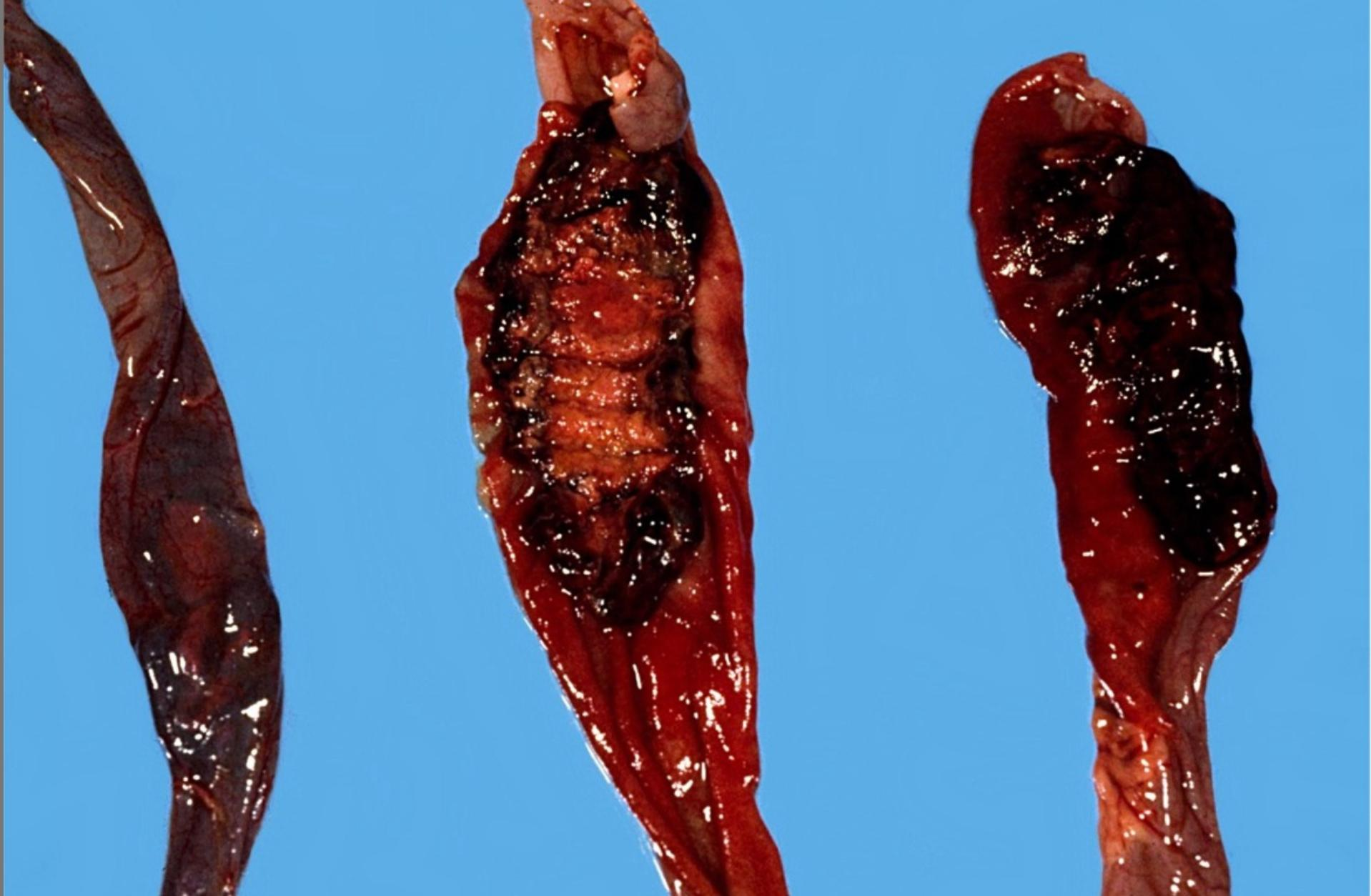

Sheep – intestine – enteritis and Peyer's patch necrosis – mycotic (pestivirus-like lesion)