



Goat – rumen – “plastobezoar”



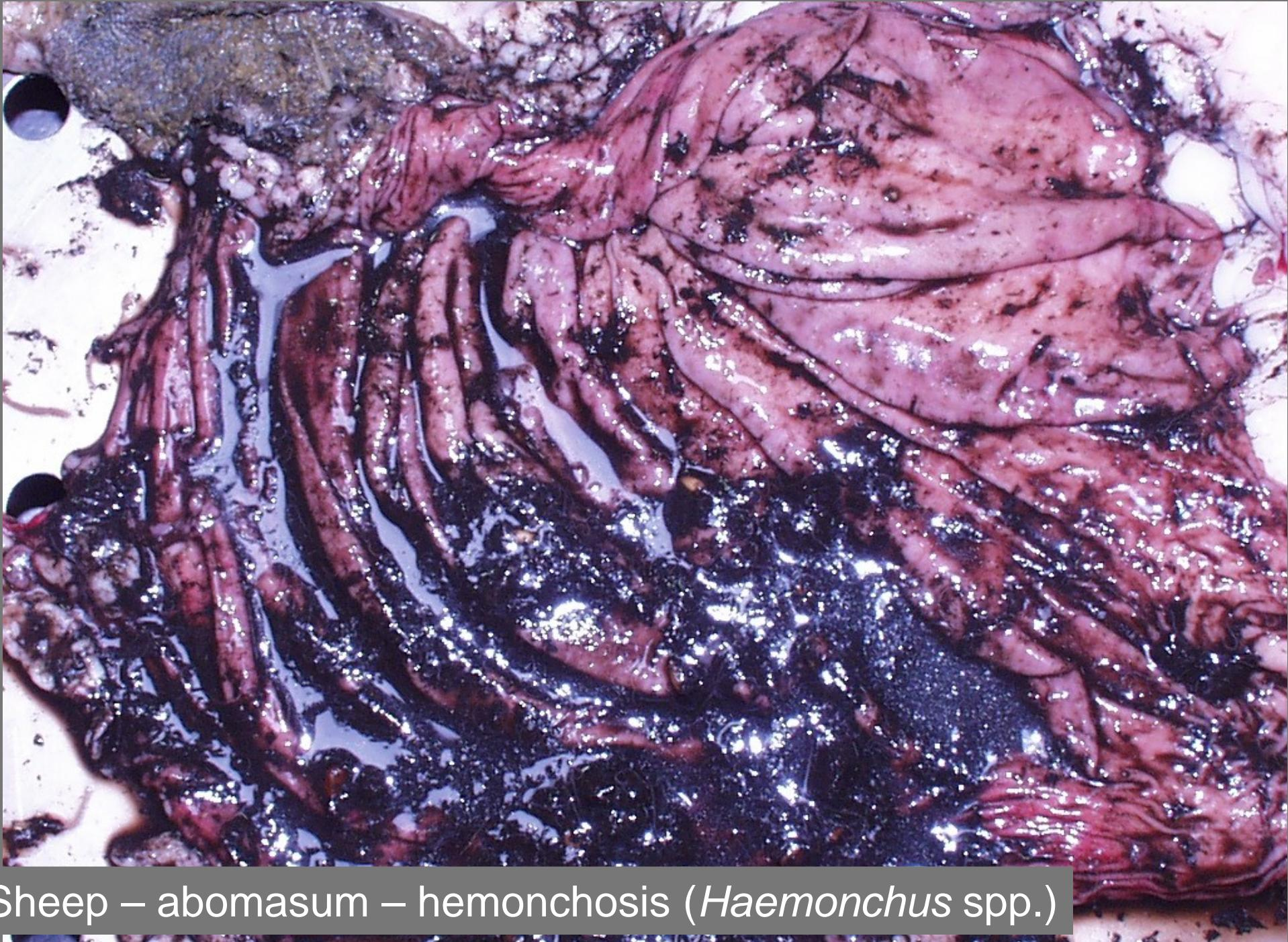

Sheep – abomasum – haemonchosis (*Haemonchus* spp.)



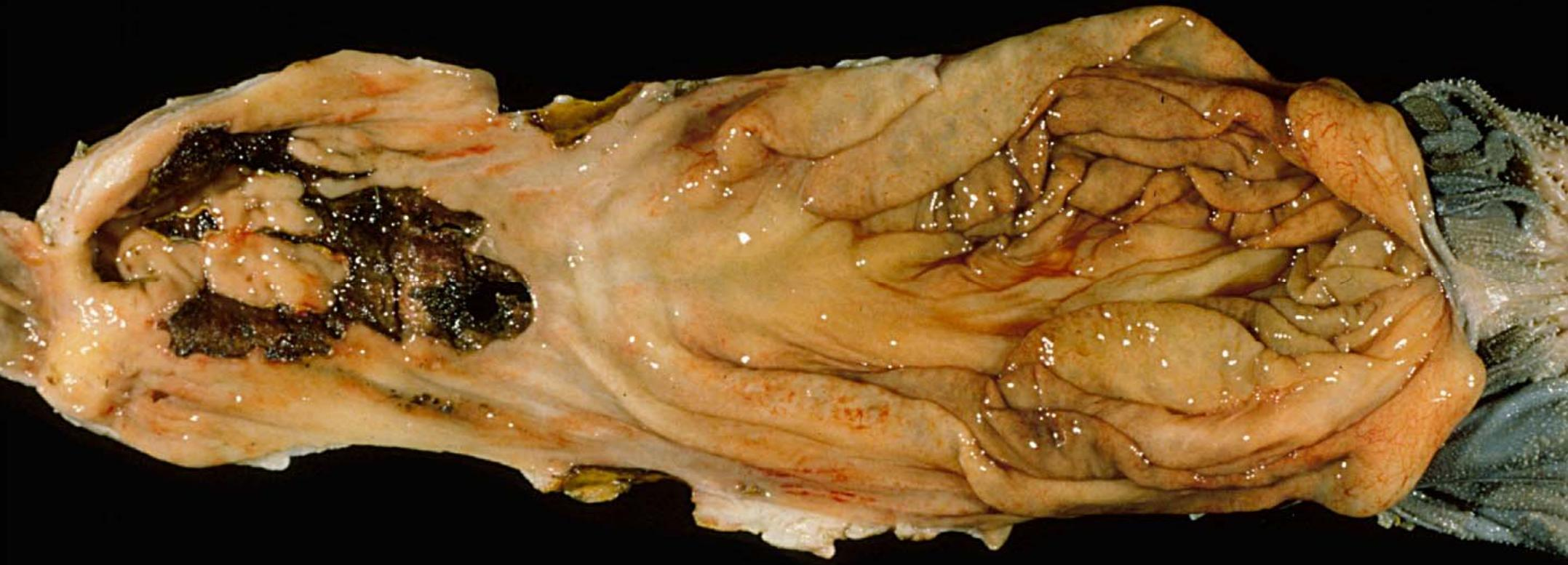

Goat – abomasum – severe chronic ulcer



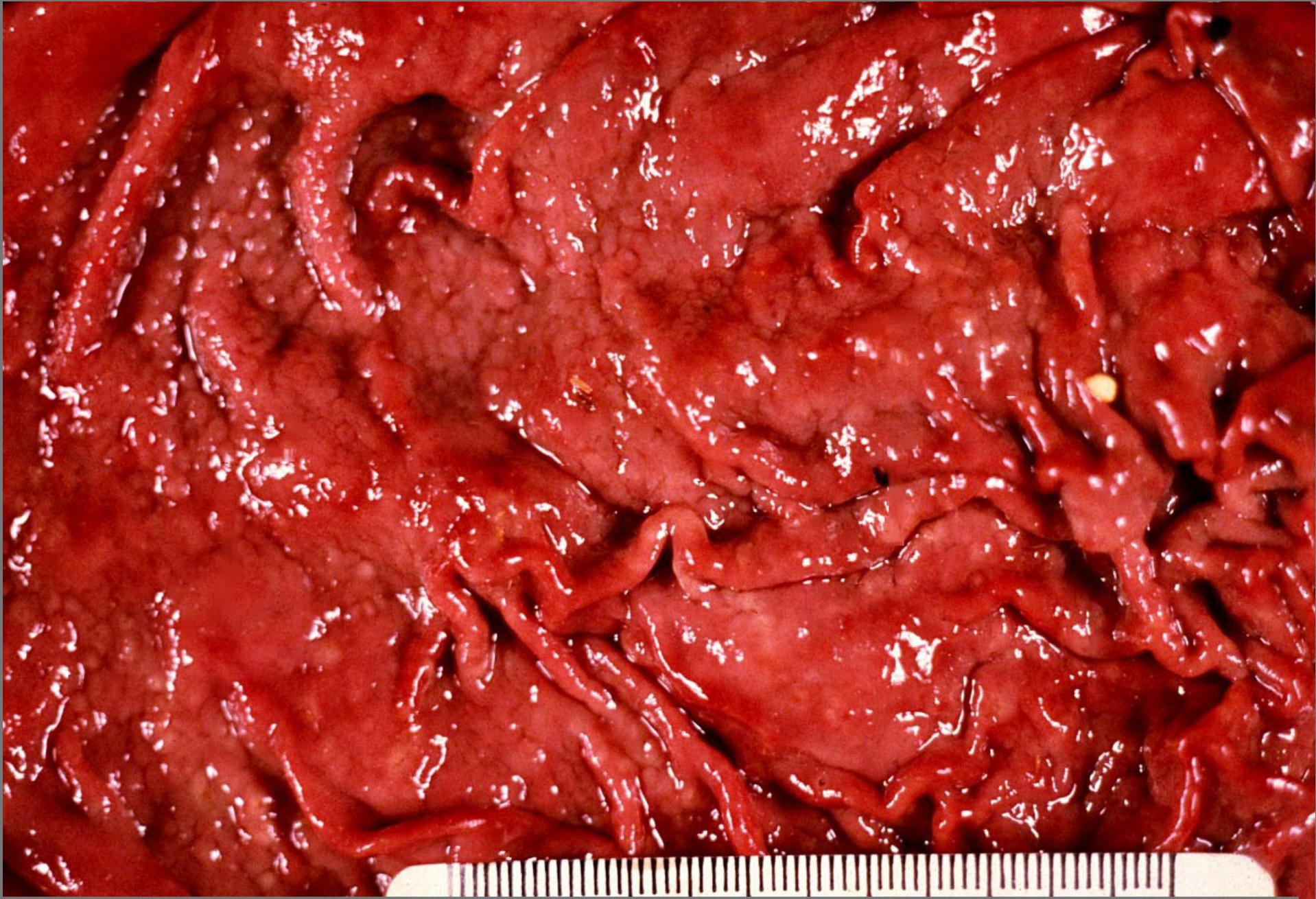

Sheep – abomasum – multifocal proliferative abomasitis - *Ostertagia*



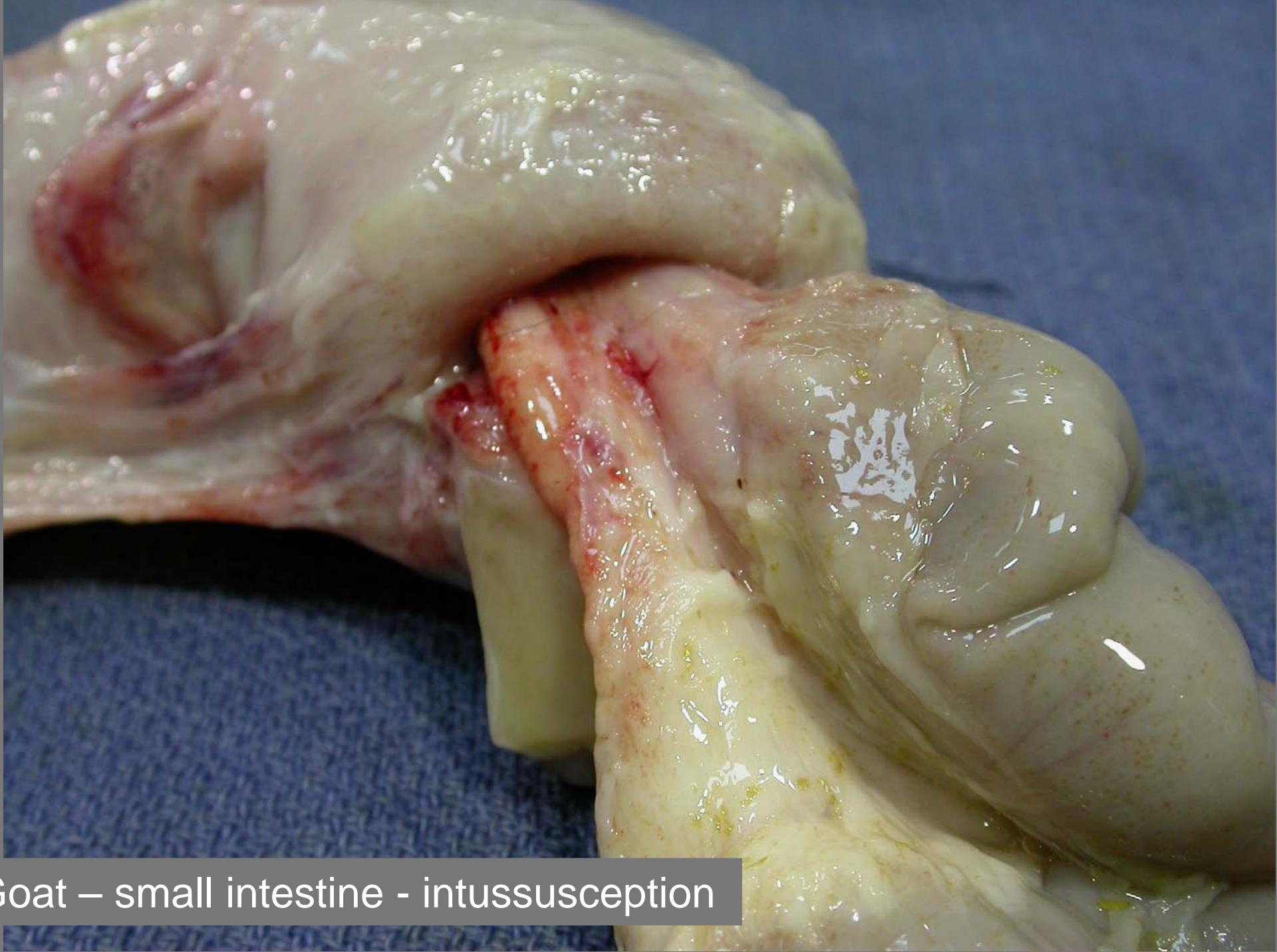

Goat – small intestine - intussusception