



Sheep. Esophagus. *Sarcocystis tenella*.



Rumen – foamy bloat



Sheep – abomasal atony - impaction



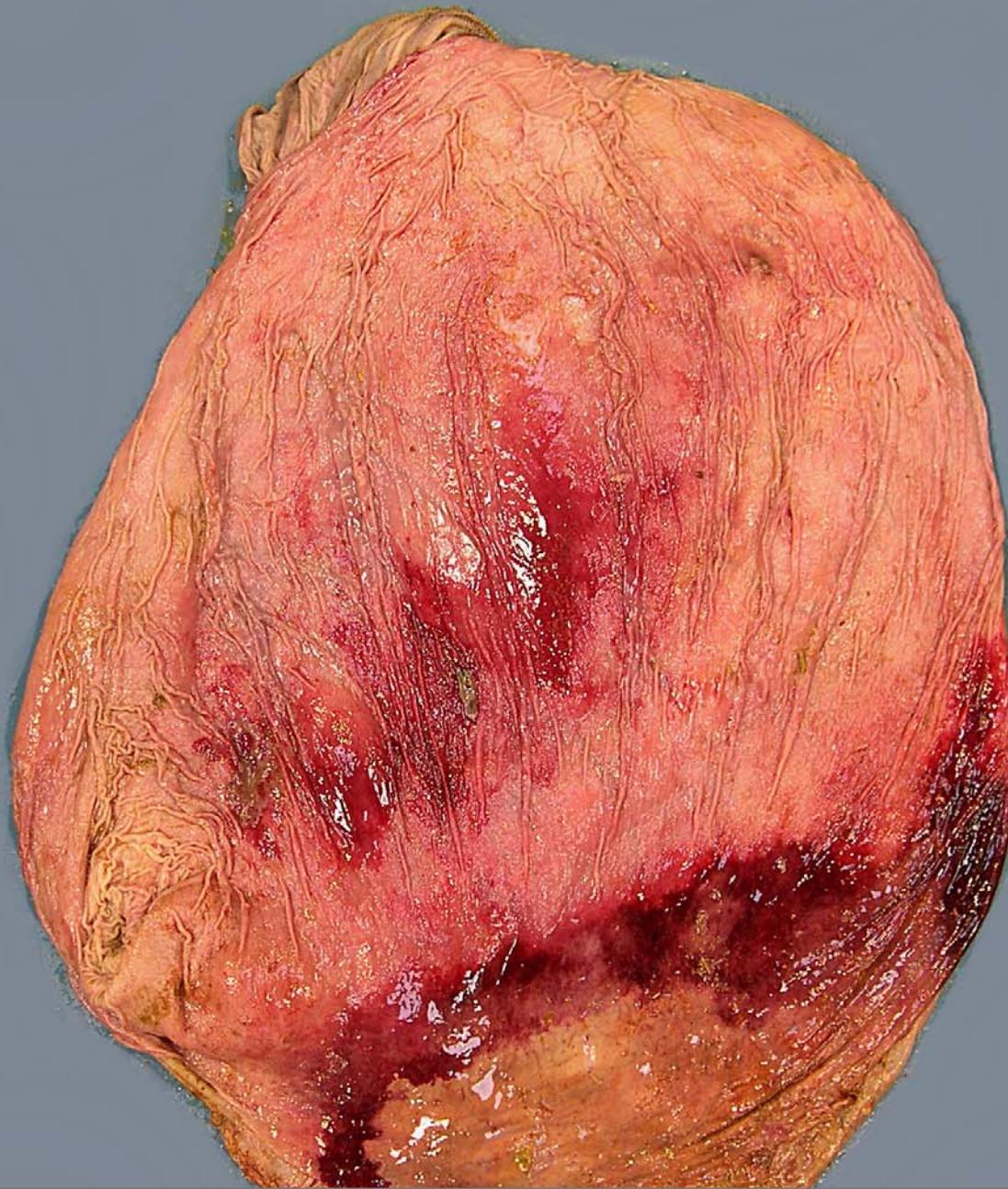

Sheep – abomasal atony – impaction – secondary mycotic hemorrhagic necrosis



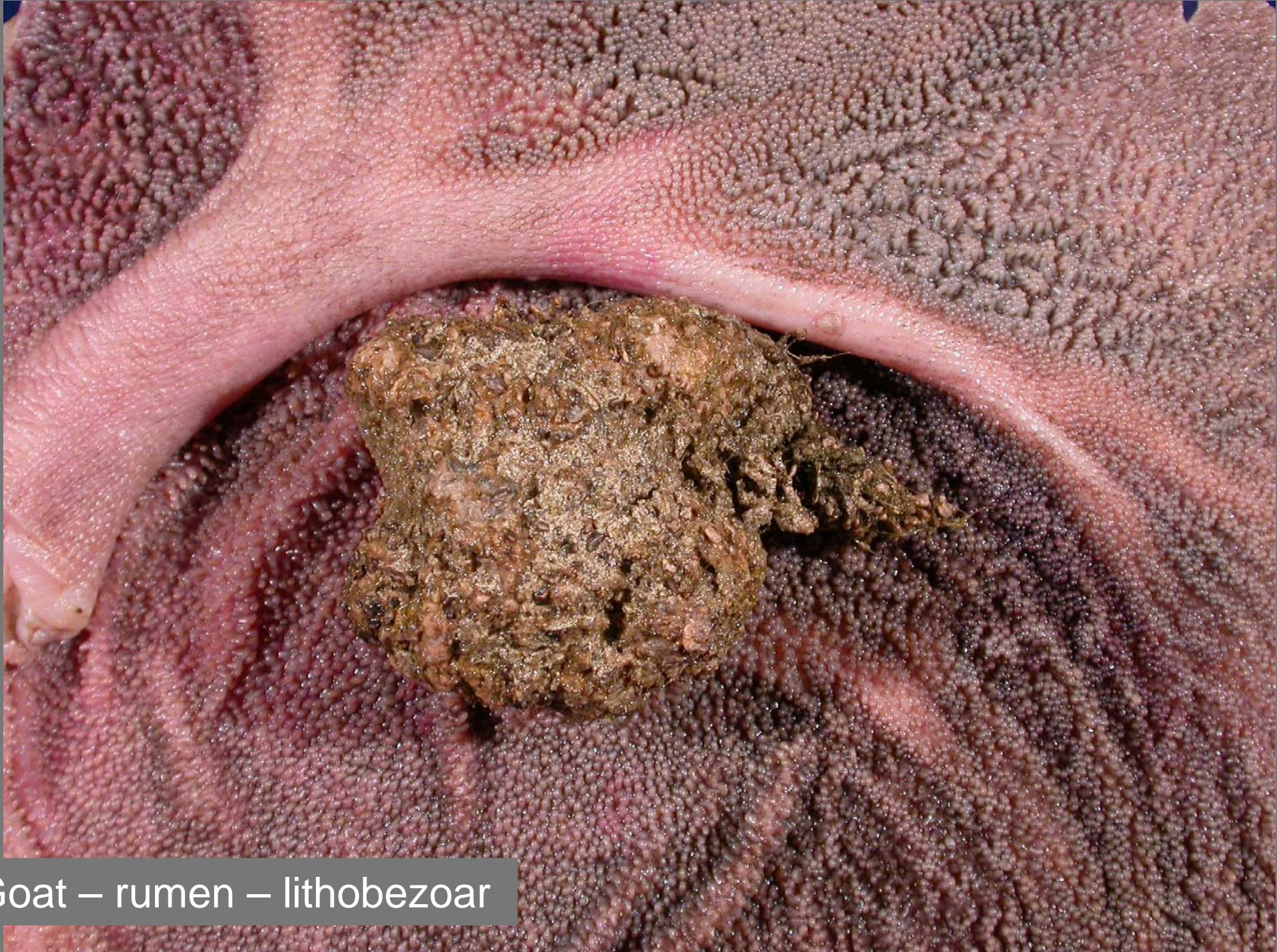

Goat – rumen – lithobezoar