Erosive ulcerative necrotizing glossitis
Rinderpest morbillivirus



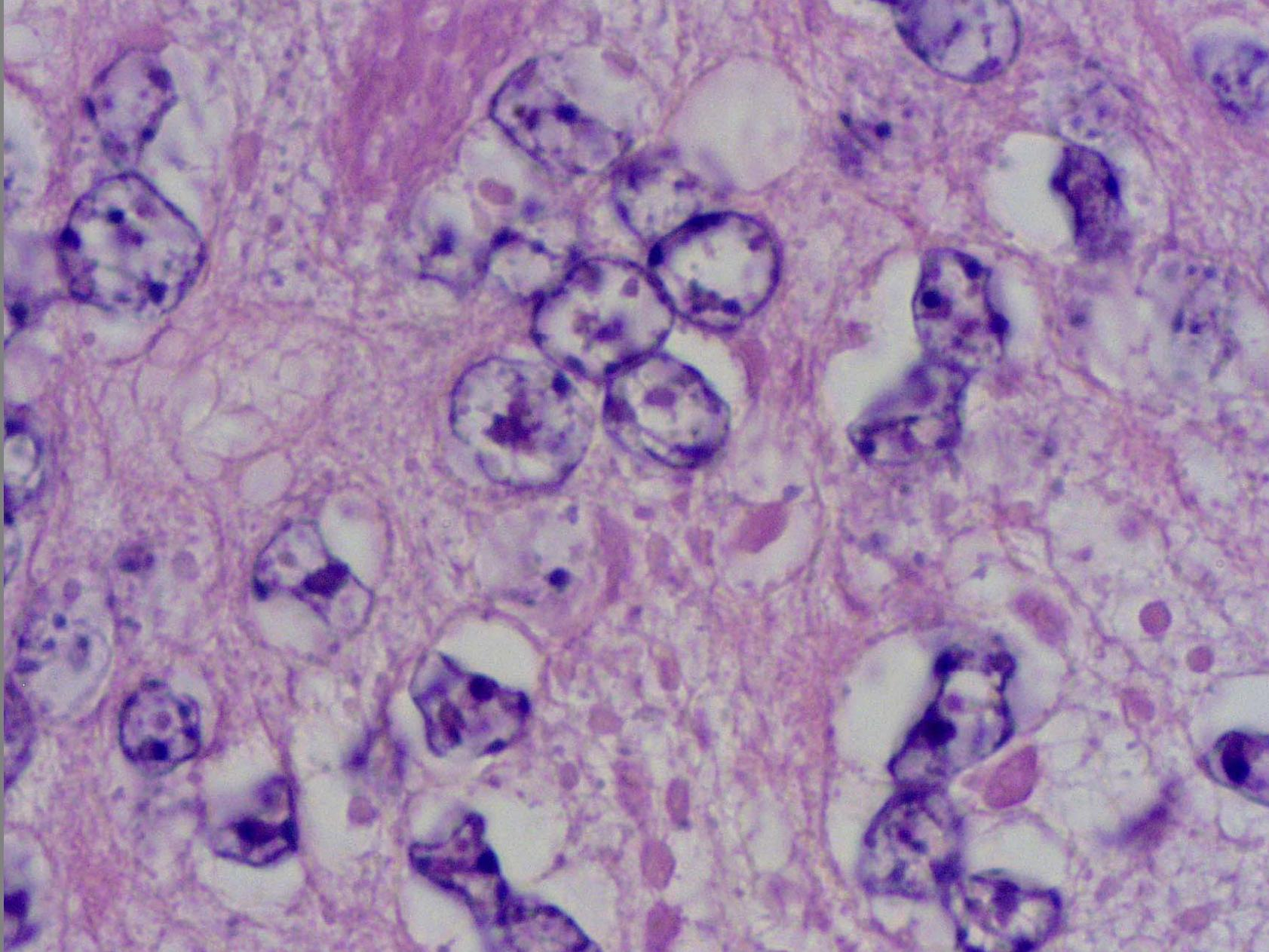

Oral epithelium – syncytium – and viral inclusions -
Rinderpest morbillivirus



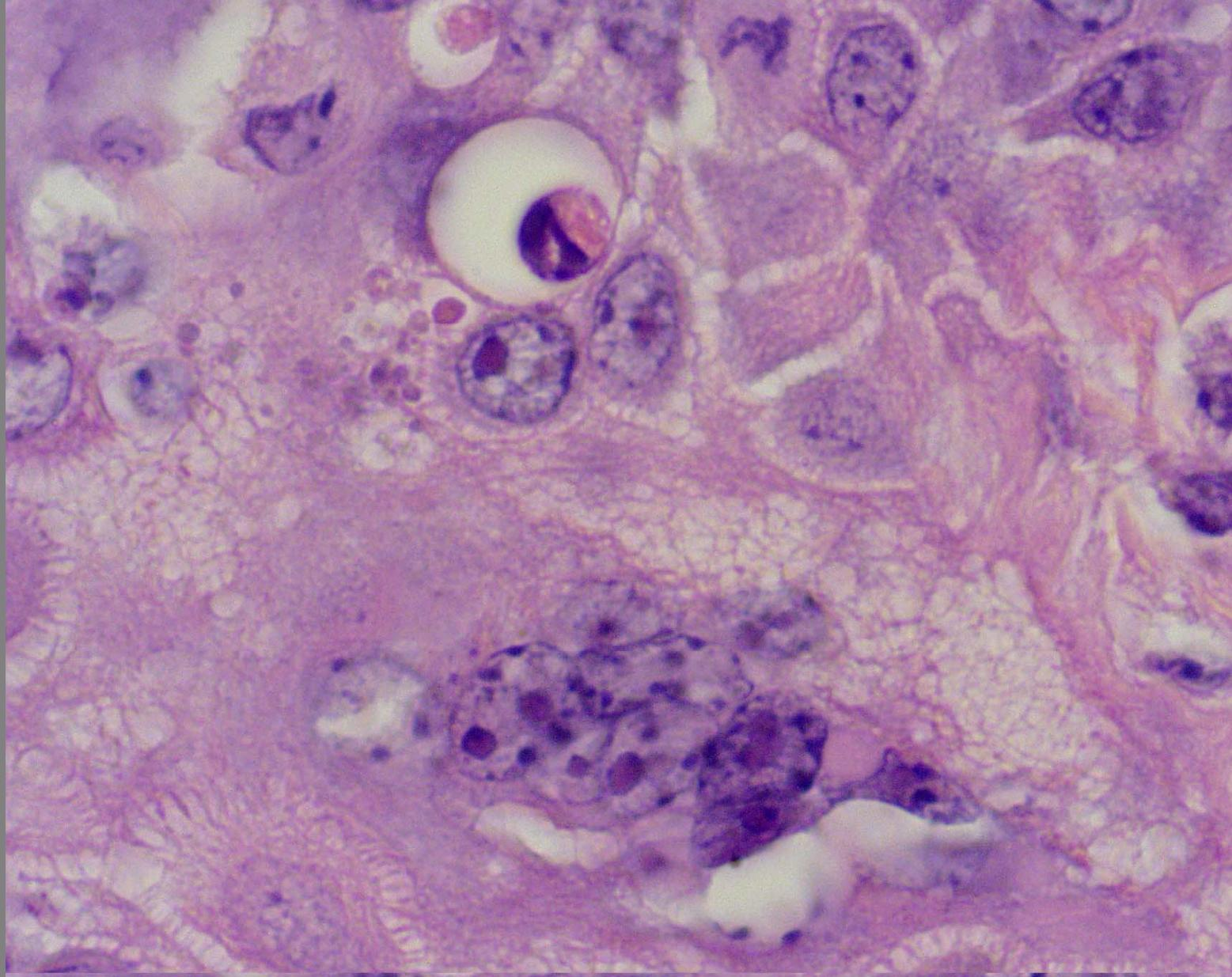

Oral epithelium – syncytium and single cell necrosis -
Rinderpest morbillivirus



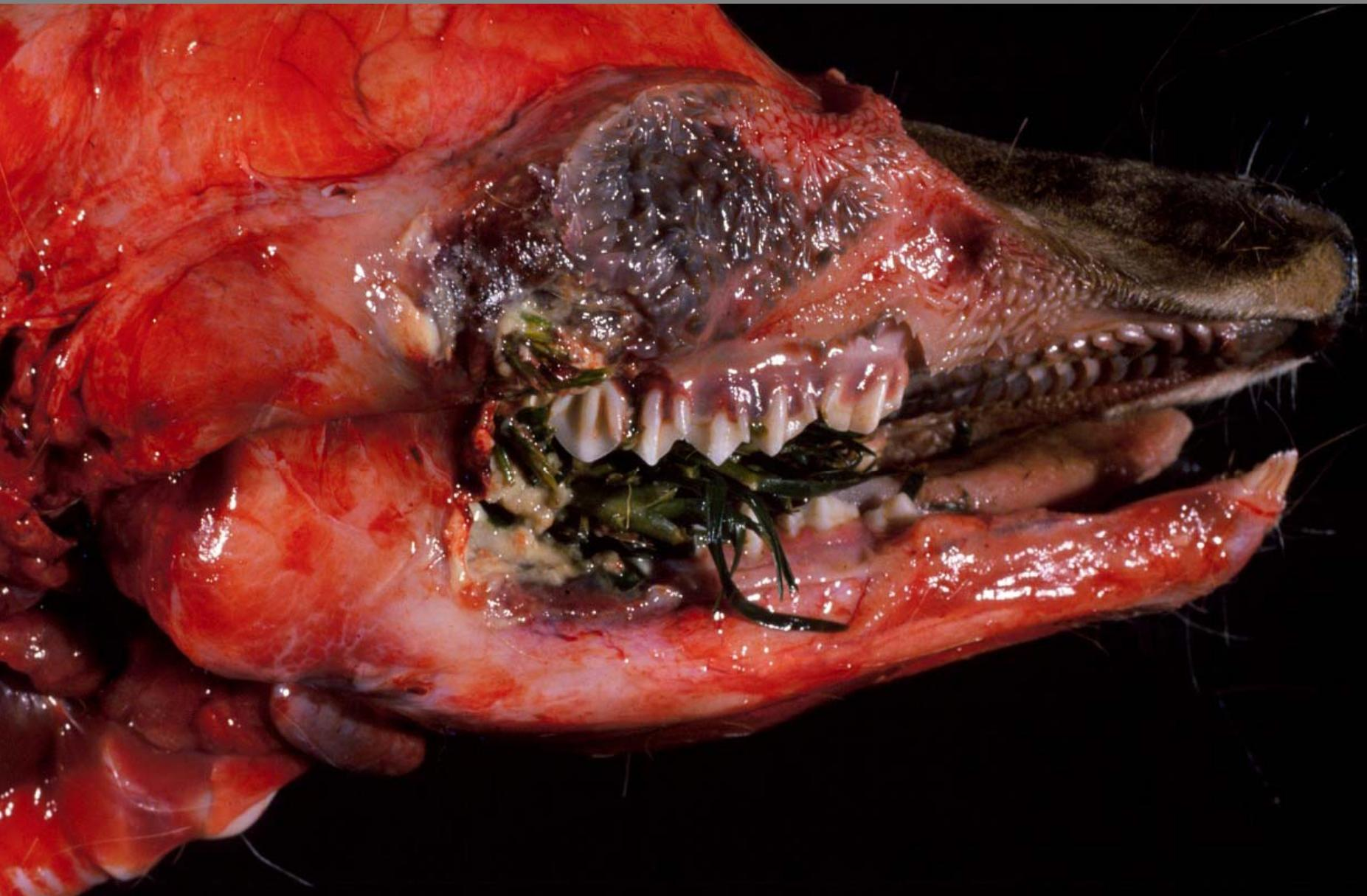

Fawn – gangrenous stomatitis periodontitis and
osteomyelitis – *Fusobacterium necrophorum*



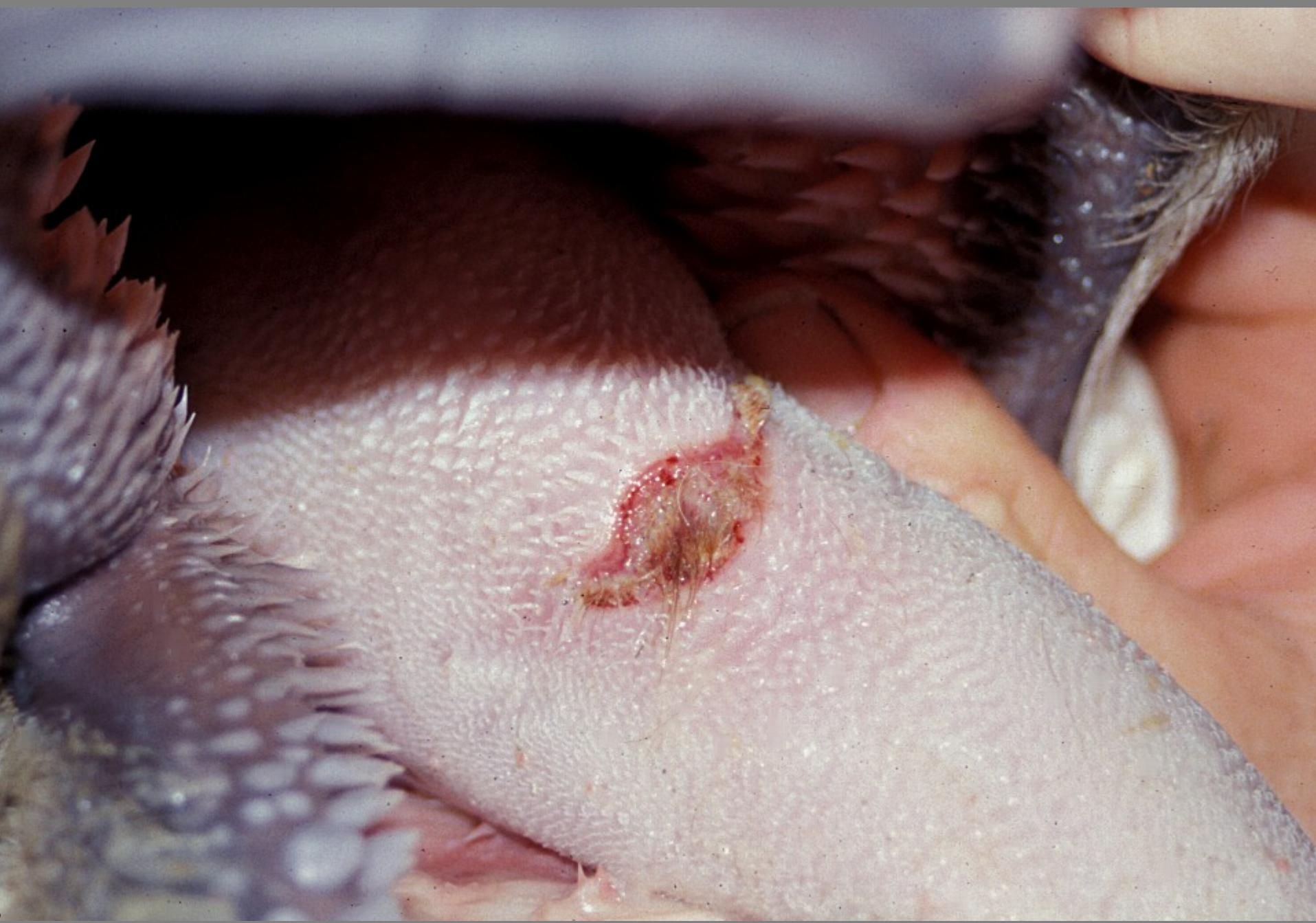

Lingual fossa ulcer – trauma and *Actinobacillus lignieresii*