

Goat. Erosive ulcerative stomatitis and pharyngitis.
Pest des petites ruminants morbillivirus



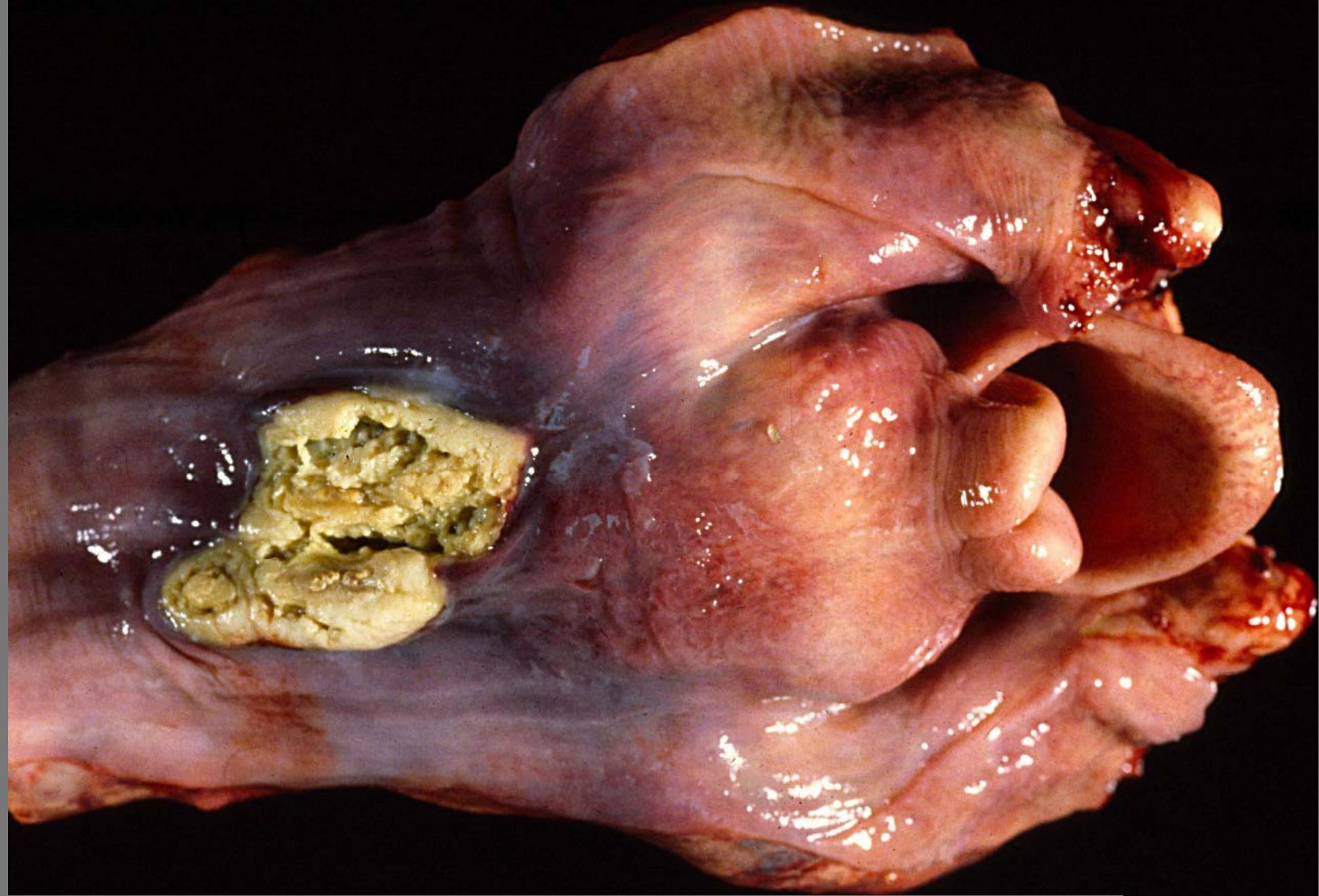

Goat. Esophagus. Coagulative necrosis. *Fusobacterium* spp.



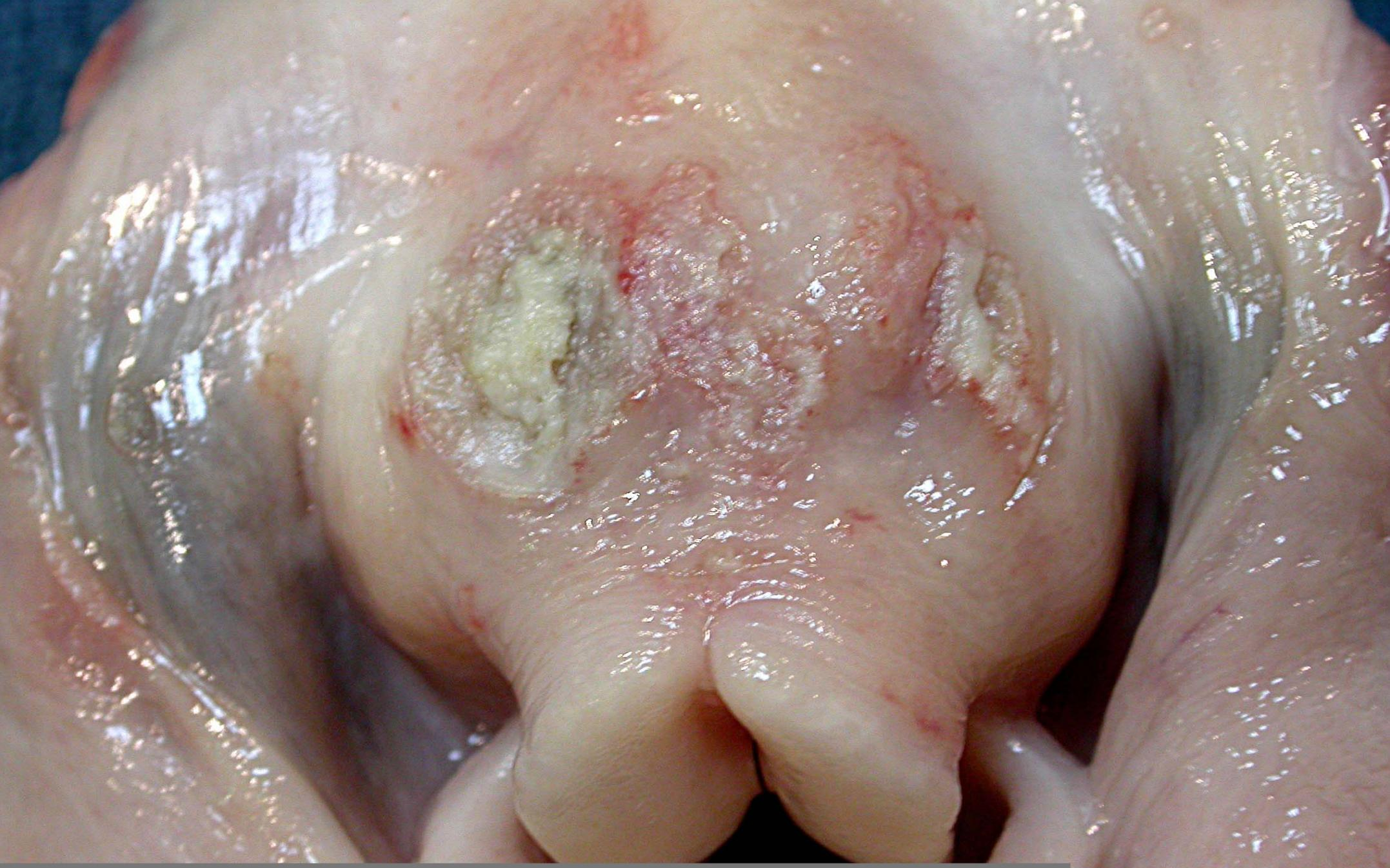

Goat. Pharynx. Coagulative necrosis. *Fusobacterium* spp



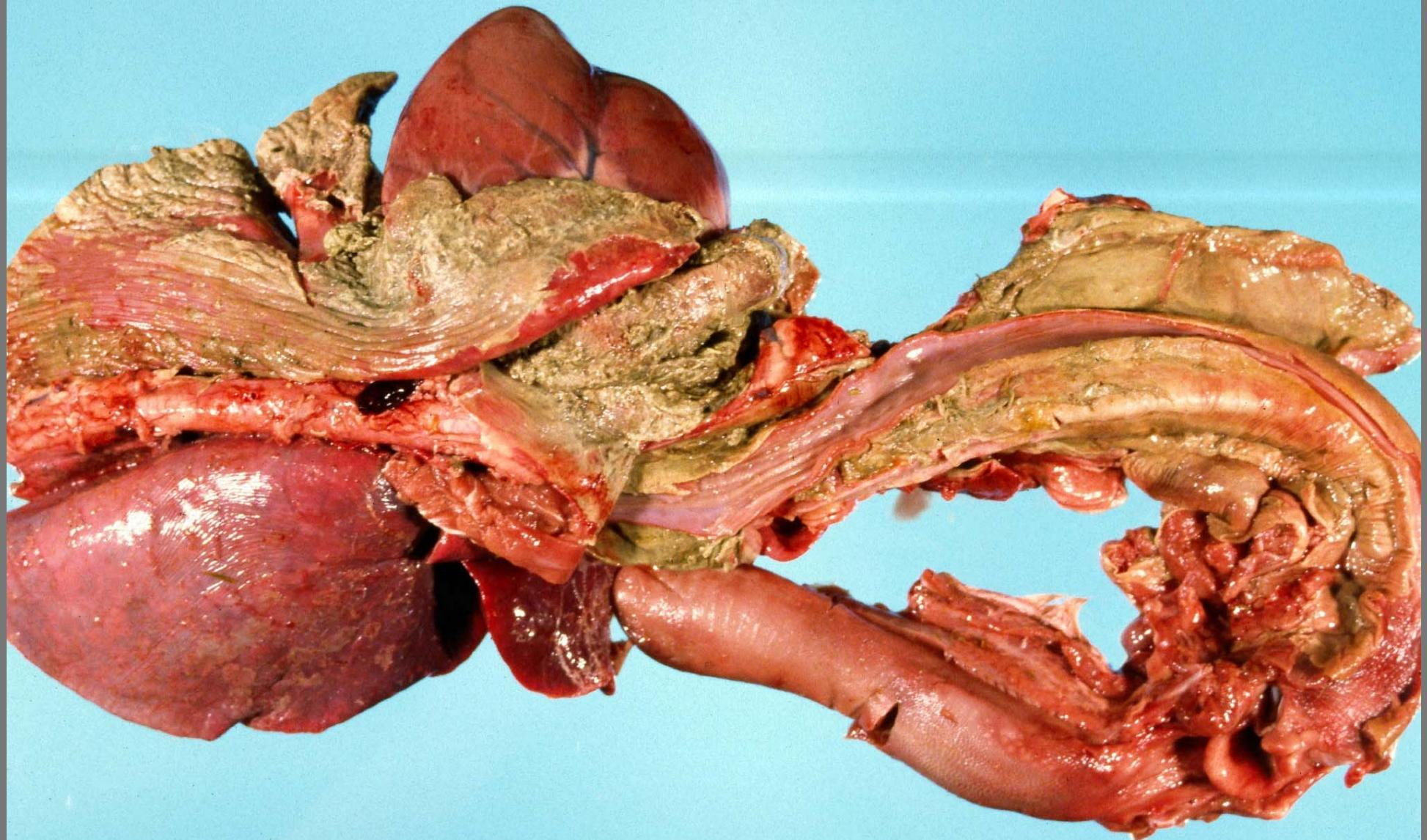

Deer. Esophagus. Rupture with mediastinitis and pleuritis



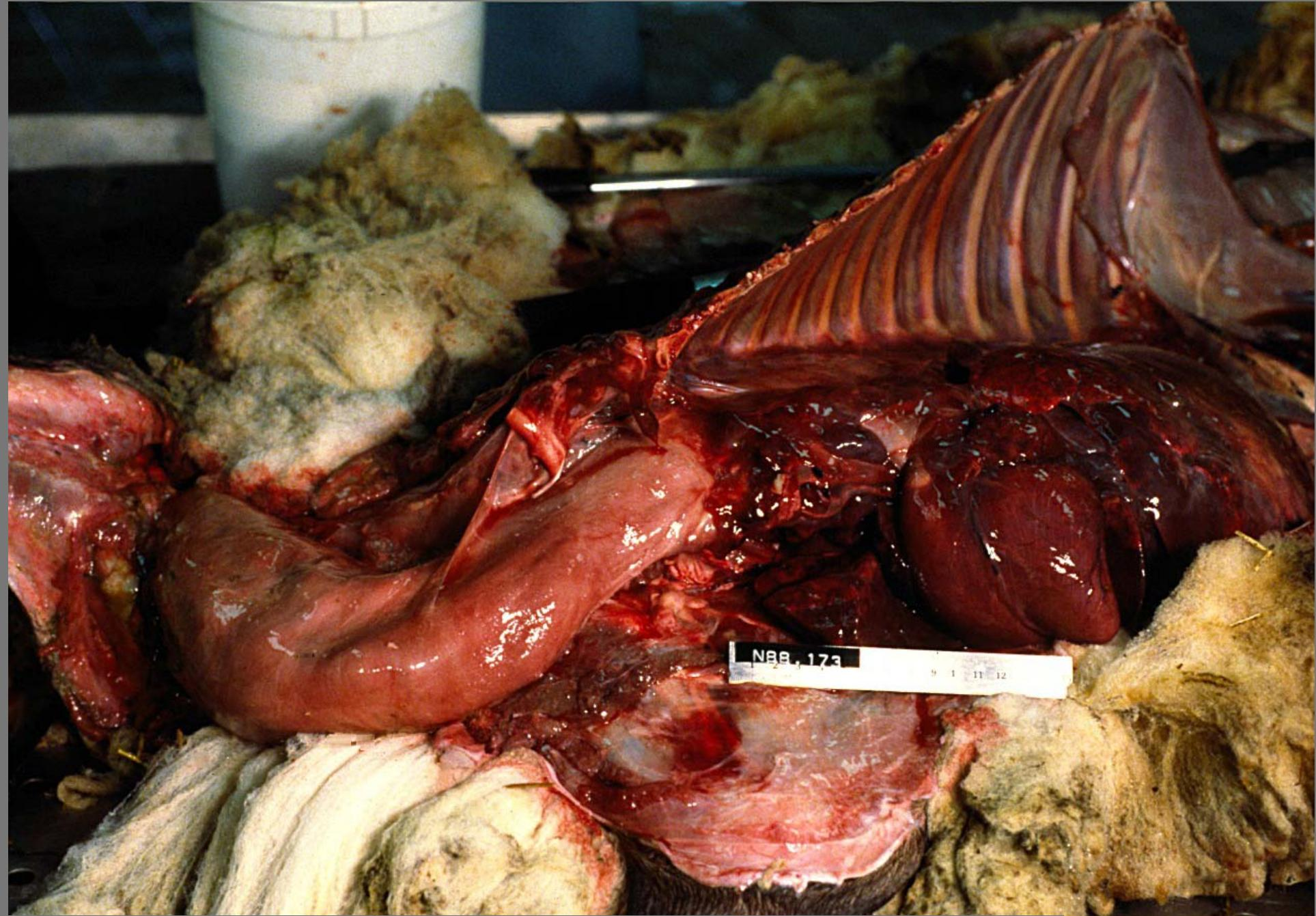

Sheep. Megaesophagus (abscess compression, very rare)