Intestine – Nematodiasis



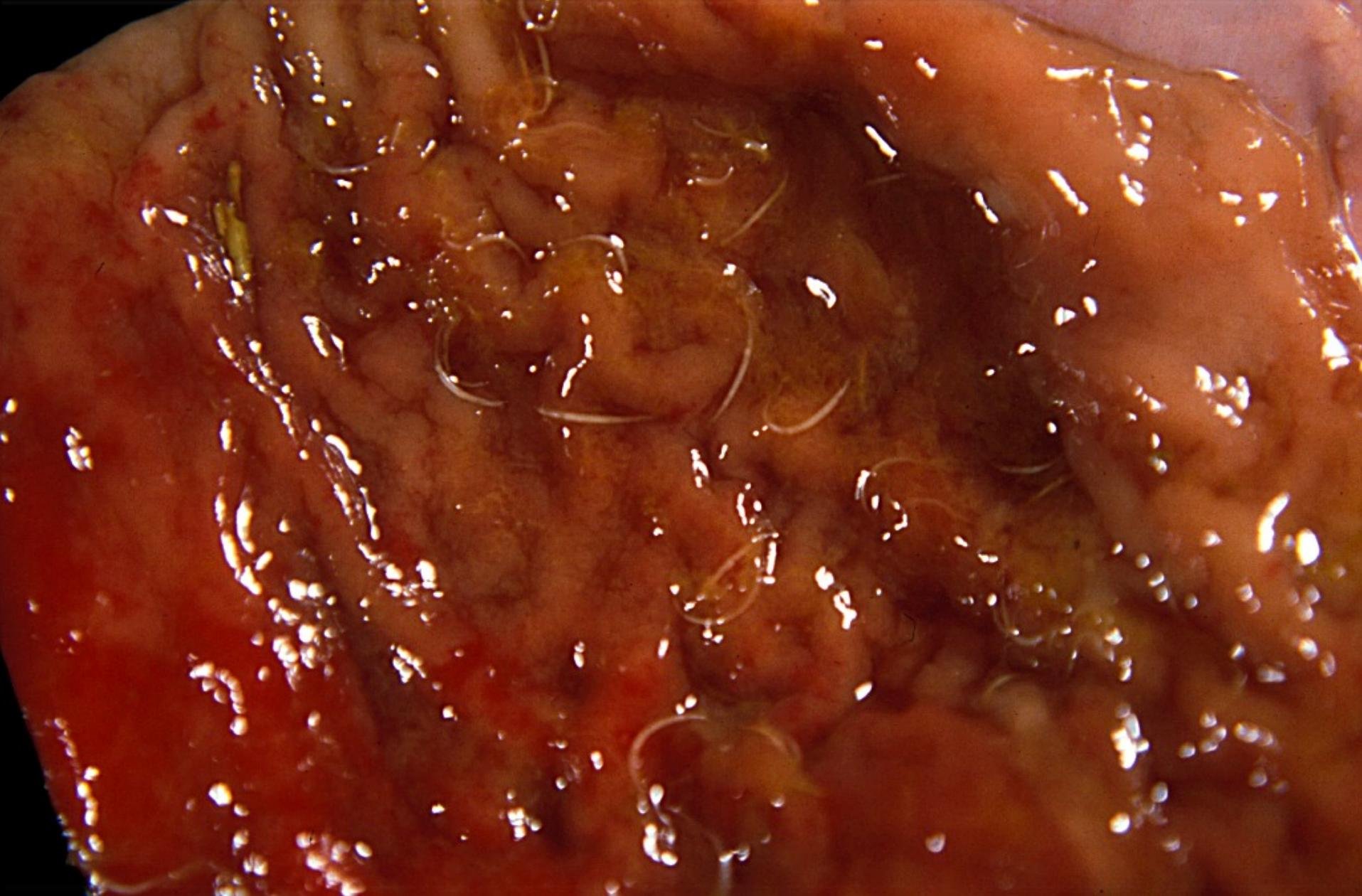

Cecum – catarrhal typhlitis – *Trichuris discolor*



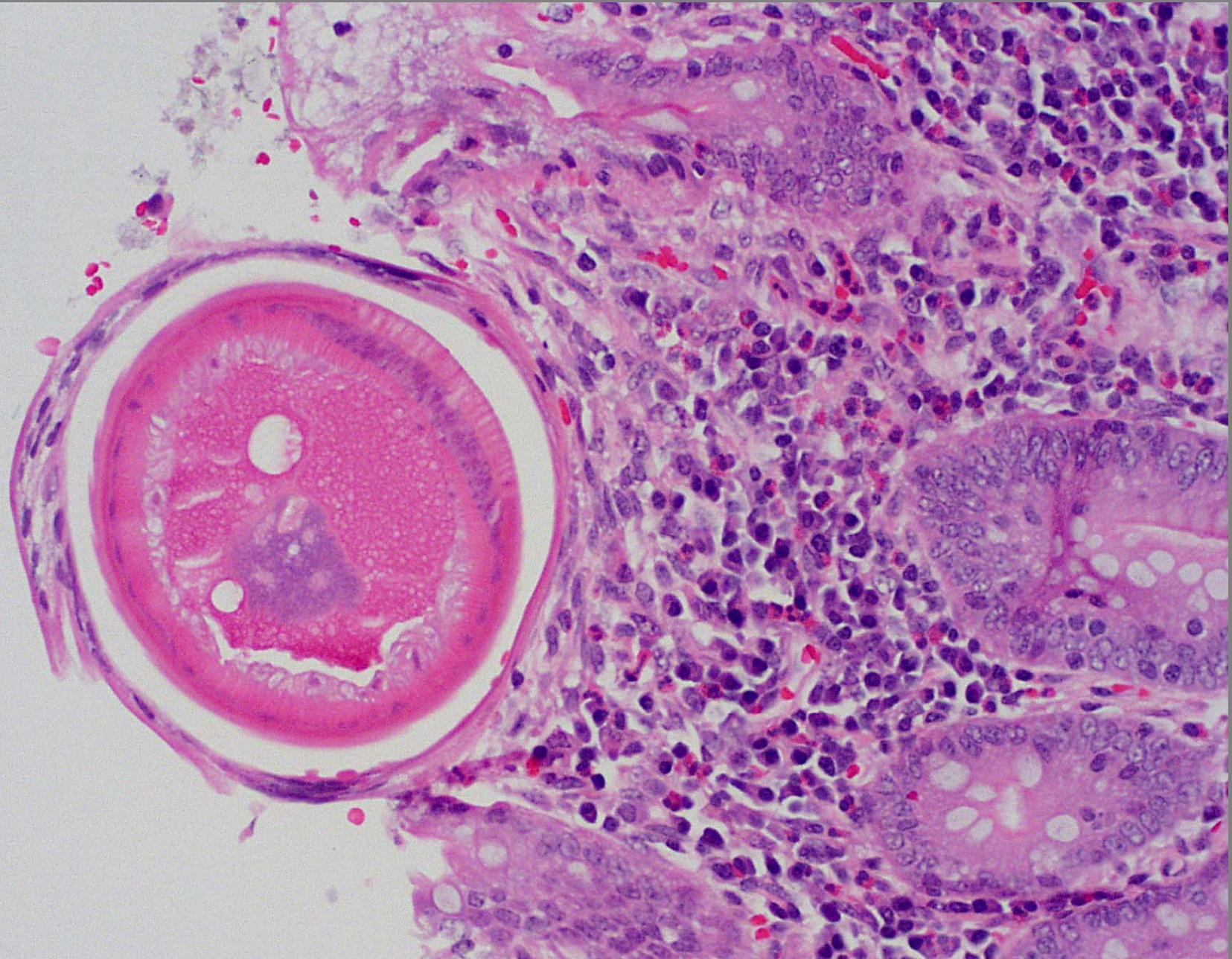

Cecum – chronic typhlitis – *Trichuris disolor*



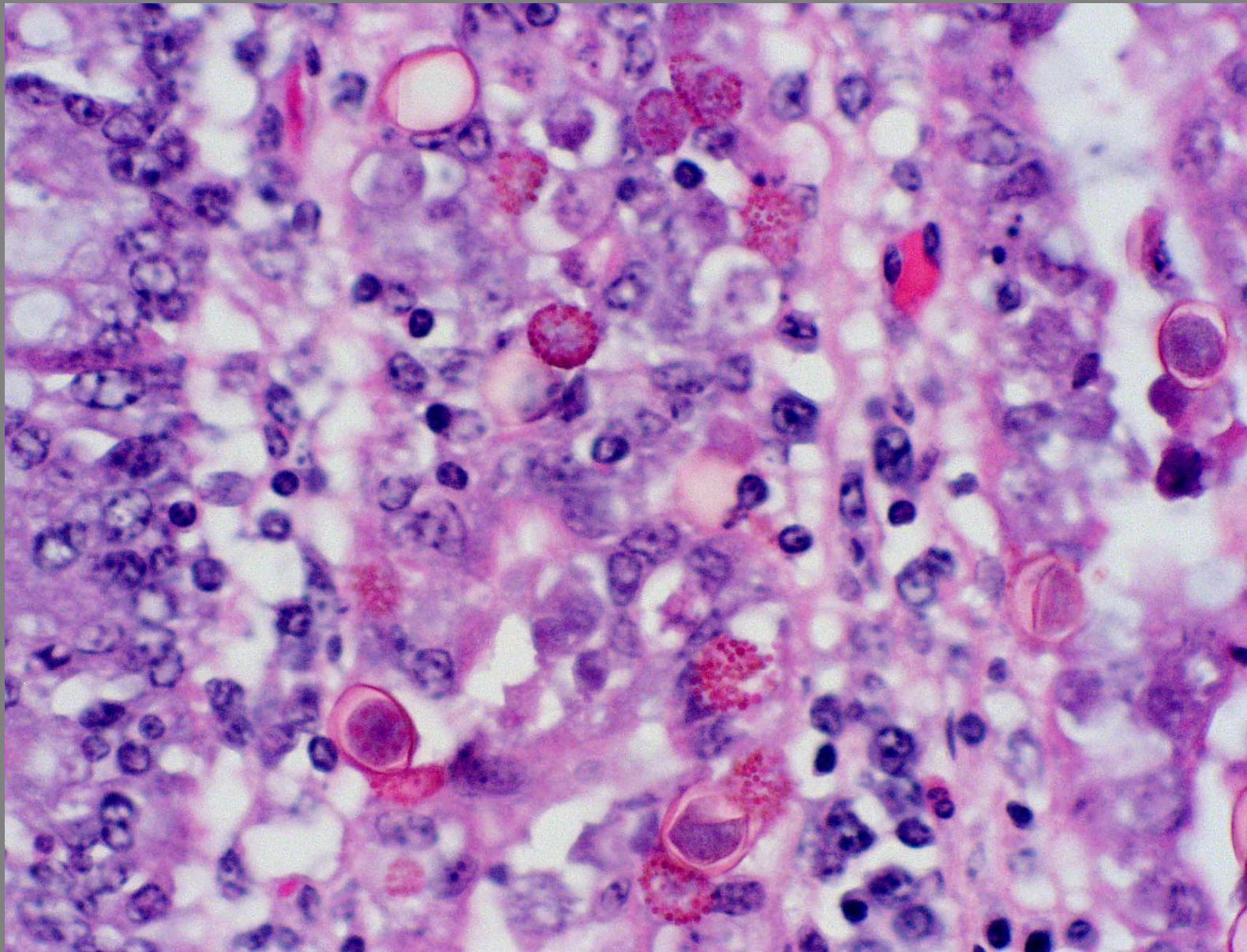

Calf – ileum – chronic enteritis– coccidiosis – *Eimeria bovis* and *Eimeria zurnii* (a few)



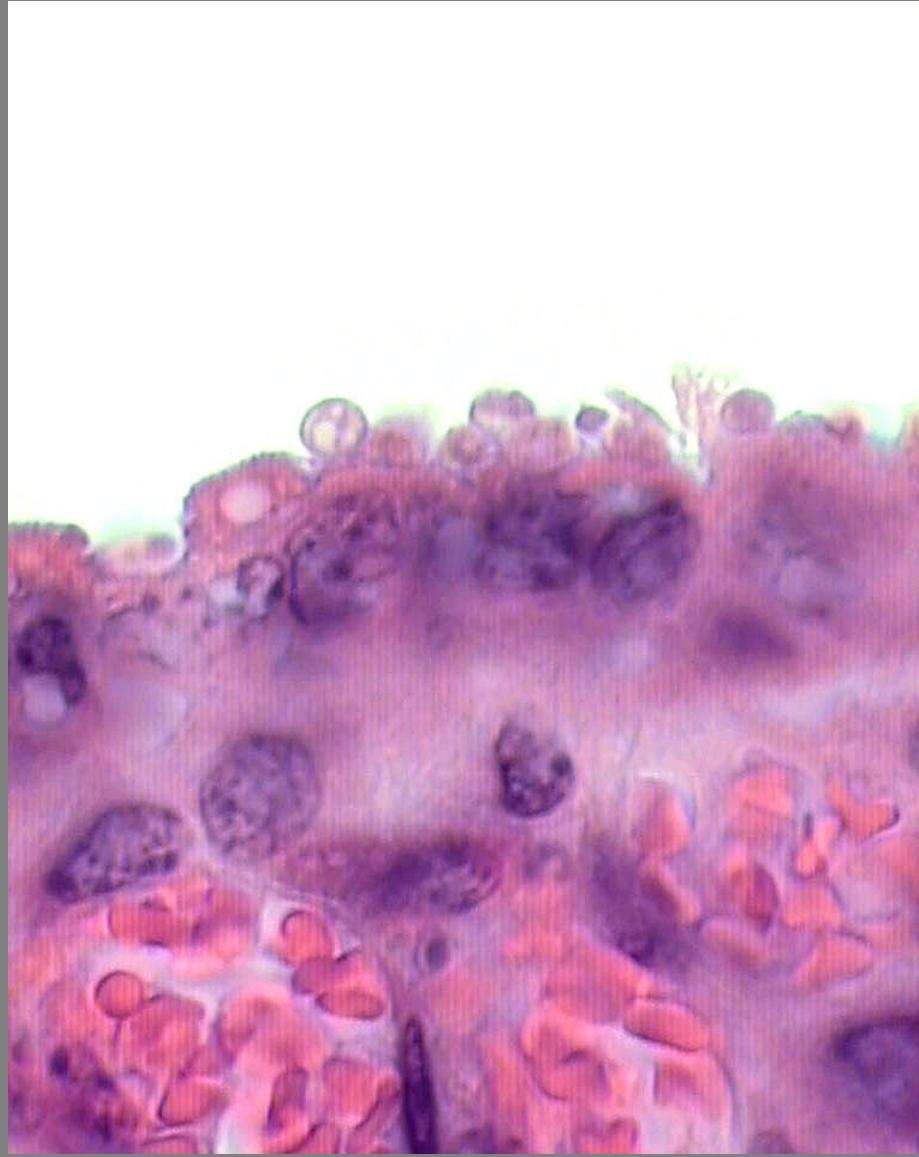

Calf – ileum – *Cryptosporidium parvum*