



Jejunum – hemorrhagic syndrome – ulceration and intraluminal hematoma – etiology unknown (not mycotic)



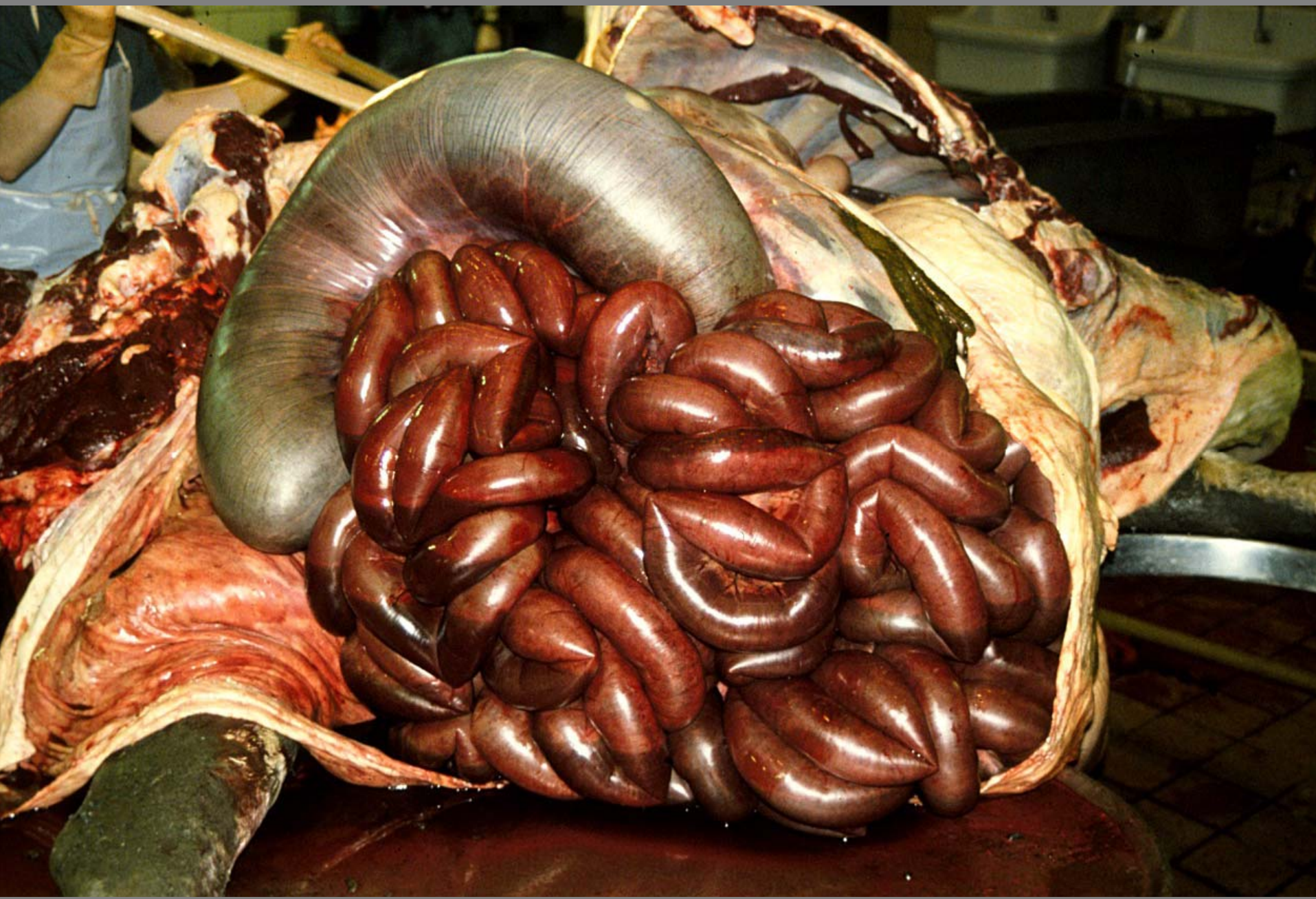

Small and large intestine - volvulus



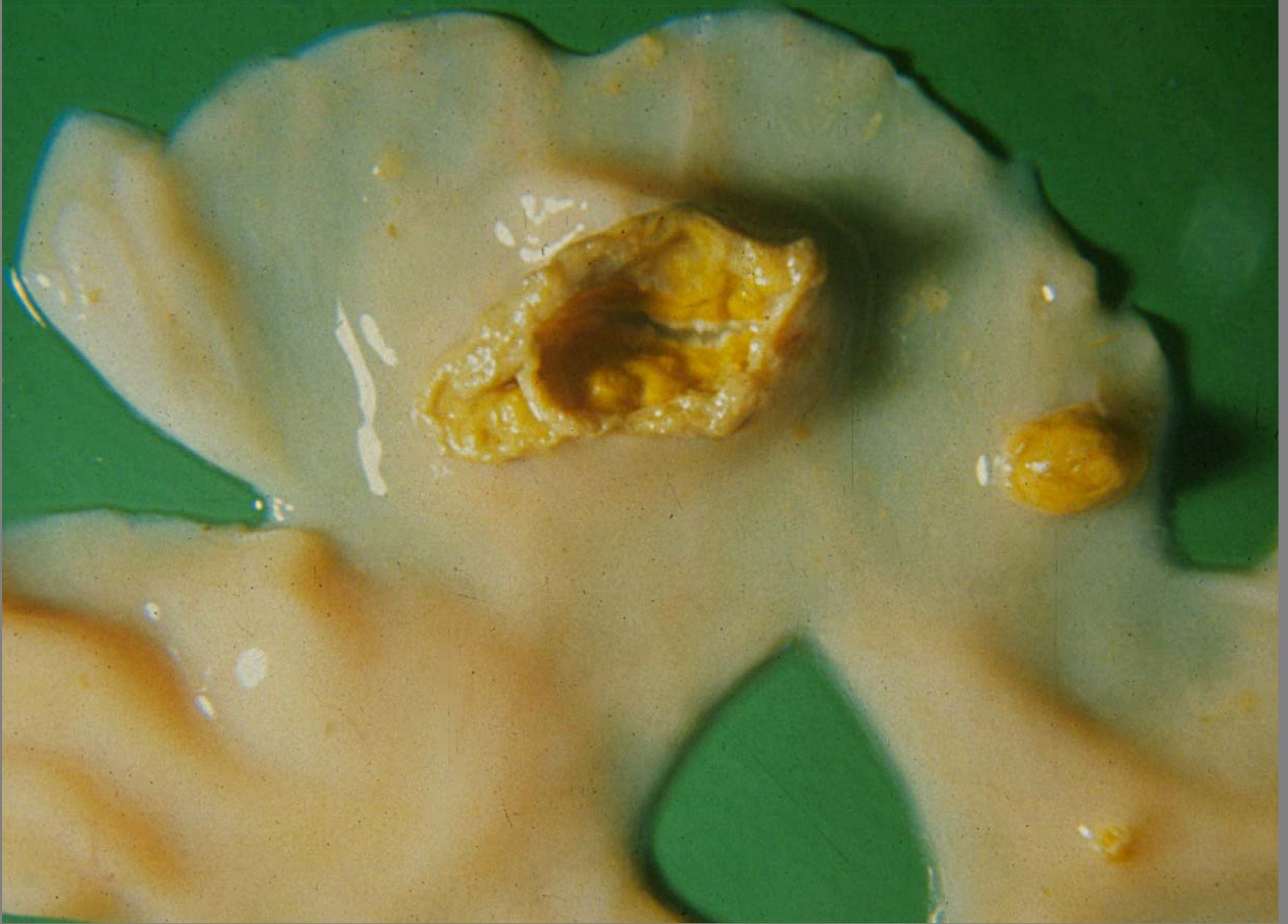

Small intestine – ulcerative granulomatous caseous enteritis
– *Mycobacterium bovis* – Italy 1954 – G. Mandelli.



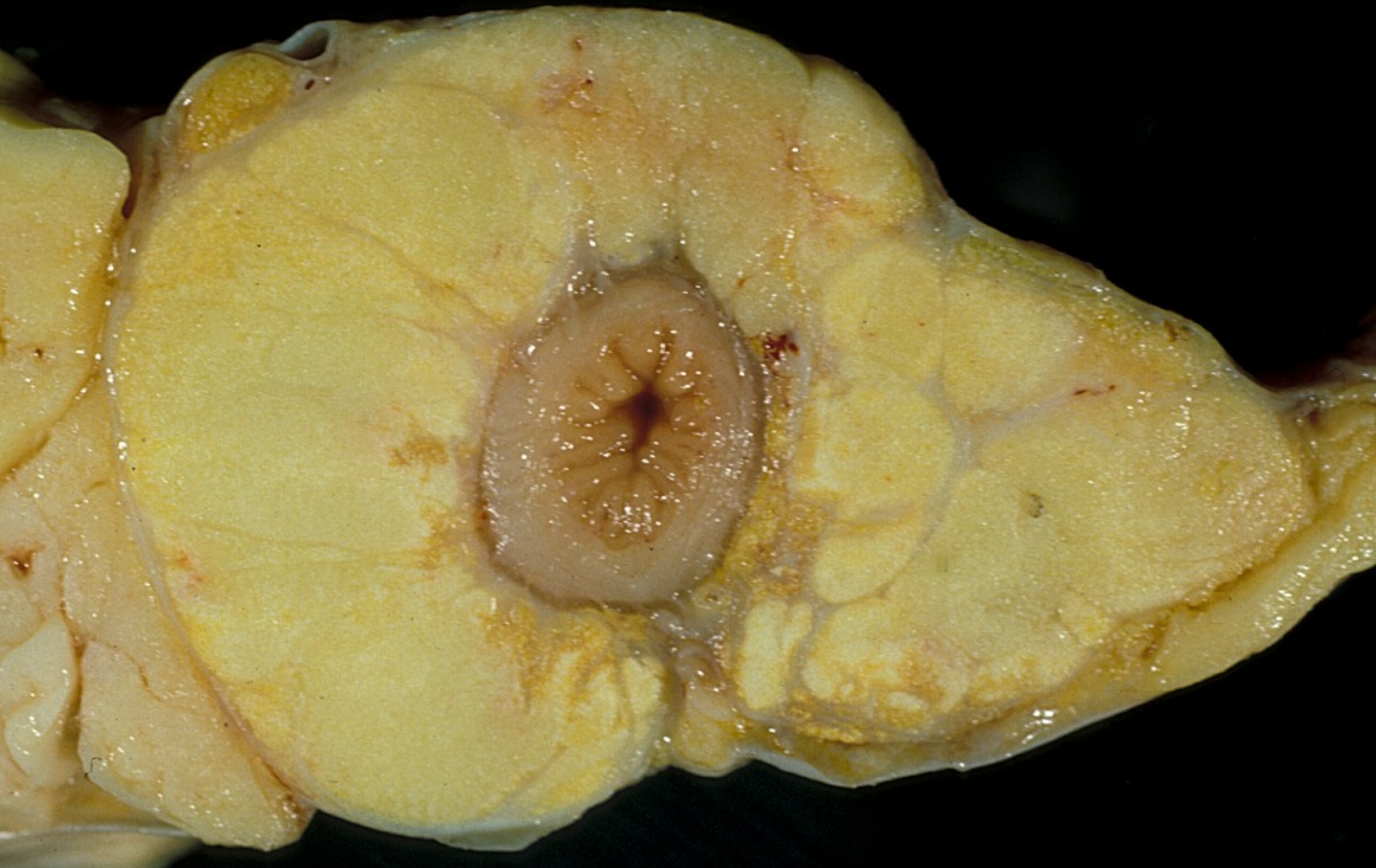

Channel island breed cow - Colon fat necrosis



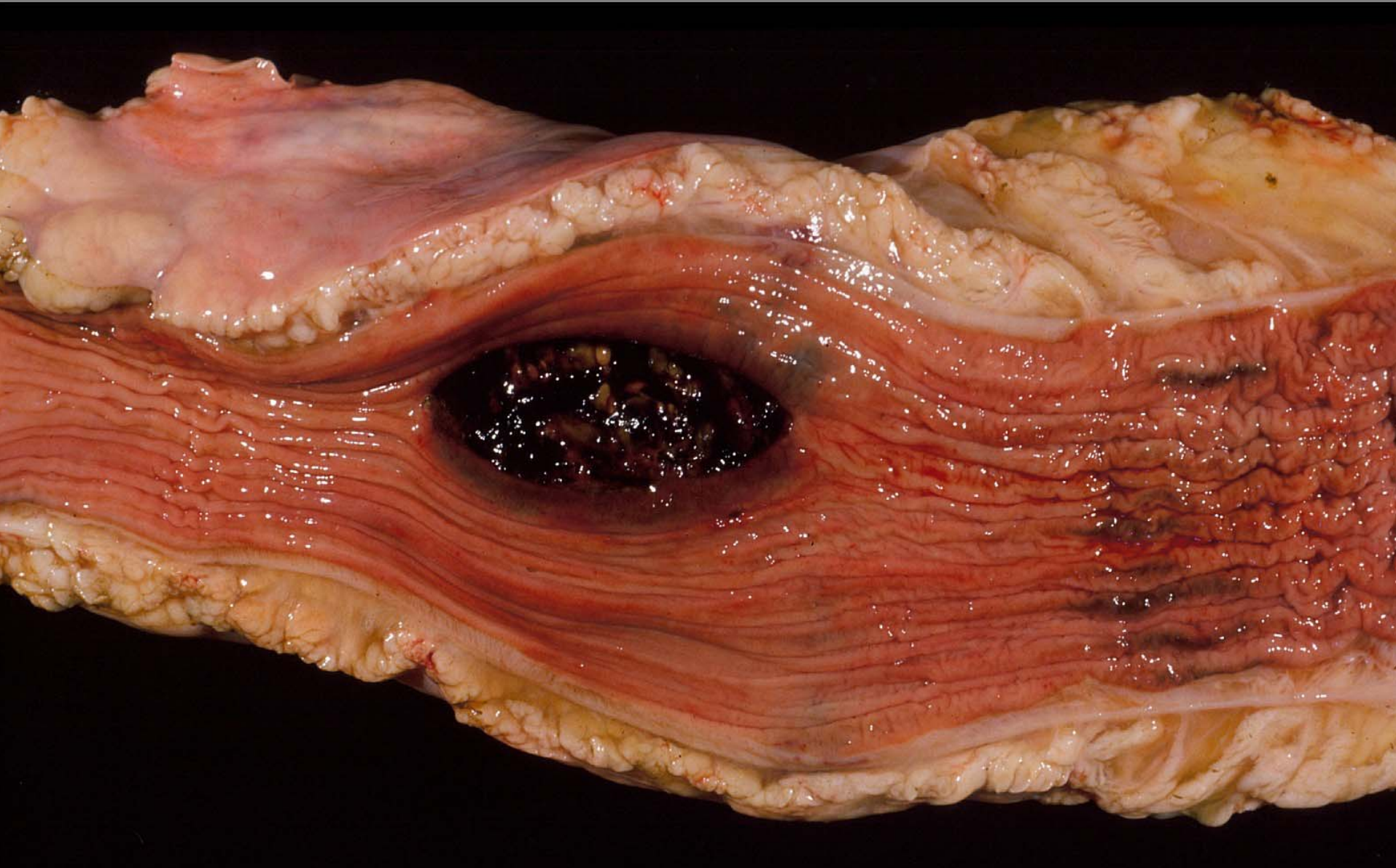

Distal colon – dorsal rupture