Intestine – granulomatous enterophyllocolitis with  
multinucleated Langhans cells – paratuberculosis –  
*Mycobacterium avium paratuberculosis*



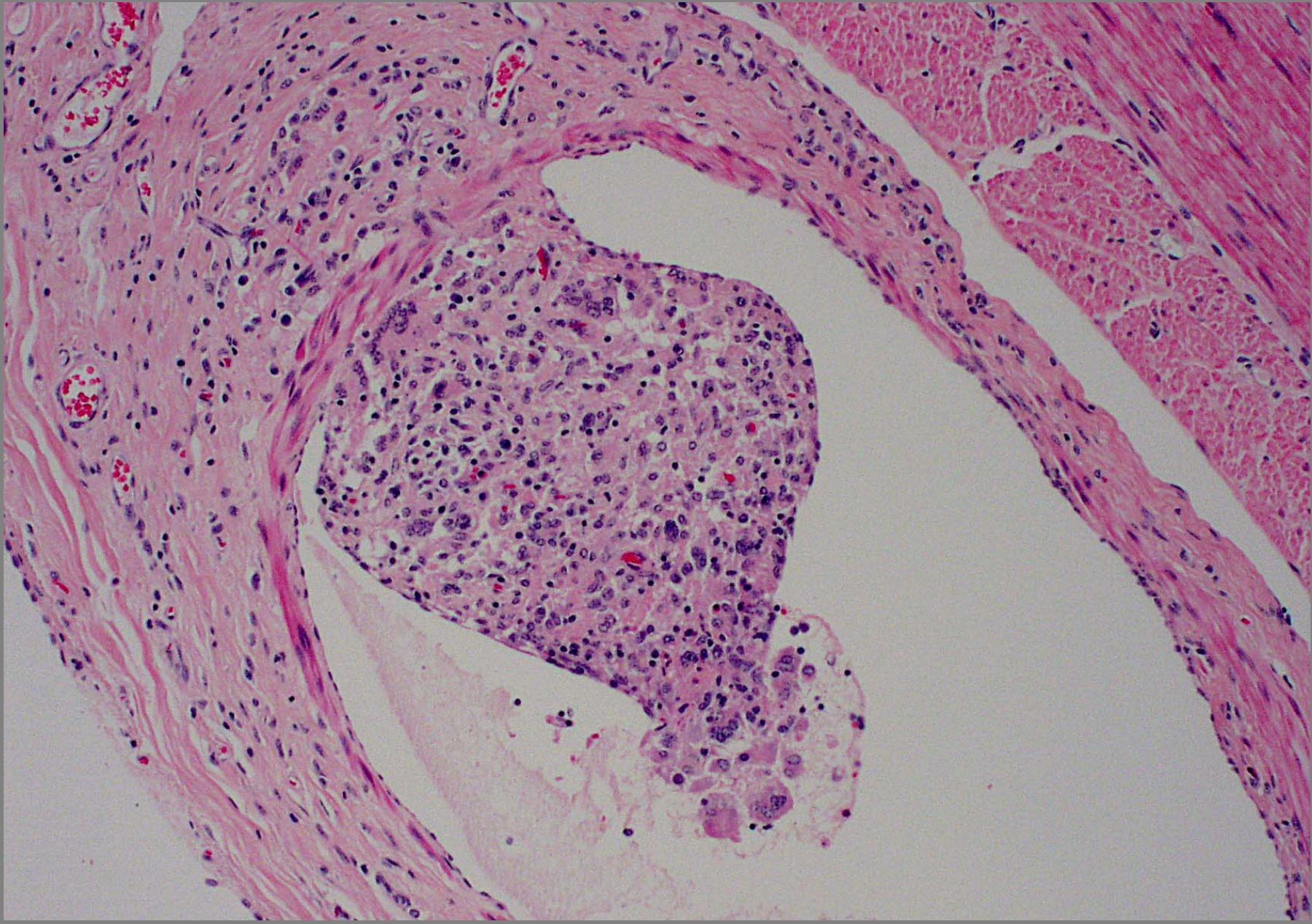

Intestine – granulomatous lymphangitis – paratuberculosis  
– *Mycobacterium avium paratuberculosis*



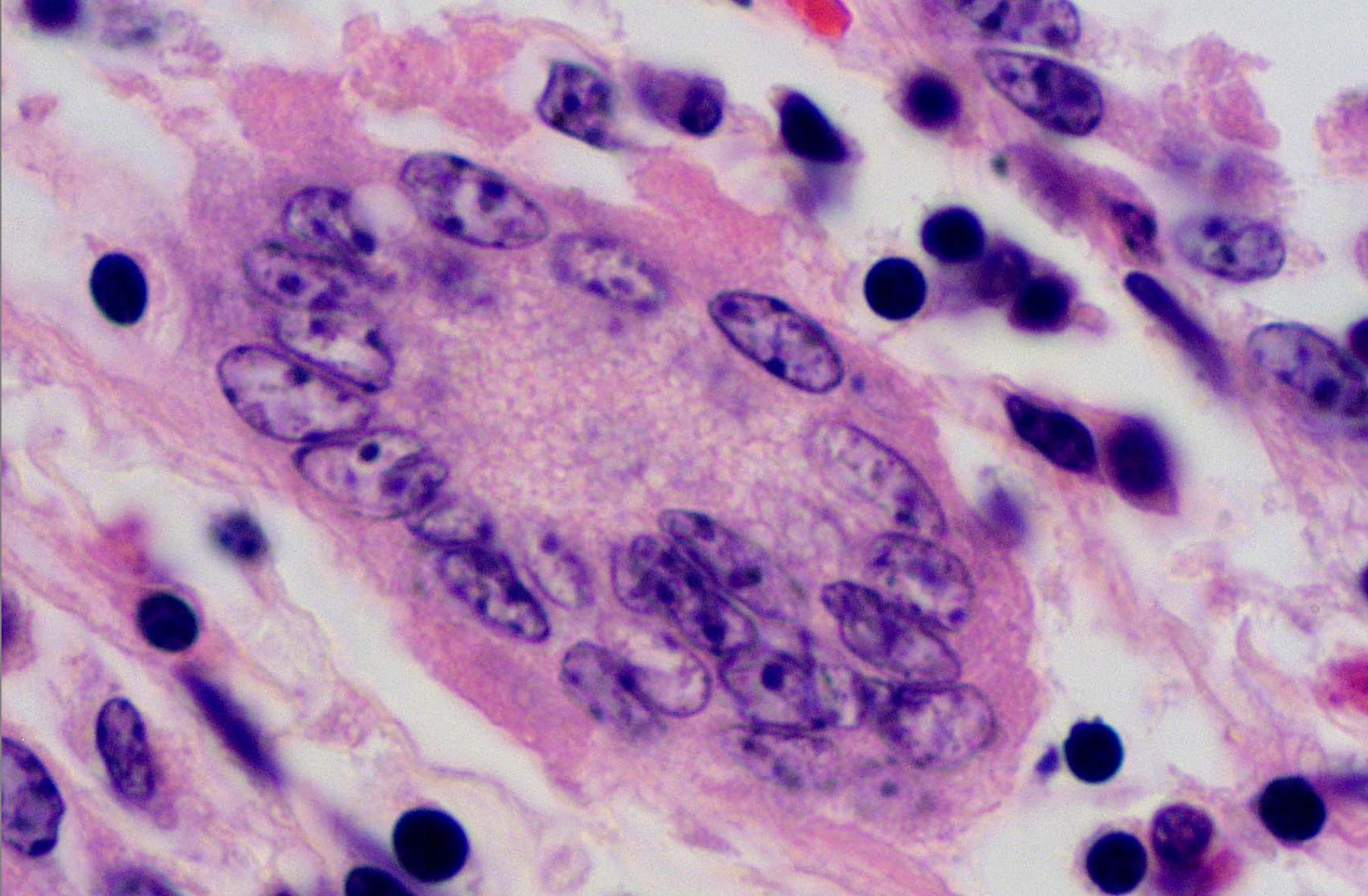

Intestine – granulomatous lymphangitis – multinucleated  
Langhans cell – paratuberculosis – *Mycobacterium avium*  
*paratuberculosis*



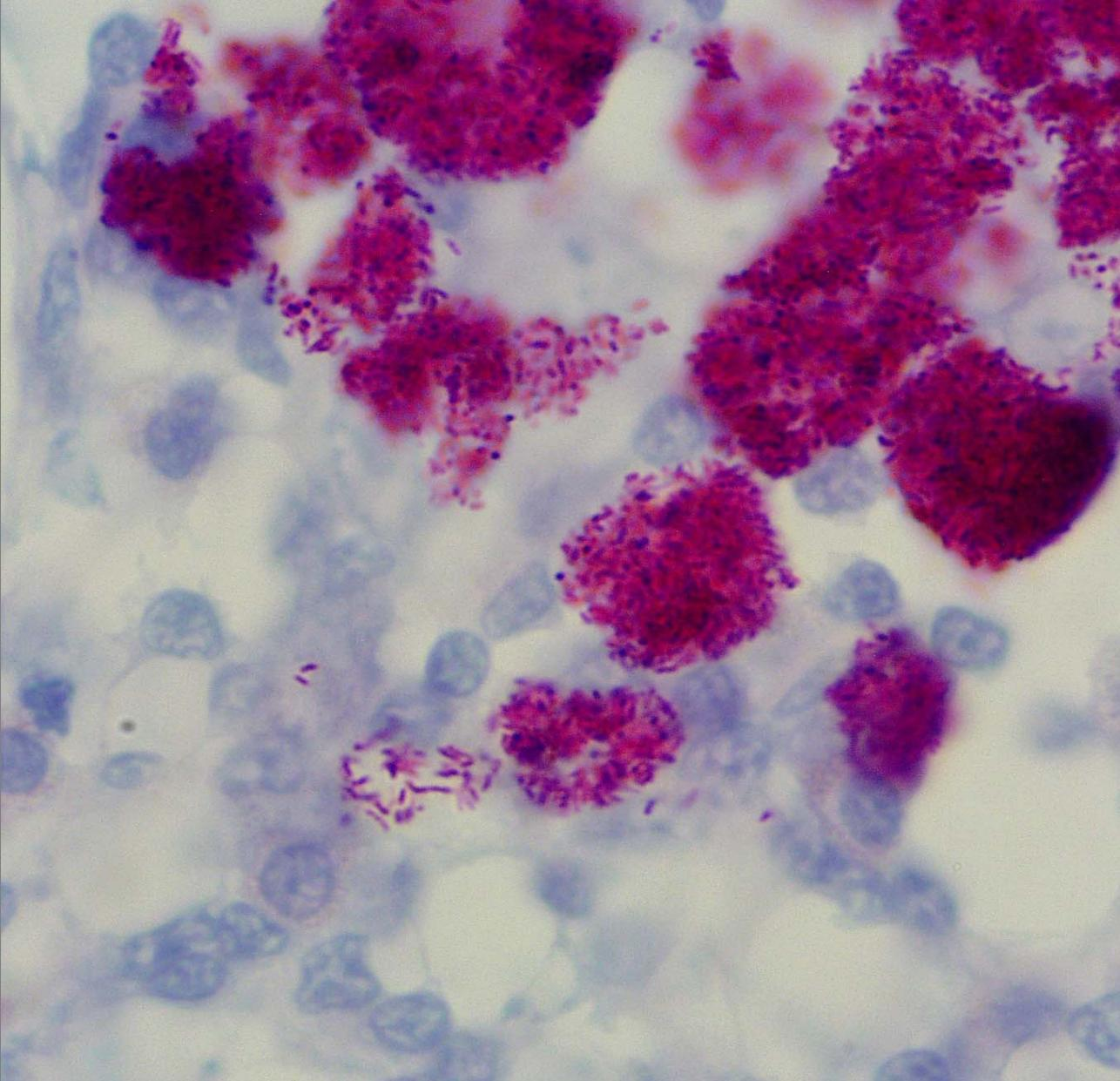

Intestine – granulomatous enteritis – paratuberculosis –  
*Mycobacterium avium paratuberculosis* – Ziehl Neelsen



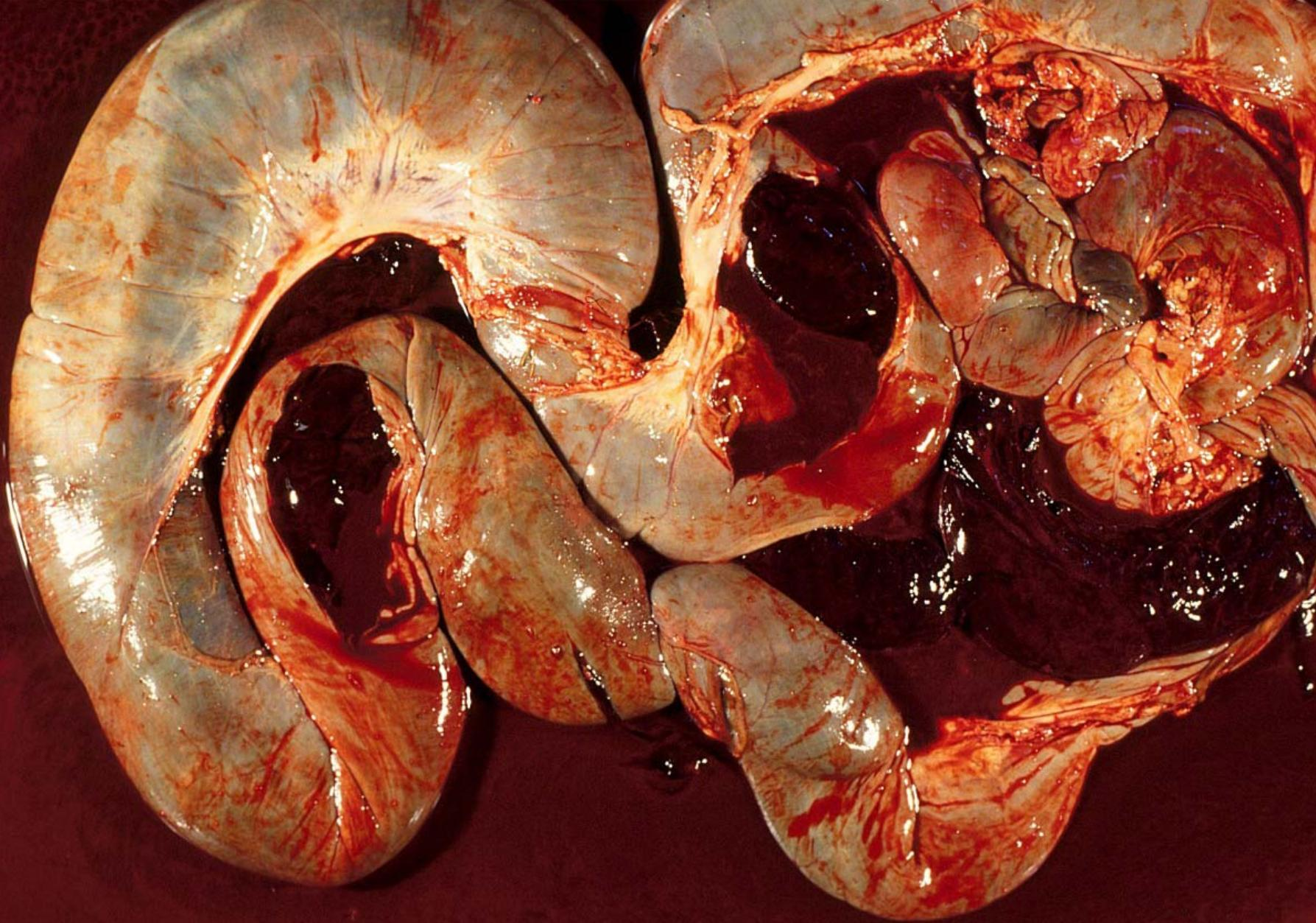

Jejunum – hemorrhagic syndrome – intraluminal hematoma – etiology unknown (not mycotic)