



Distal colon tiger stripe hemorrhage – DD: agony, BVDV – rinderpest morbillivirus



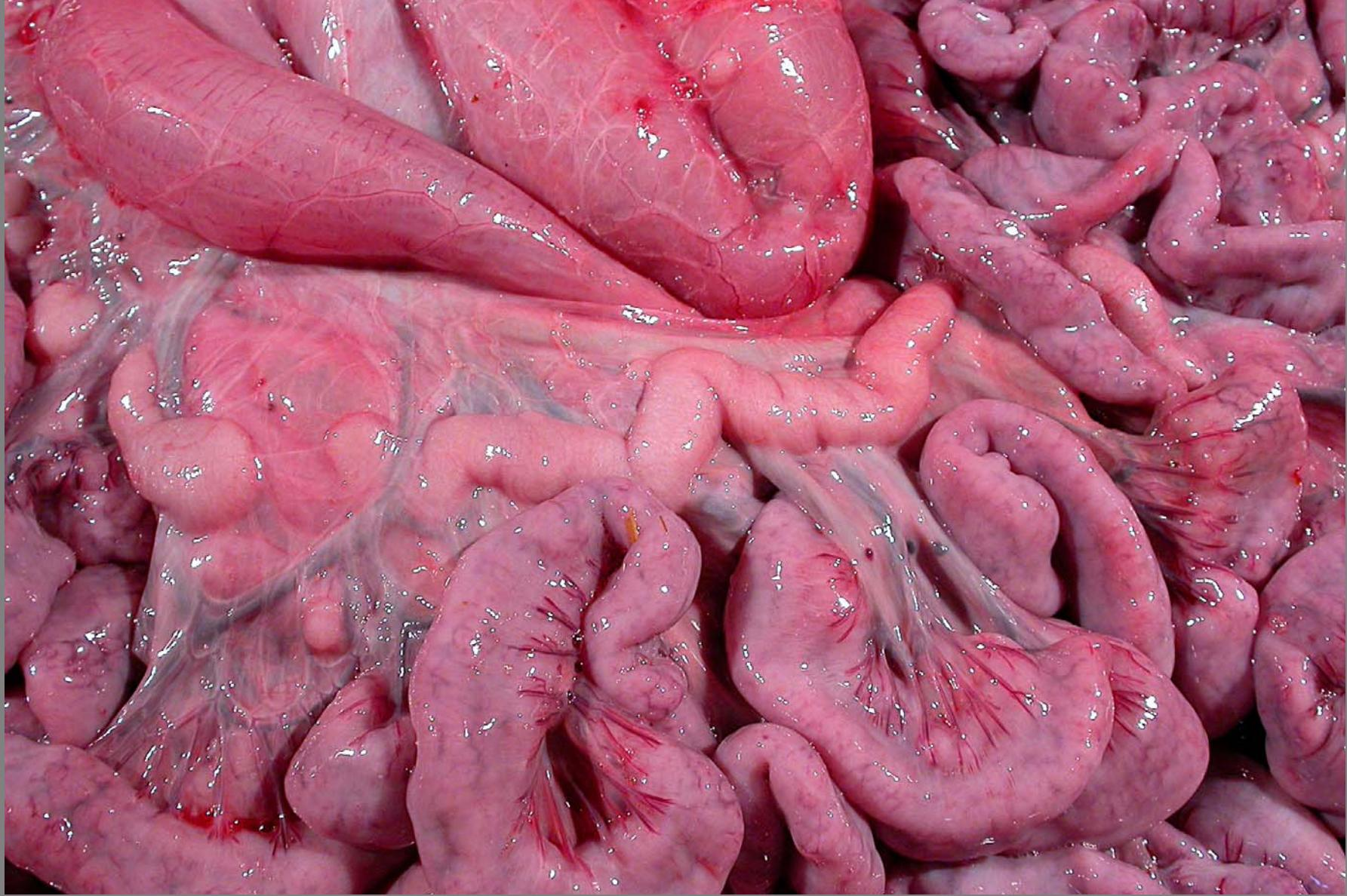

**Intestine – granulomatous enterophyllocolitis,
lymphadenitis, lymphangitis and serous atrophy of fat –
paratuberculosis – *Mycobacterium avium paratuberculosis***



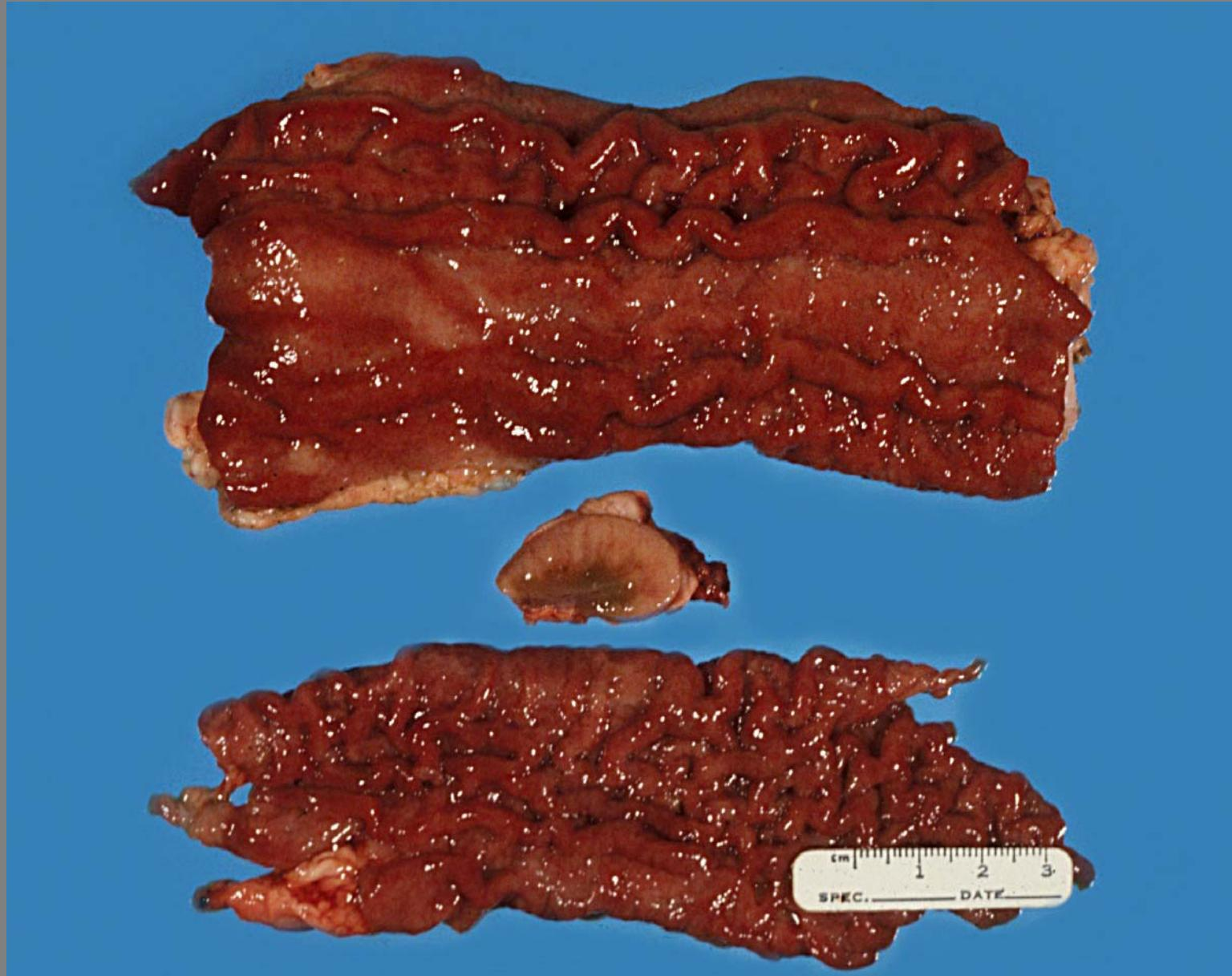

Intestine – granulomatous enterotyphlocolitis, lymphadenitis
– paratuberculosis – *Mycobacterium avium paratuberculosis*



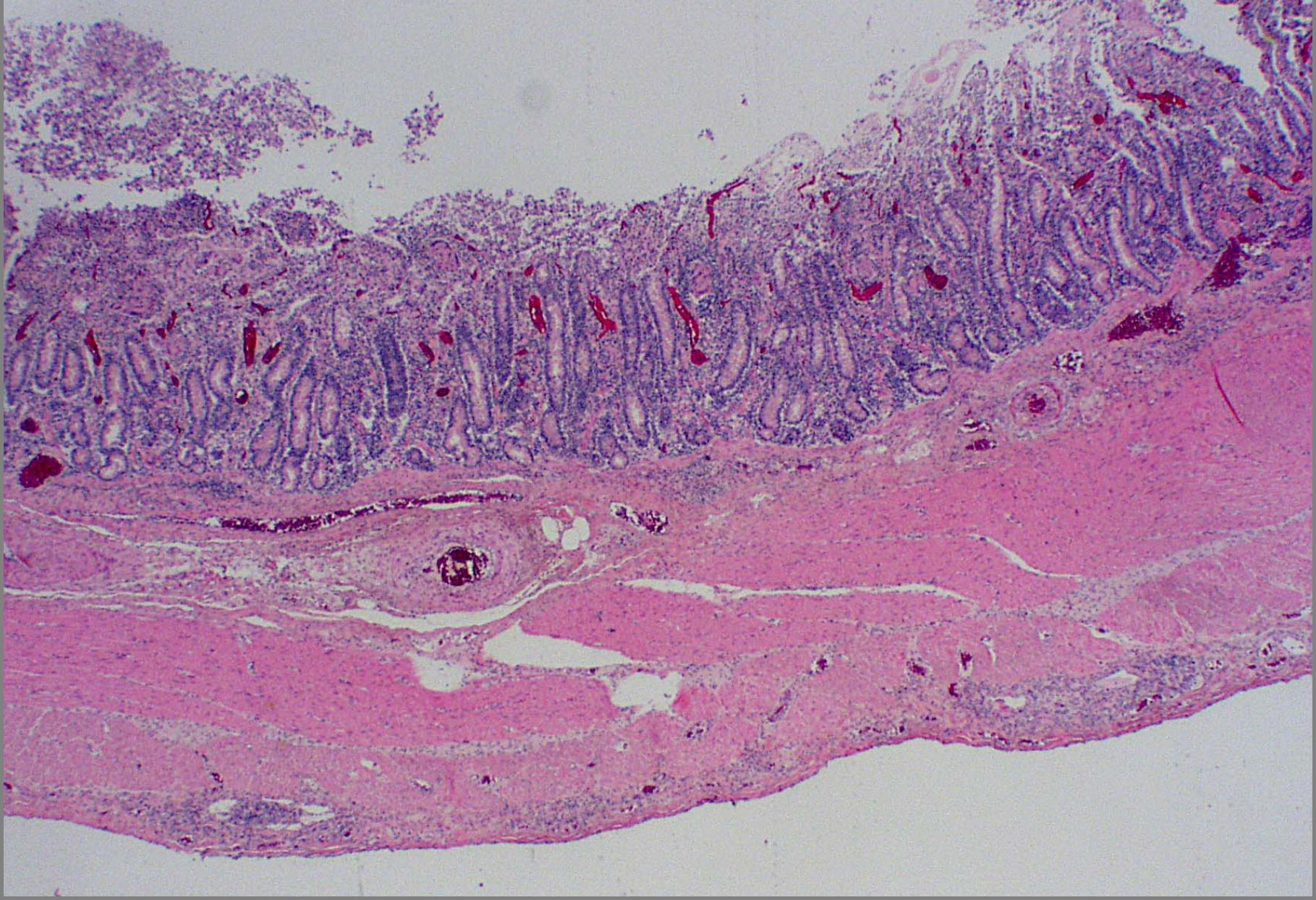

Intestine – granulomatous enteropathy, lymphangitis
– paratuberculosis – *Mycobacterium avium paratuberculosis*



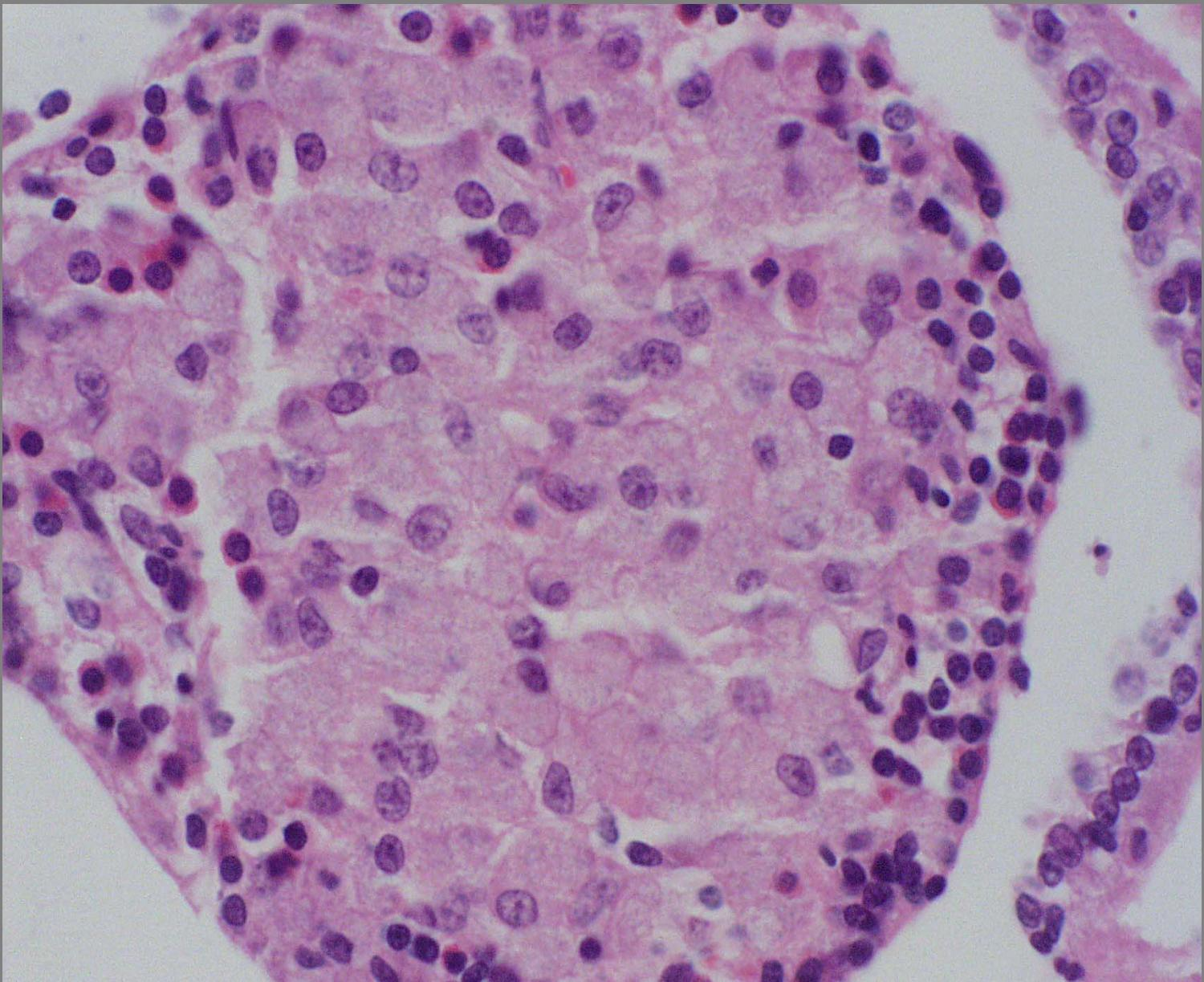

Intestine – granulomatous enterophyllocolitis – villus cross section – *Mycobacterium avium paratuberculosis*