**Intestine – fibrinonecrotic enterophyllocolitis (diphtheritic) –  
post necrotic patch collapse – macrophages, syncytia,  
necrosis – rinderpest morbillivirus**



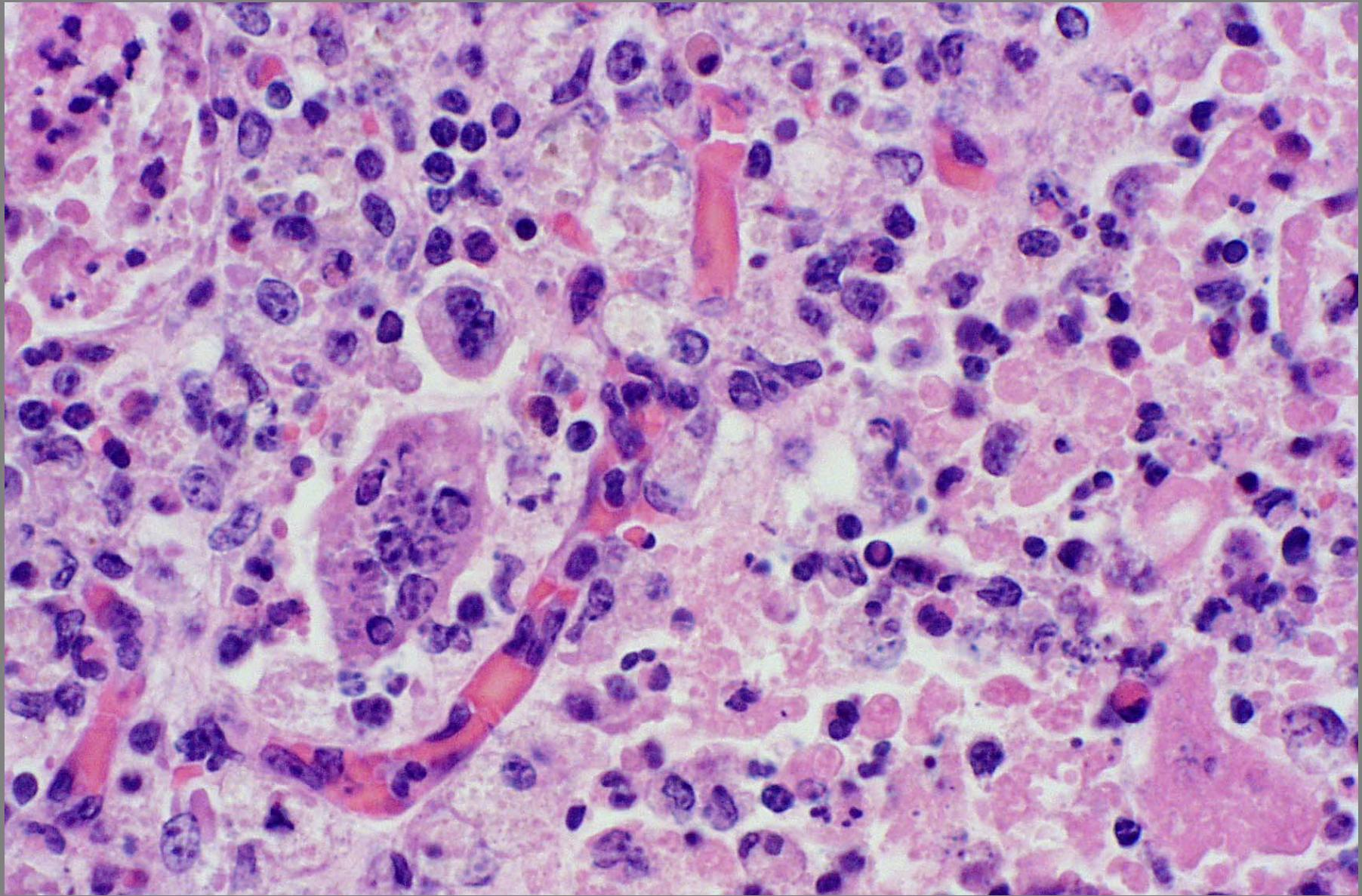

**Intestine – fibrinonecrotic enterophyllocolitis (diphtheritic) –  
post necrotic patch collapse – macrophages, syncytia,  
necrosis – rinderpest morbillivirus**



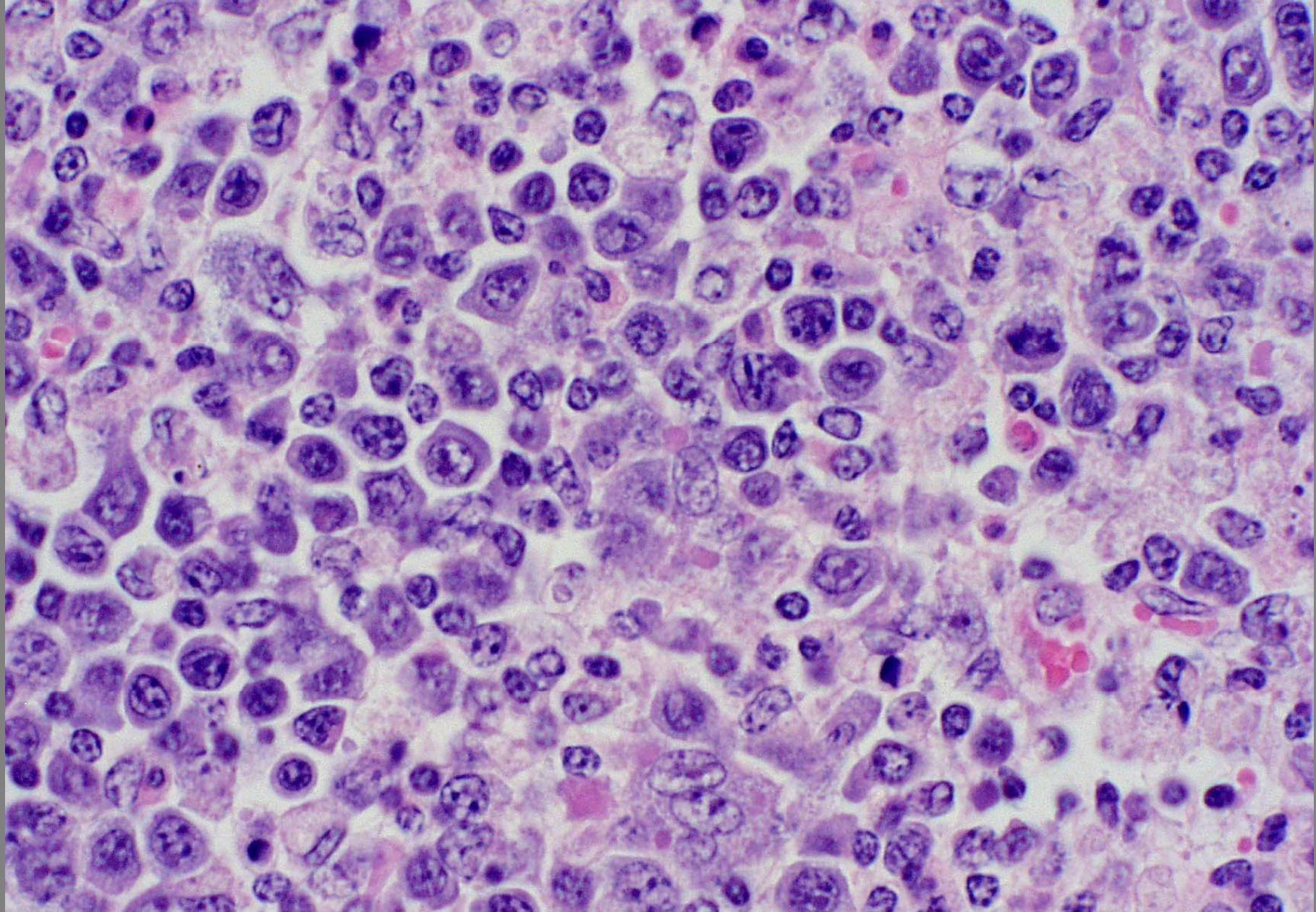

Mesenteric lymph node – reactive with blasts – single cell death – rinderpest morbillivirus



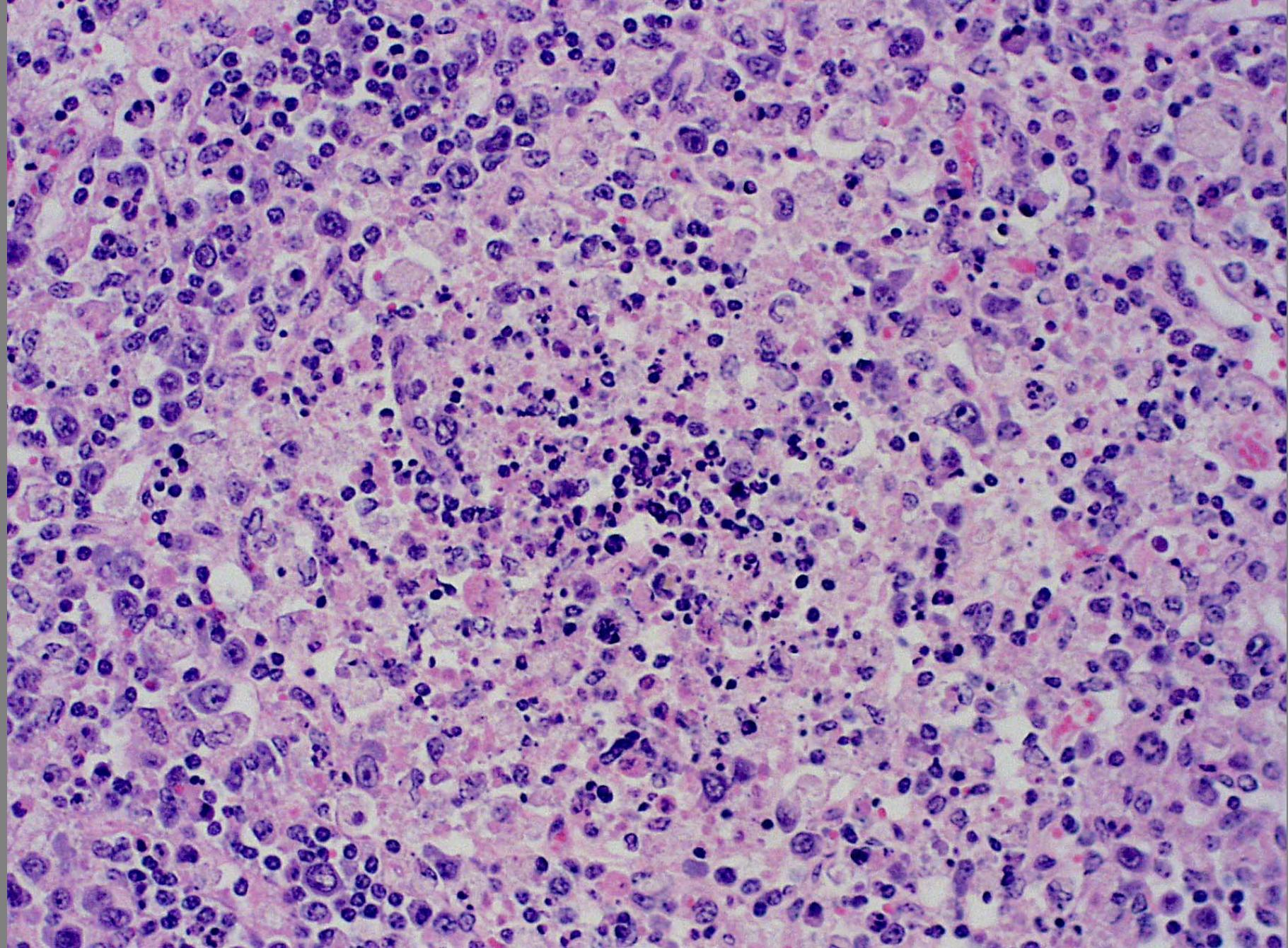

Mesenteric lymph node – necrosis – rinderpest morbillivirus



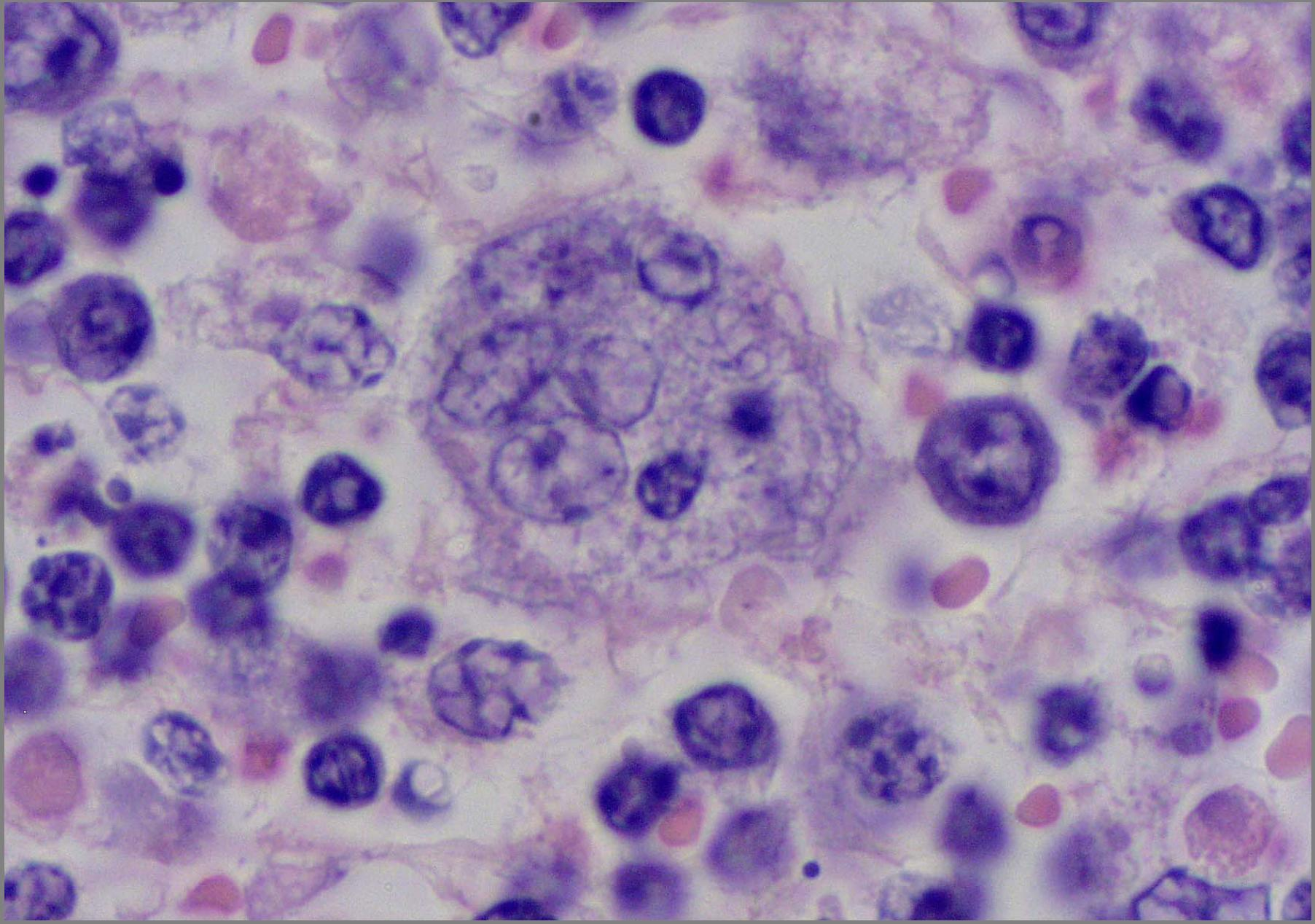

Mesenteric lymph node – reactive with syncytia – rinderpest morbillivirus