

EQUINE INTESTINAL PATHOLOGY

Fabio Del Piero

University of Pennsylvania

Images cannot be used, transferred,
reproduced, printed, diffused without
permission of the author and the
contributors



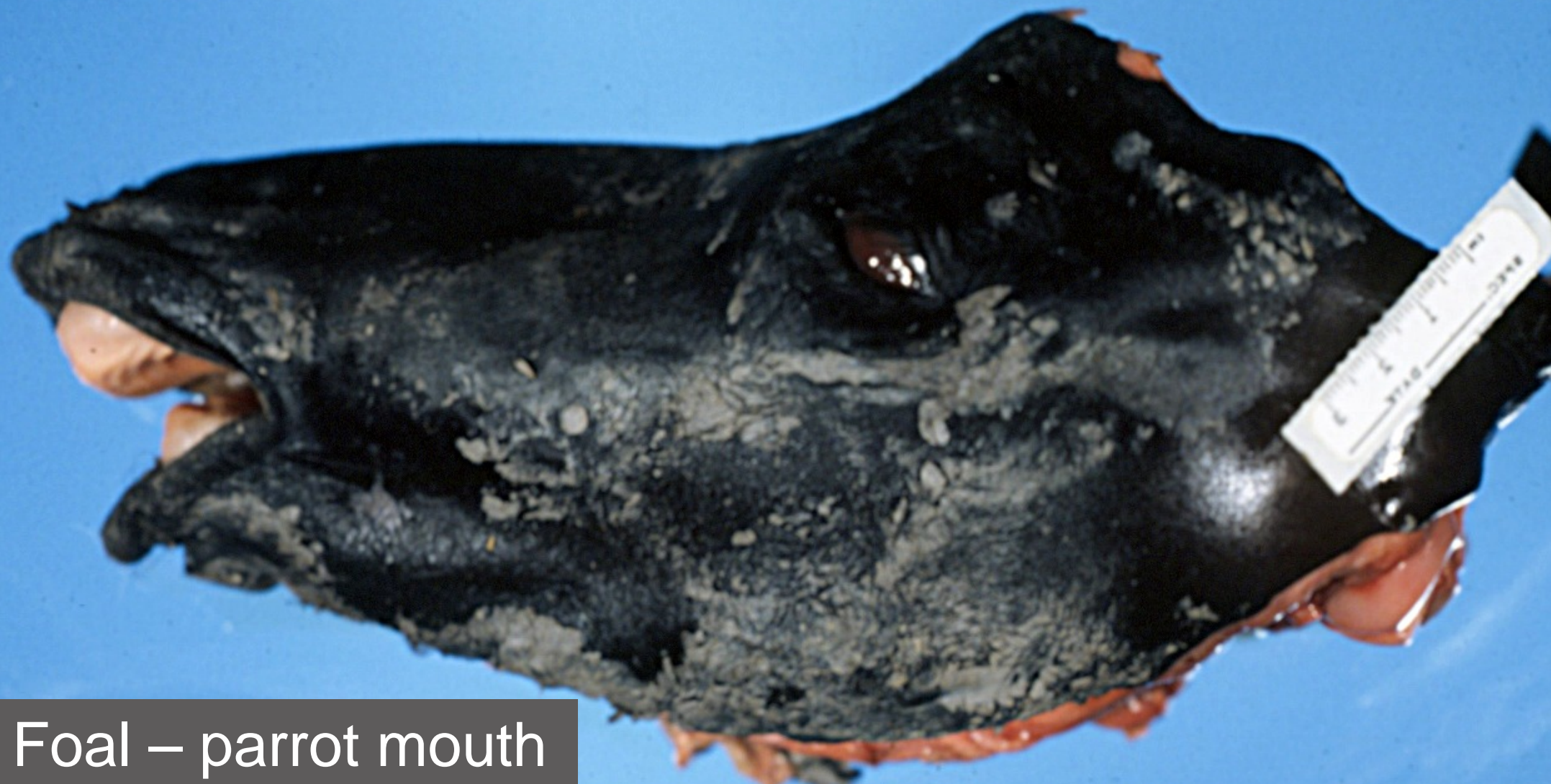

Foal – parrot mouth



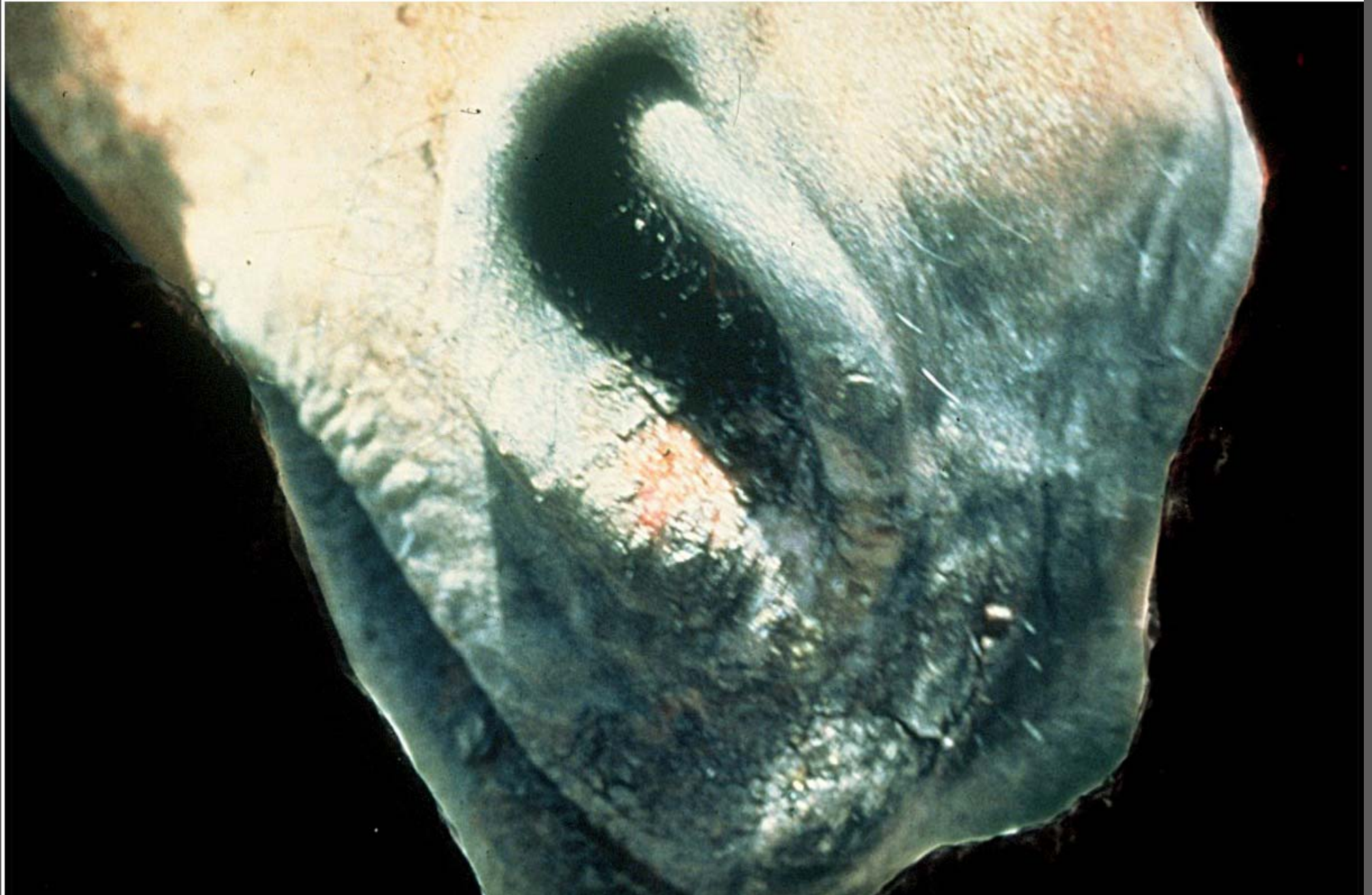

Vesicular stomatitis - rhabdovirus



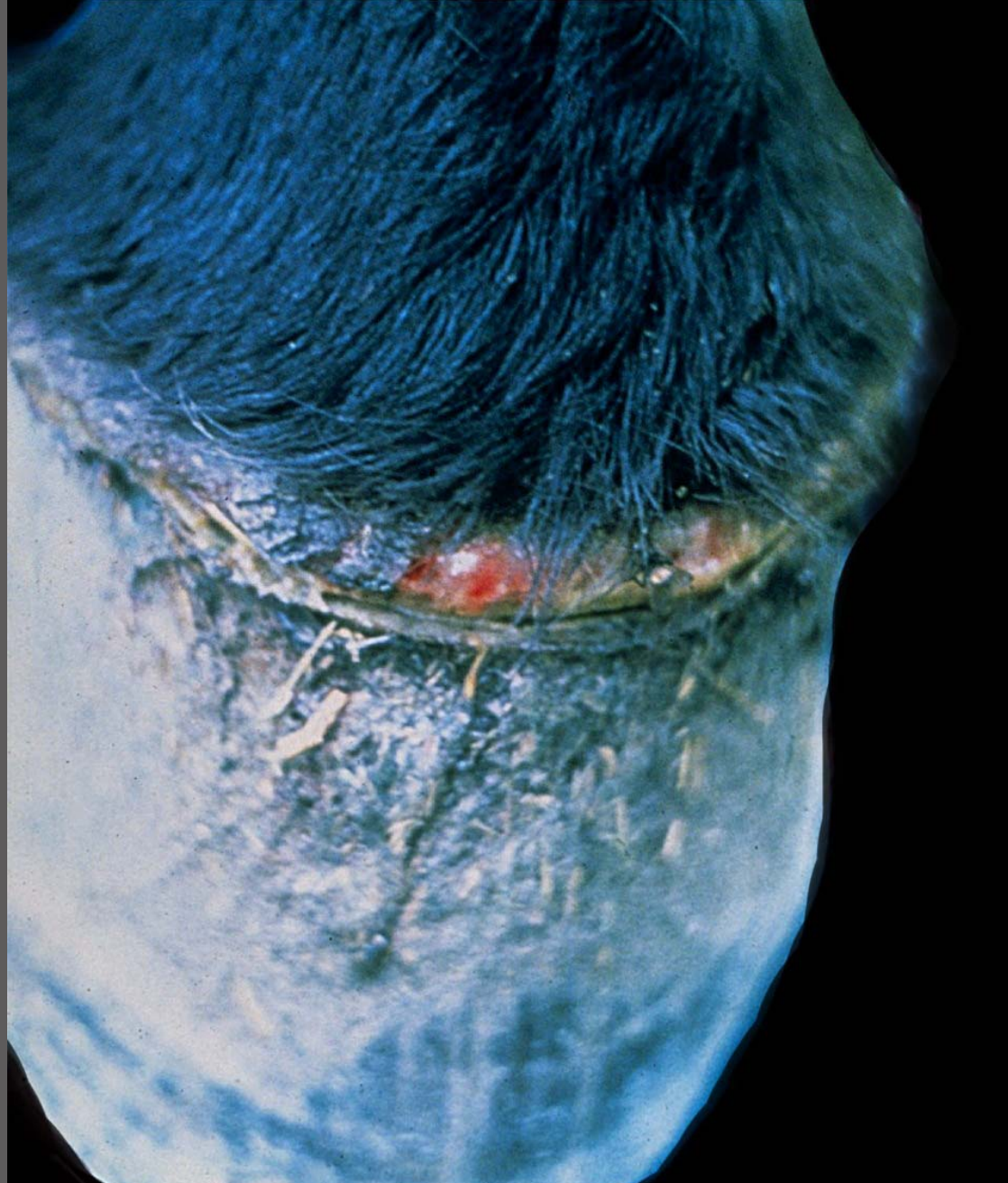

Coronary band dermatitis – Vesicular stomatitis rhabdovirus