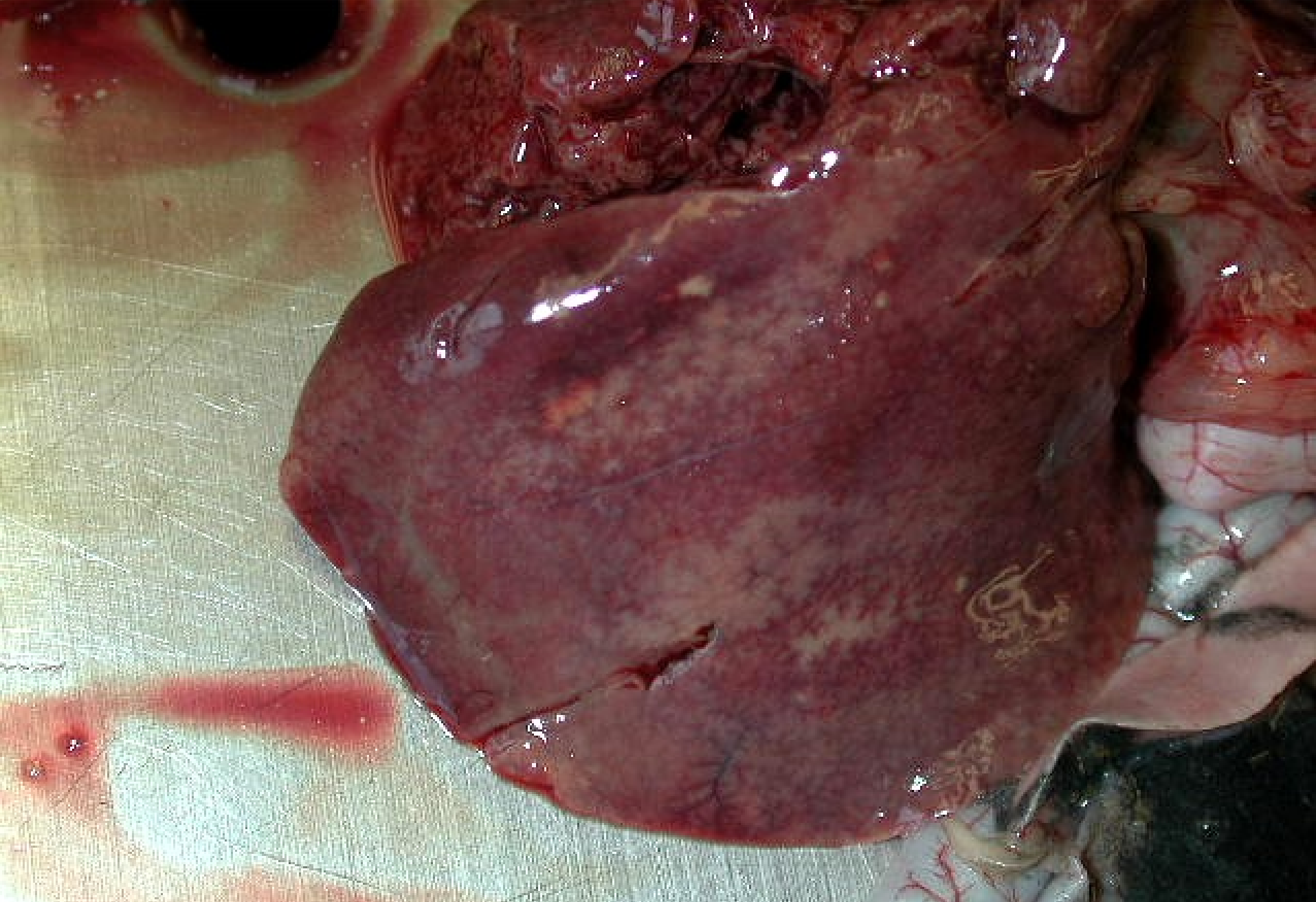
Hepatic necrosis – duck plague herpes virus



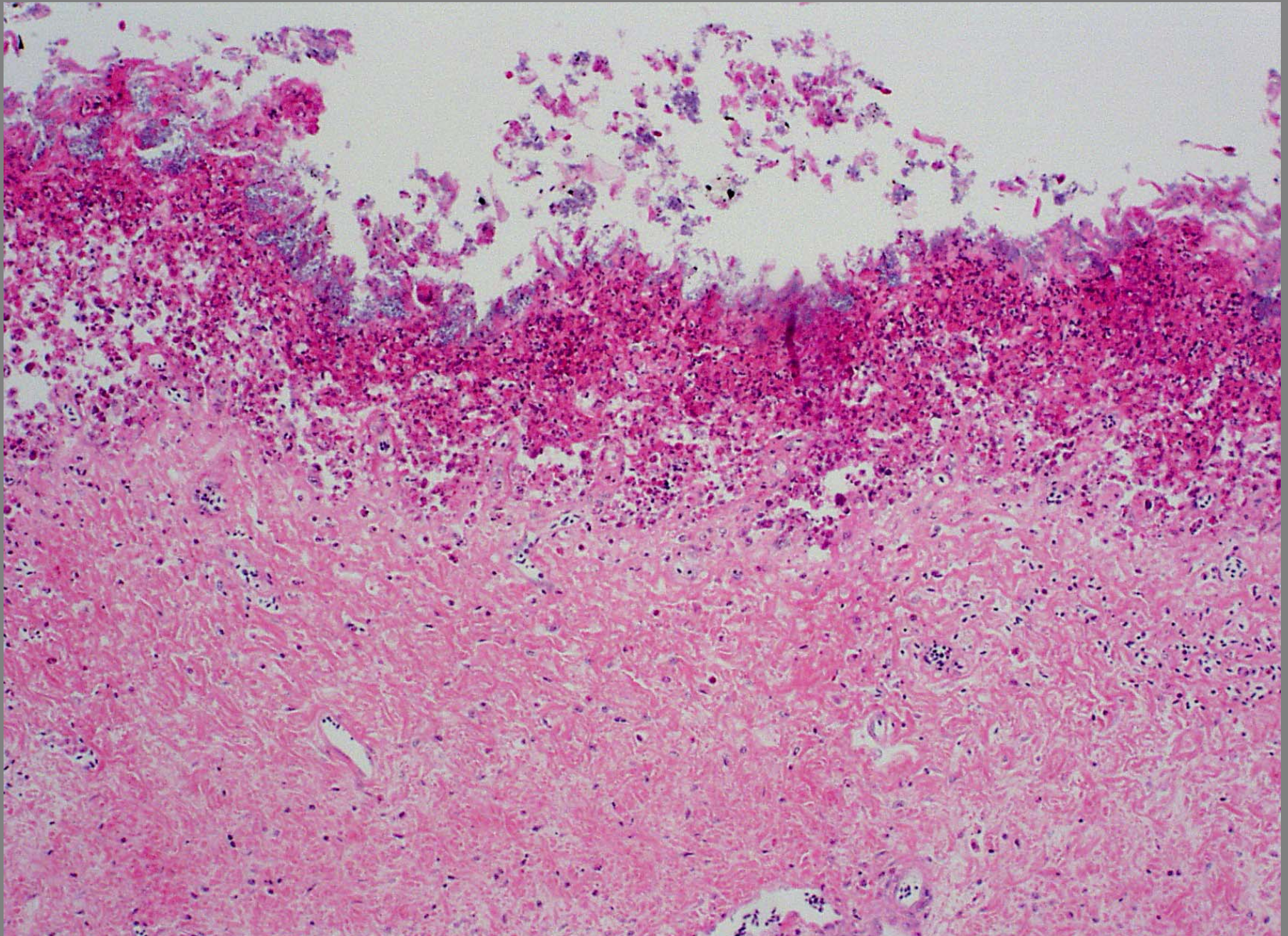

Intestinal necrosis – duck plague herpes virus



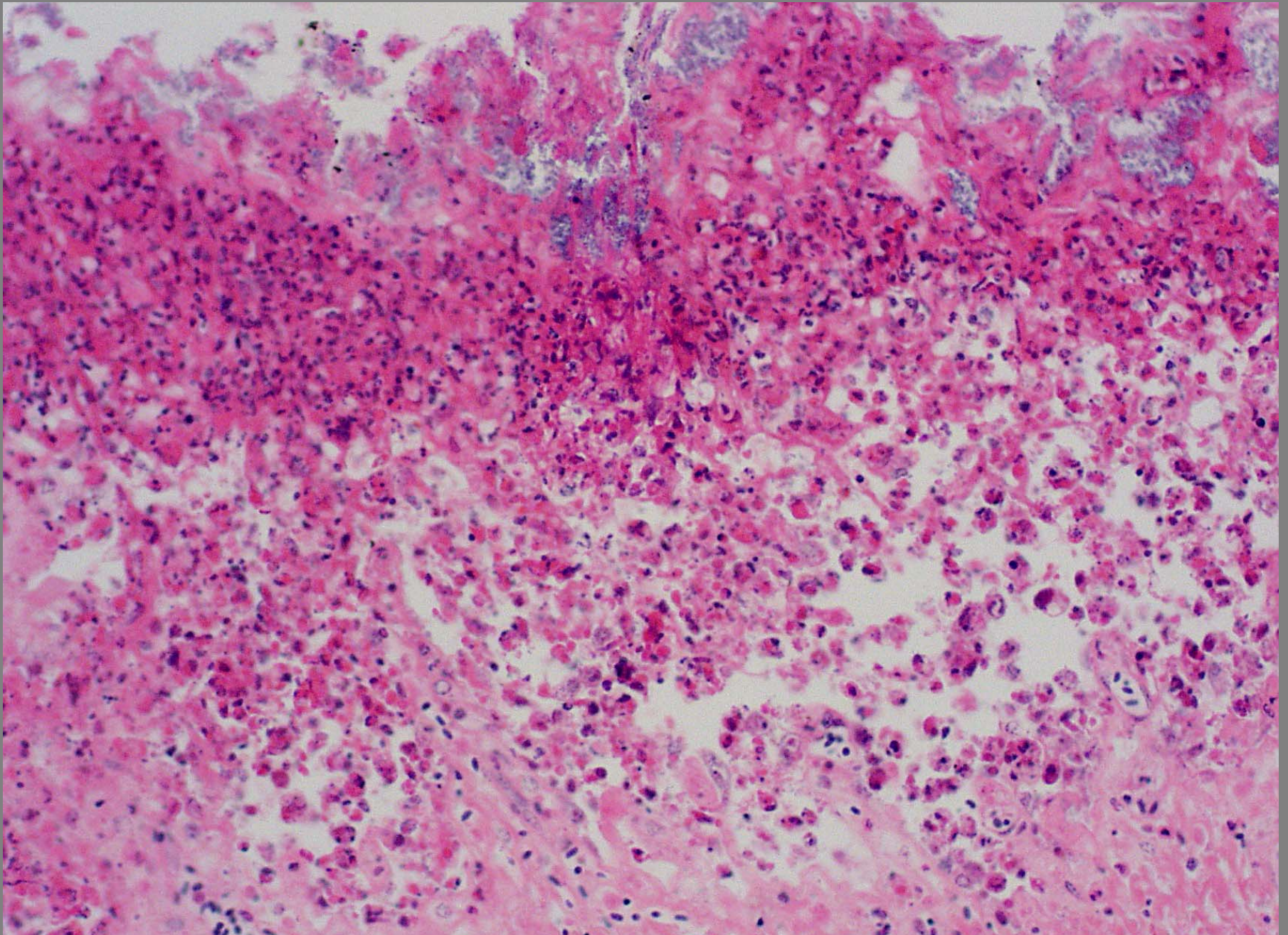

Intestinal necrosis – duck plague herpes virus



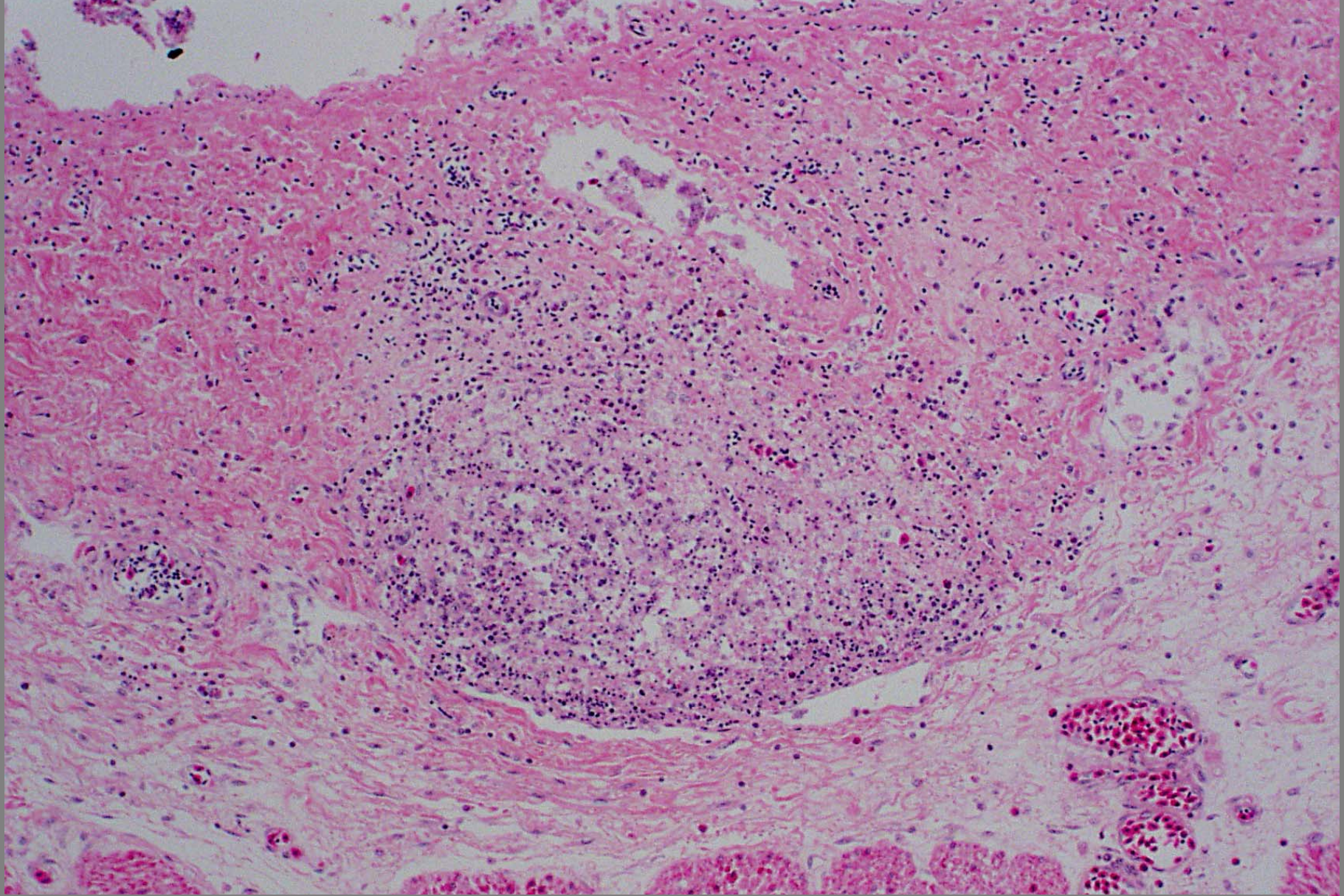

Intestinal lymphoid necrosis – duck plague
herpes virus



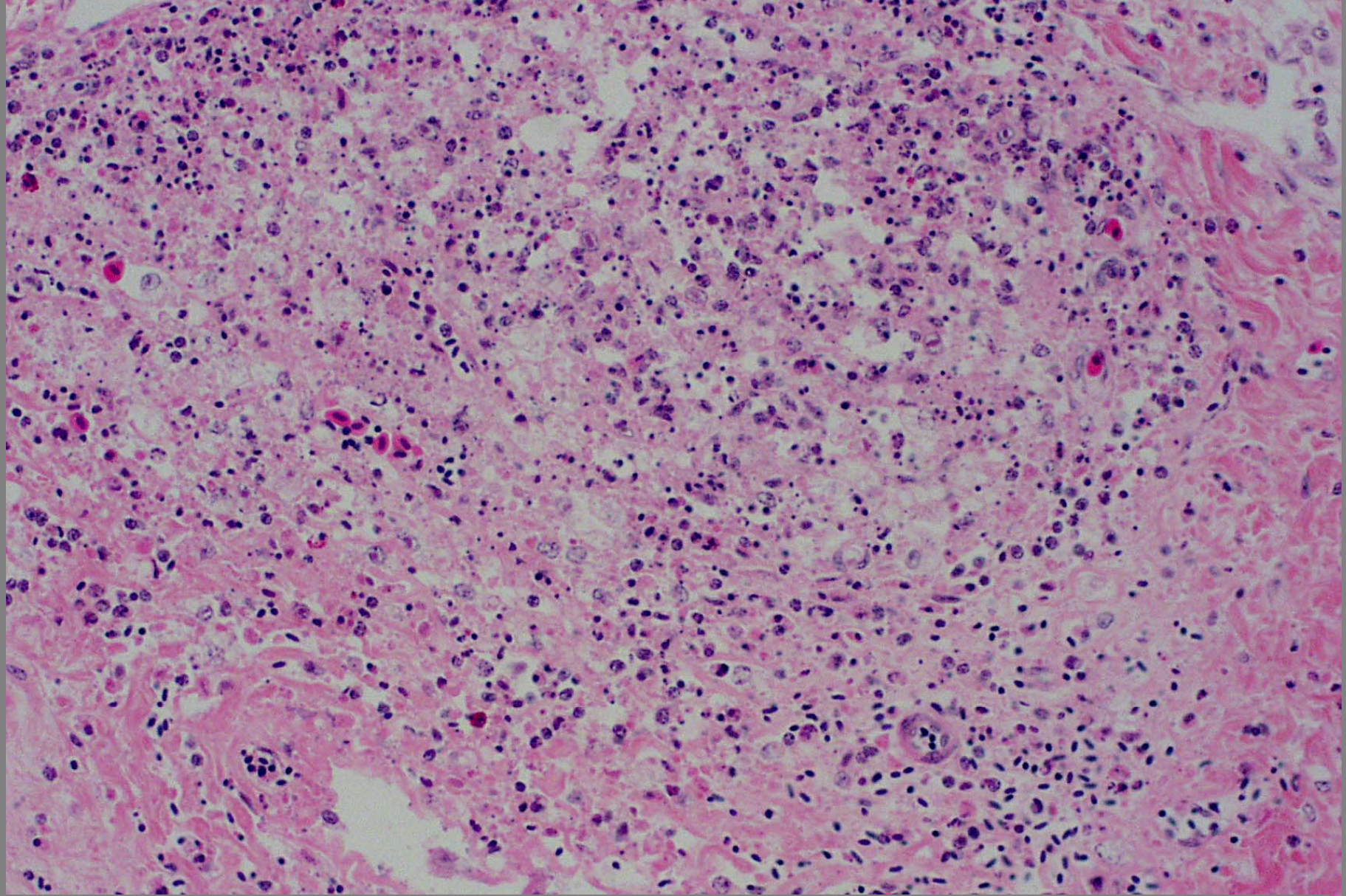

Intestinal lymphoid necrosis – duck plague
herpes virus