Young turkey – transmural typhlitis –
Histomonas meleagridis



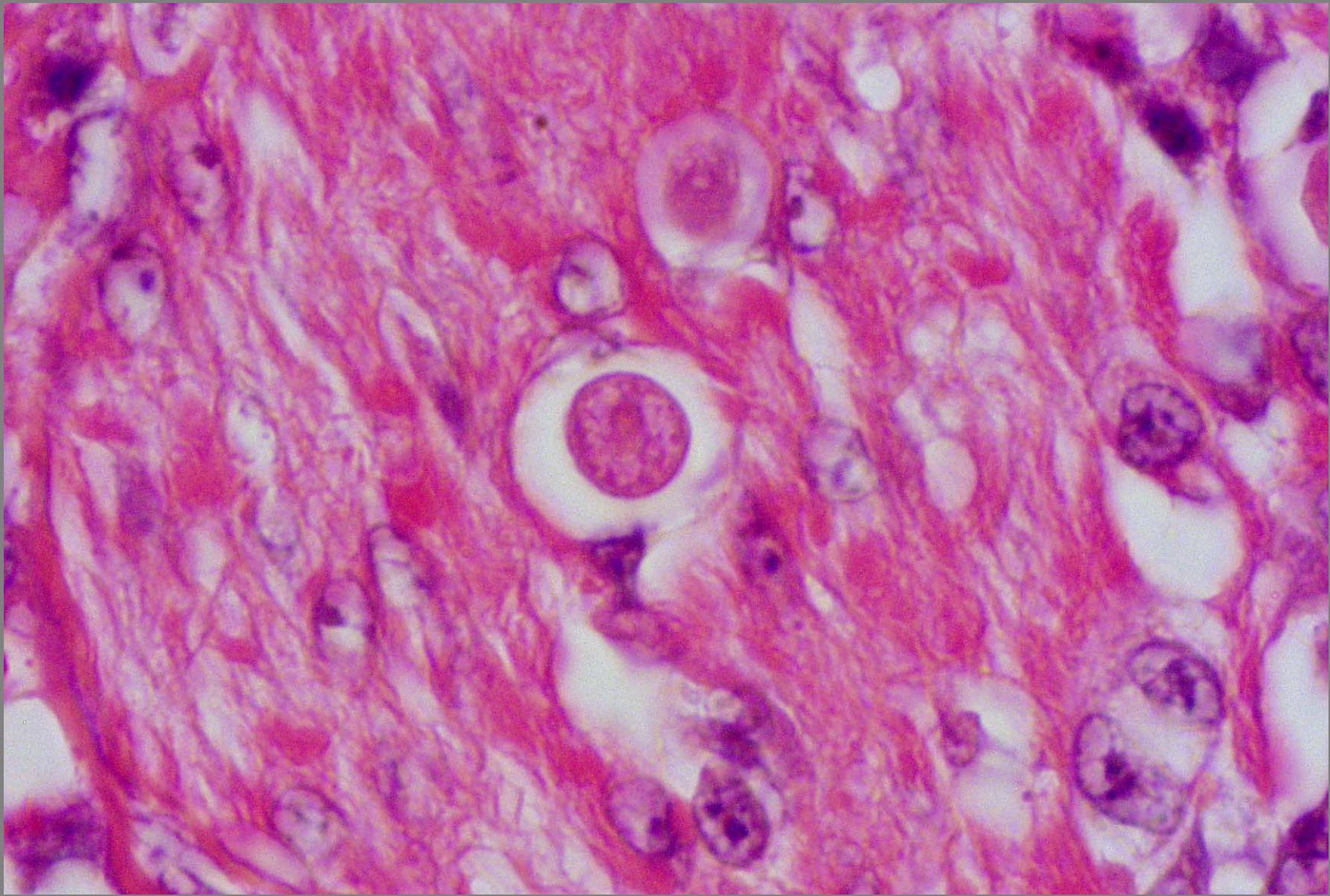

Young turkey – transmural typhlitis –
Histomonas meleagridis



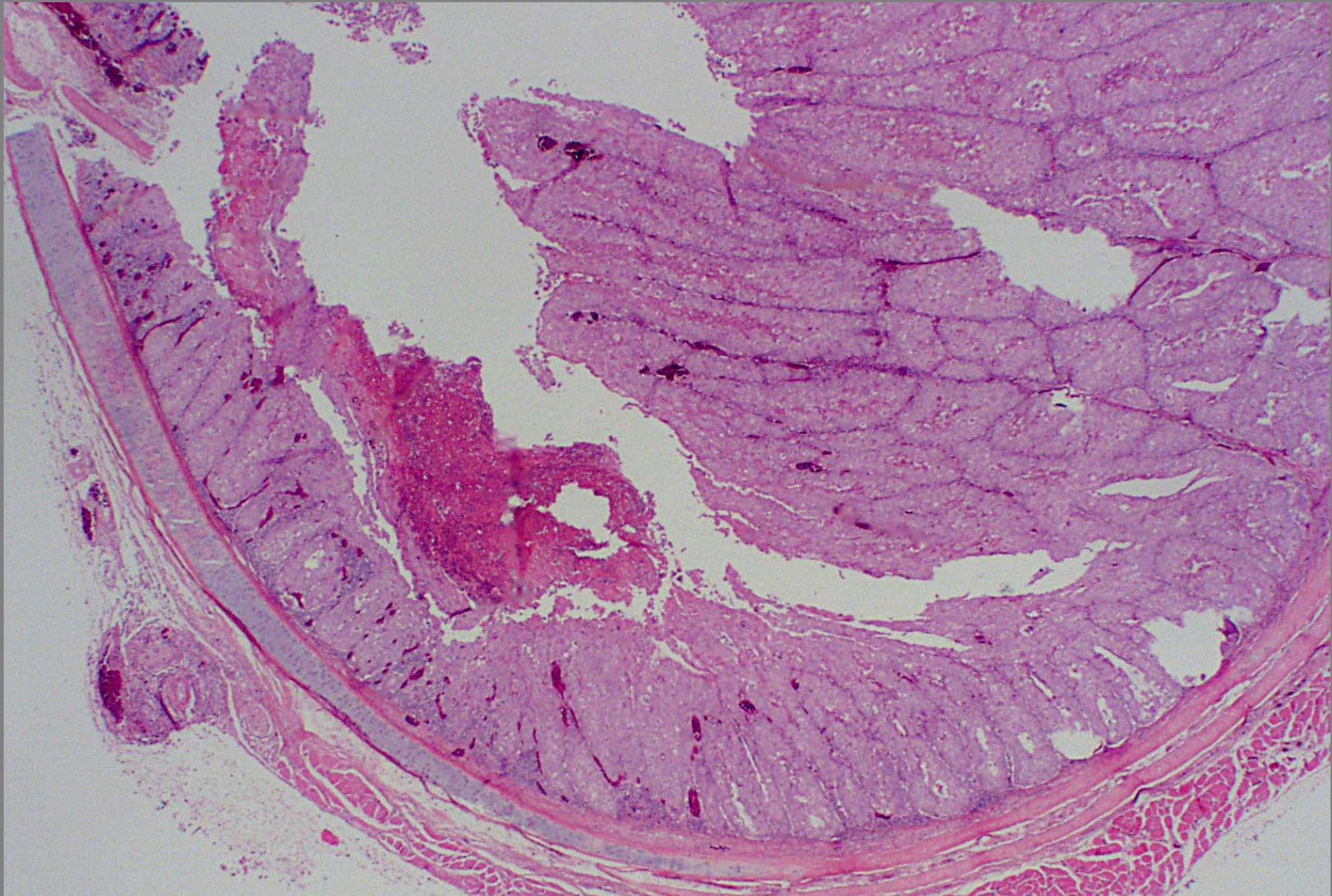

Young turkey – proliferative hyperplastic tracheitis – *Histomonas meleagridis*

Coccidia

- *Eimeria acervulina* = duodenum
- *E. maxima* and *E. necatrix* = jejunum
- *E. tenella* = cecum



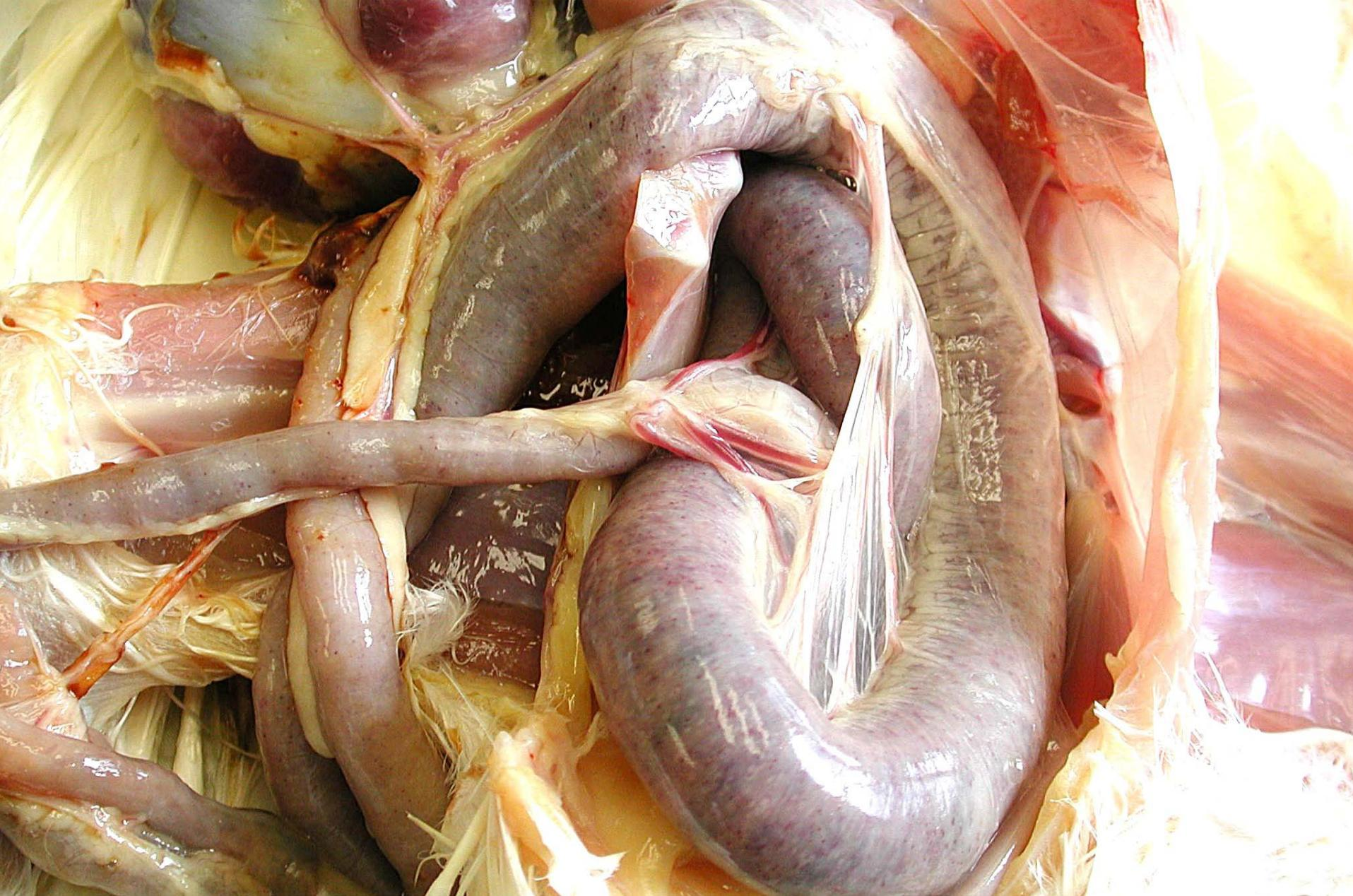

Coccidiosis – *Eimeria necatrix*