Young turkey – enteritis – ascarid larvae



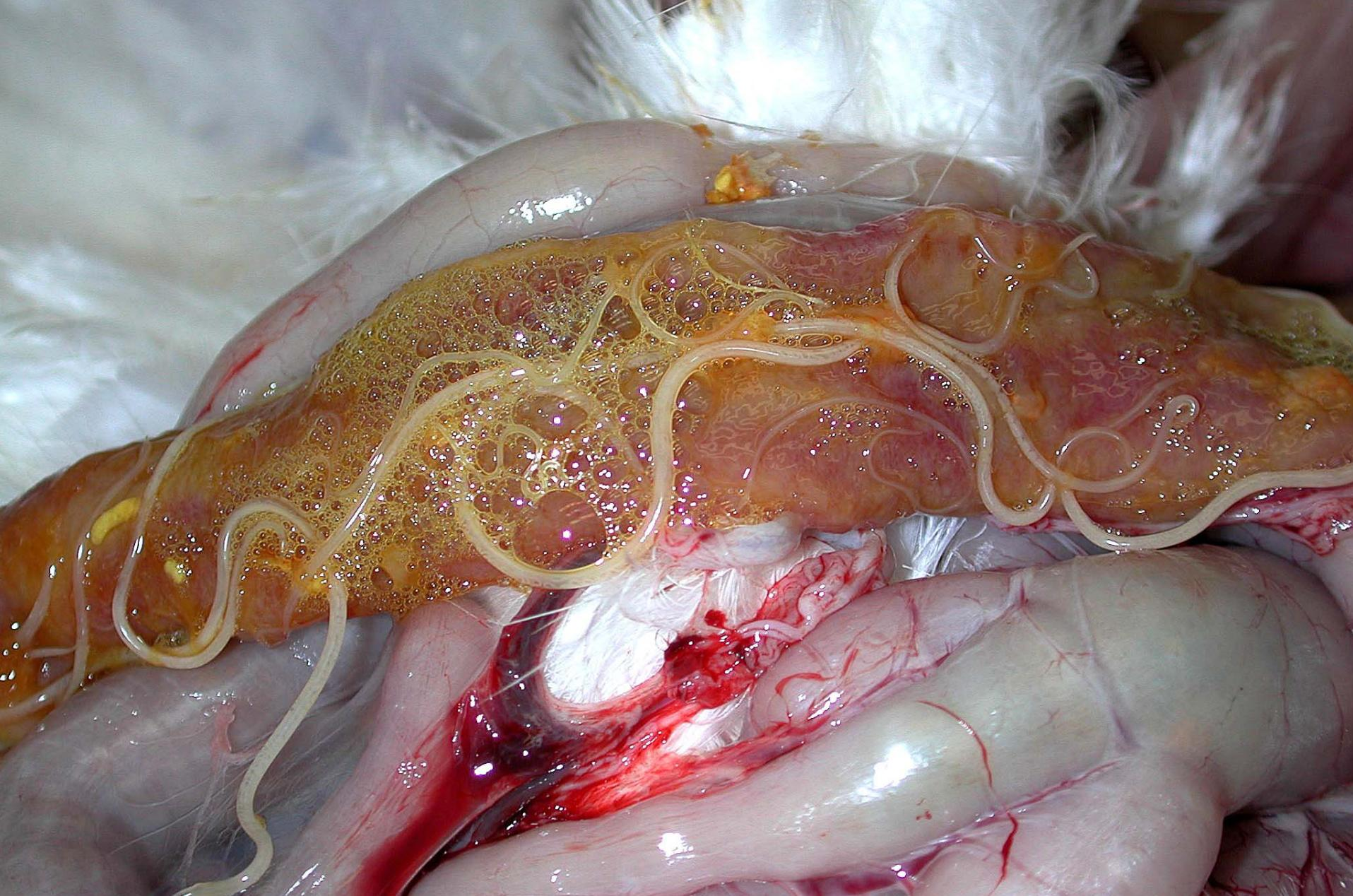

Young turkey – enteritis – *Acaridia galli*



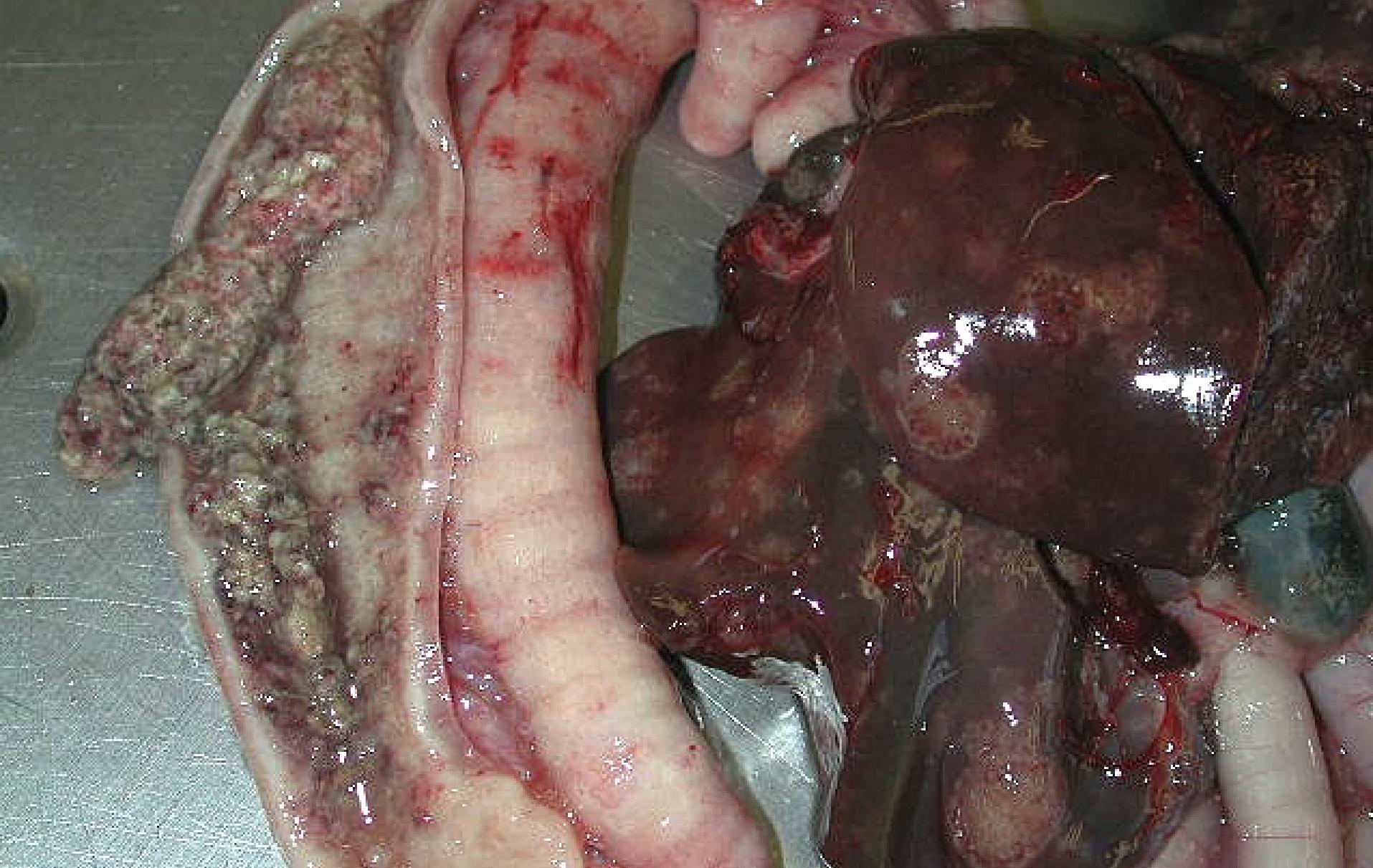

Young turkey – necrotizing typhlitis and hepatitis – *Histomonas meleagridis*



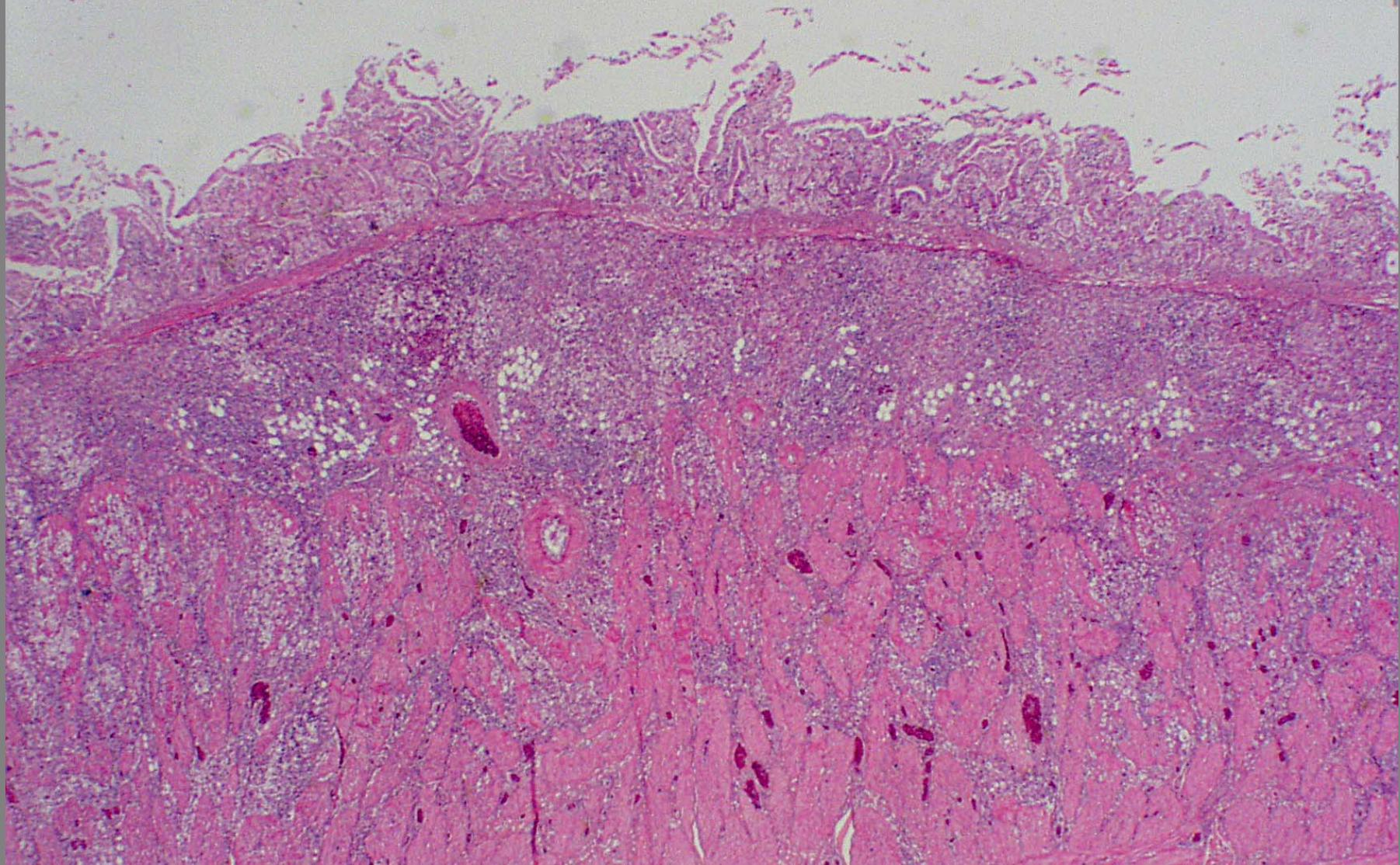

Young turkey – transmural typhlitis –  
*Histomonas meleagridis*



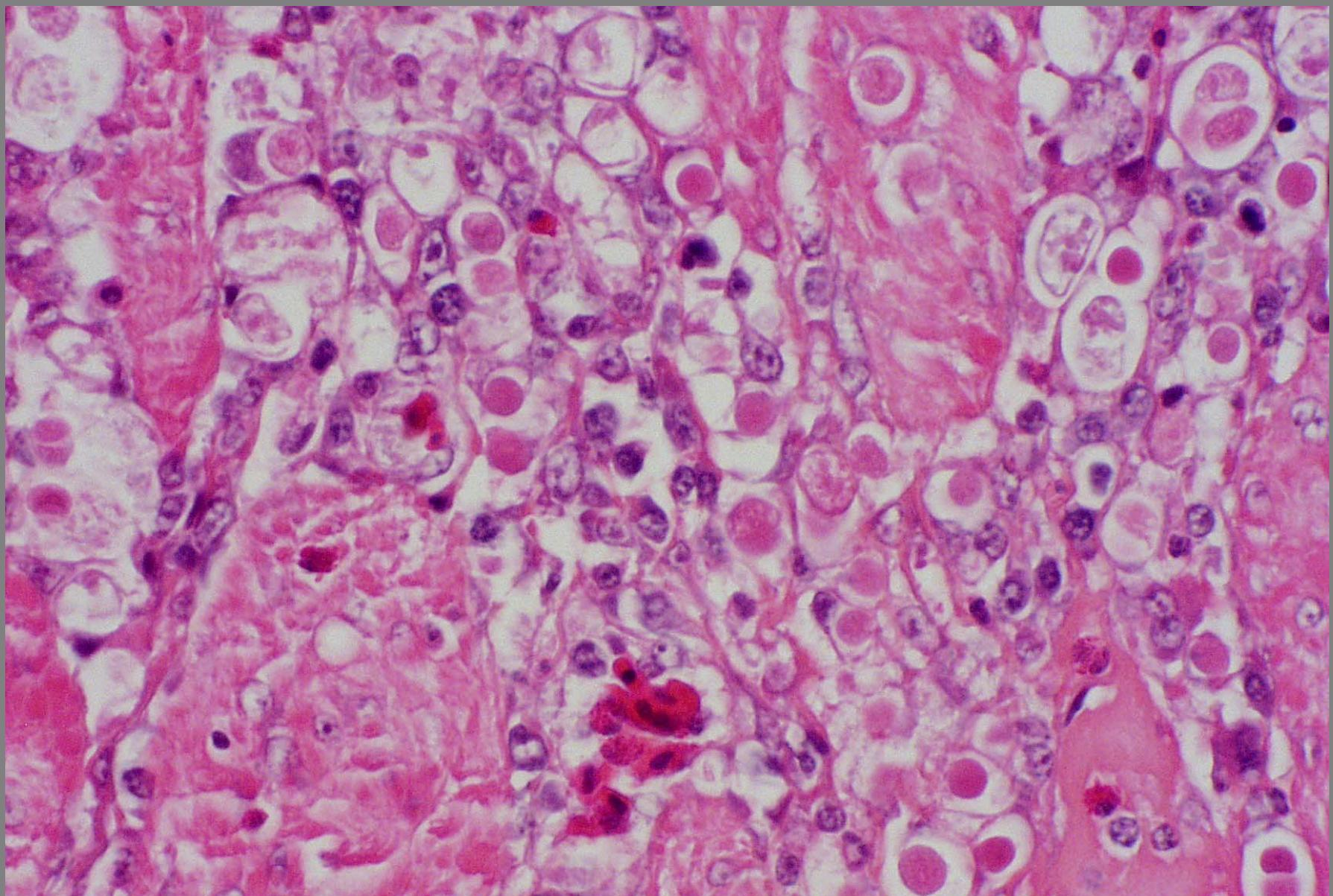

Young turkey – transmural typhlitis –  
*Histomonas meleagridis*