

Pemphigus foliaceus



Slide courtesy of R. Cerundolo

Pemphigus foliaceus



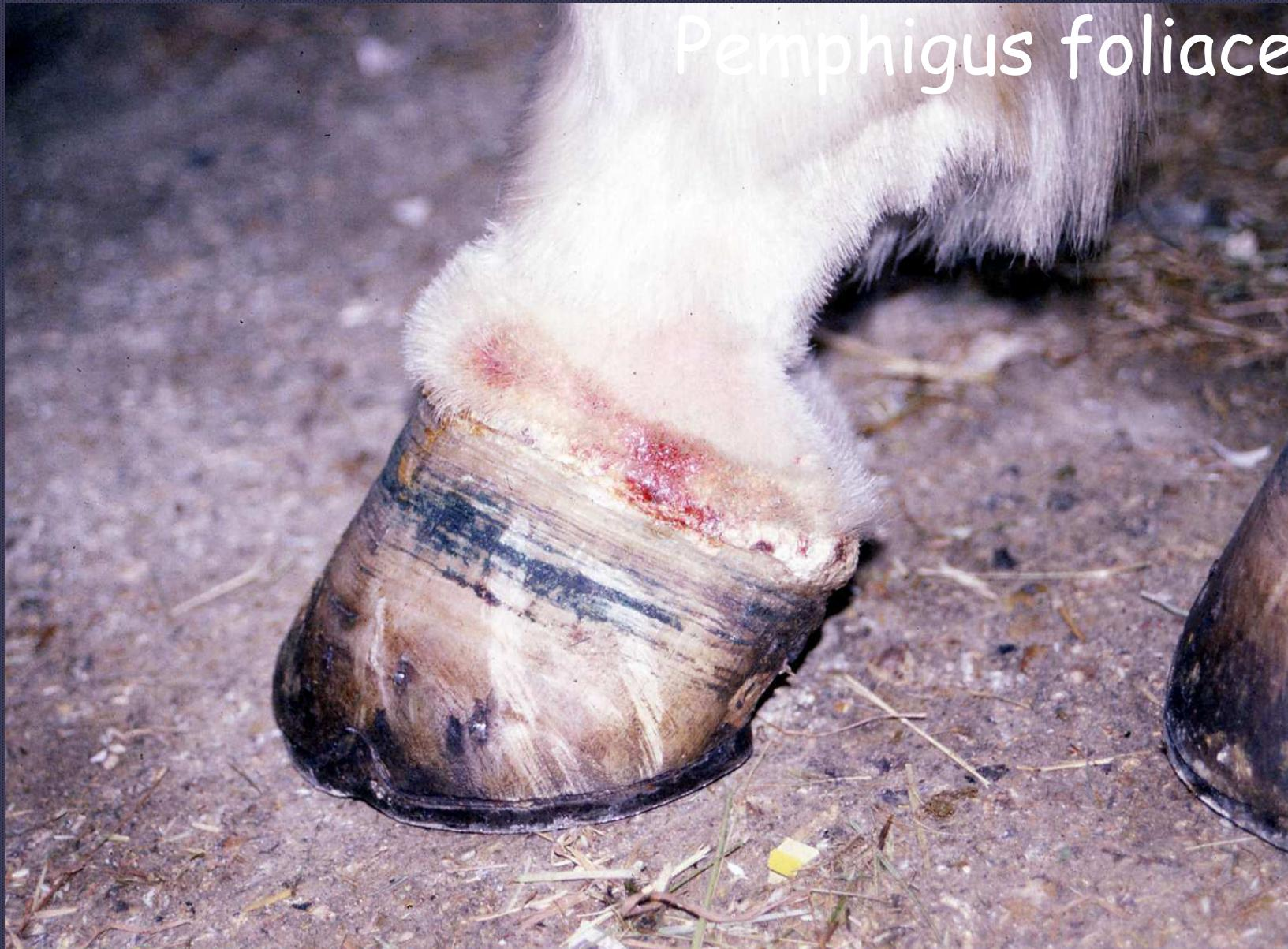

Slide courtesy of R. Cerundolo

Pemphigus foliaceus (PF)

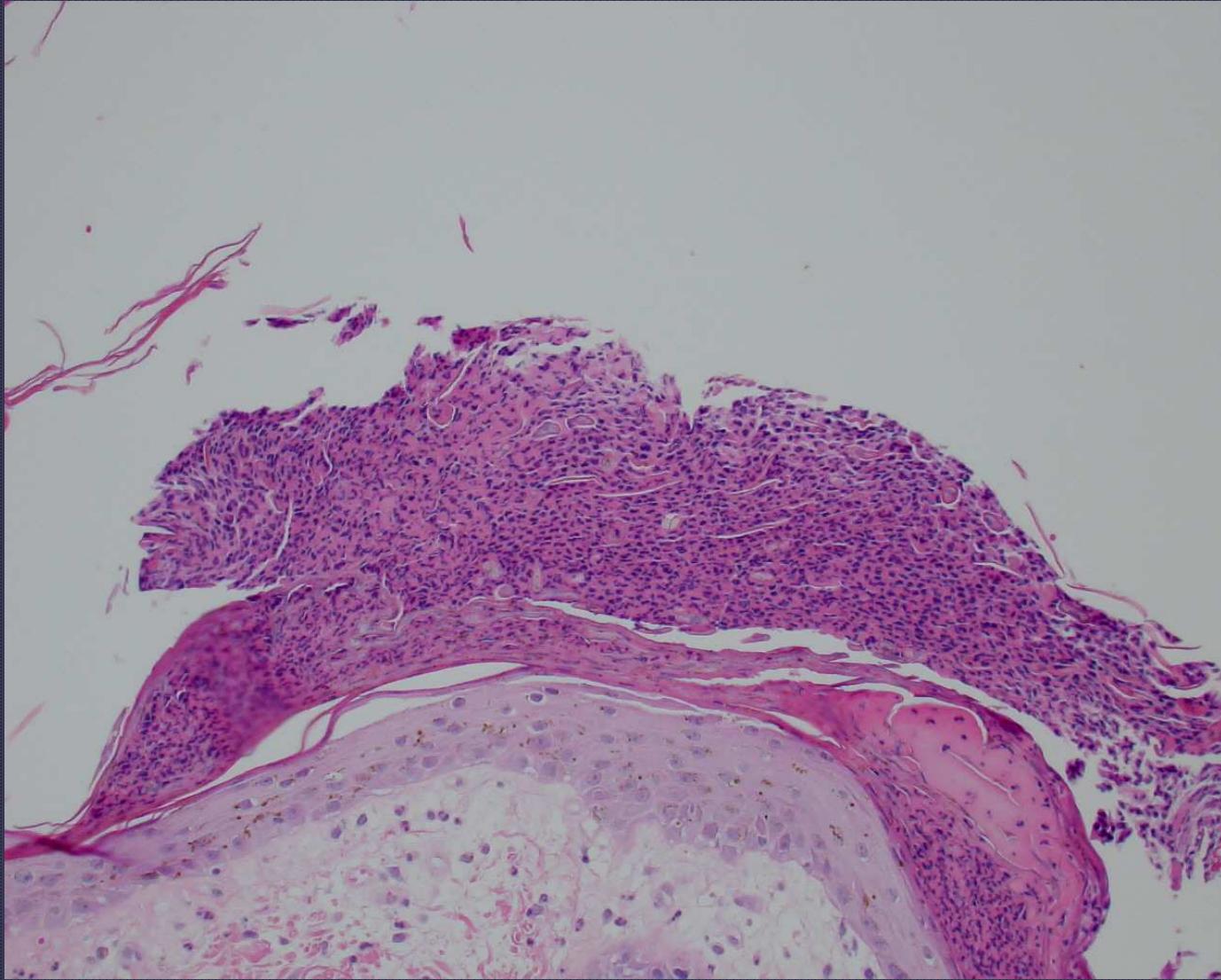

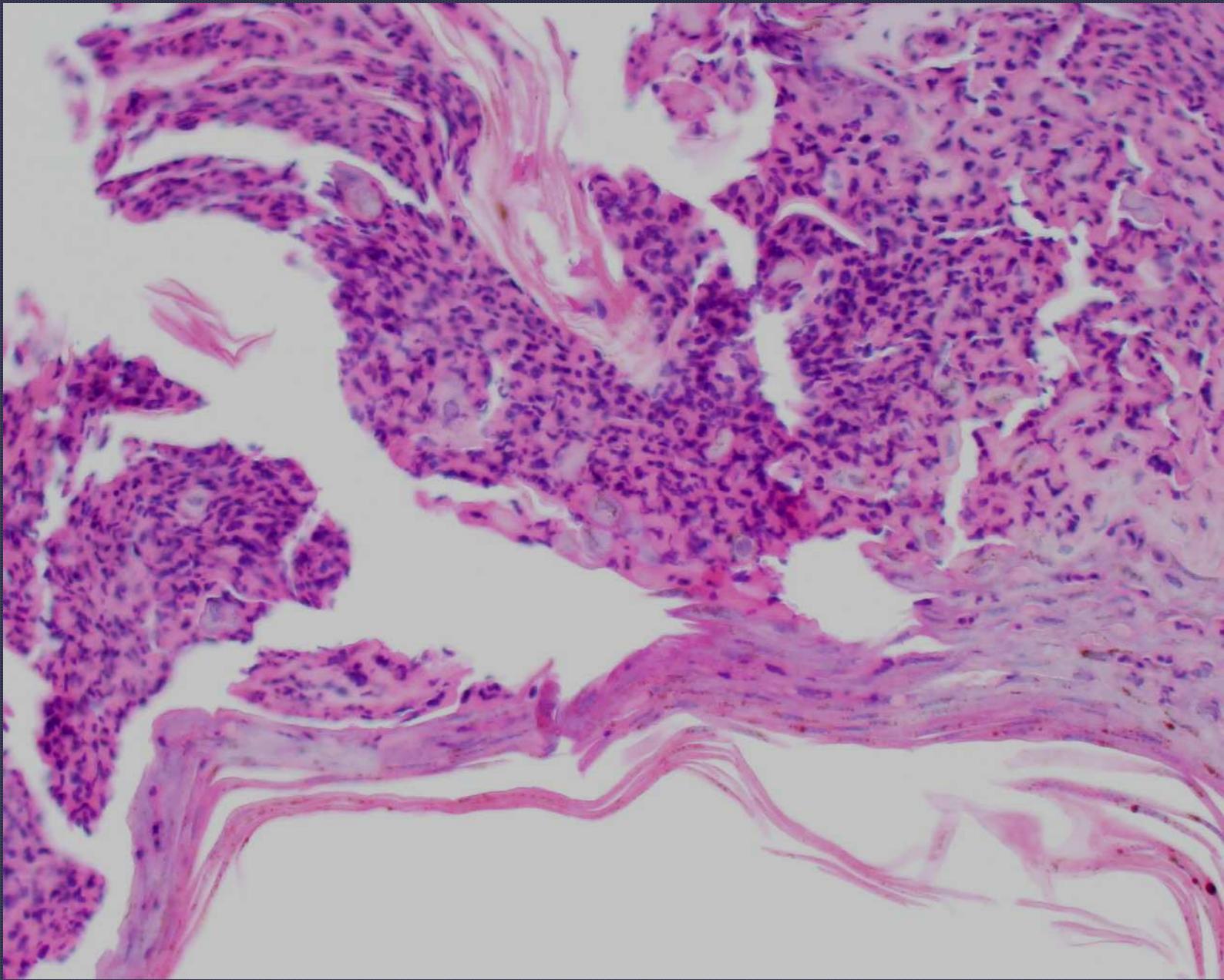

Pemphigus foliaceus

Pemphigus foliaceus





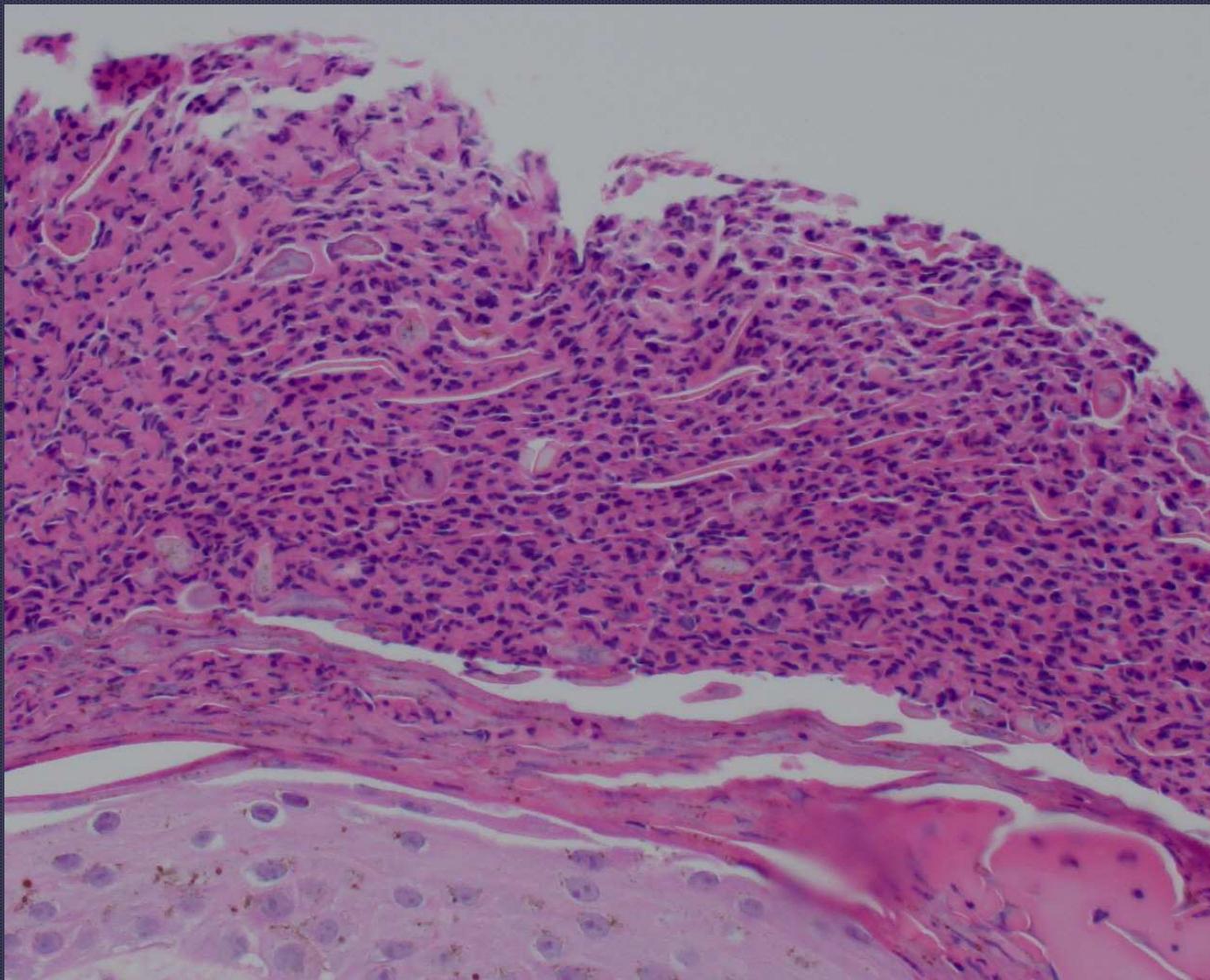

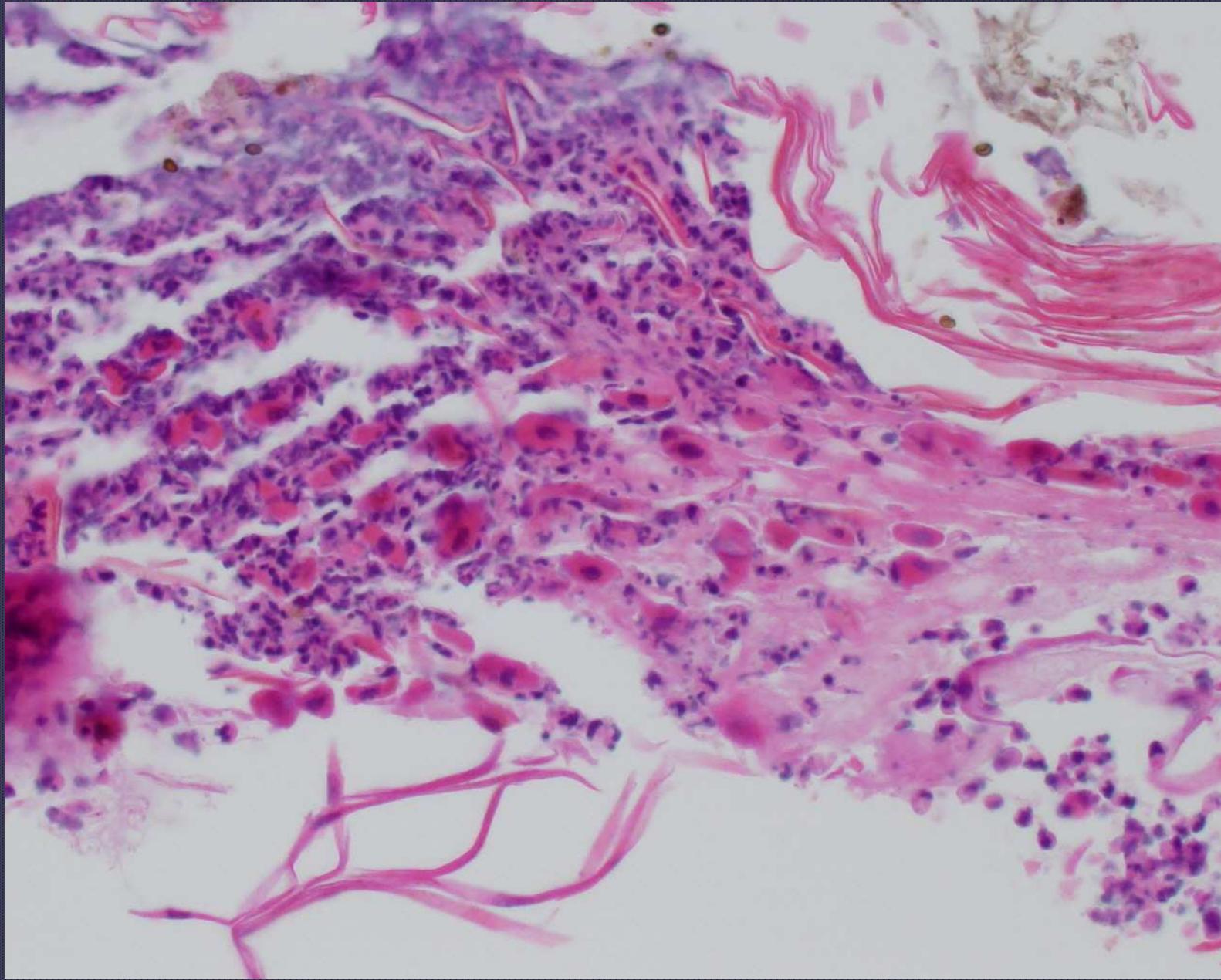

Aged acantholytic cells in crust
Pemphigus foliaceus



Sarcoidosis (aka systemic or generalized granulomatous disease)



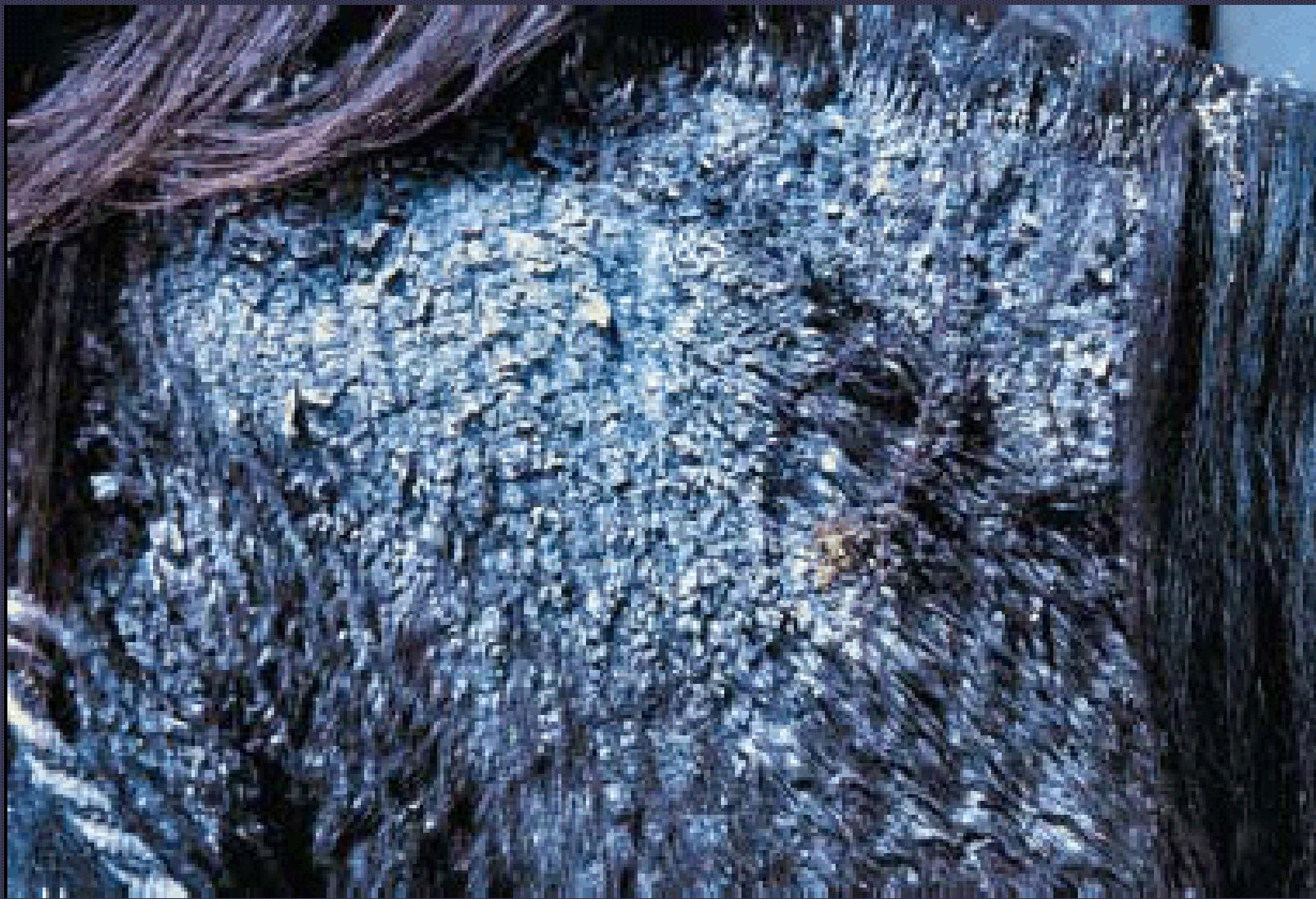

Sarcoidosis (systemic granulomatous disease)



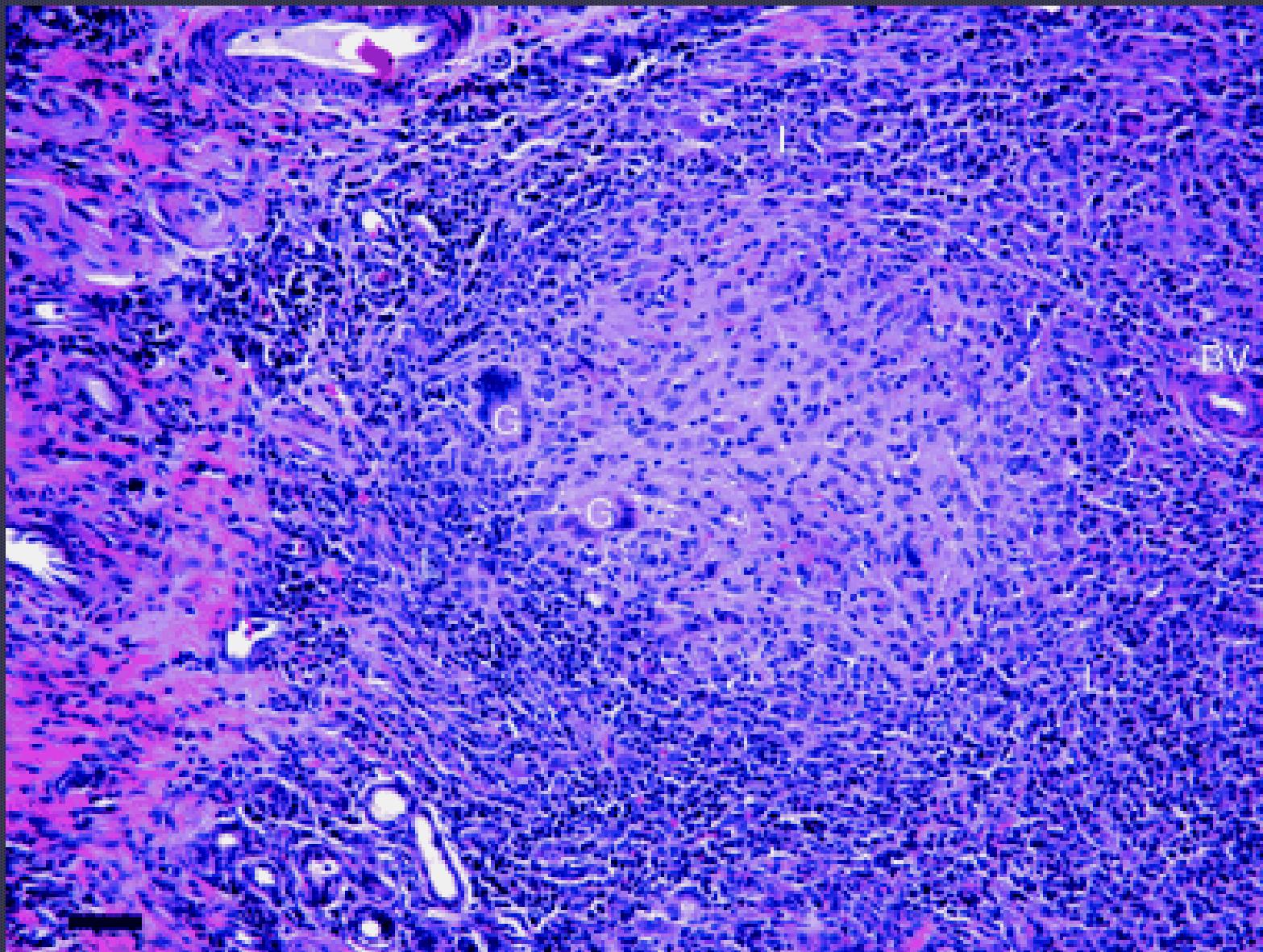

Sarcoidosis (systemic granulomatous disease)

Systemic Granulomatous Disease (Sarcoidosis)

- Recent study re-addressed archival material
- Histochemical stains, PCR, IHC
- No bugs
- Horses do OK if the lesions are confined to the skin
- Steroid responsive

Vet Derm 2006; 17: 51-62