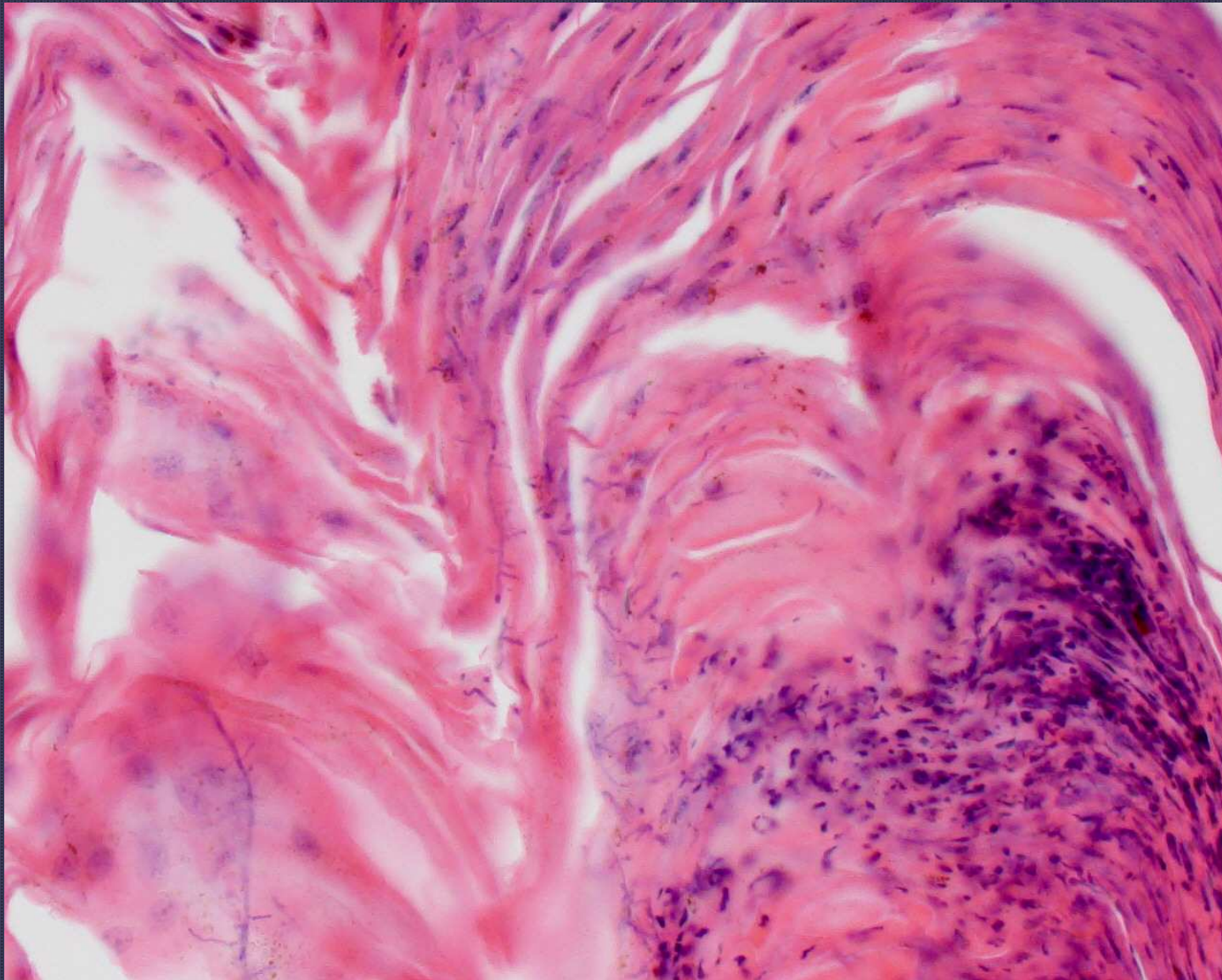
Dermatophilosis

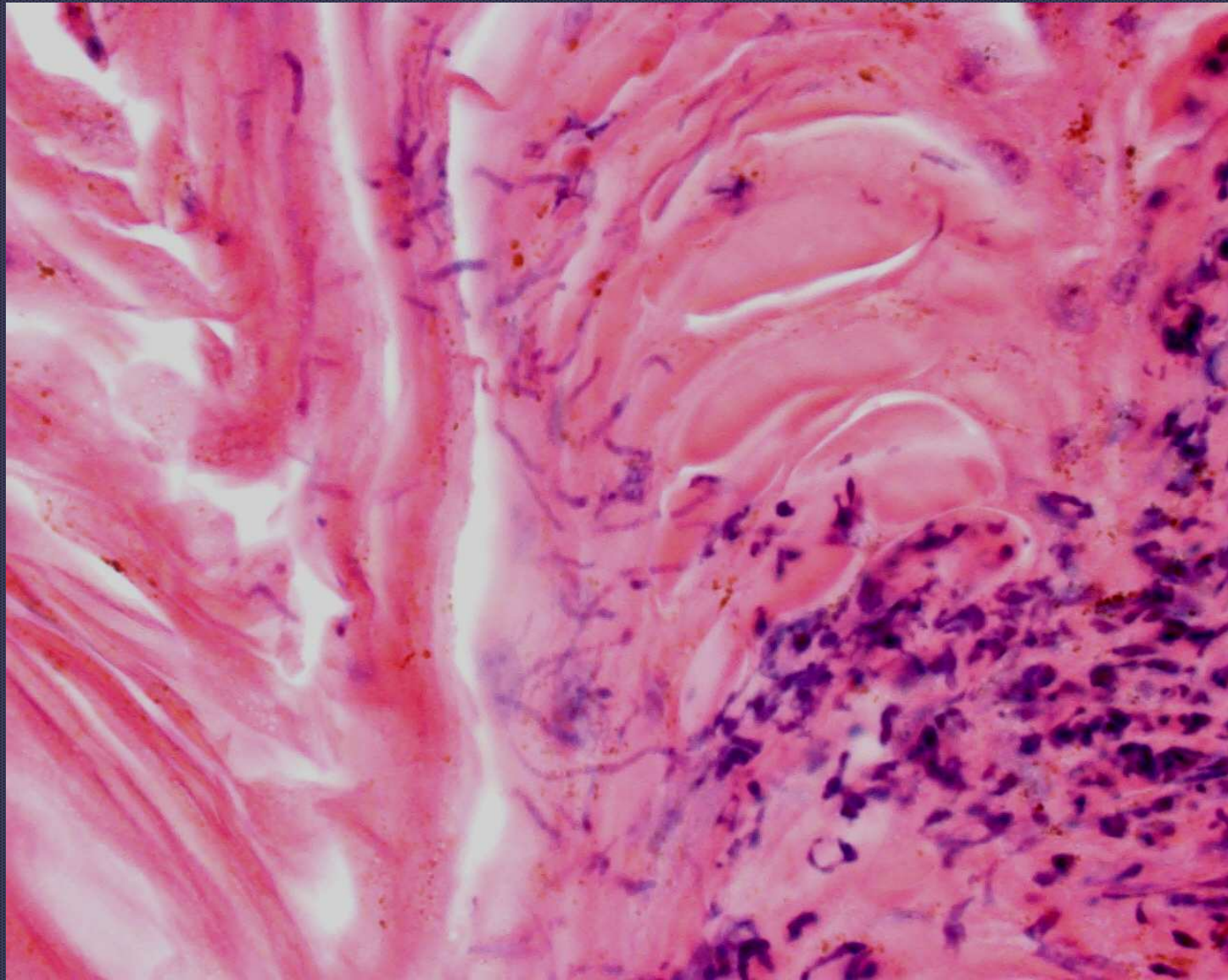

Dermatophilosis

Miscellaneous disorders



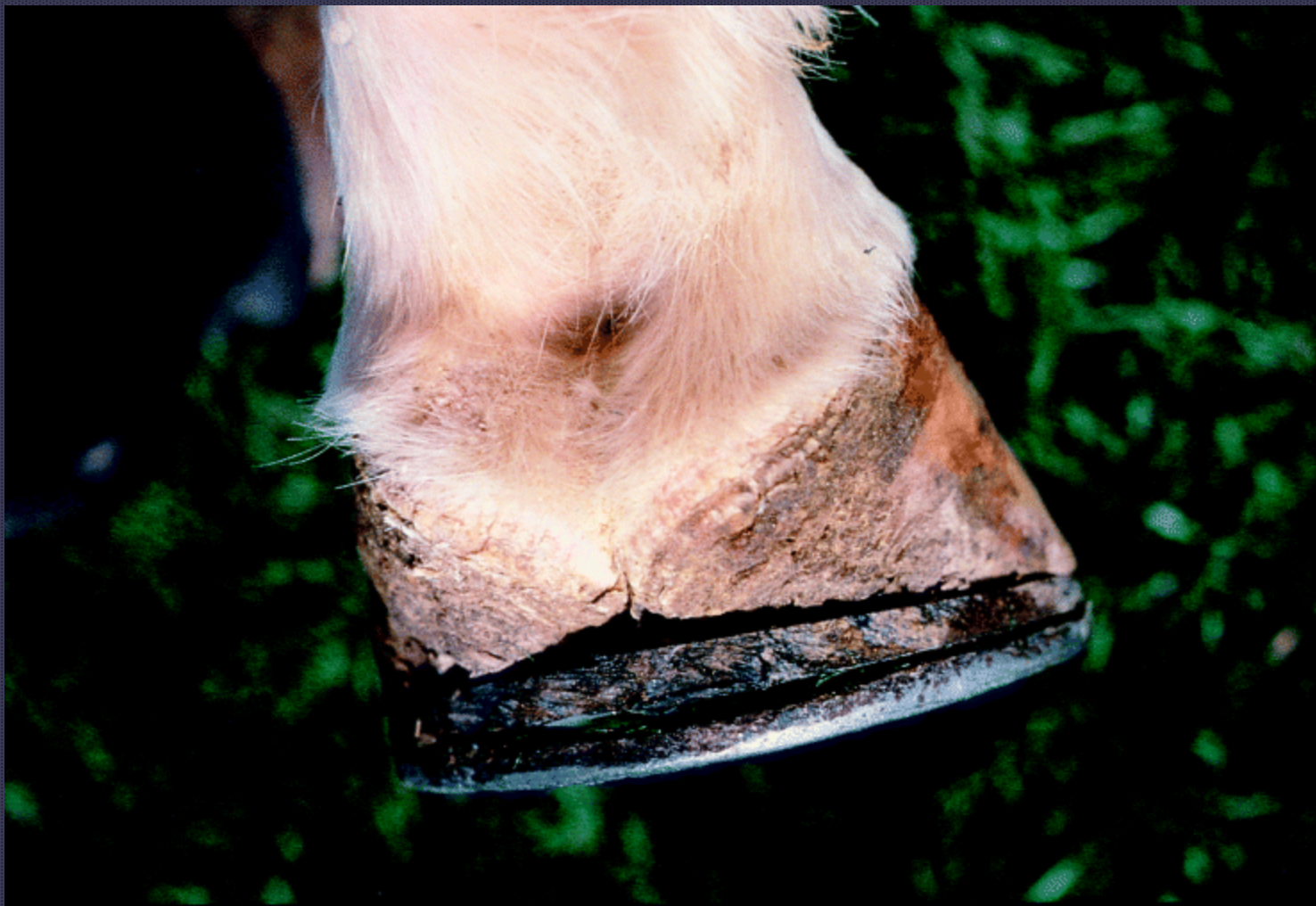

Coronary Band dystrophy
Stannard's notes Vet Derm Sept 2000.



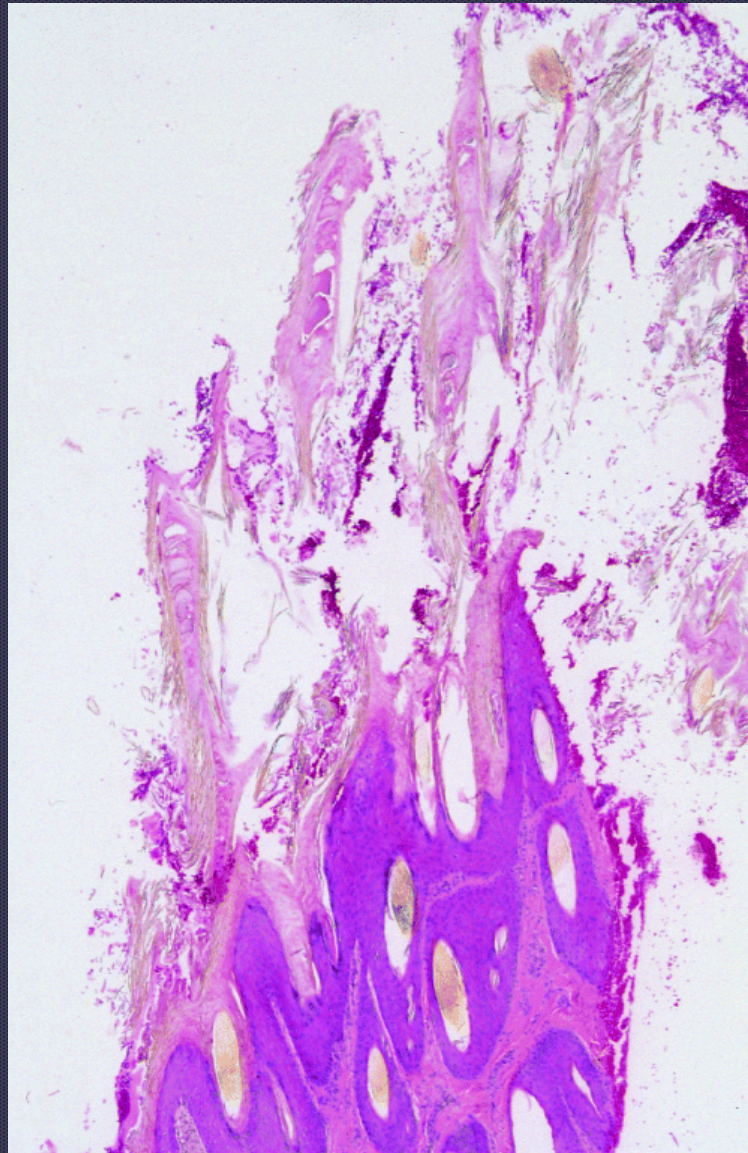

Coronary Band dystrophy
Stannard's notes Vet Derm Sept 2000.



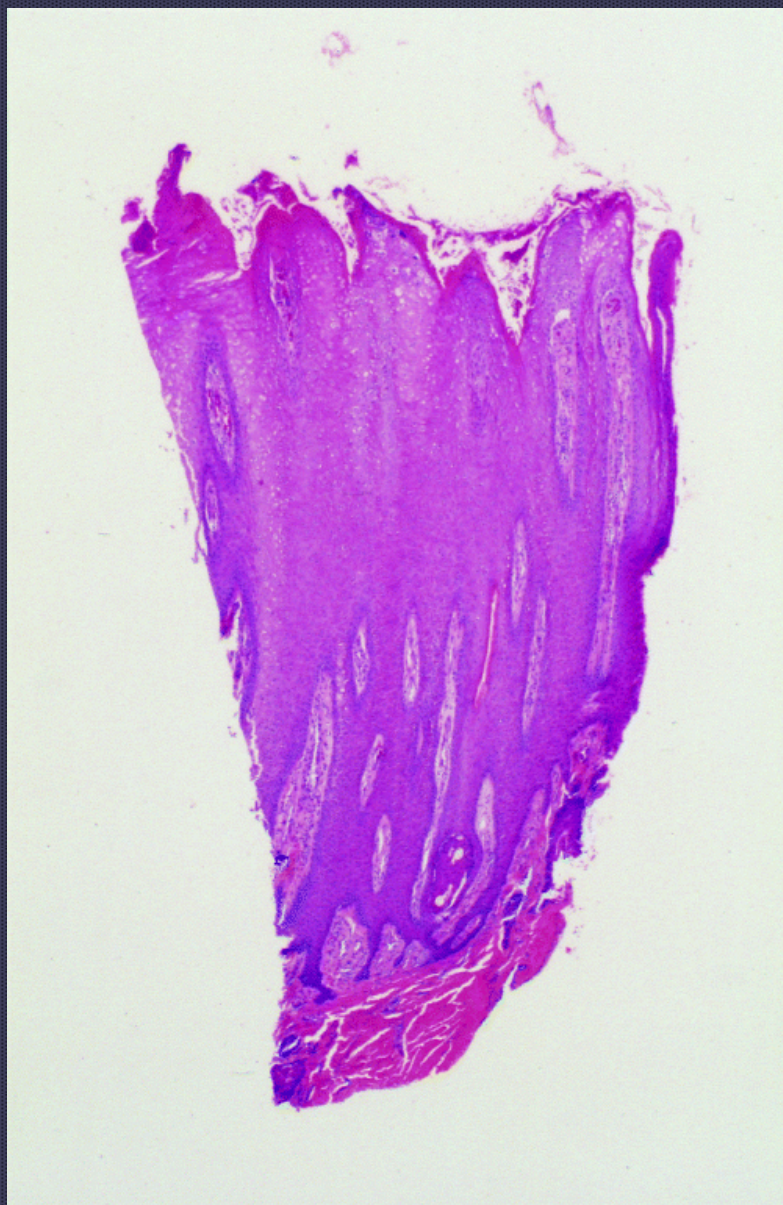

Coronary Band dystrophy
Stannard's notes Vet Derm Sept 2000.

- *Menzies-Cow NJ, Bond R et.al. Coronary band dystrophy in two horses. Veterinary Record, 2002; 150: 665-668.*

Grease heel



Courtesy of R. Cerundolo

Grease heel

Courtesy of R. Cerundolo



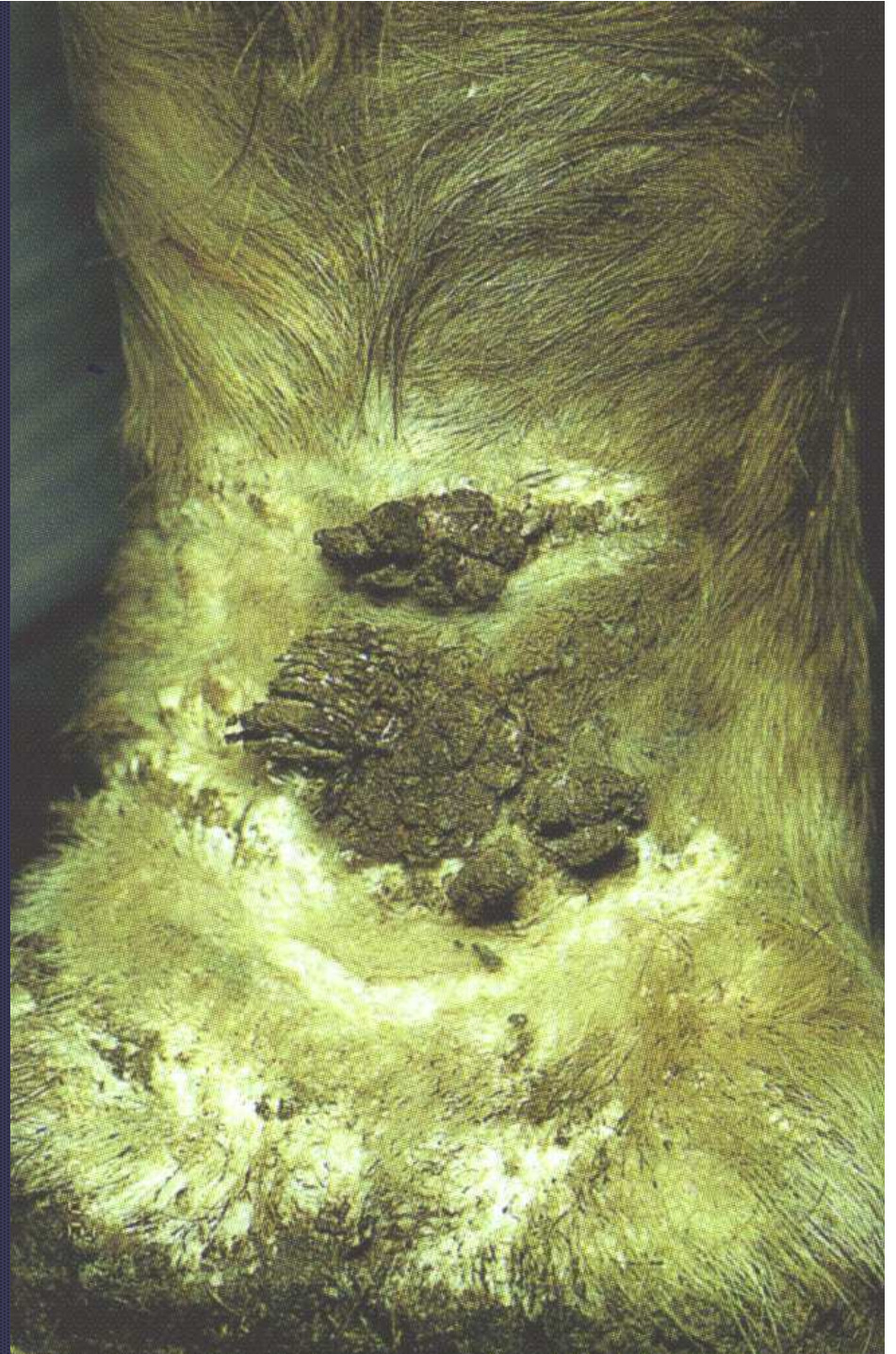

Grease heel

Courtesy of R. Cerundolo

