



Nodule 1.5 cm dia
(histiocytoma)



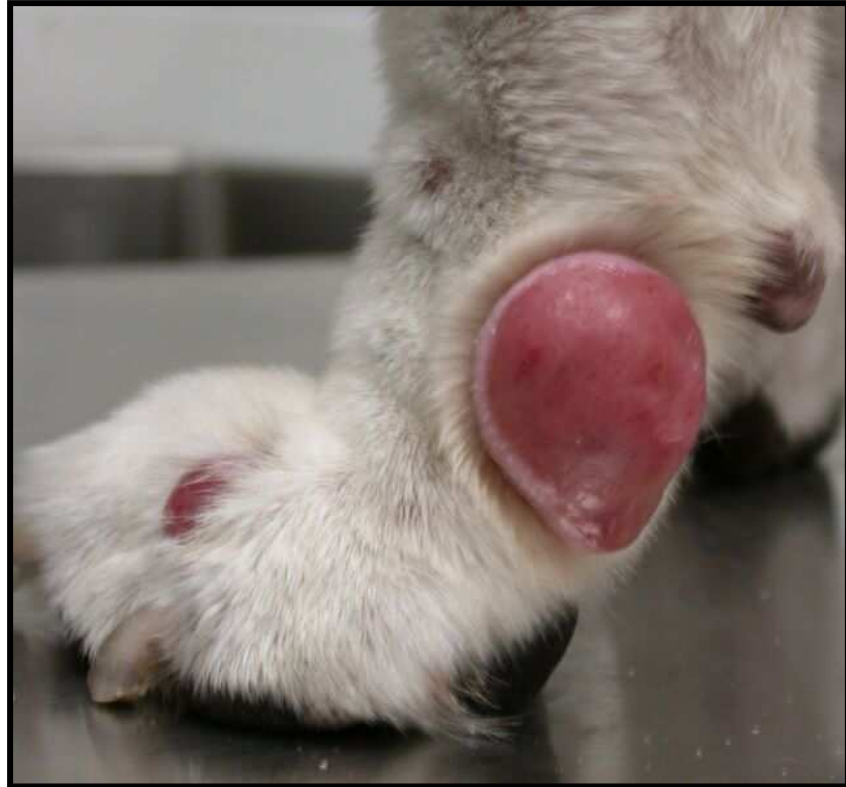

Tumor 4x4x6-cm
(lymphosarcoma)

Epidermal collarettes

- This is a special type of scale which is arranged in a circular rim of loose keratin flakes or peeling keratin (as with human sunburns)
- Epidermal collarettes usually represent the remnants of ruptured pustules, papules, or vesicles

Single (right) or multiple (below) epidermal collarettes due to bacterial pyoderma.



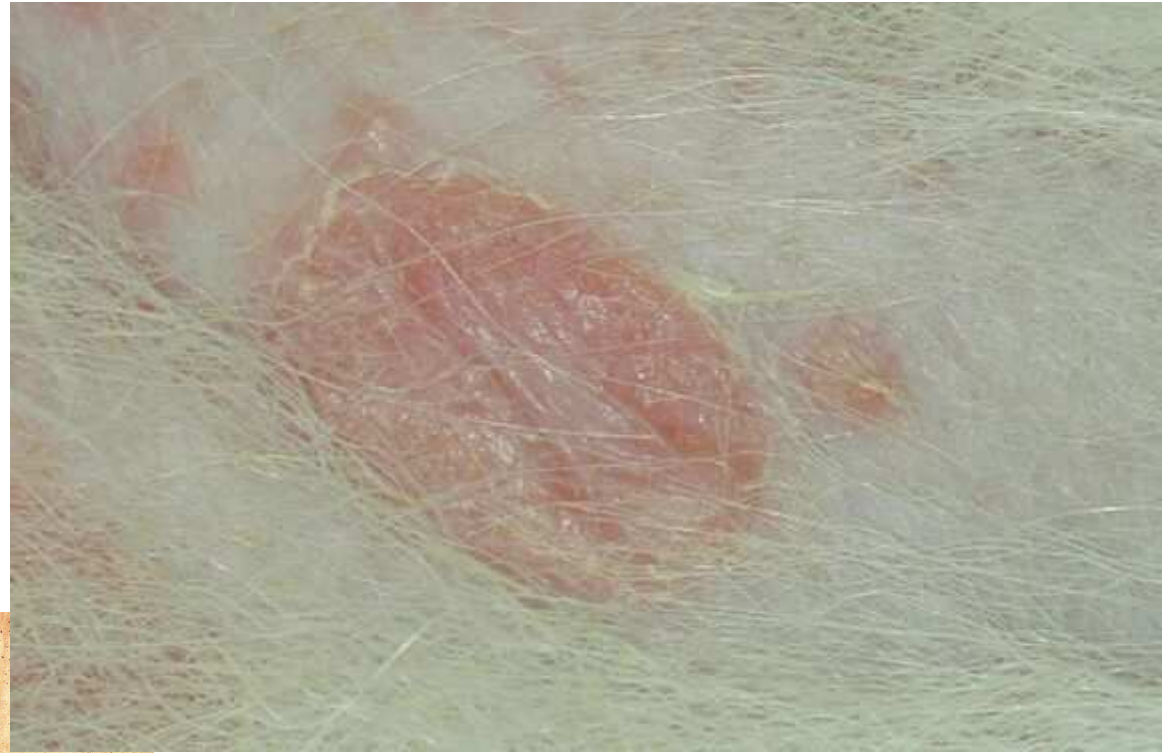

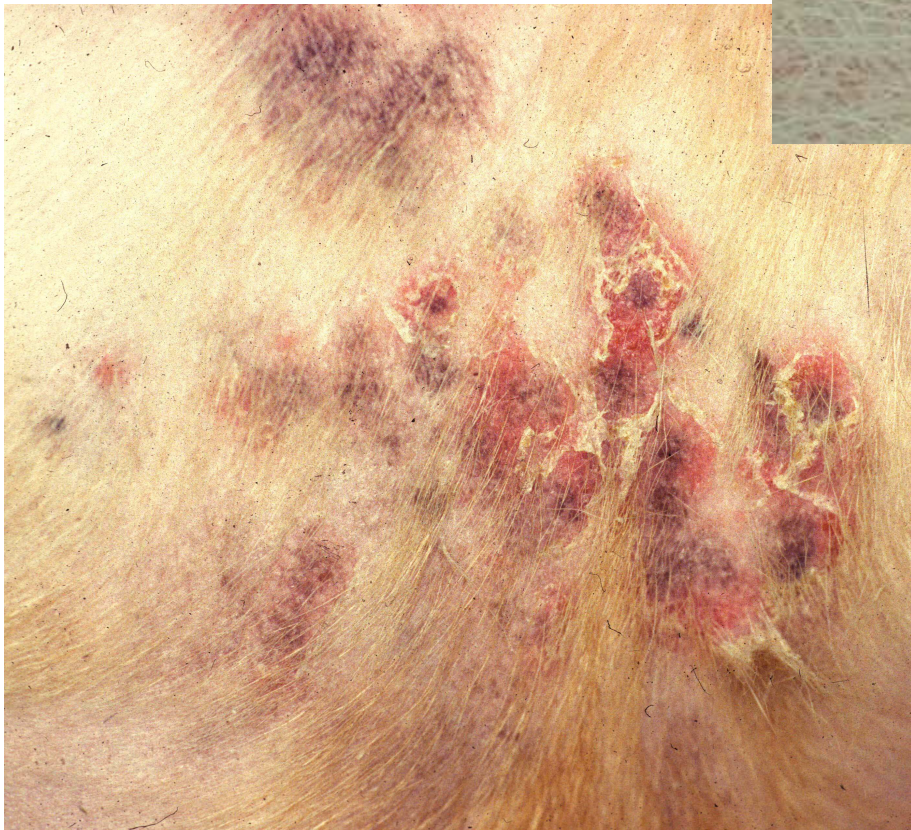

Note the rims of flaking scale, and the erosion of the centers. When chronic, post-inflammatory hyperpigmentation occurs (left)