- CM Nagamine, F Castro, B Buchanan, J Schumacher, and LE Craig. **Proliferative pododermatitis (canker) with intralesional spirochetes in three horses**
J Vet Diagn Invest 2005 17: 269-271.

Proliferative pododermatitis
with spirochetes



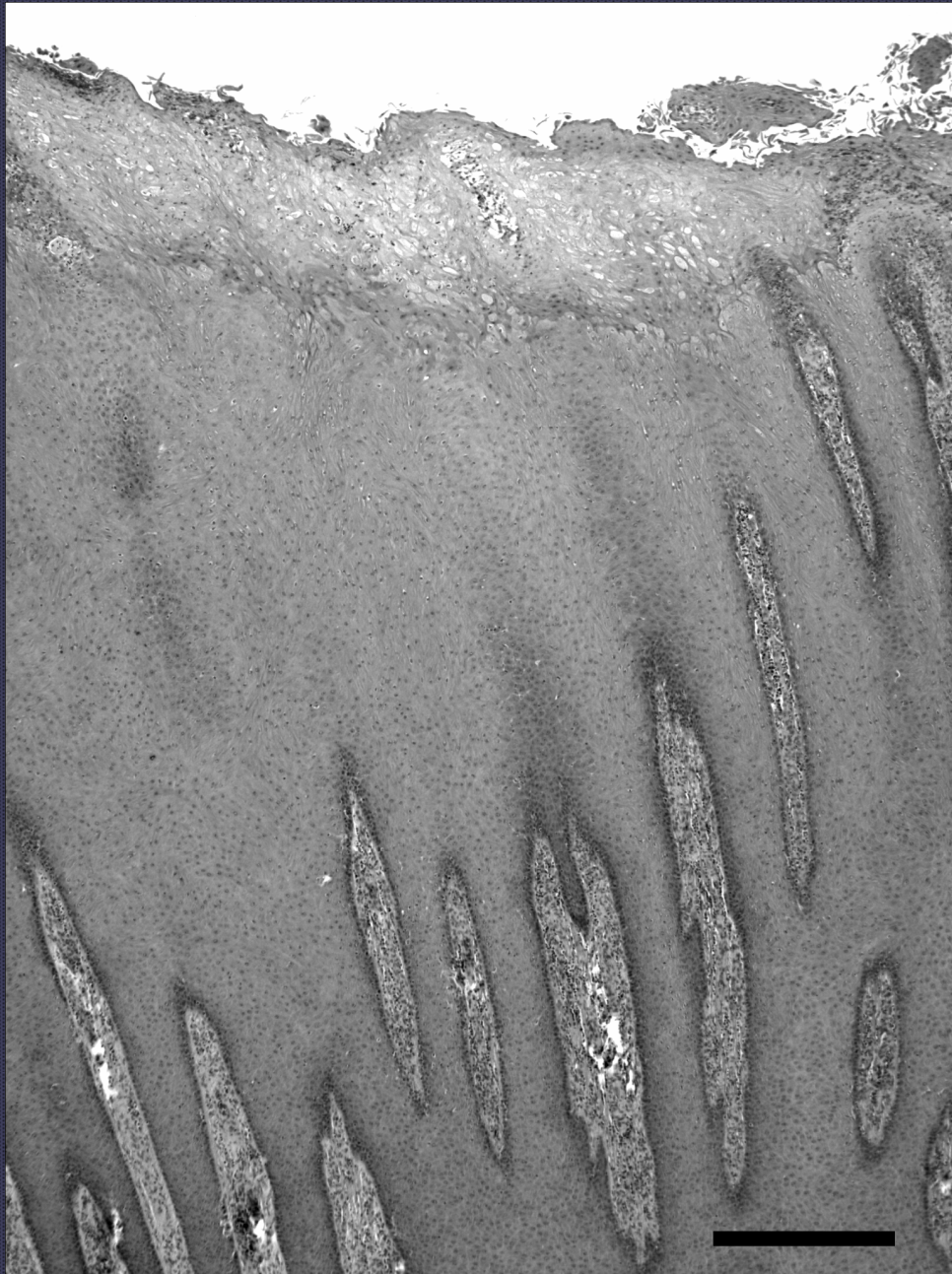

Courtesy of Linden Craig, University of Tenn