# Necrotizing Mural



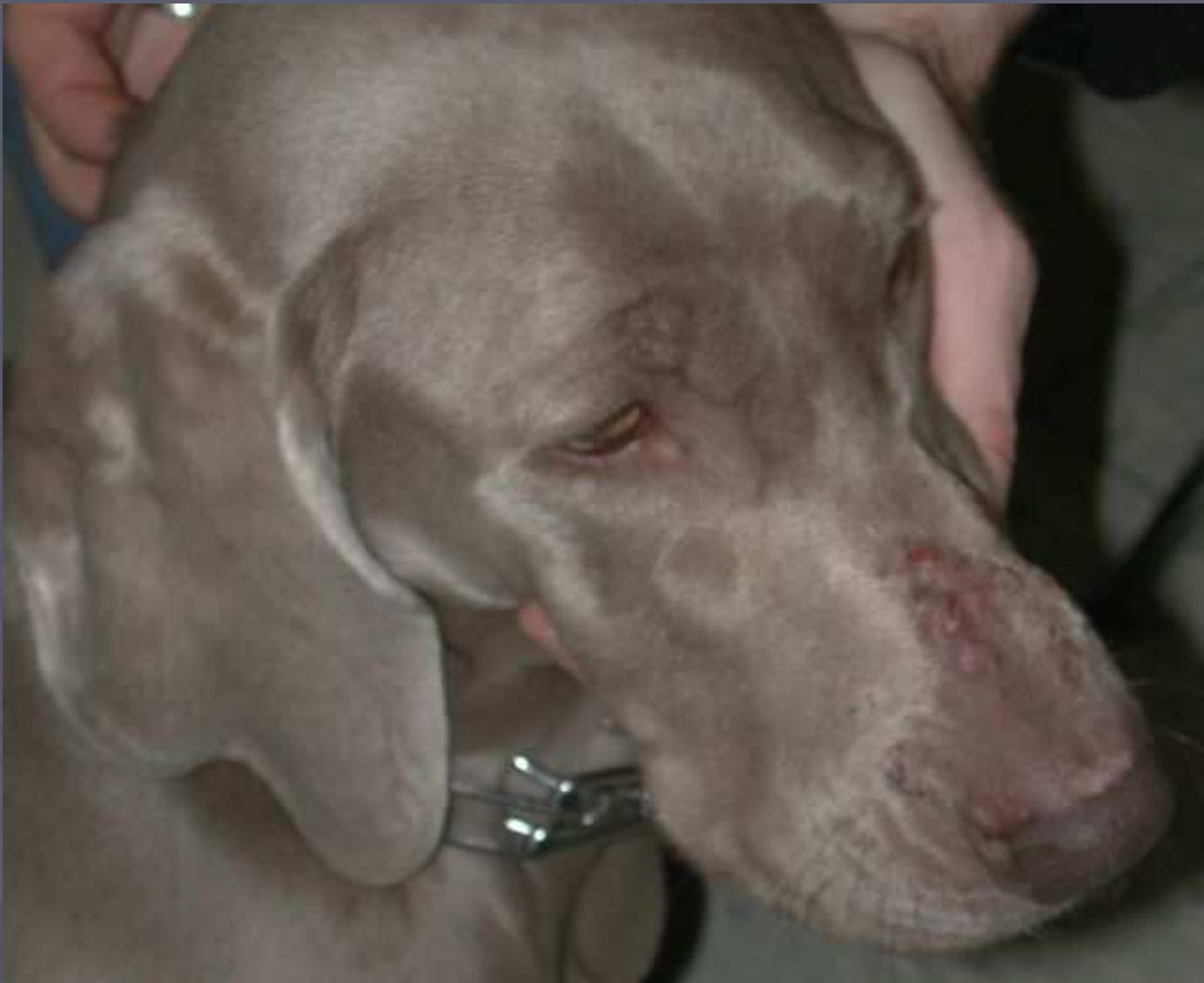

Eosinophilic folliculitis and furunculosis of the face



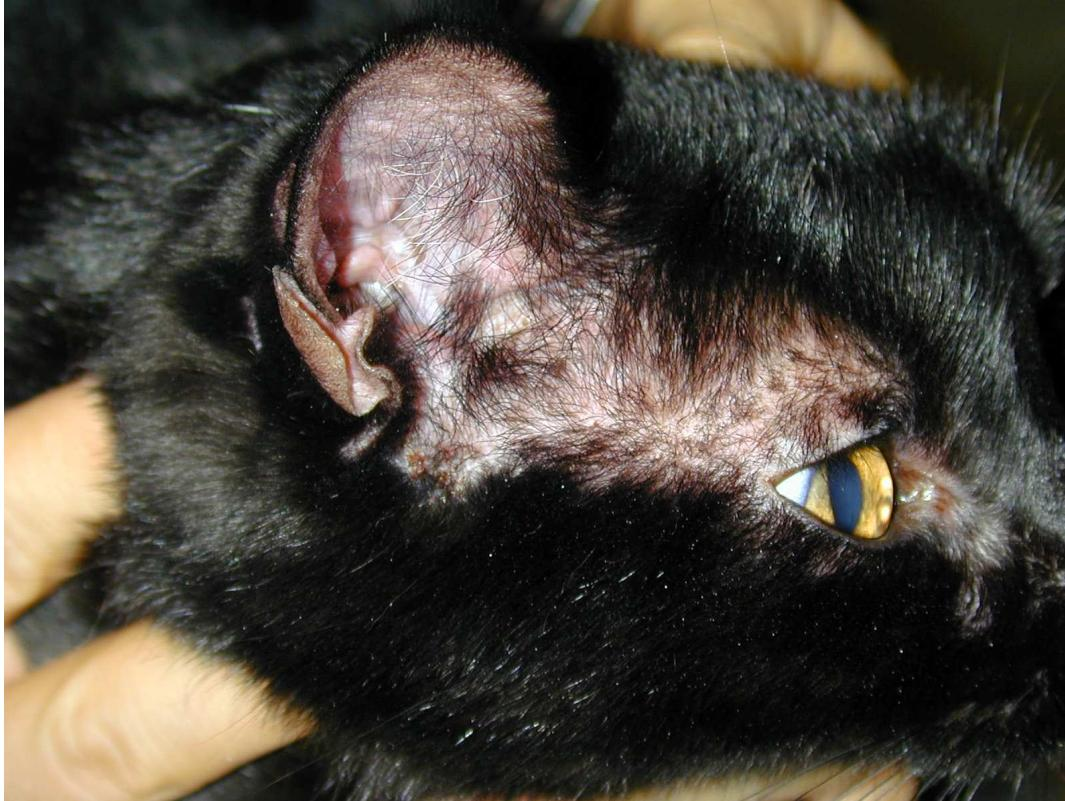

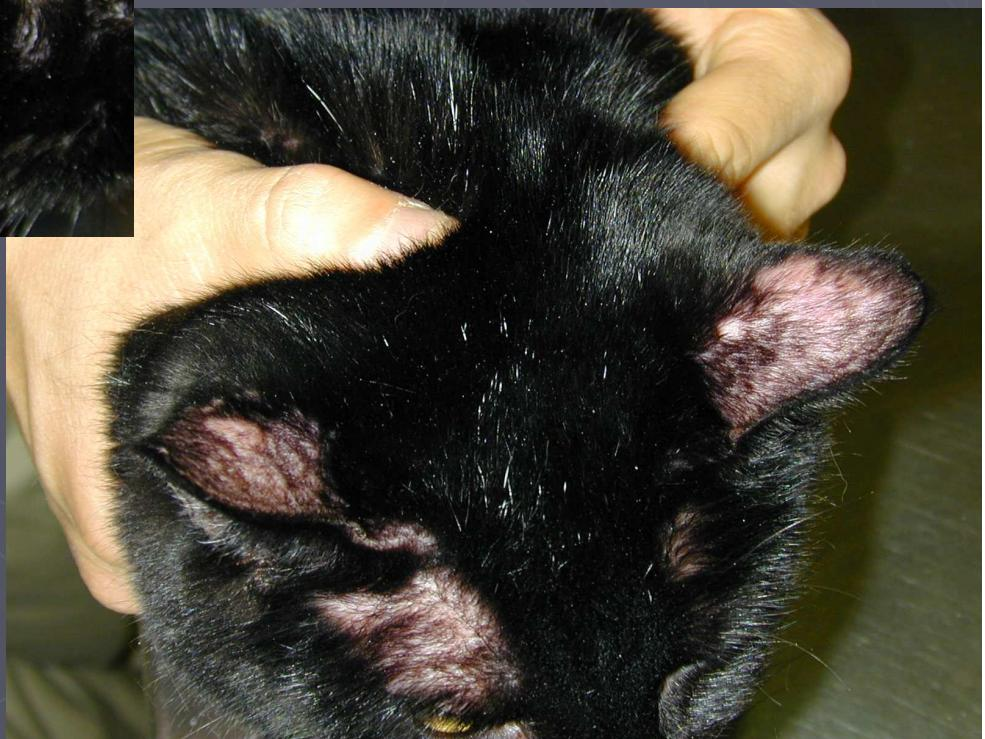

\$ Feline mosquito bite allergy



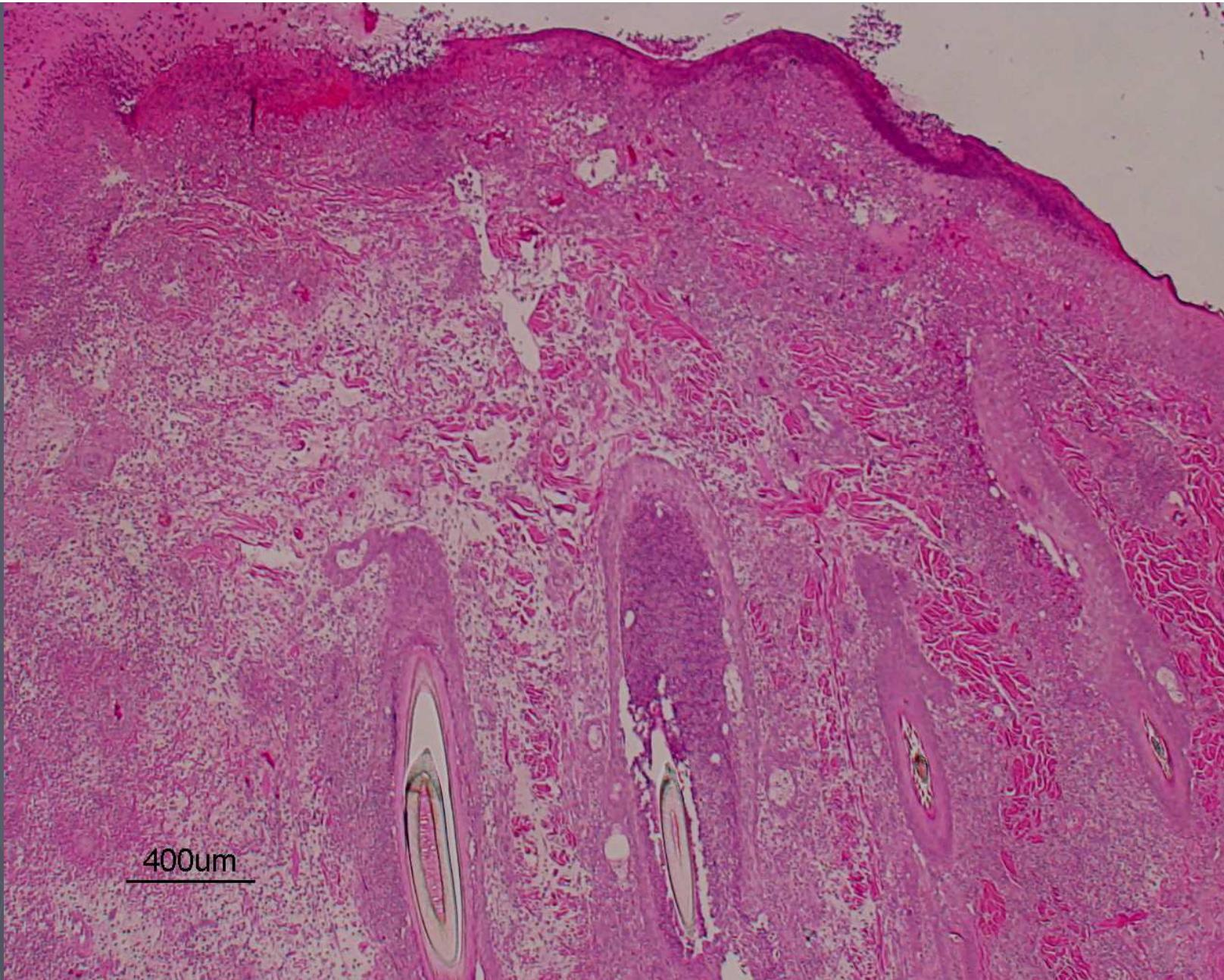

Eosinophilic Folliculitis/Furunculosis



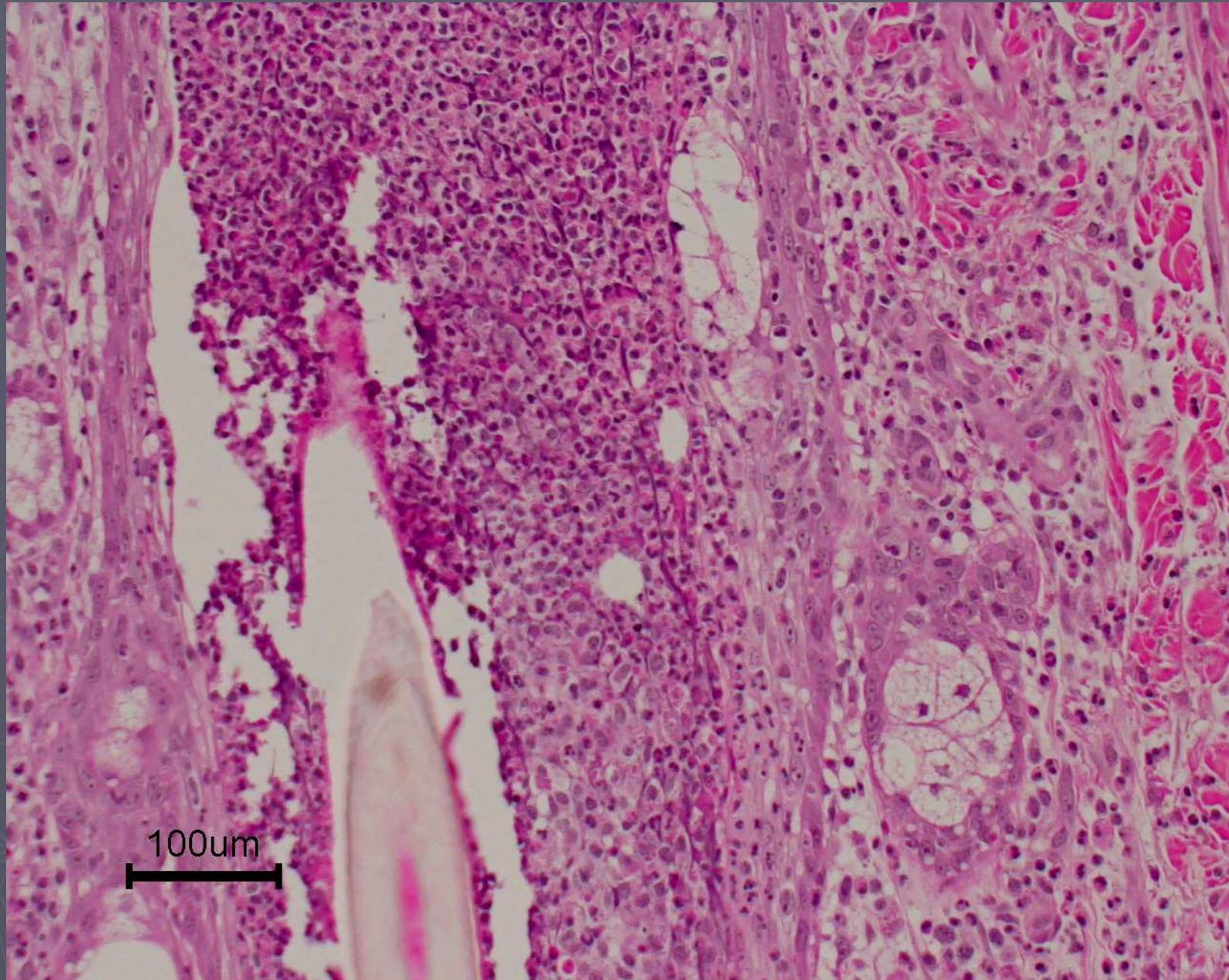

Necrotizing eosinophilic folliculitis with furunculosis



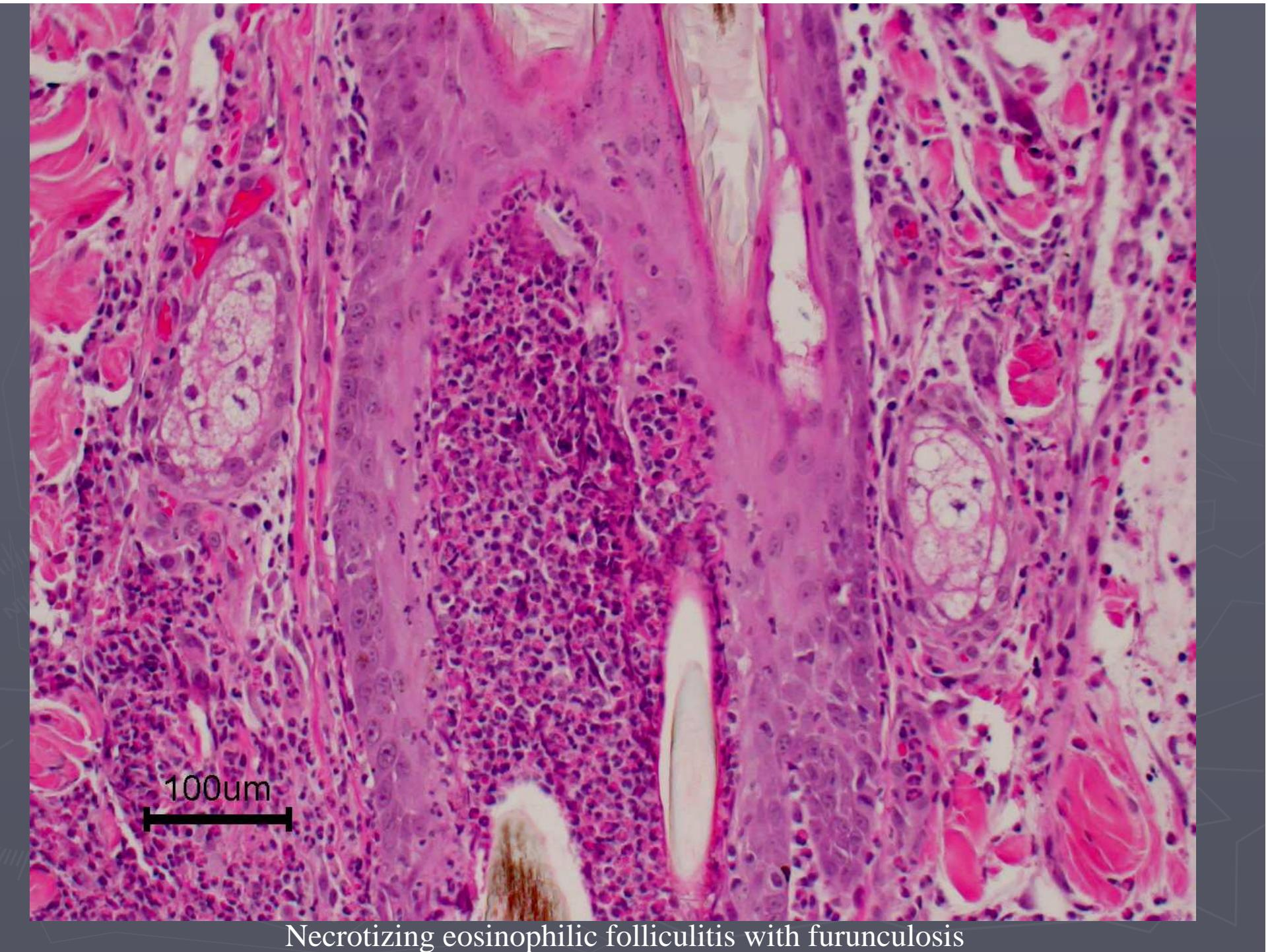

Necrotizing eosinophilic folliculitis with furunculosis



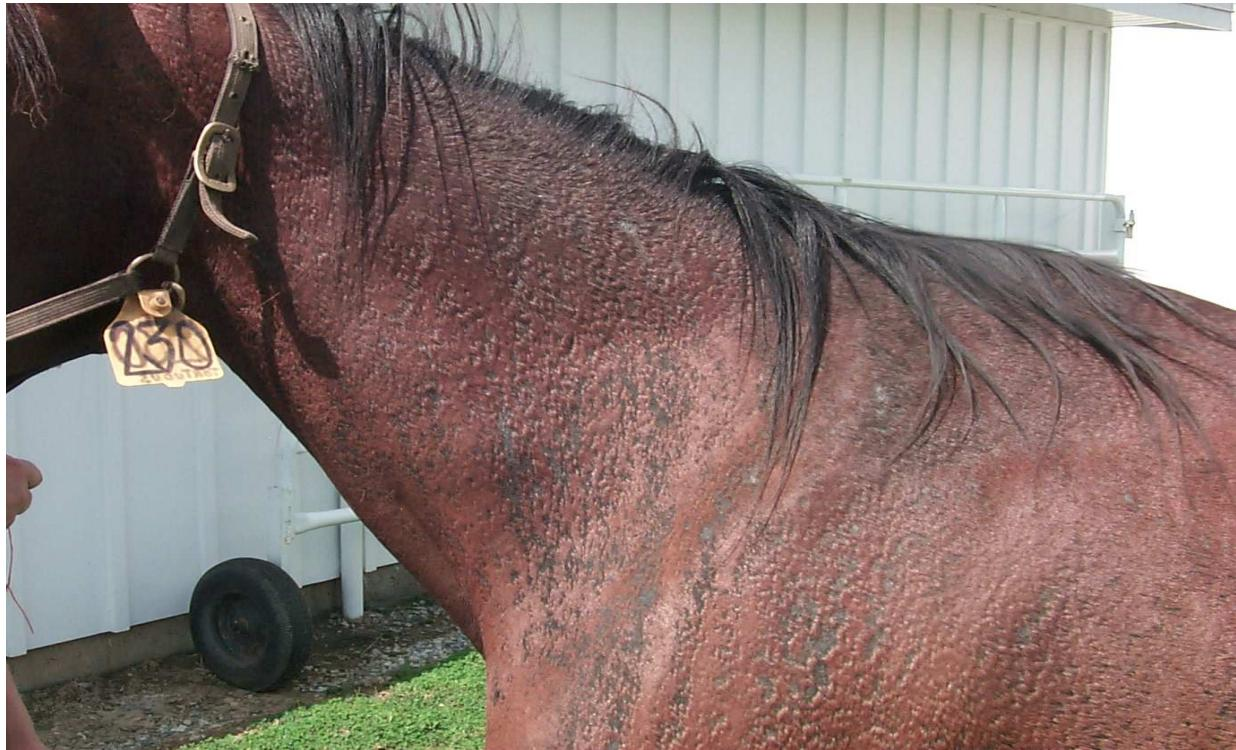

Alopecia areata



Alopecia areata



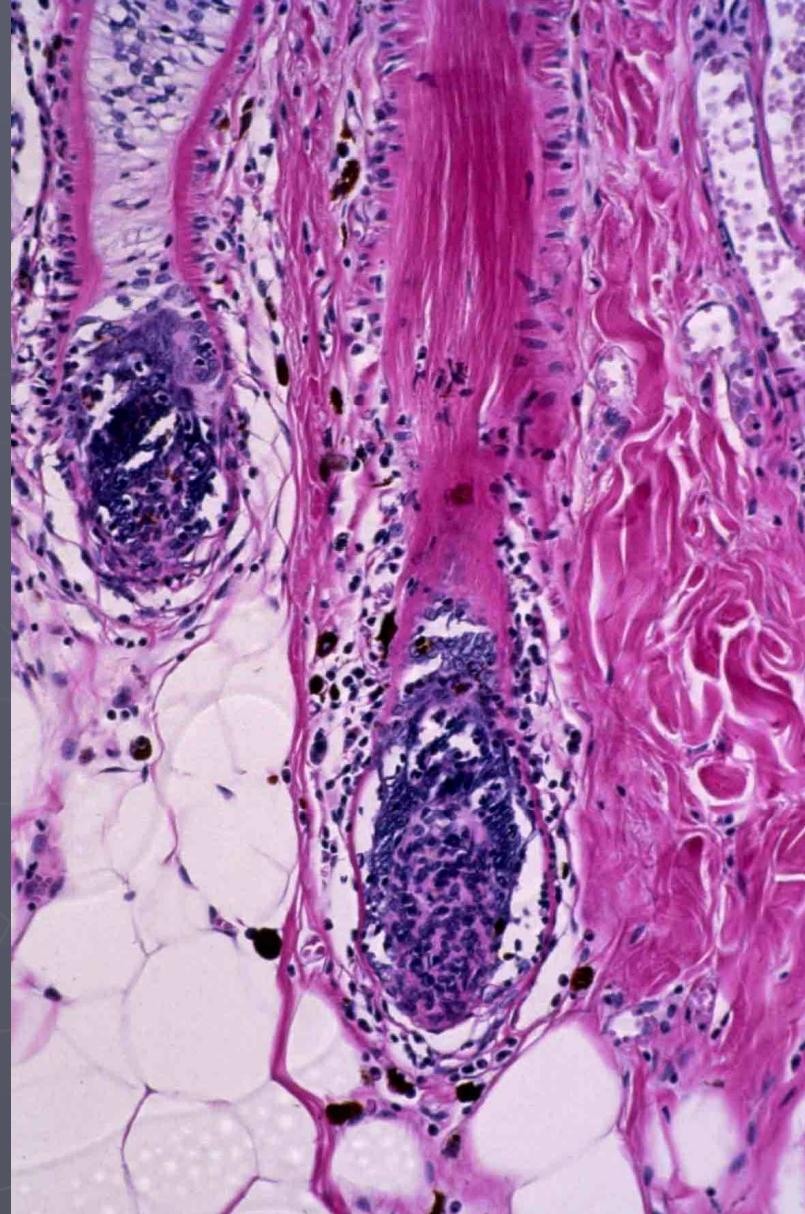

Lymphocytic bulbitis



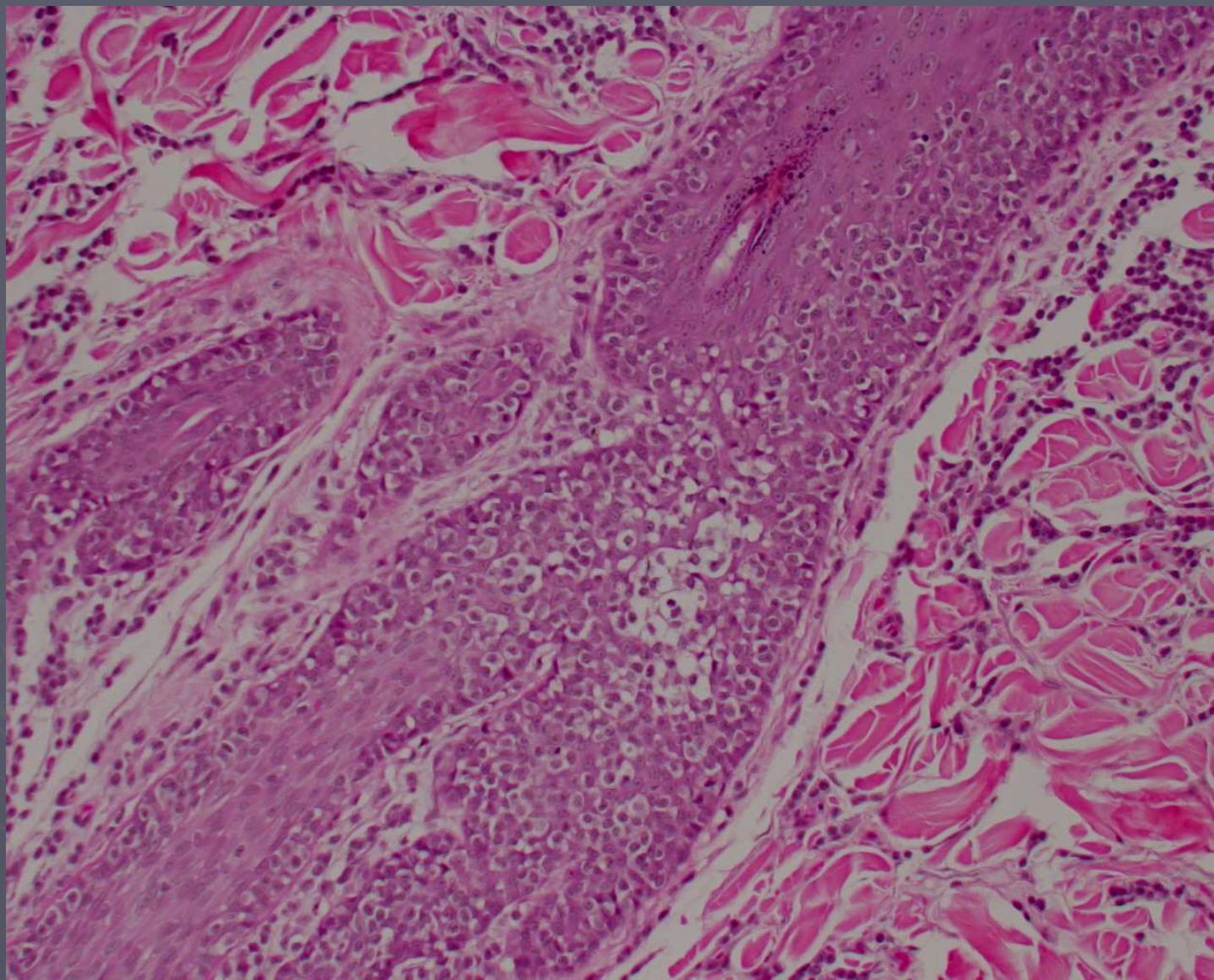

Epitheliotropic T cell lymphoma-- outer root sheath infiltration

# Hair Cycling Disorders

- ▶ Cyclic Flank Alopecia (CFA)
  - (aka seasonal flank alopecia, follicular dysplasia)
- ▶ Curly-Coated Alopecia
  - Chesapeake Bay Retriever
  - Irish Water Spaniel
- ▶ Hyperadrenocorticism
- ▶ Post-clipping alopecia
- ▶ Alopecia X
  - Siberian Husky FD
  - Pom alopecia

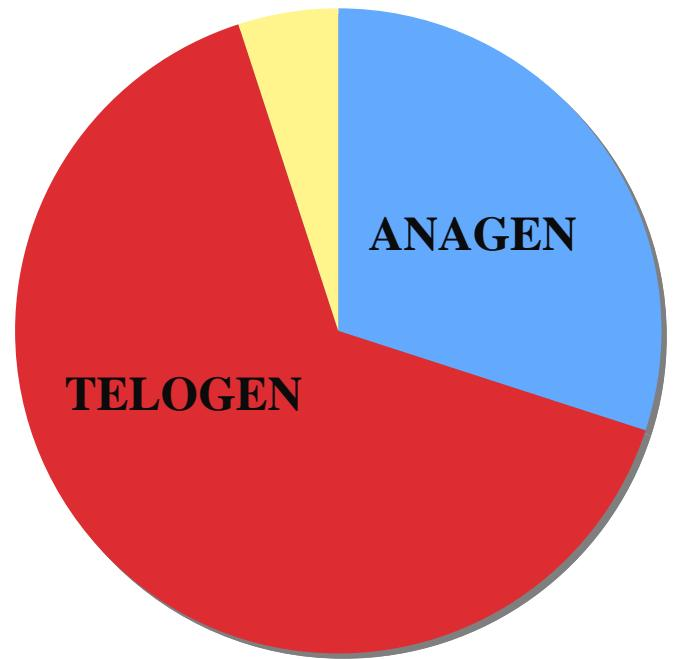

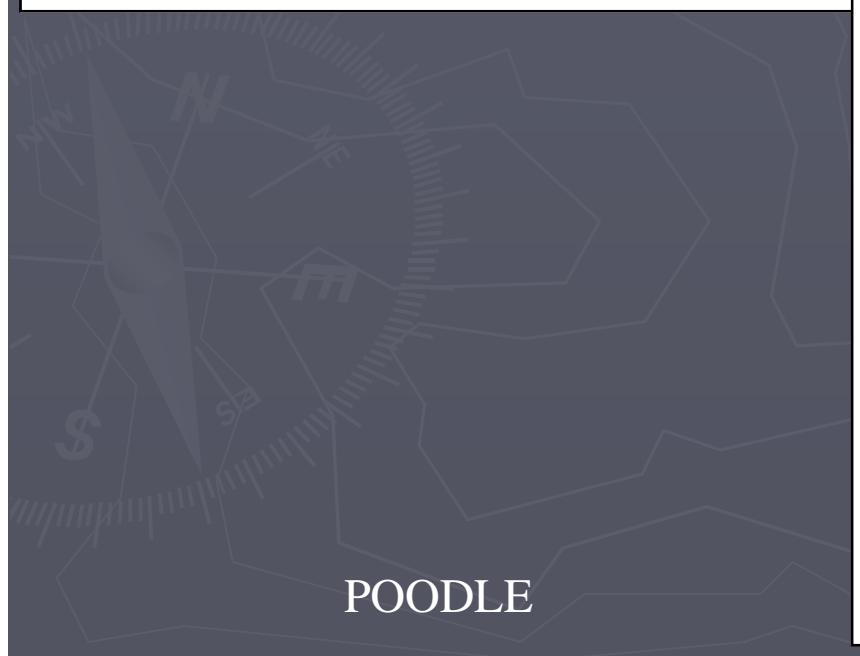

LABRADOR

- 1
- 2
- 3

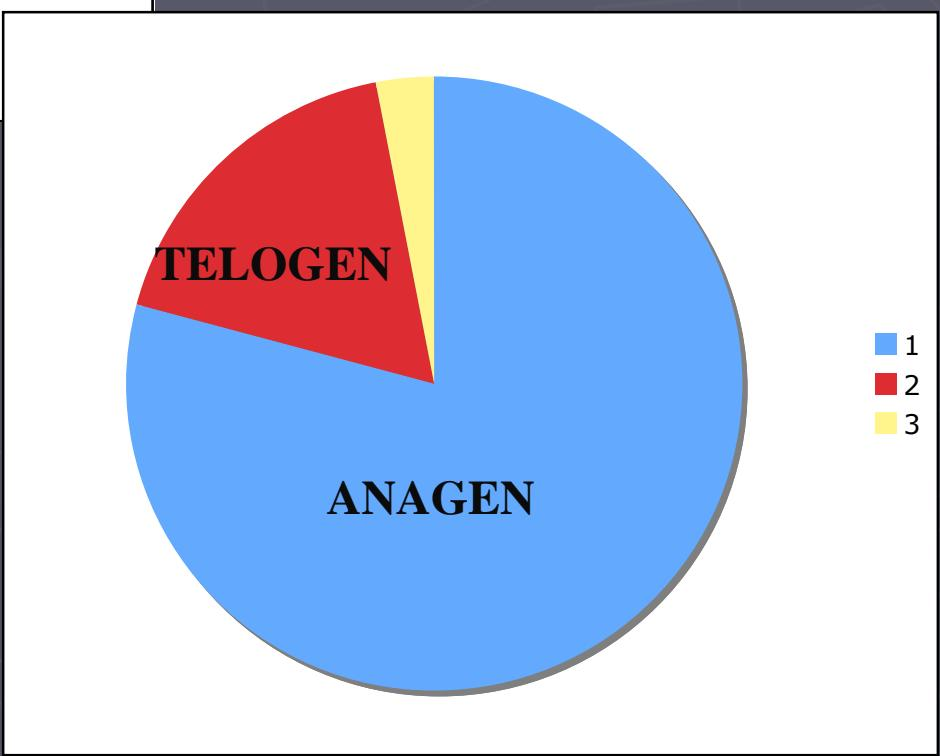

- 1
- 2
- 3



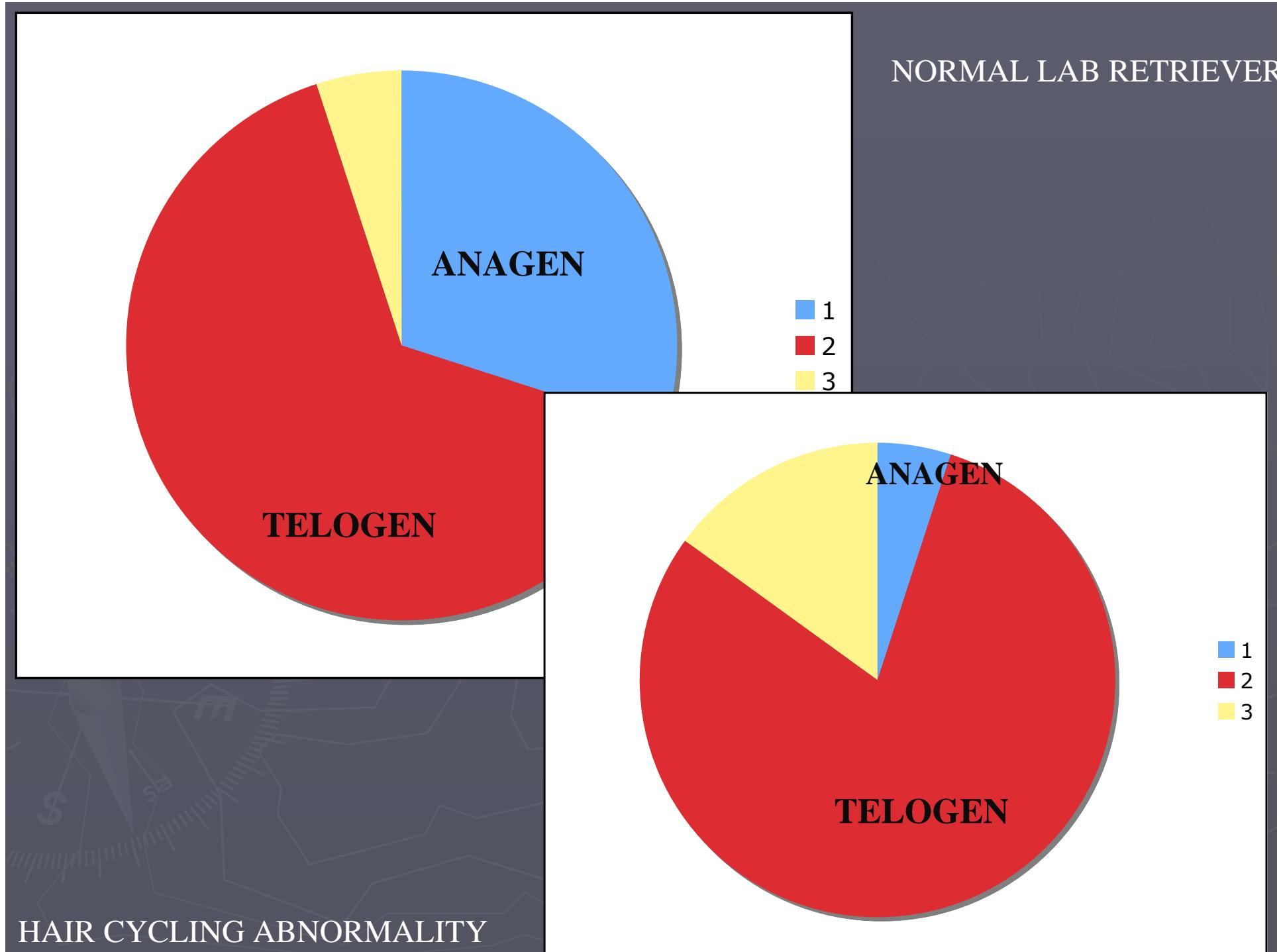

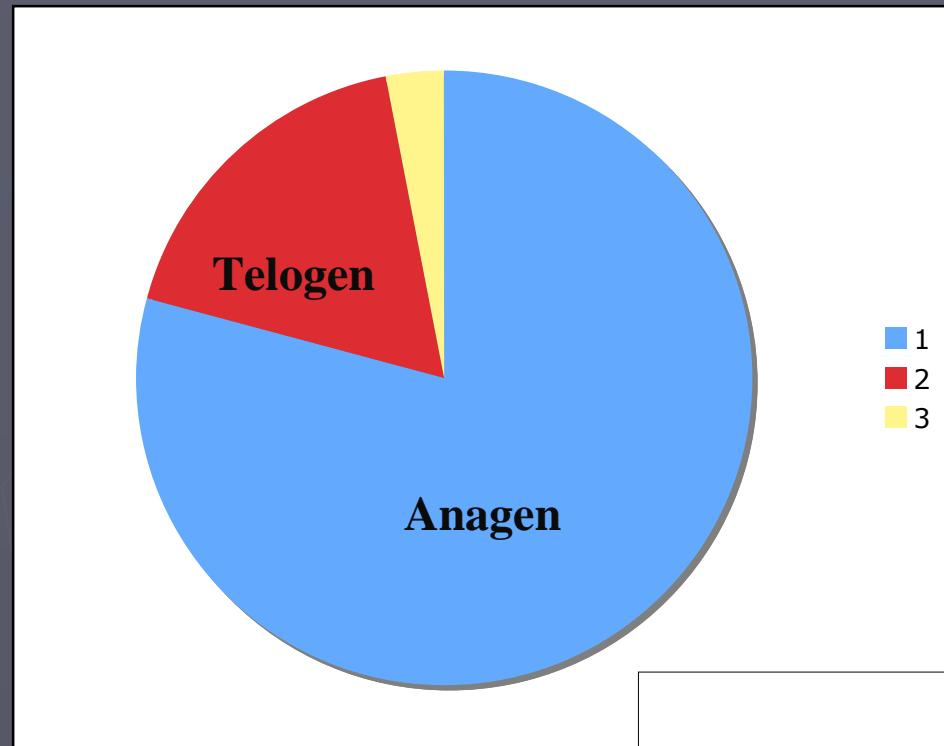

NORMAL POODLE



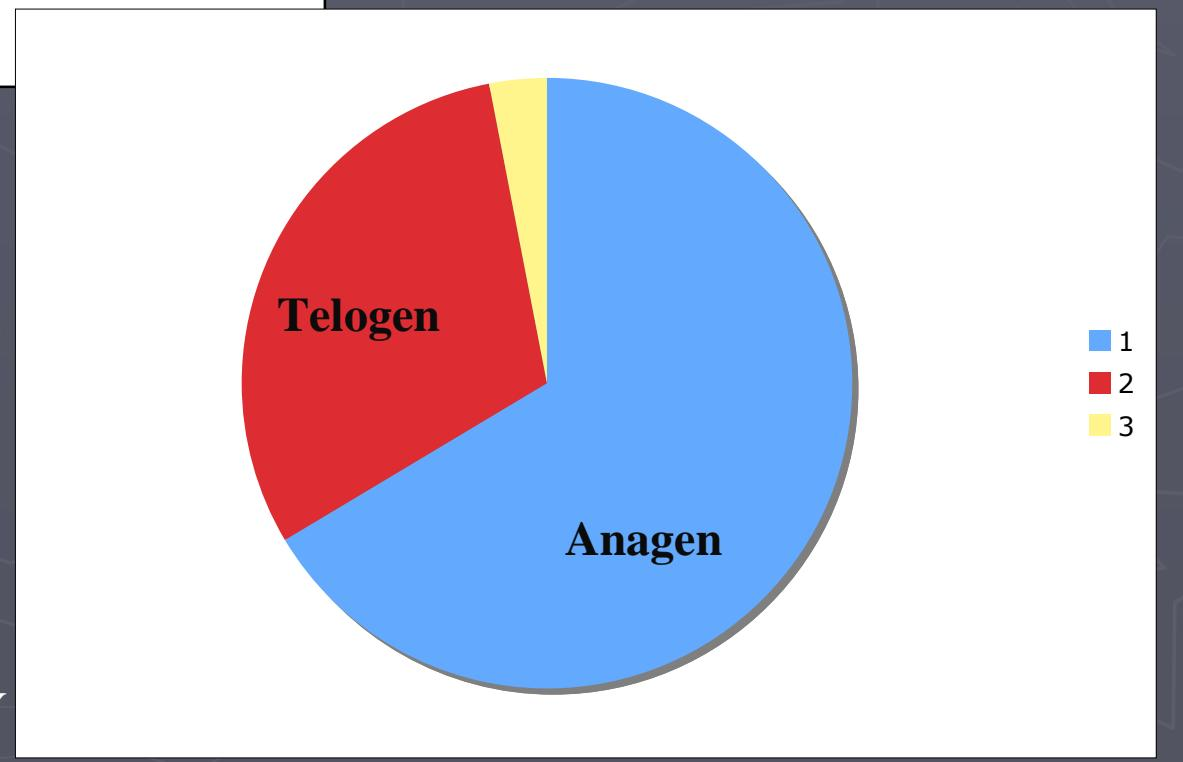

HAIR CYCLING ABNORMALITY

# Hair Cycling Disorders





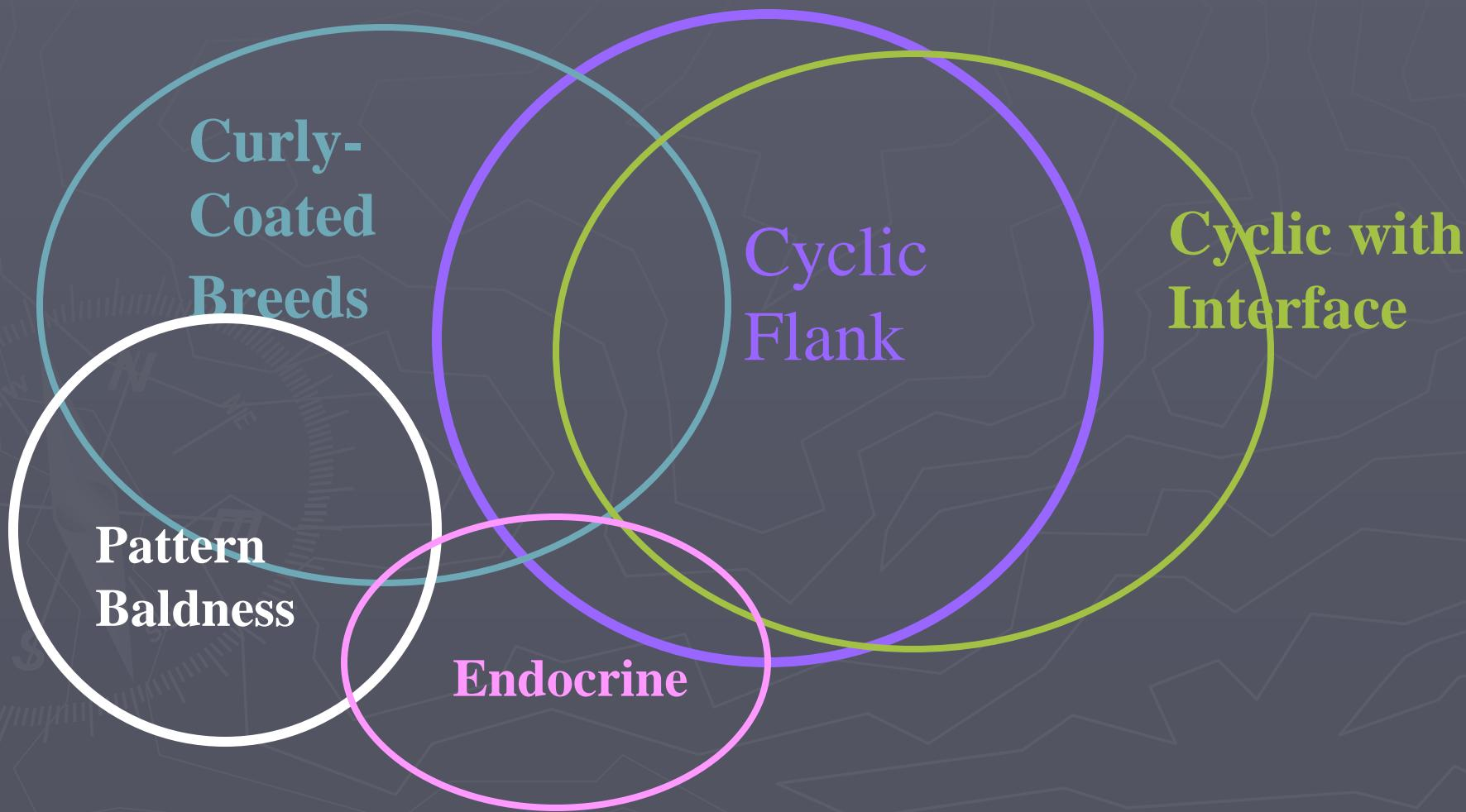

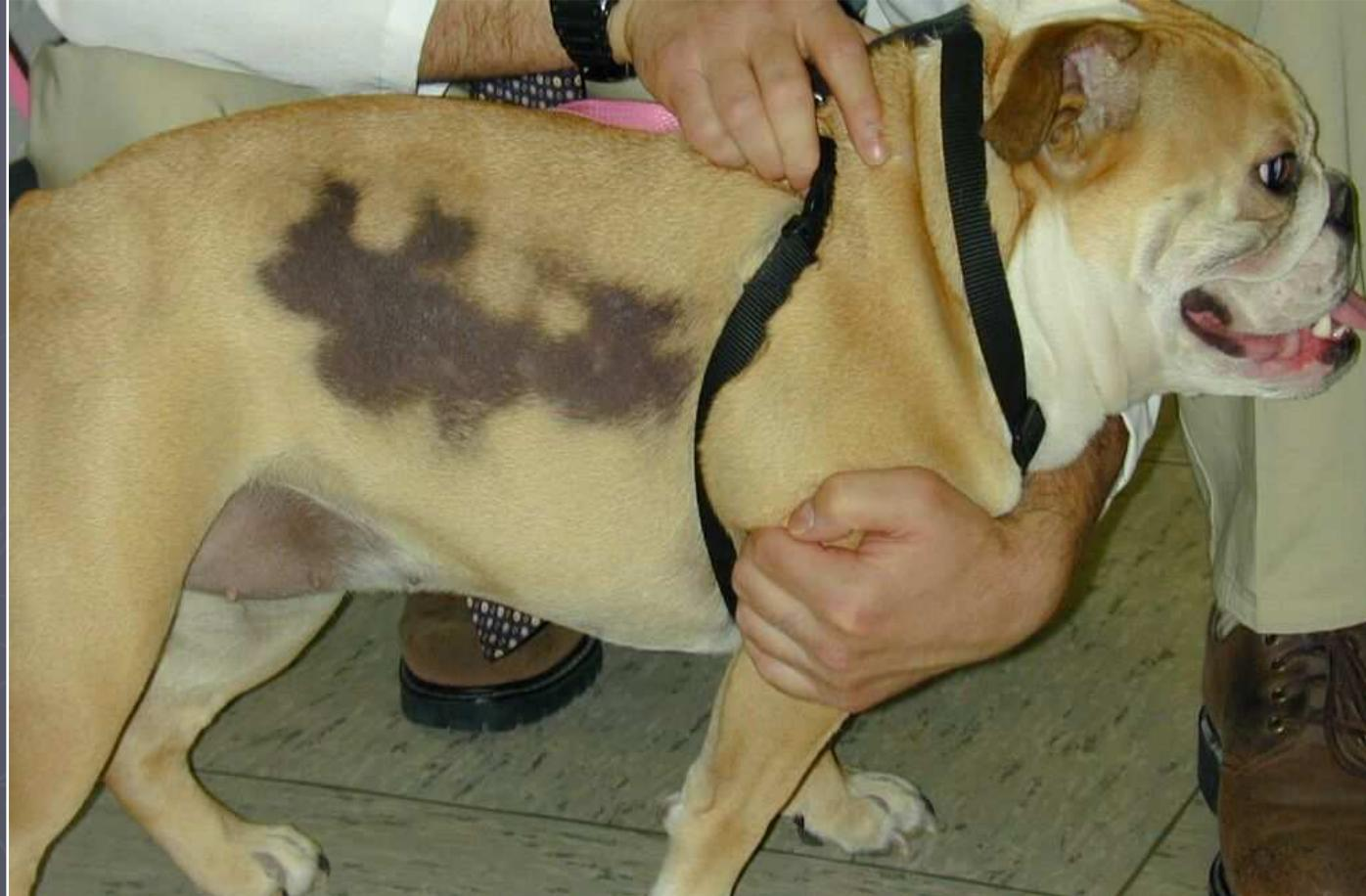

Cyclic flank alopecia



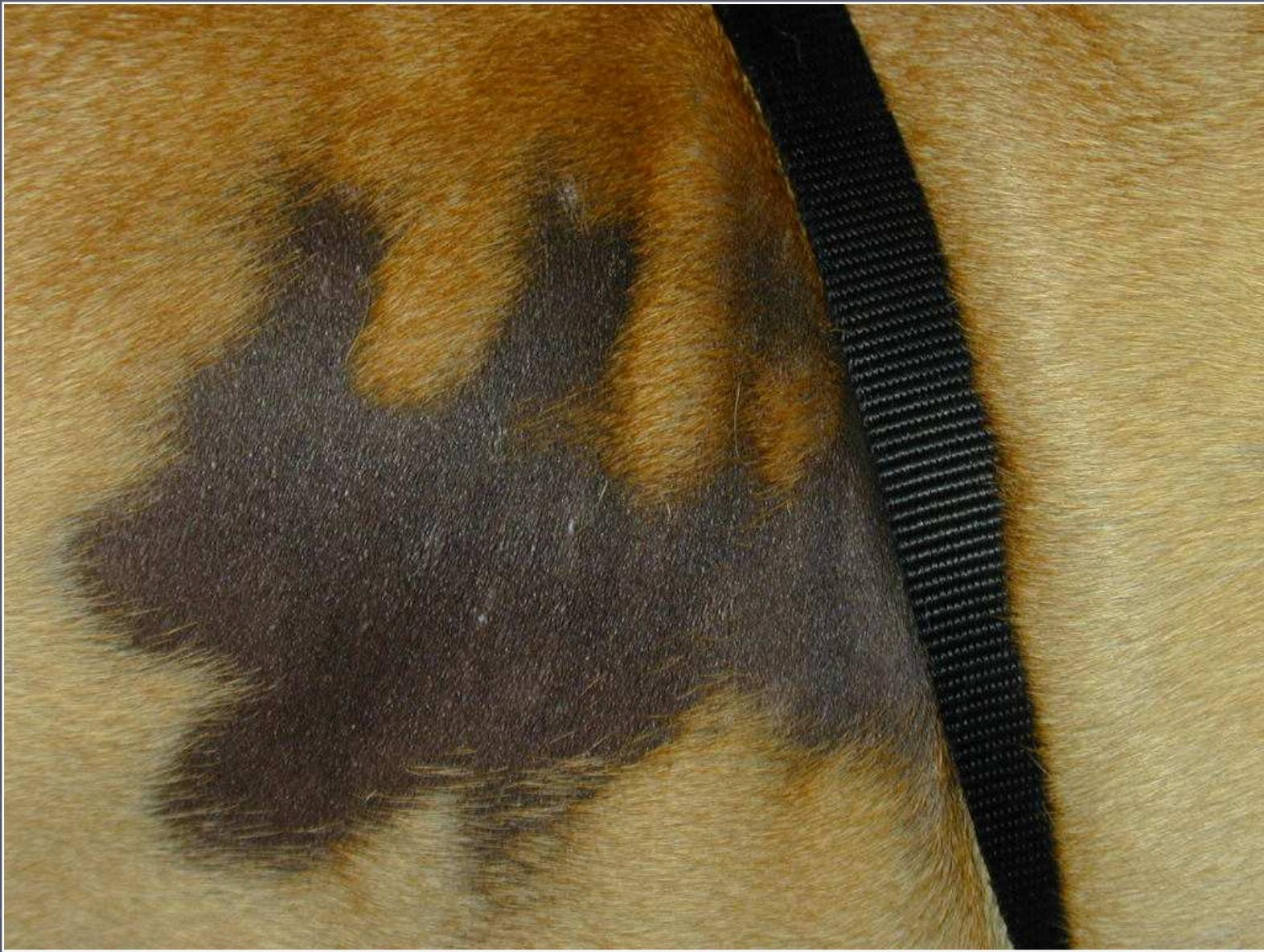

Cyclic flank alopecia