

DIAGNOSTIC EXERCISE

Contributor:

Milton M. McAllister, DVM, PhD, D-ACVP

University of Adelaide

milton.mcallister@adelaide.edu.au

Ph: 8 8313 7820

History

One of several emaciated adult black-faced Suffolk ewes from a ranch in Wyoming, USA.





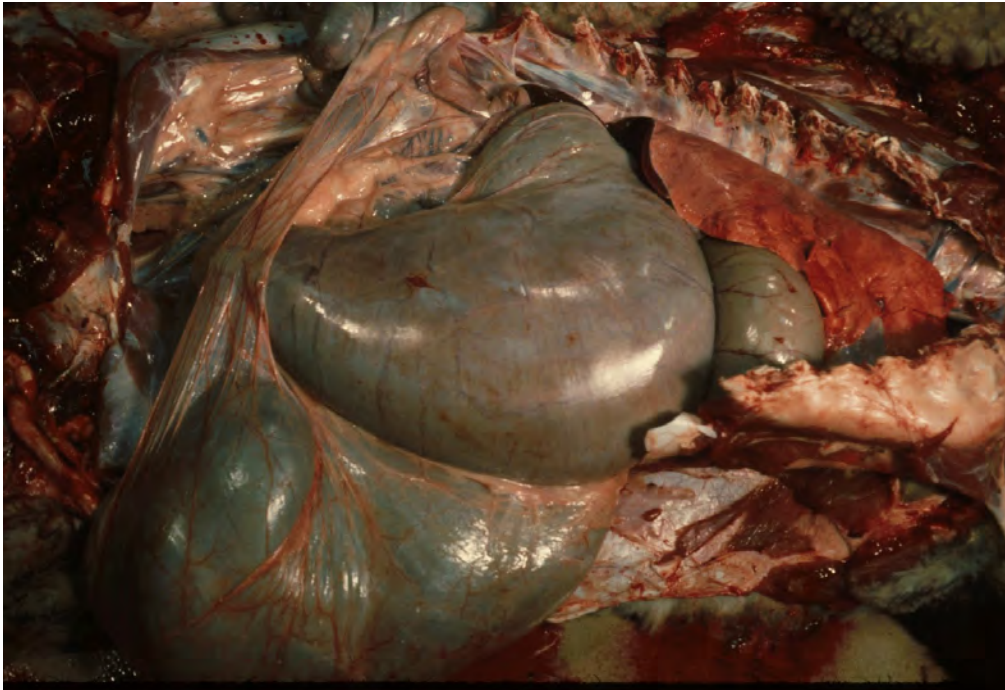

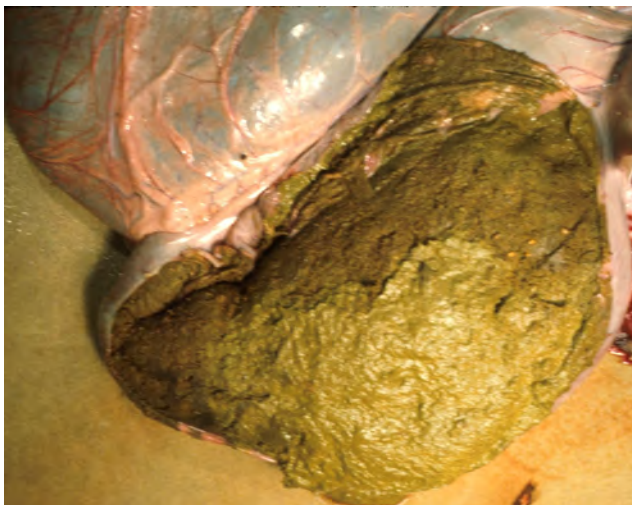

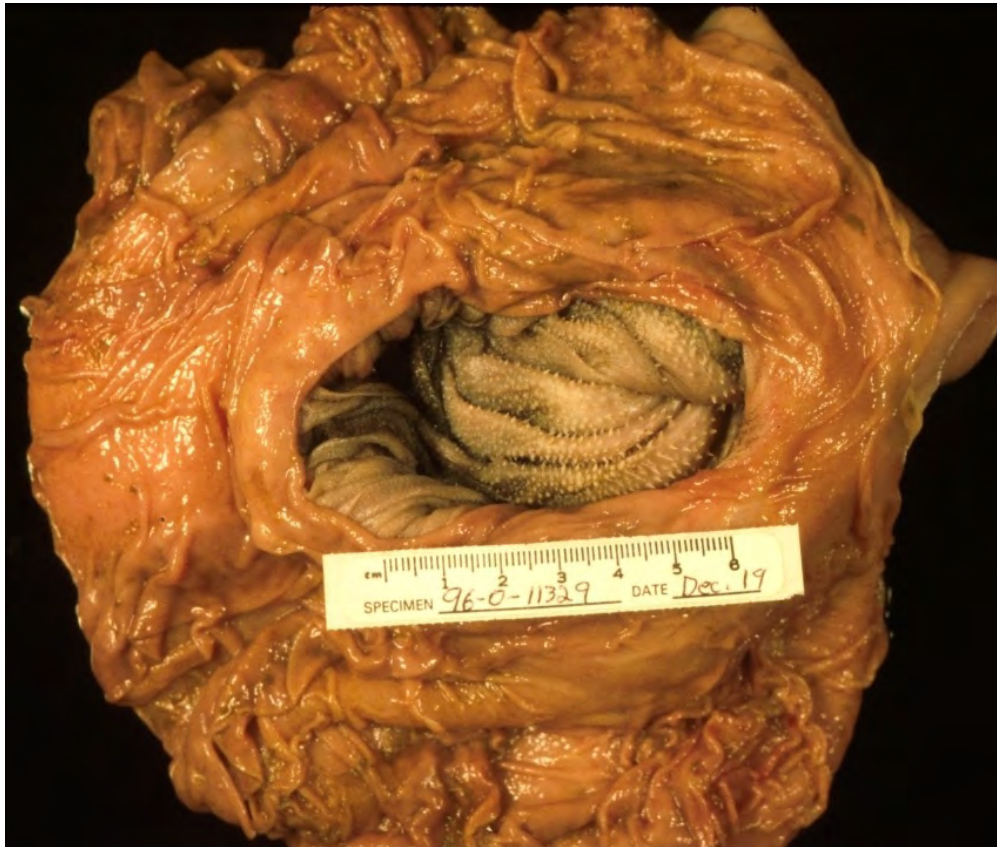

1. Morphological diagnoses
2. Name the disease
3. What structures should be specifically targeted for histopathologic evaluation?