

**History:**

Incidental finding in a mature mongrel *ex* local pound; necropsy dissection class. No history.



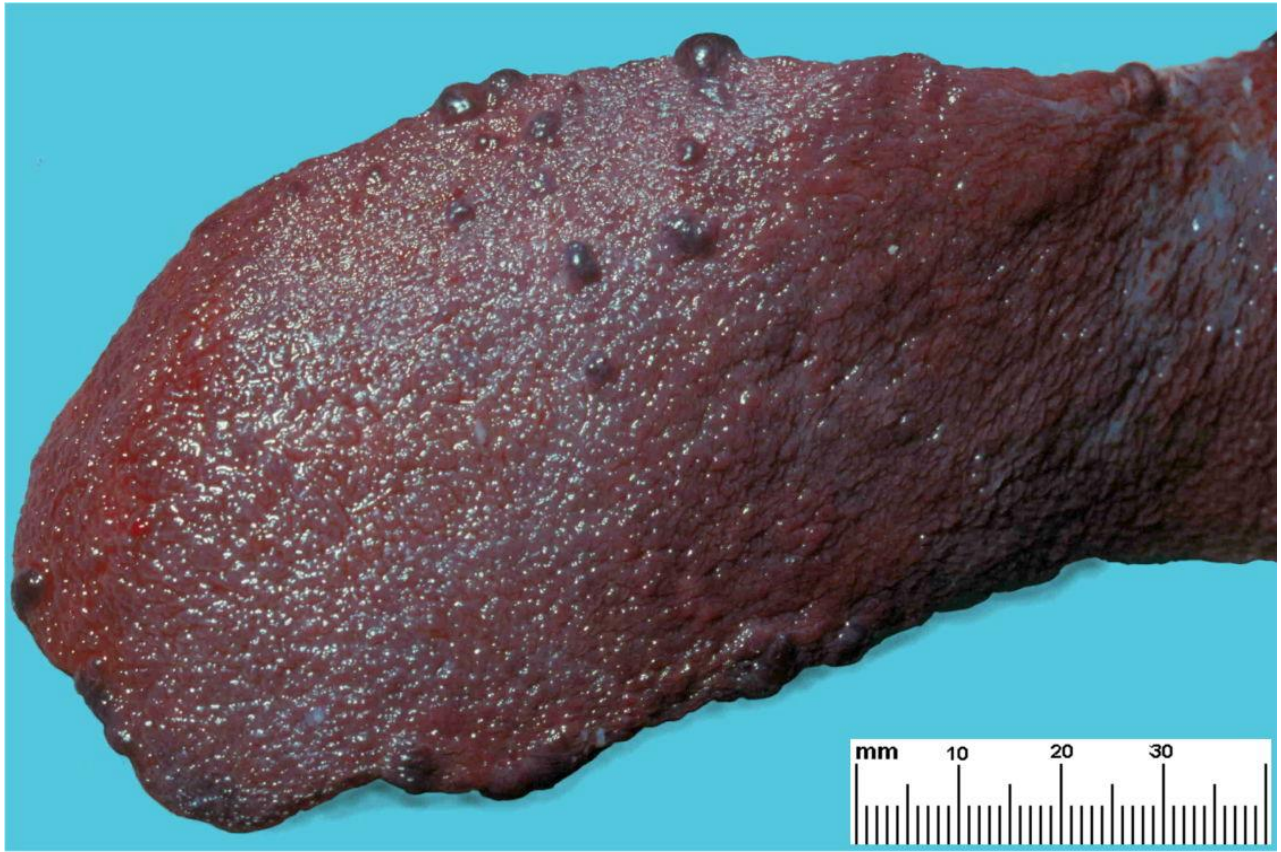

1. Describe the abnormalities.
2. What basic disease process/es might be present?
3. Pathological diagnosis (give other possibilities in order of preference)?
4. Suggest possible cause/s.

As with previous exercises, I will circulate a description and discussion of this case in a couple of weeks, via the Members login pages of the ASVP website <http://www.asvp.asn.au/>

Please advise me at [roger-kelly@aapt.net.au](mailto:roger-kelly@aapt.net.au) if you have any discussion about this case.

*If anyone wishes to provide a diagnostic case, please contact me if you need advice about image requirements.*