

Panniculitis

- Trauma
- Foreign body
- Infectious- must rule-out
- Rarely autoimmune
- Often idiopathic and sterile

“Teddy”

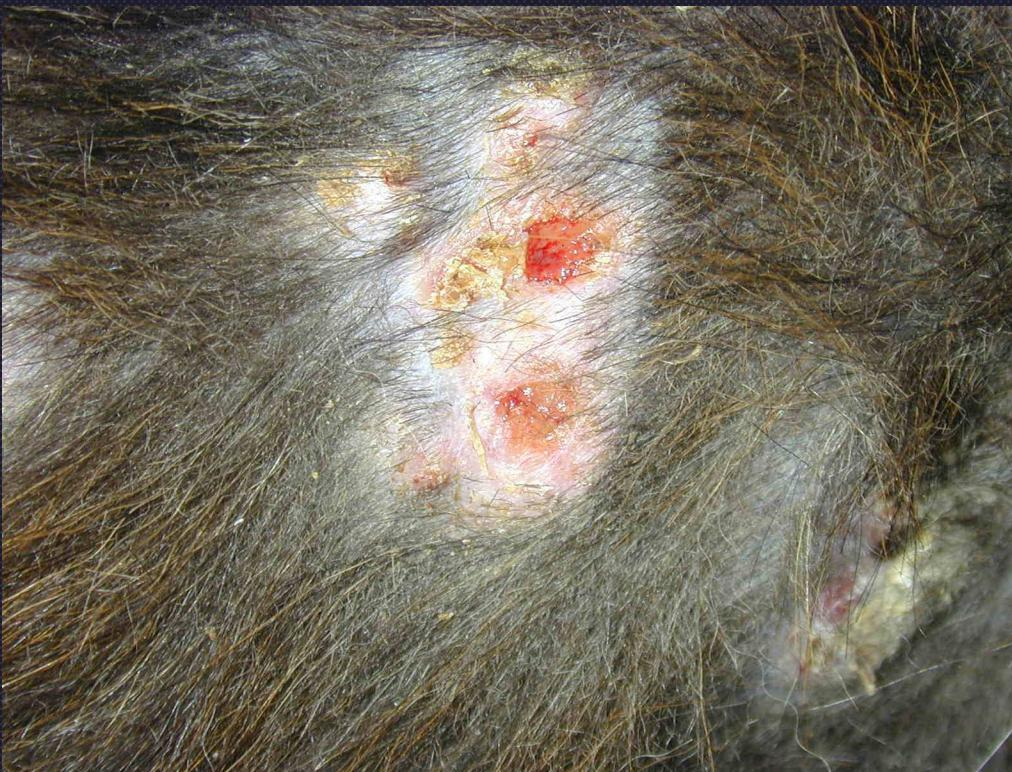

Nodule which drains “oily” exudate
Nodular panniculitis

Idiopathic nodular panniculitis
Special stains and C/S negative

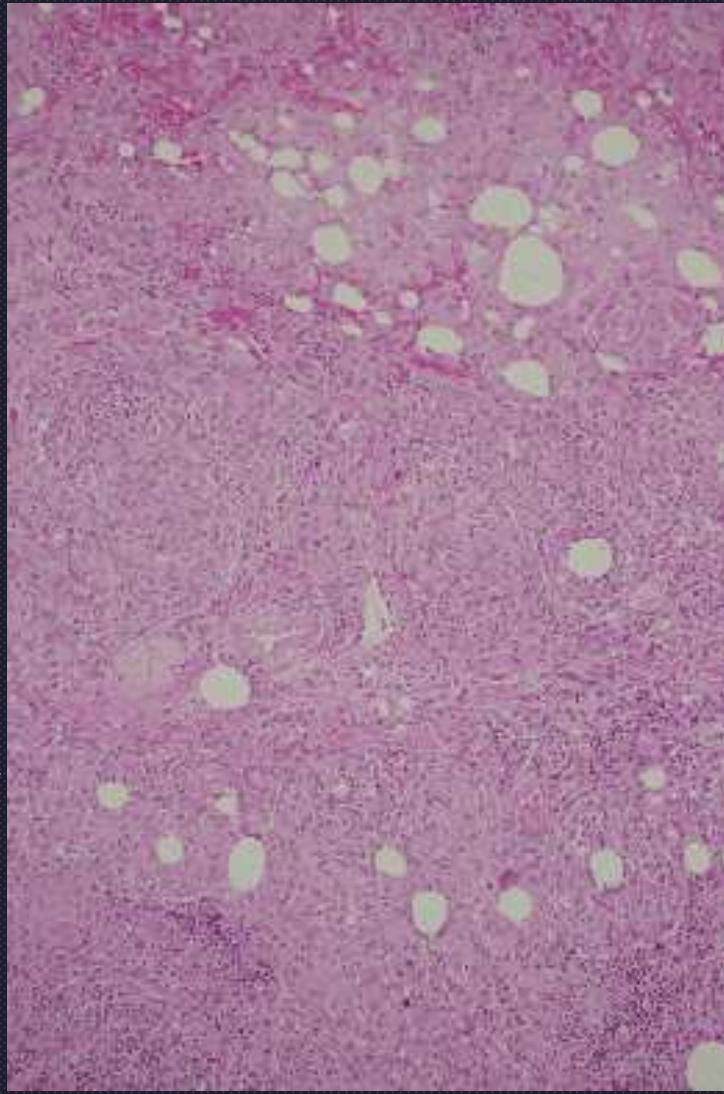

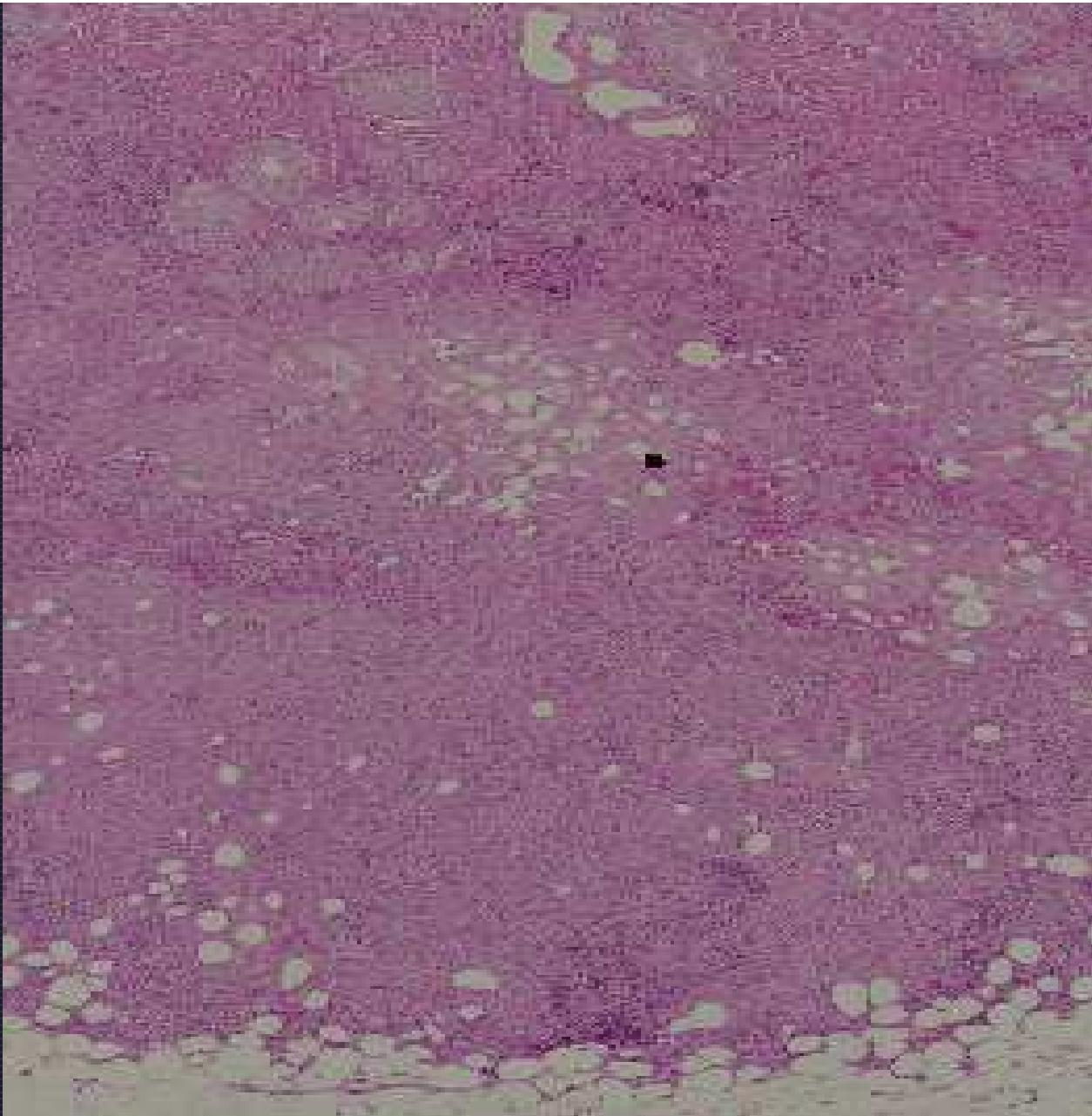

Idiopathic nodular panniculitis
Special stains and C/S negative



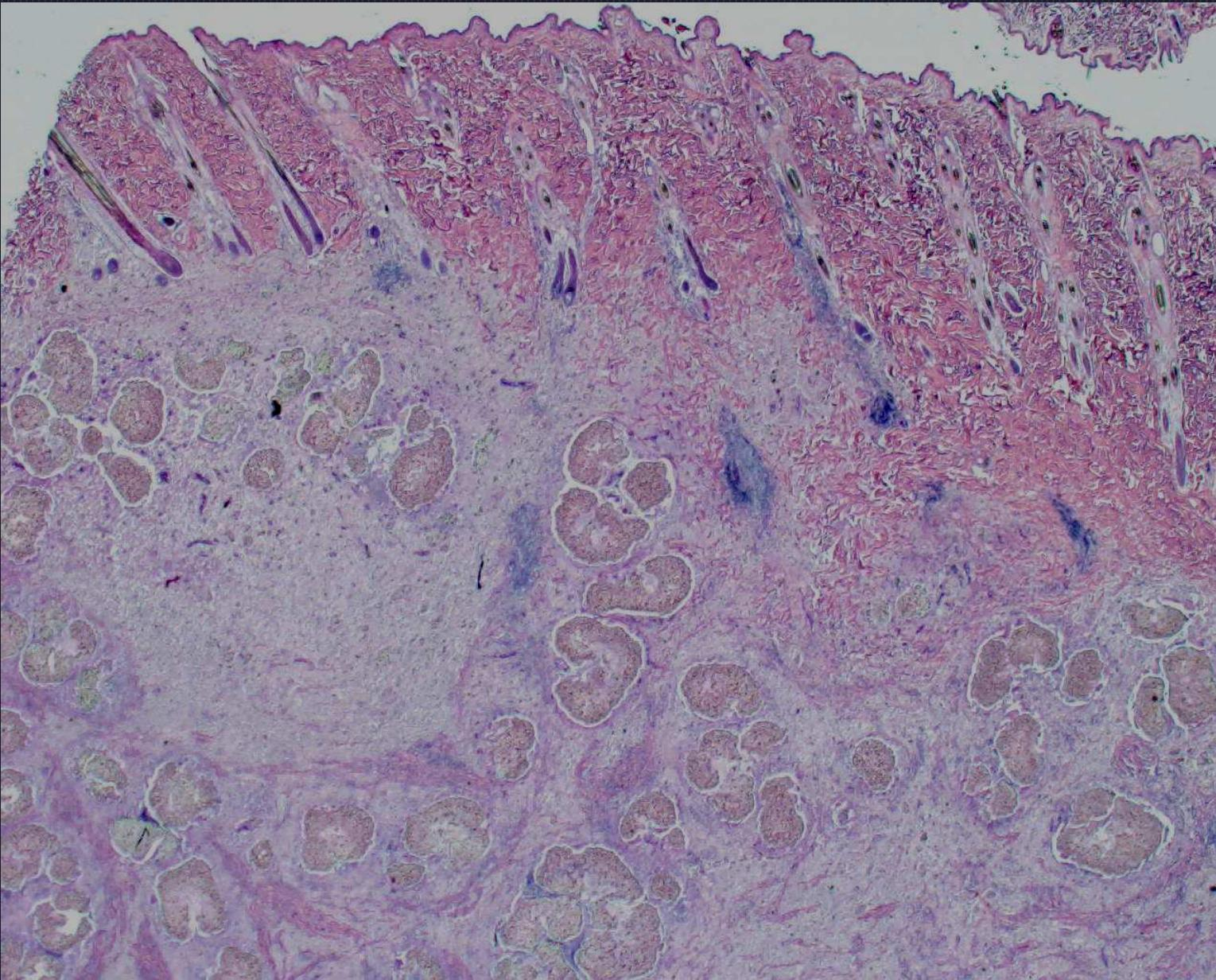

Dermatophyte pseudomycetoma

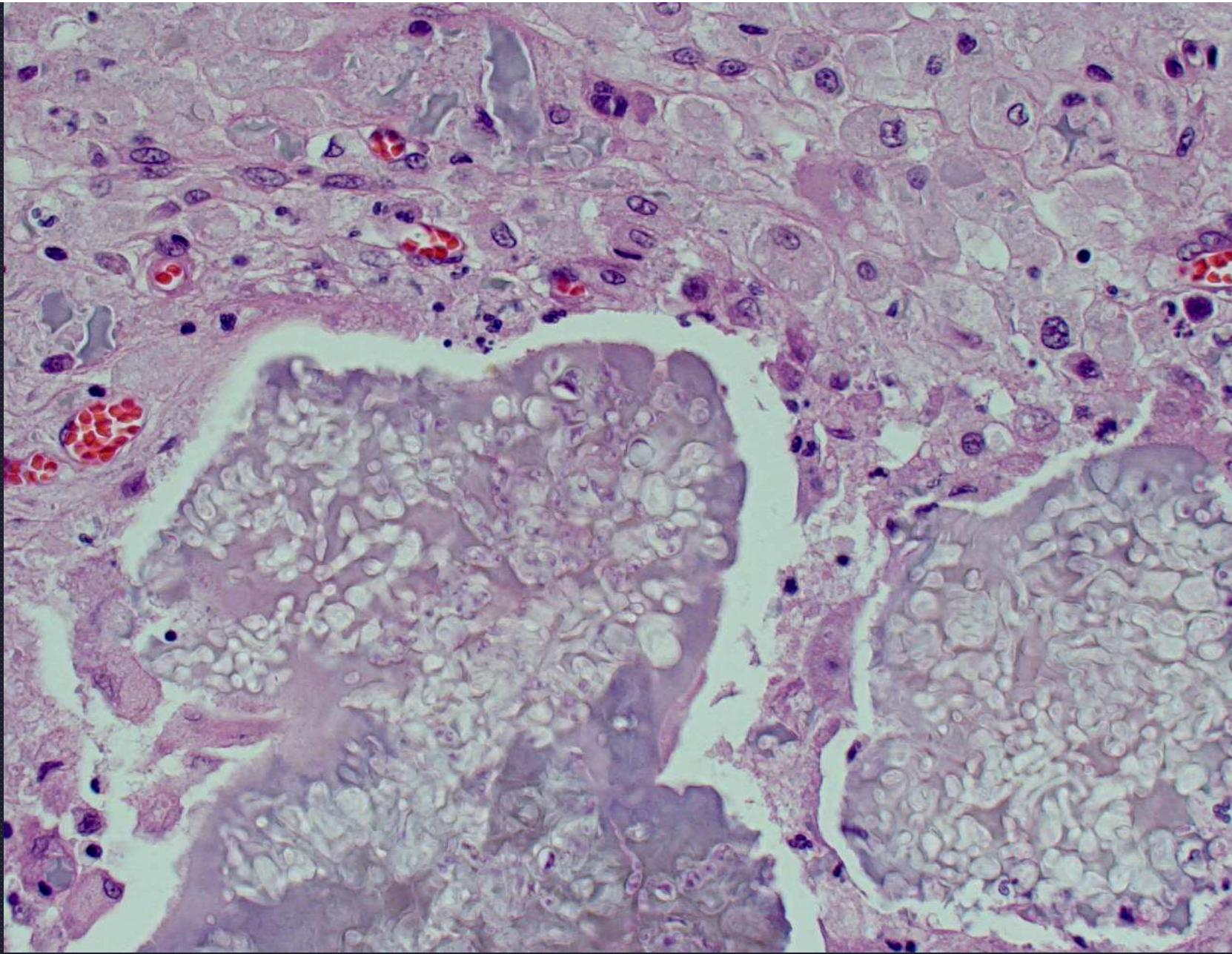

Dermatophyte
Pseudomycetoma



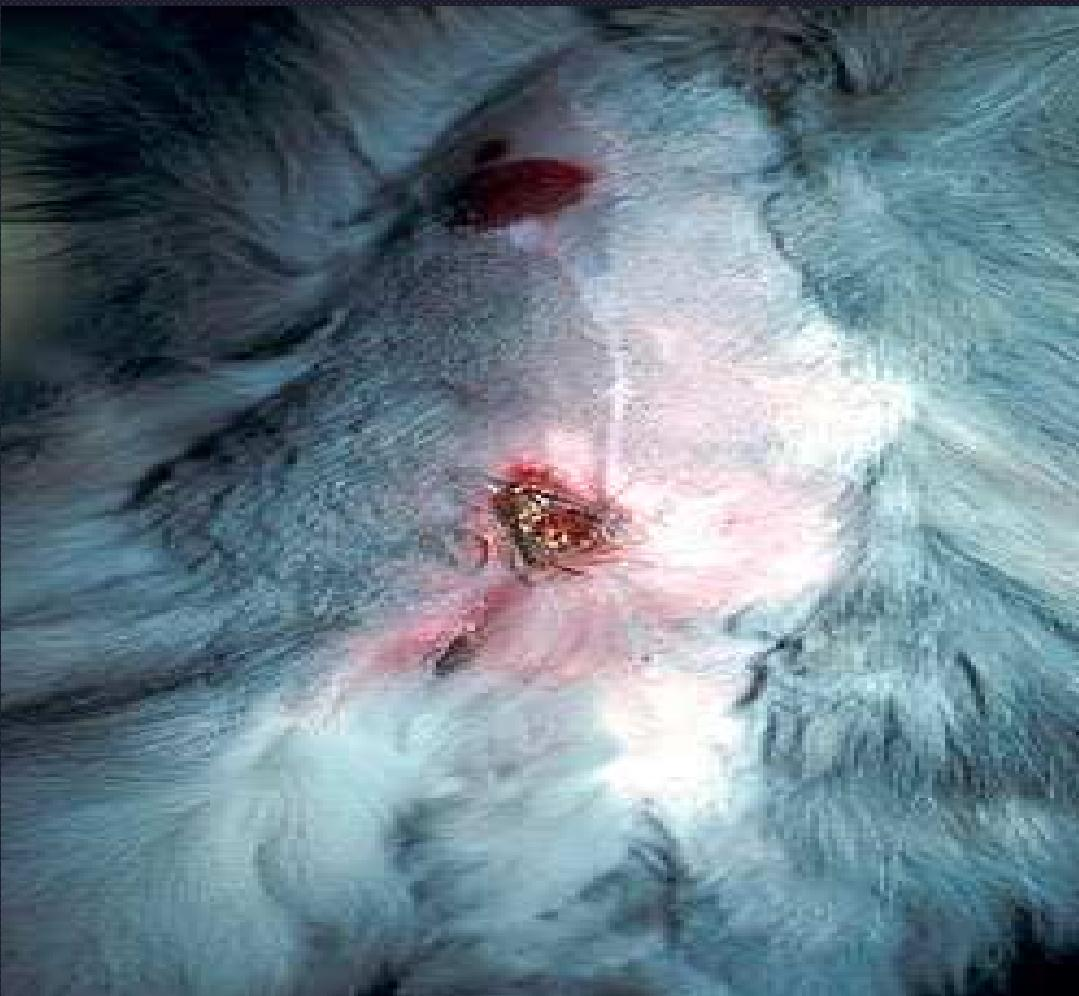

Dermatophyte pseudomycetoma

Mycetomas



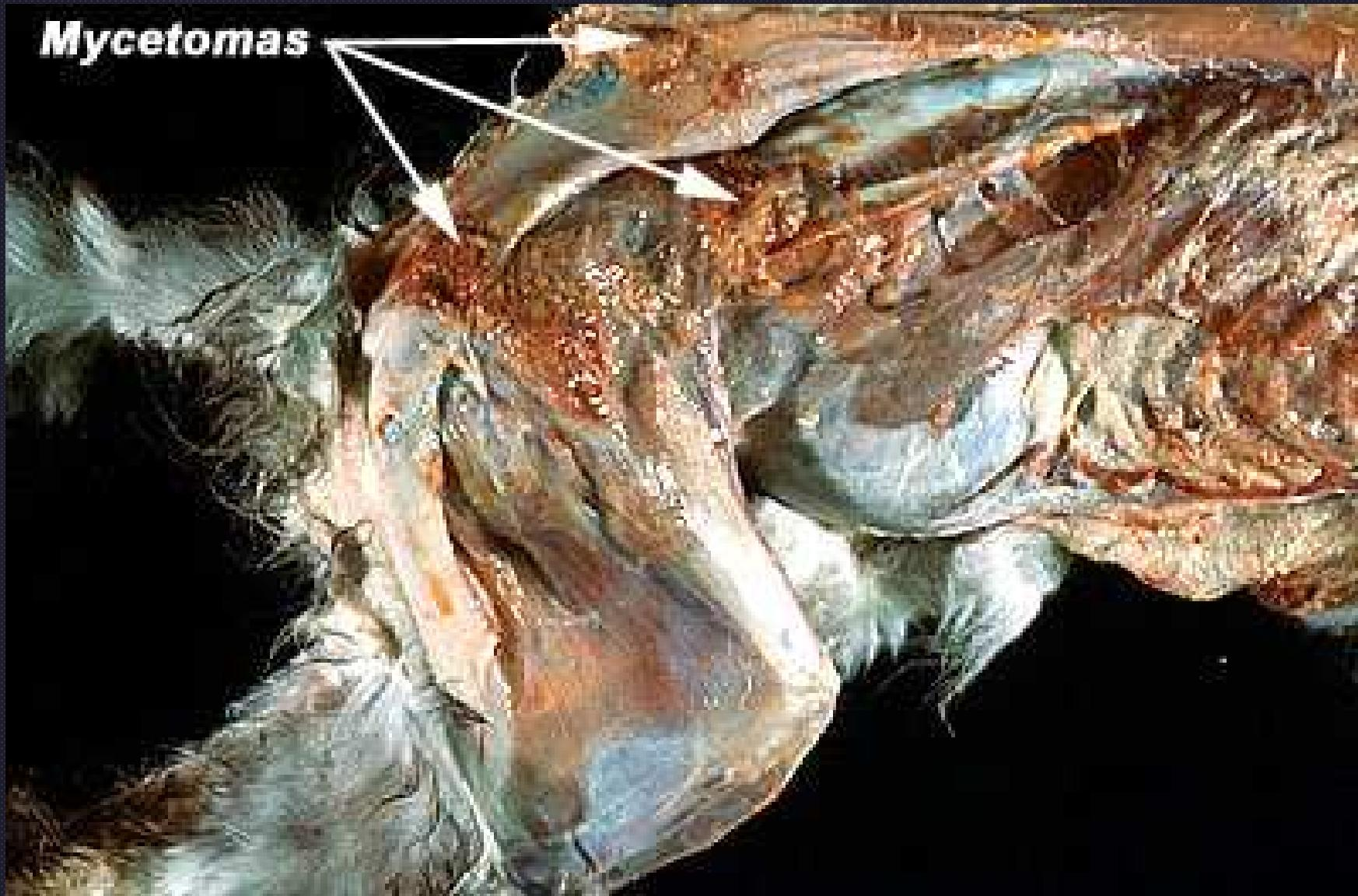

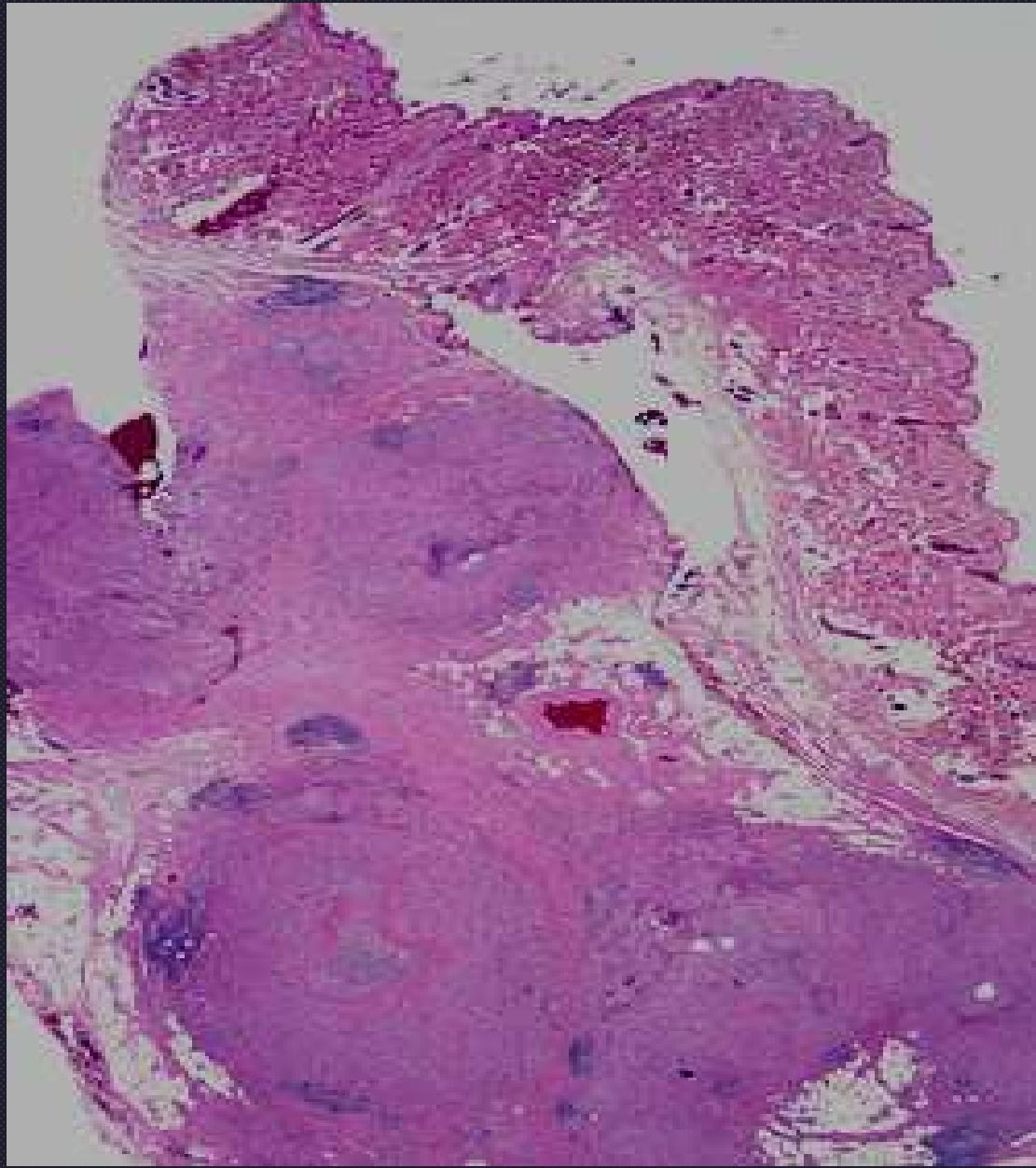

Nocardia



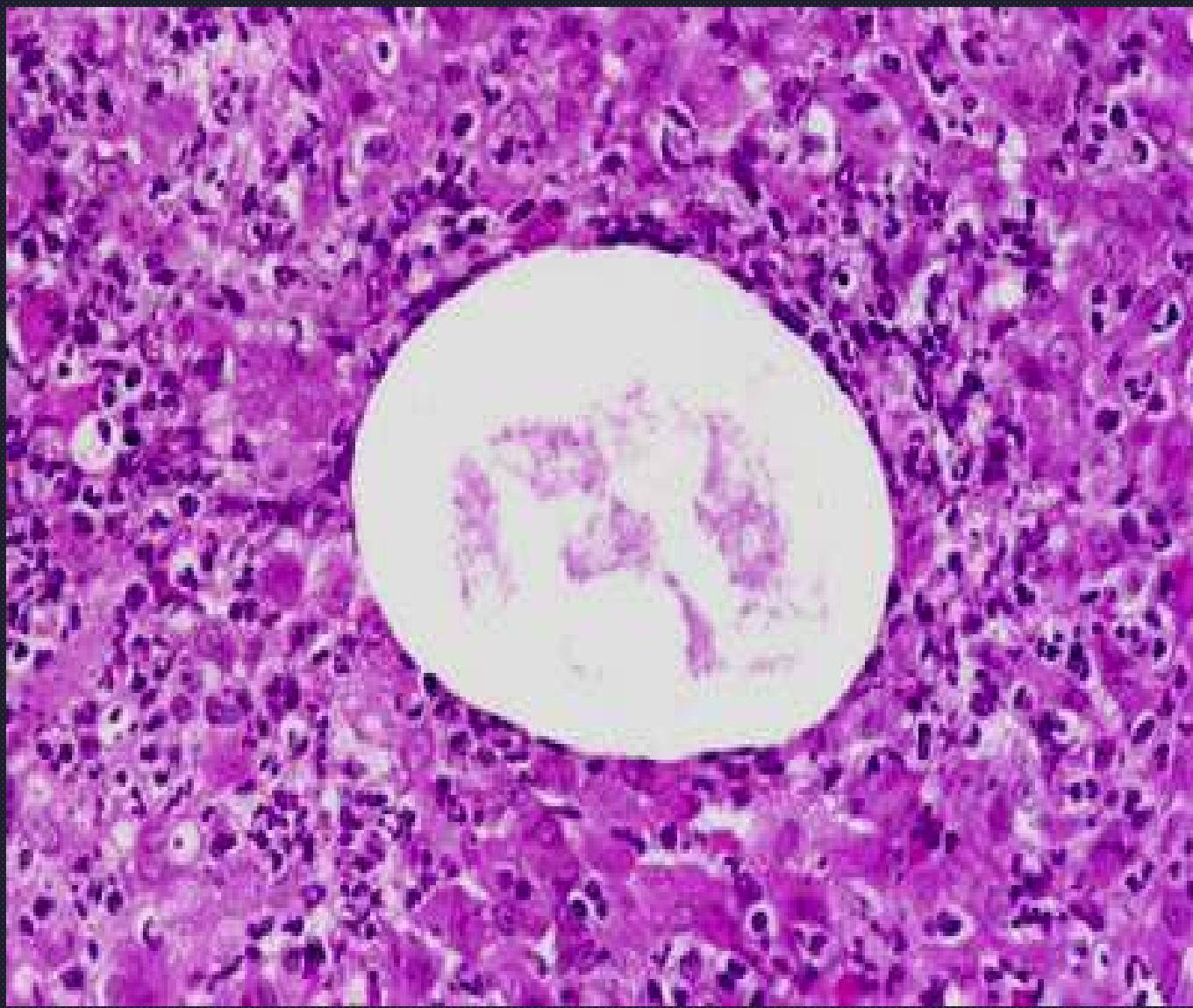

Nocardia

Nocardia sp.





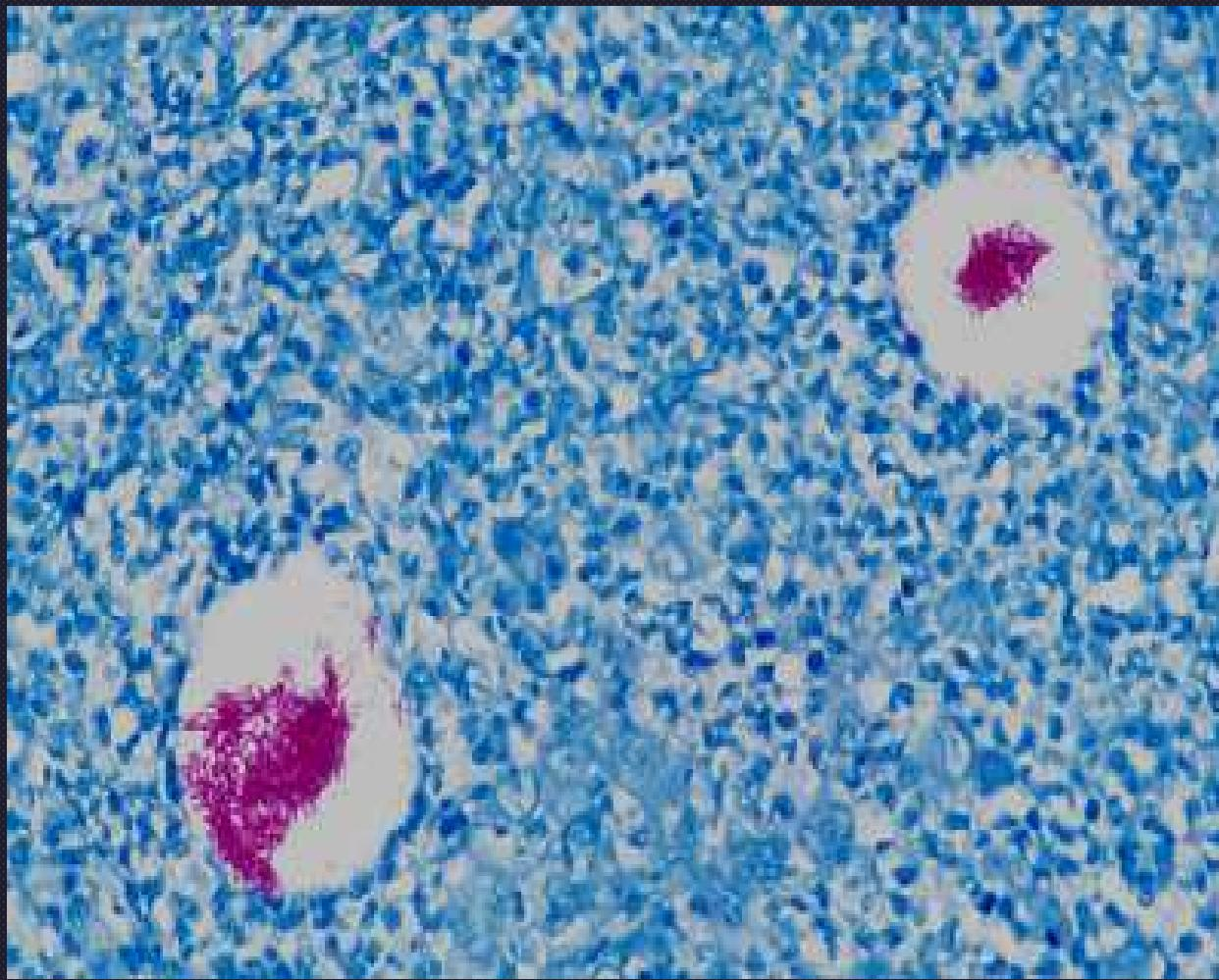

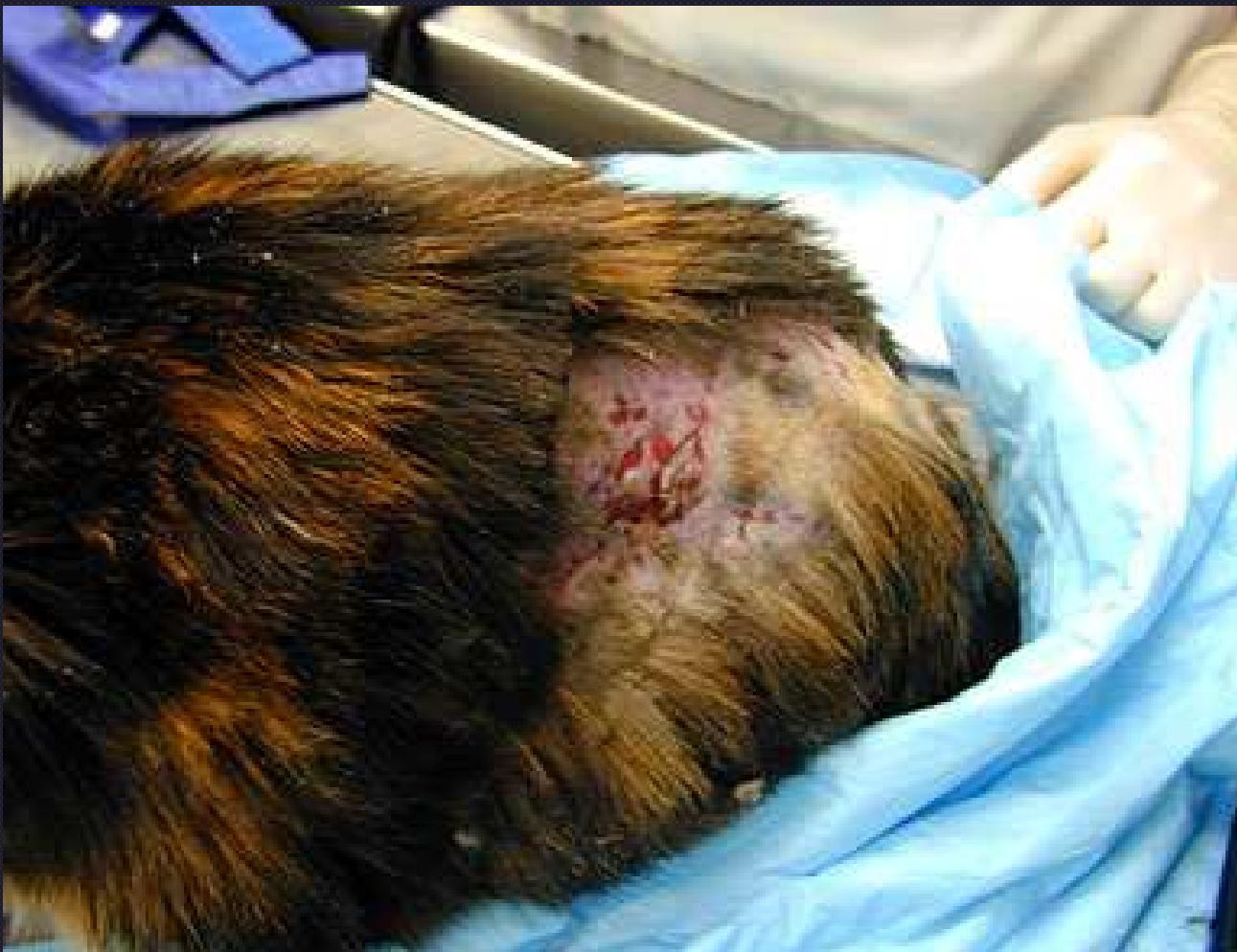

Nocardial infection



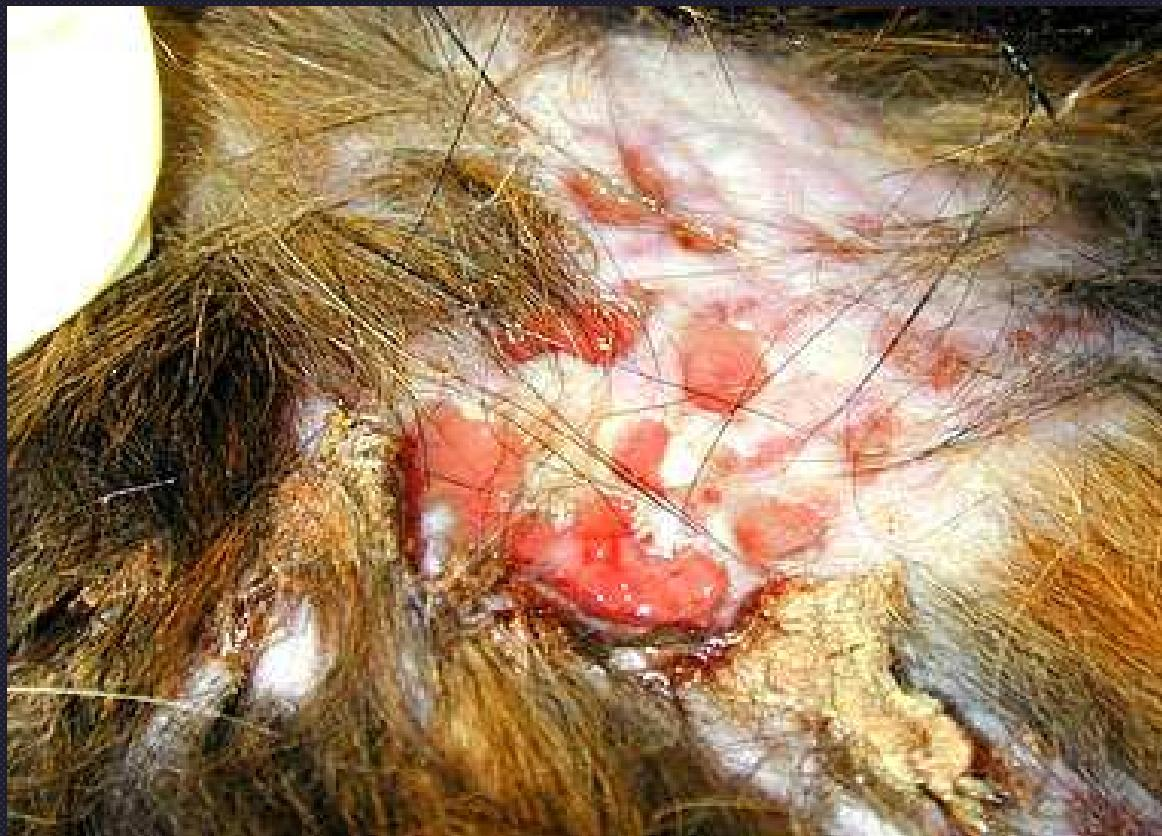

Nocardial infection

Atrophic Dermatoses

