



Juvenile cellulitis





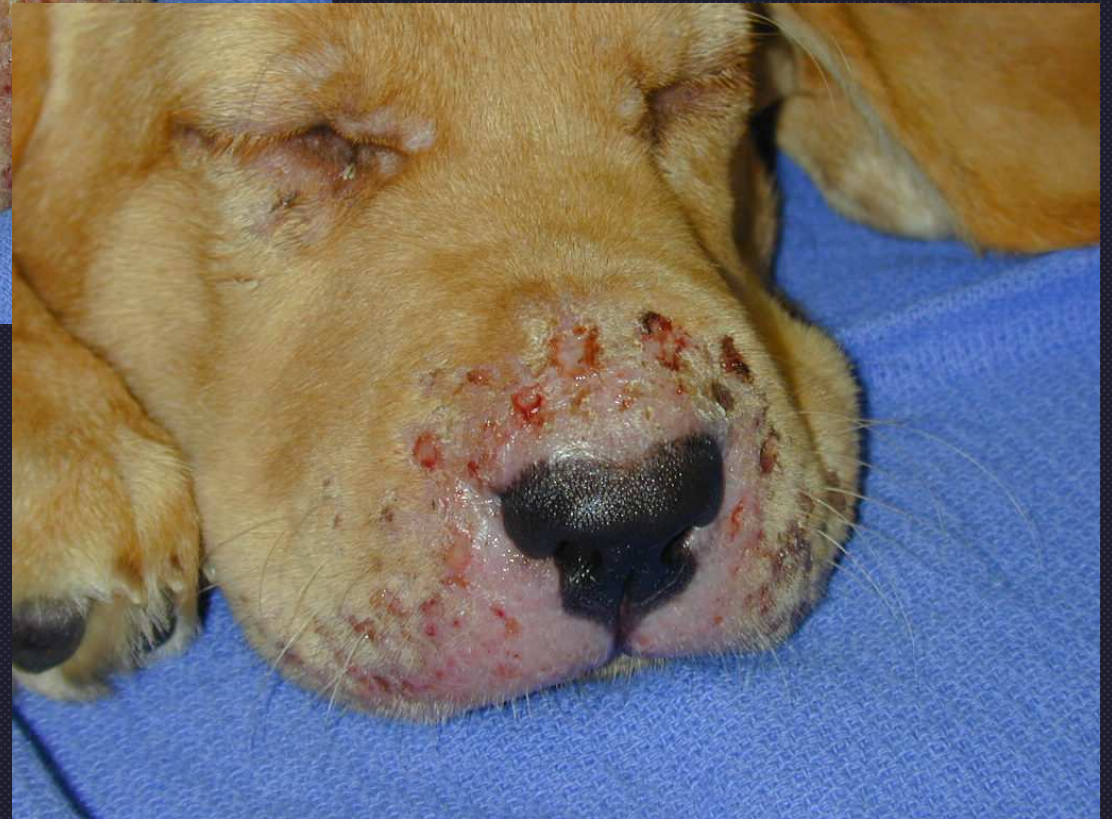

Juvenile cellulitis





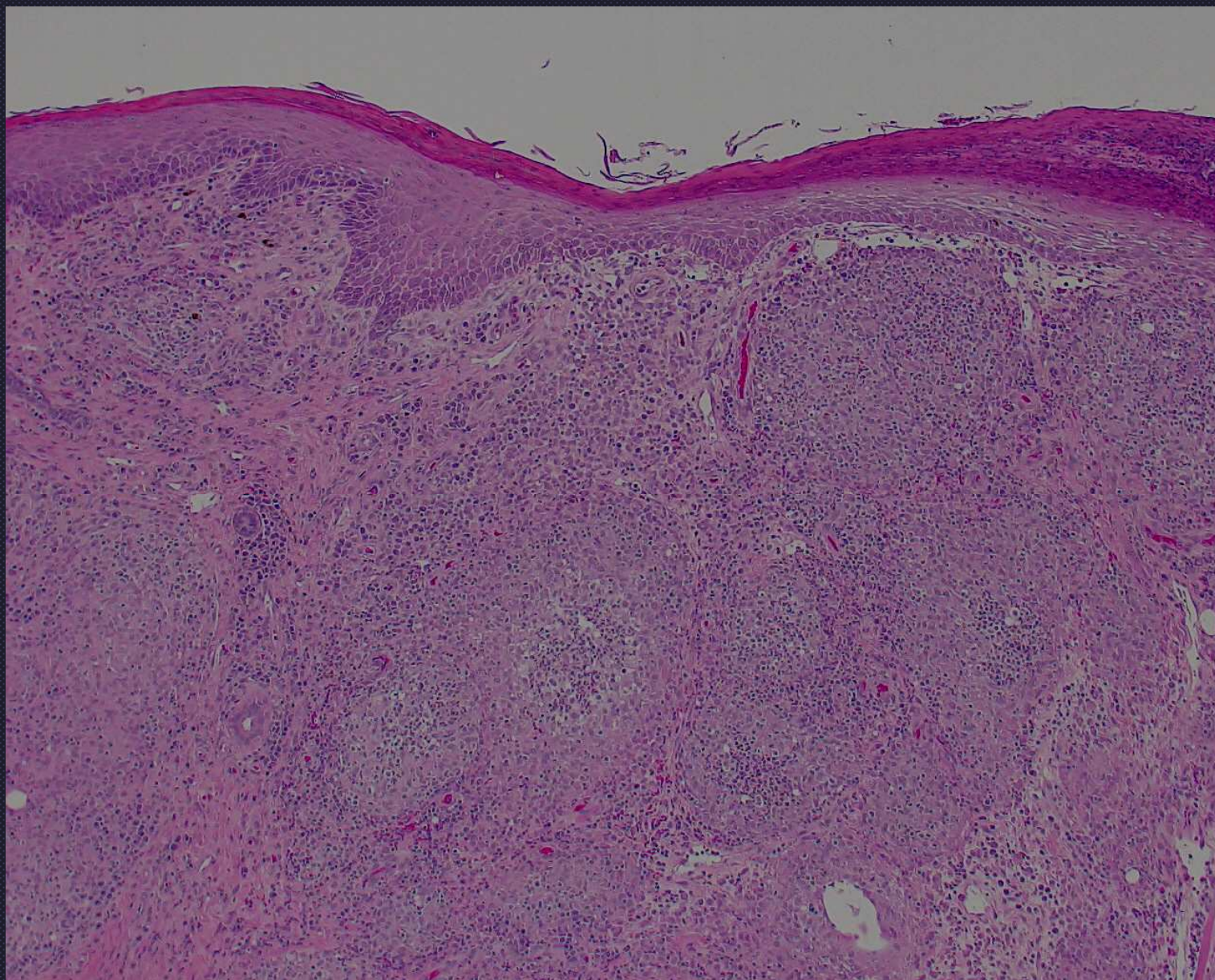

Juvenile cellulitis





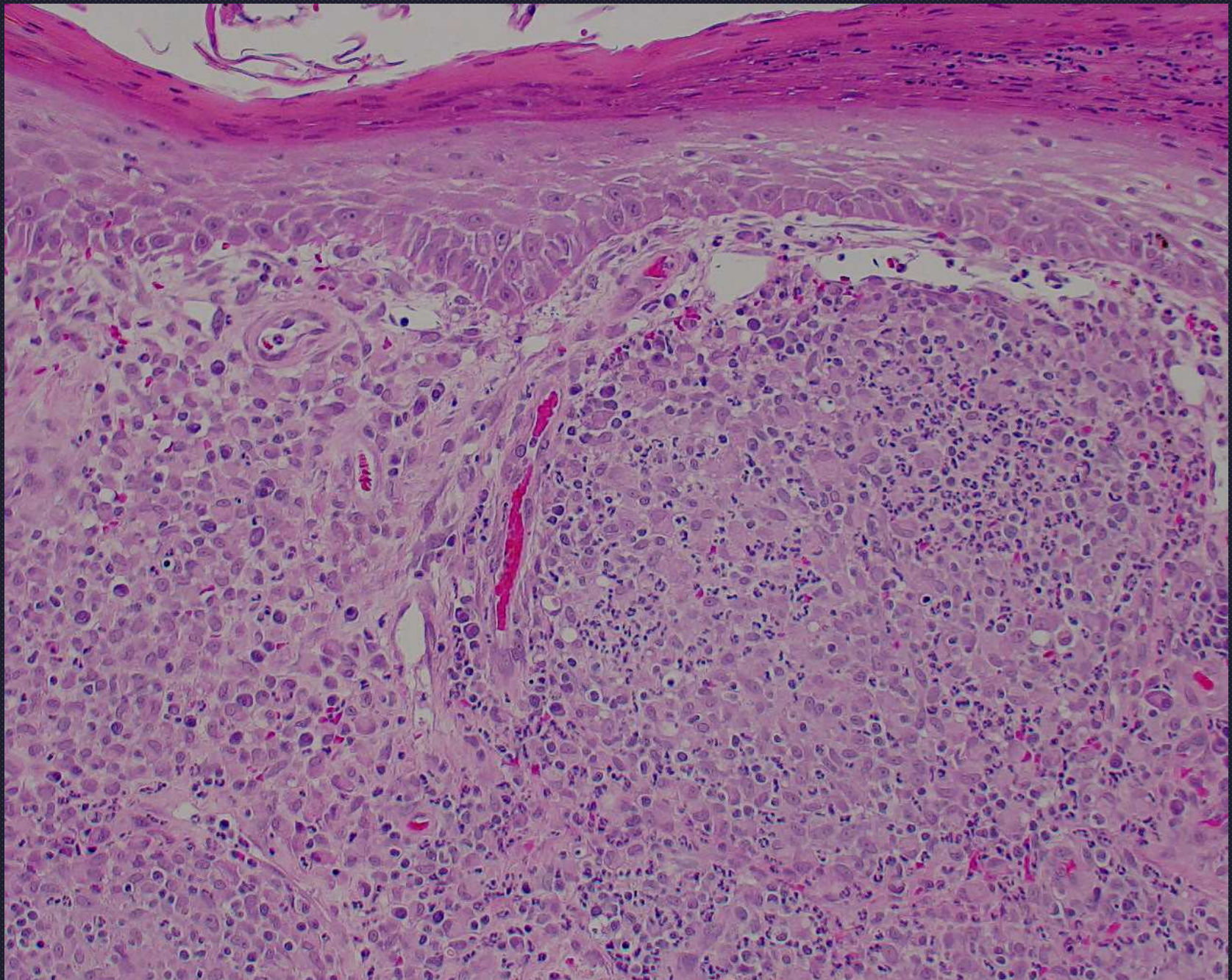

Juvenile cellulitis





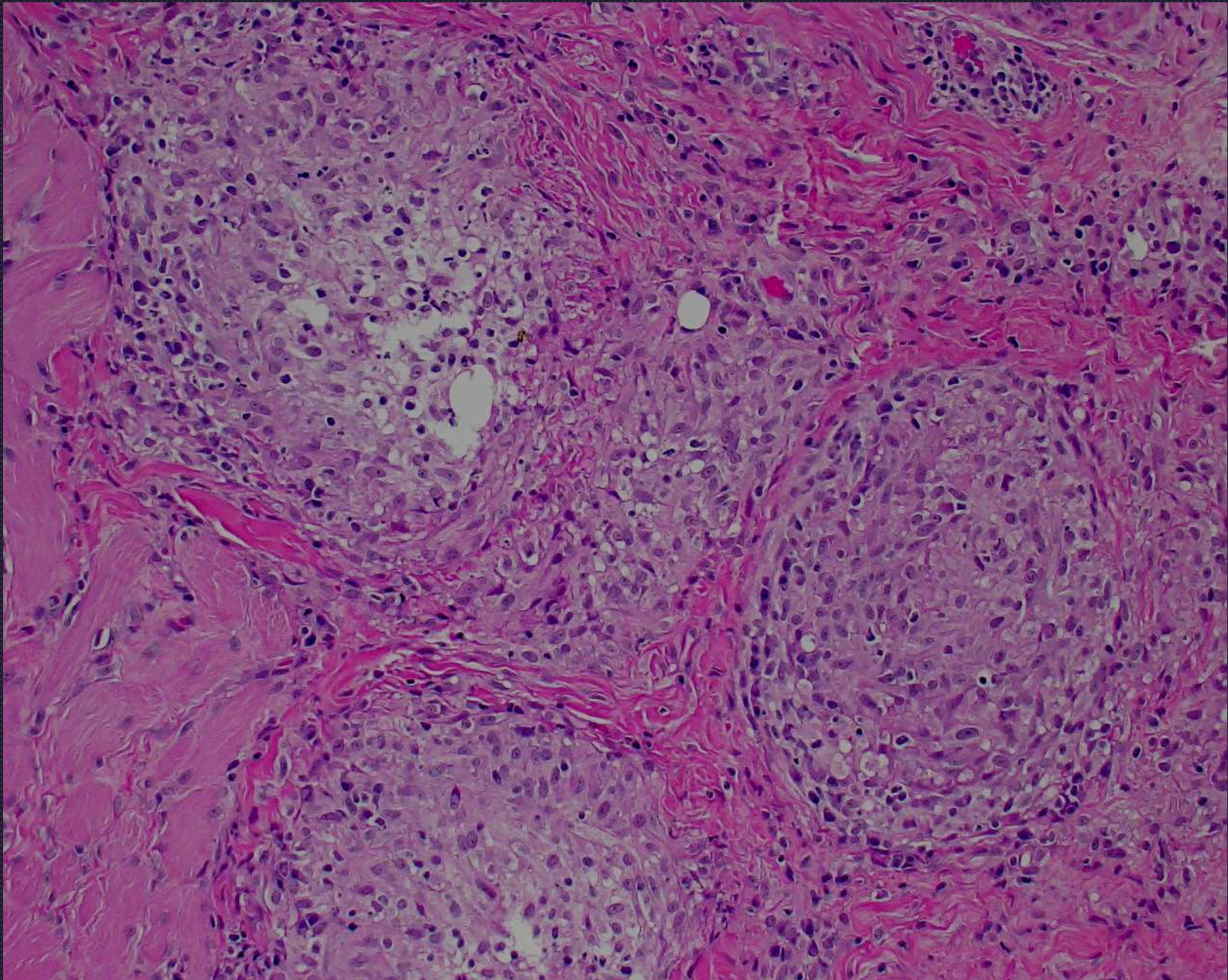

Juvenile cellulitis





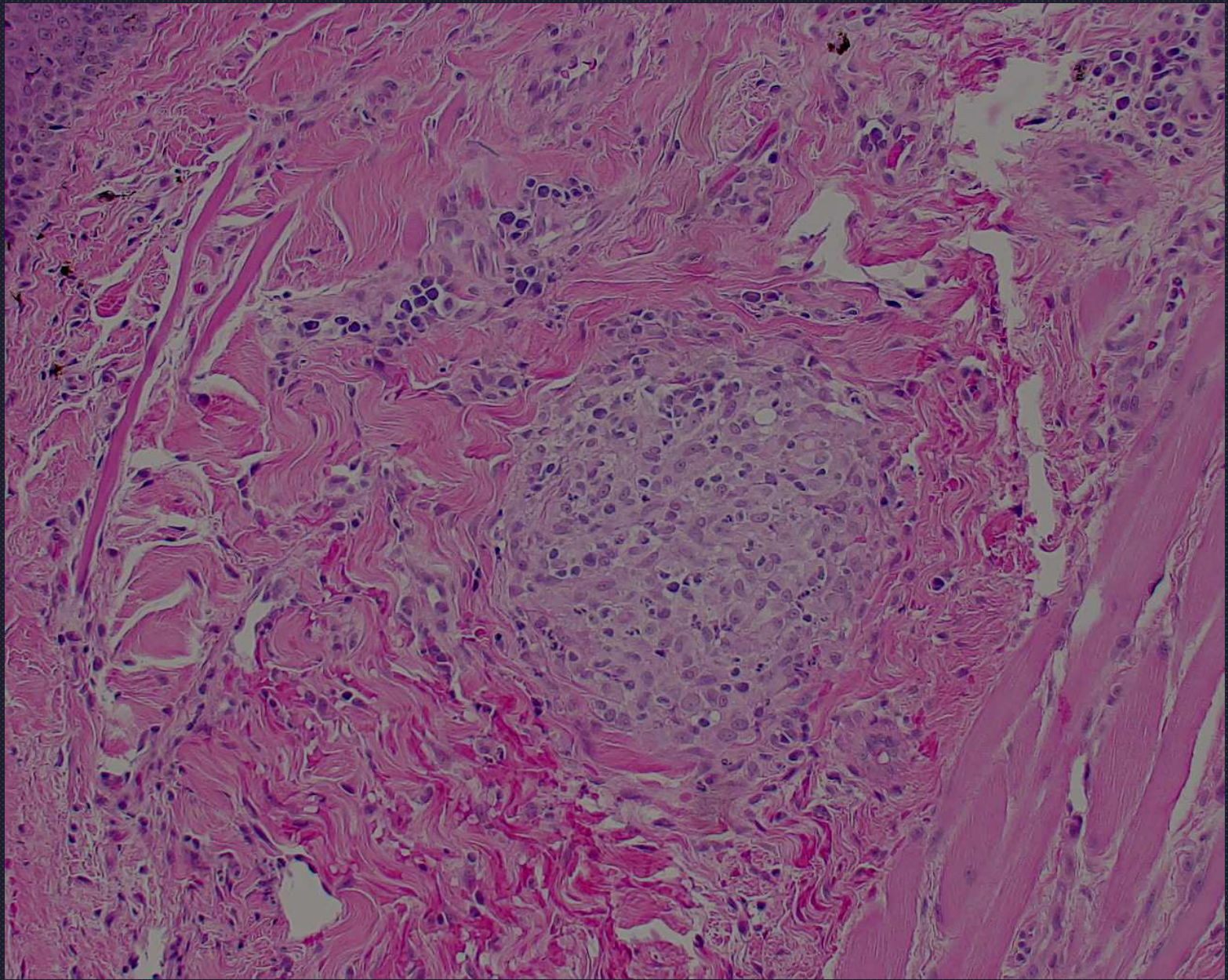

Juvenile cellulitis





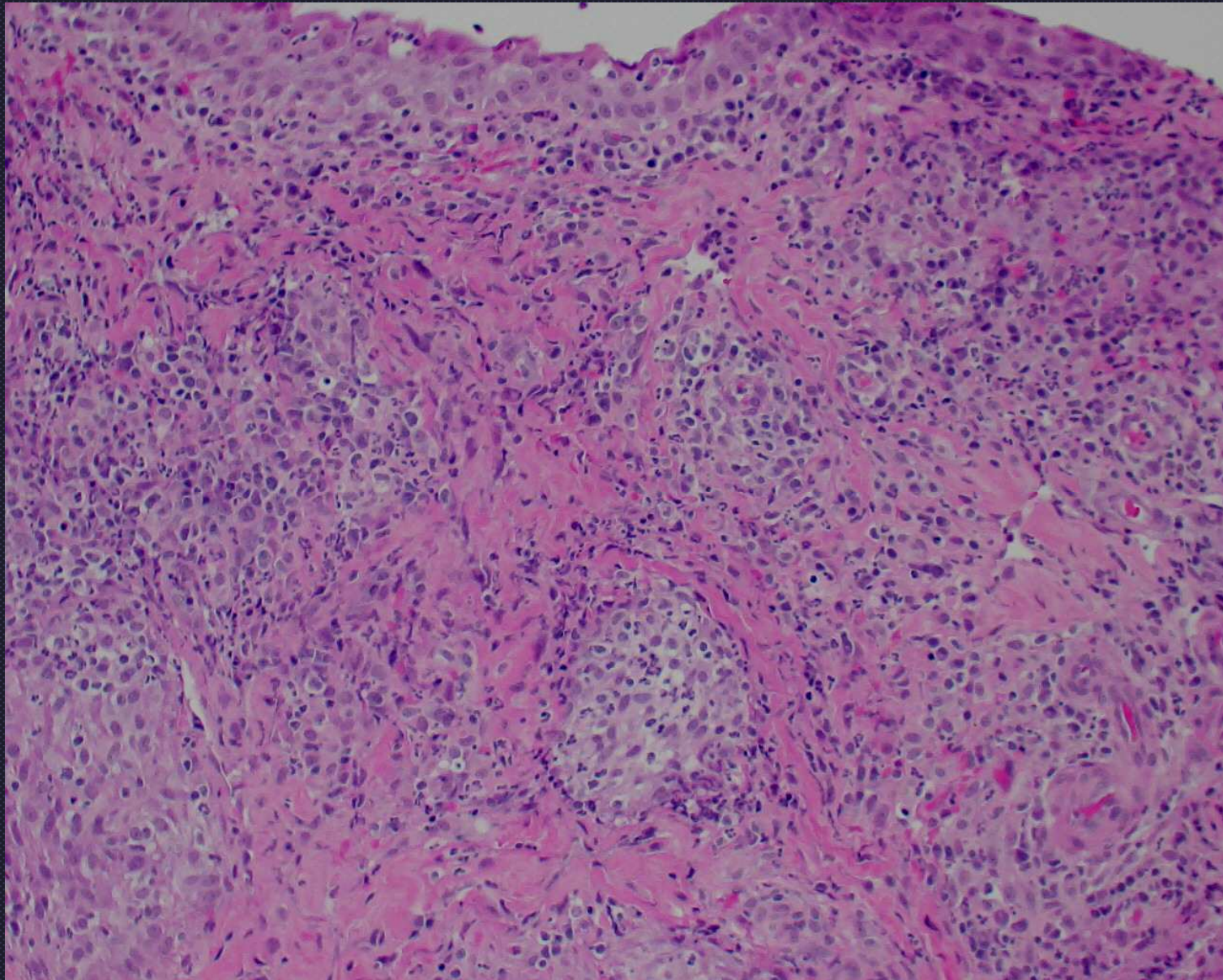

Juvenile cellulitis- look for granulomas in the upper dermis





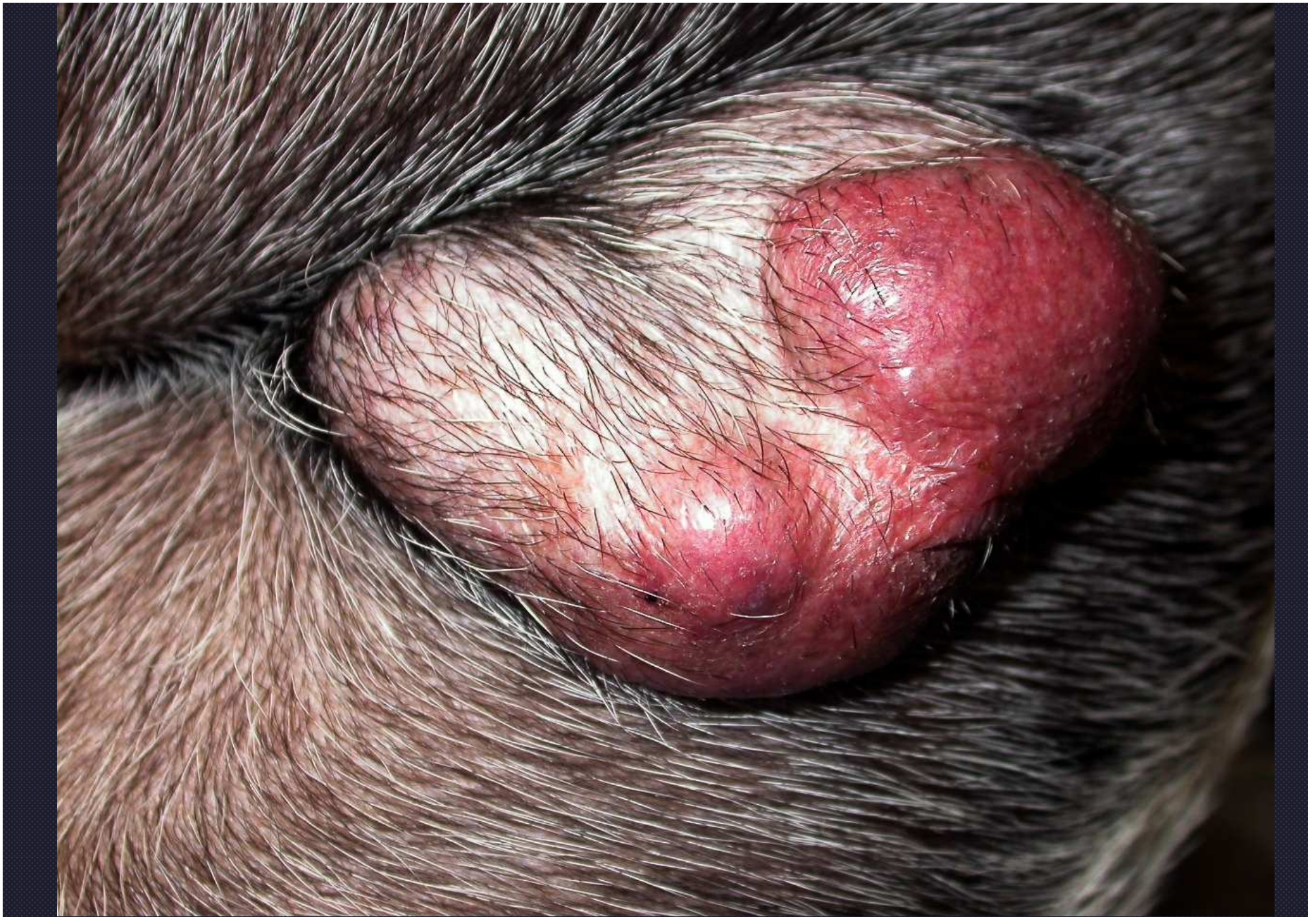

Cutaneous reactive histiocytosis