Congenital follicular
parakeratosis
2 yr old lab

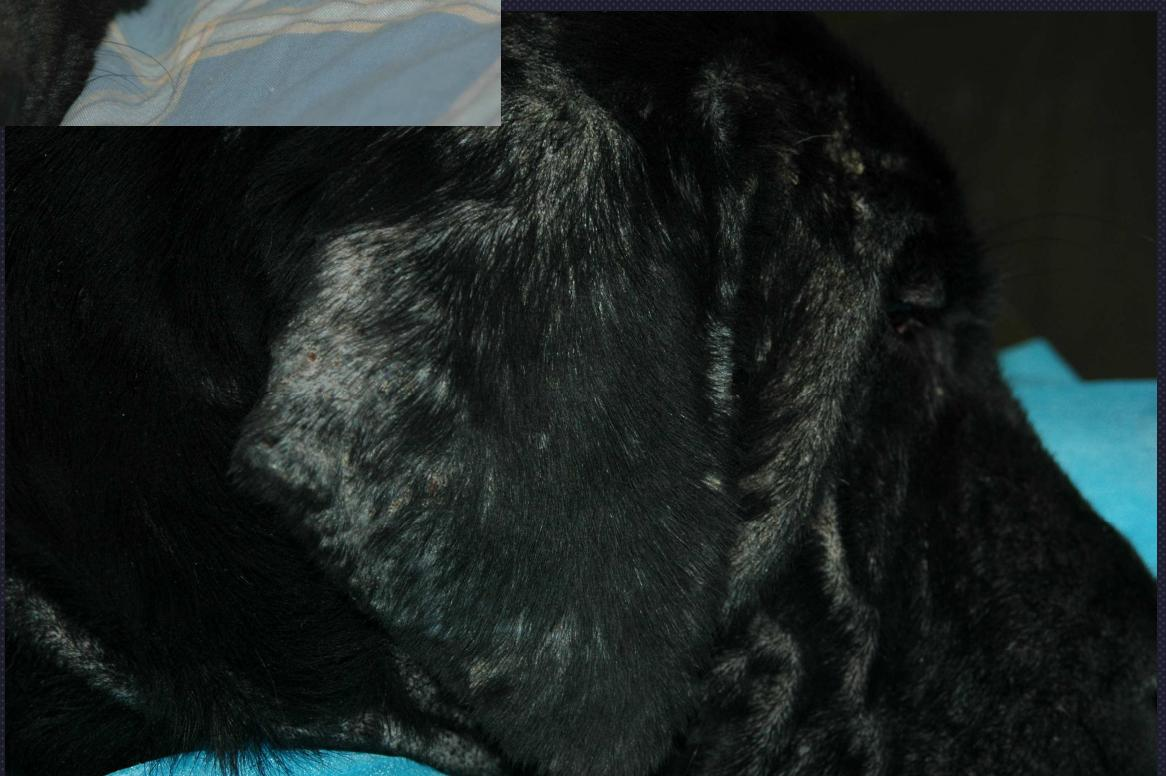

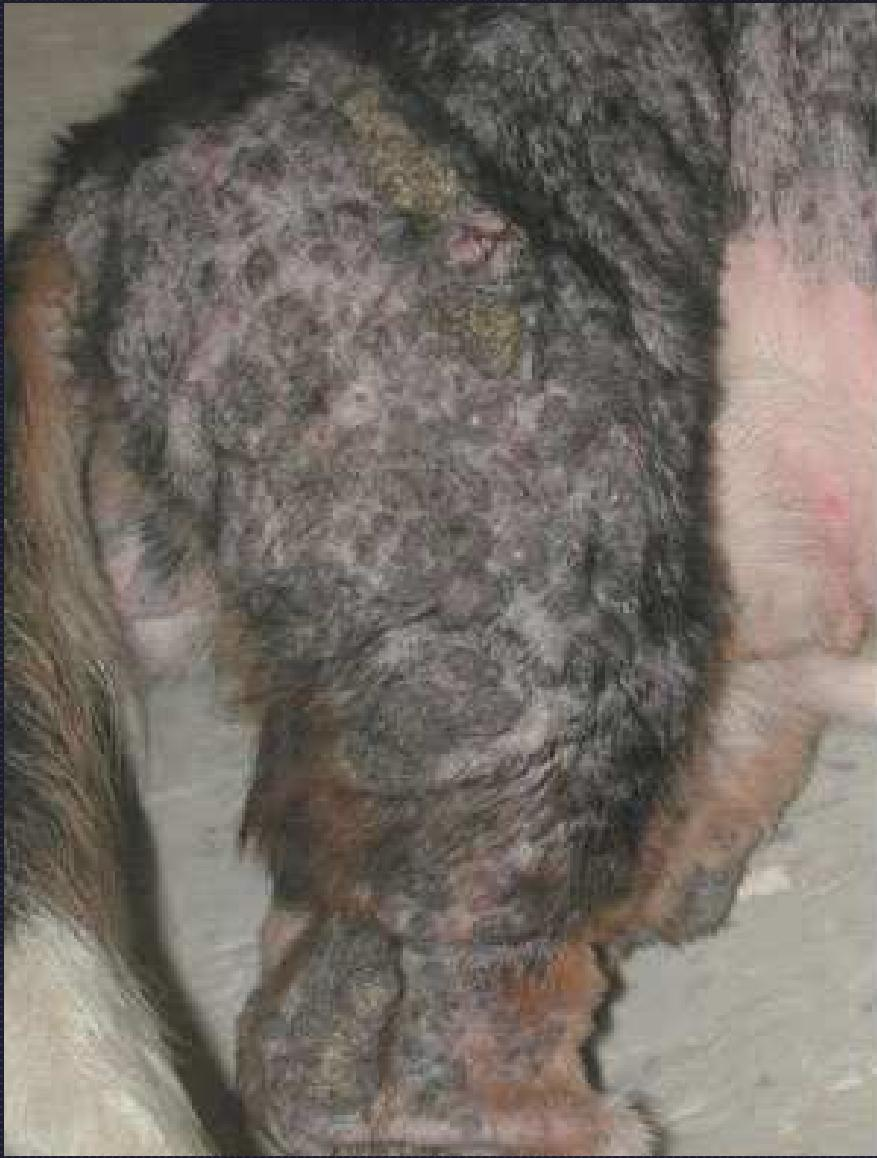

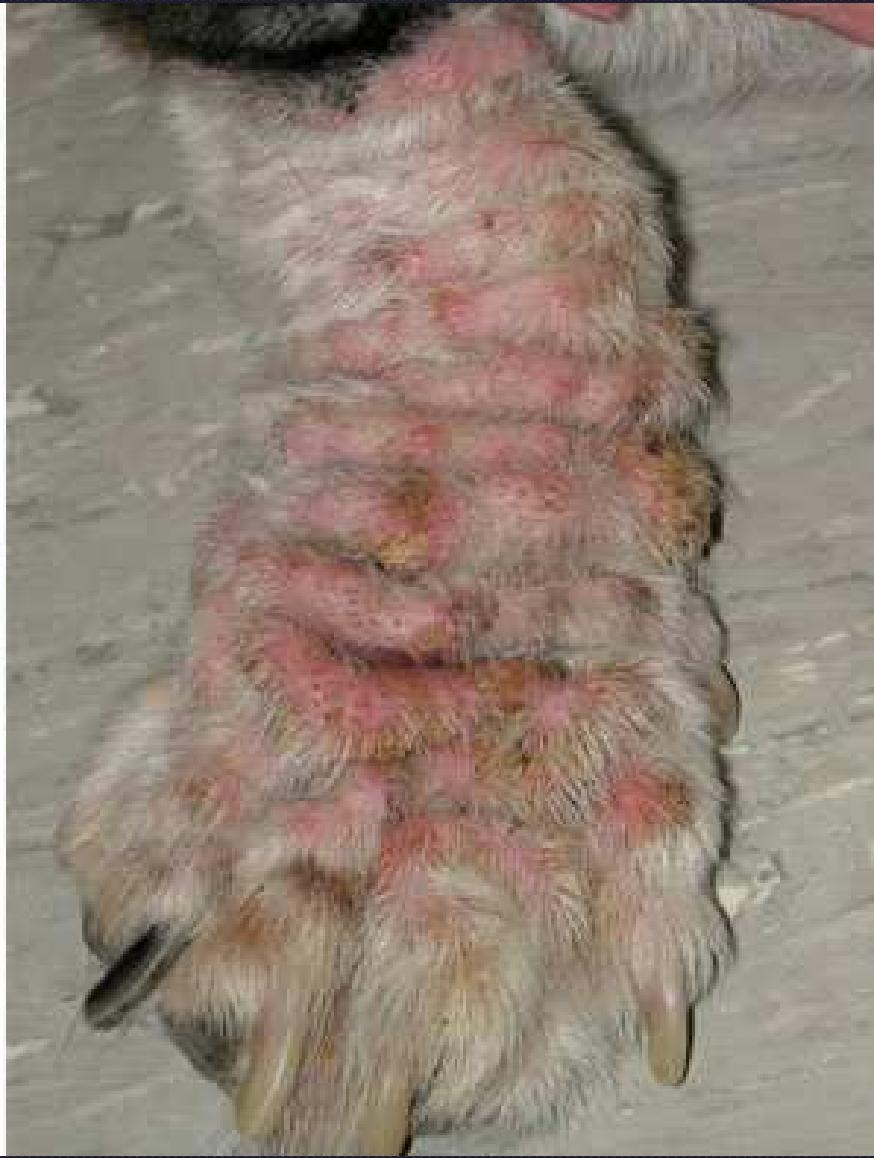

Congenital follicular parakeratosis
Basset hound



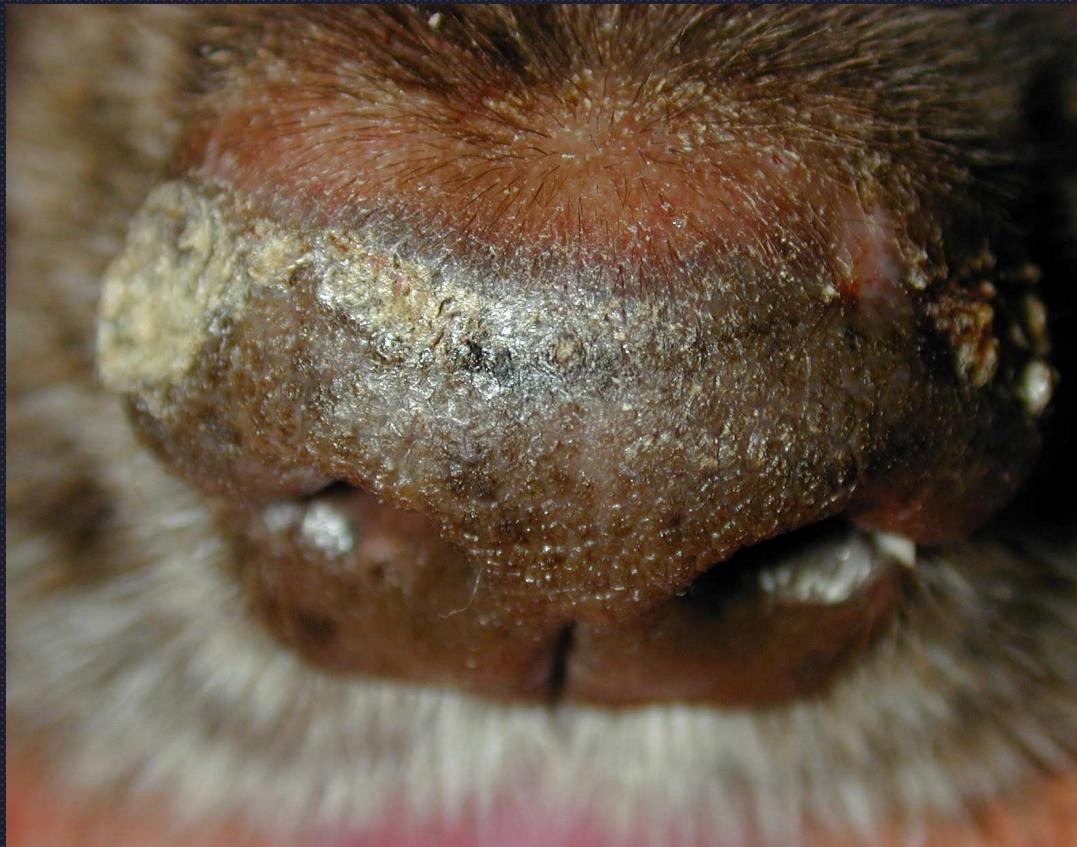

Hereditary nasal hyperkeratosis of Lab retriever



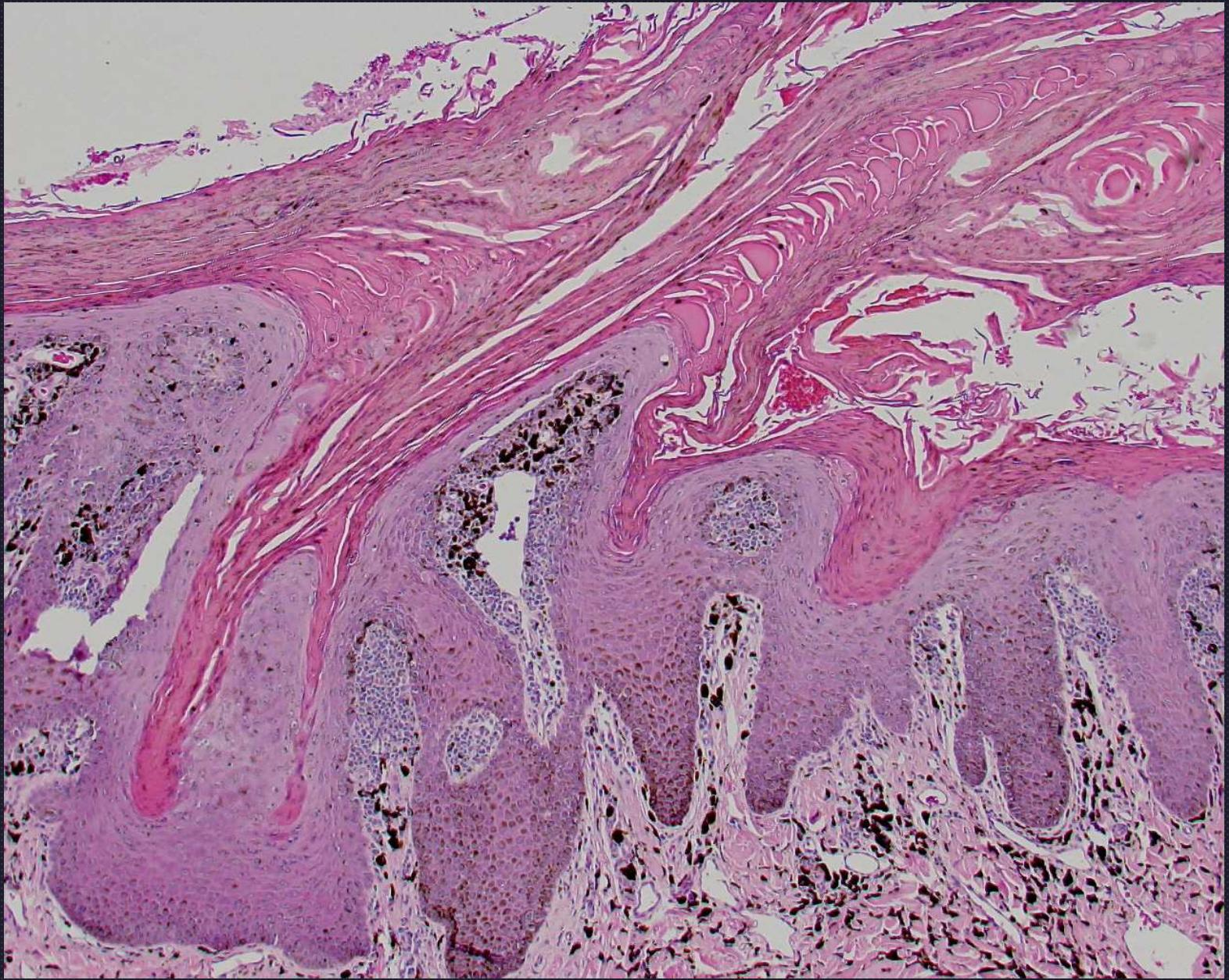

Hereditary nasal parakeratosis of the Lab retriever



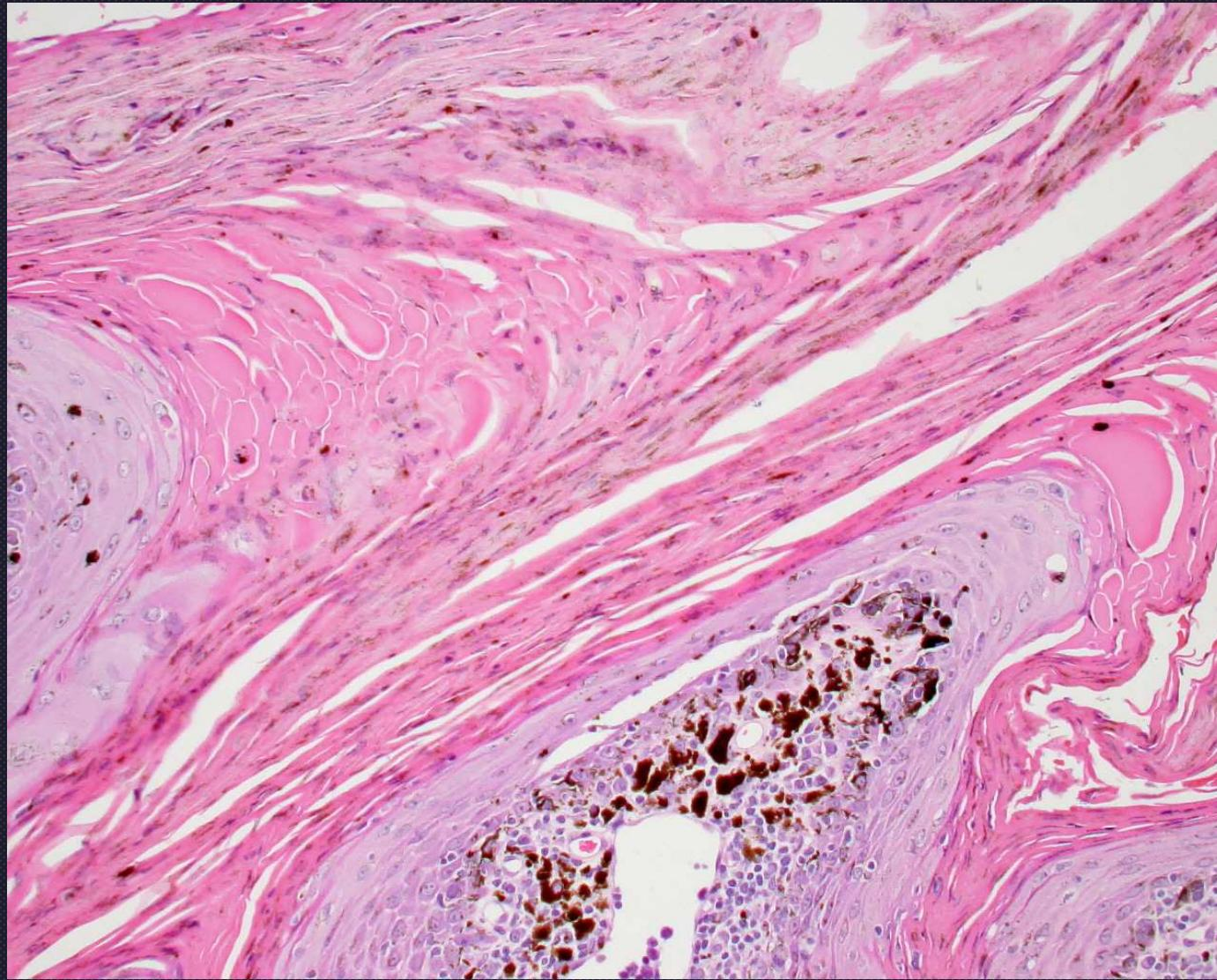

Hereditary nasal parakeratosis of the Lab retriever
Note the serum lakes in stratum corneum