Know the Pitfalls

- Superficial trauma + malassezia/bacterial infection
 - Patchy parakeratosis
- PF in bx without acantholytic cells
 - Look for large pustules/crusts
- Superficial erythema multiforme (rare)
 - Look for individually necrotic keratinocytes



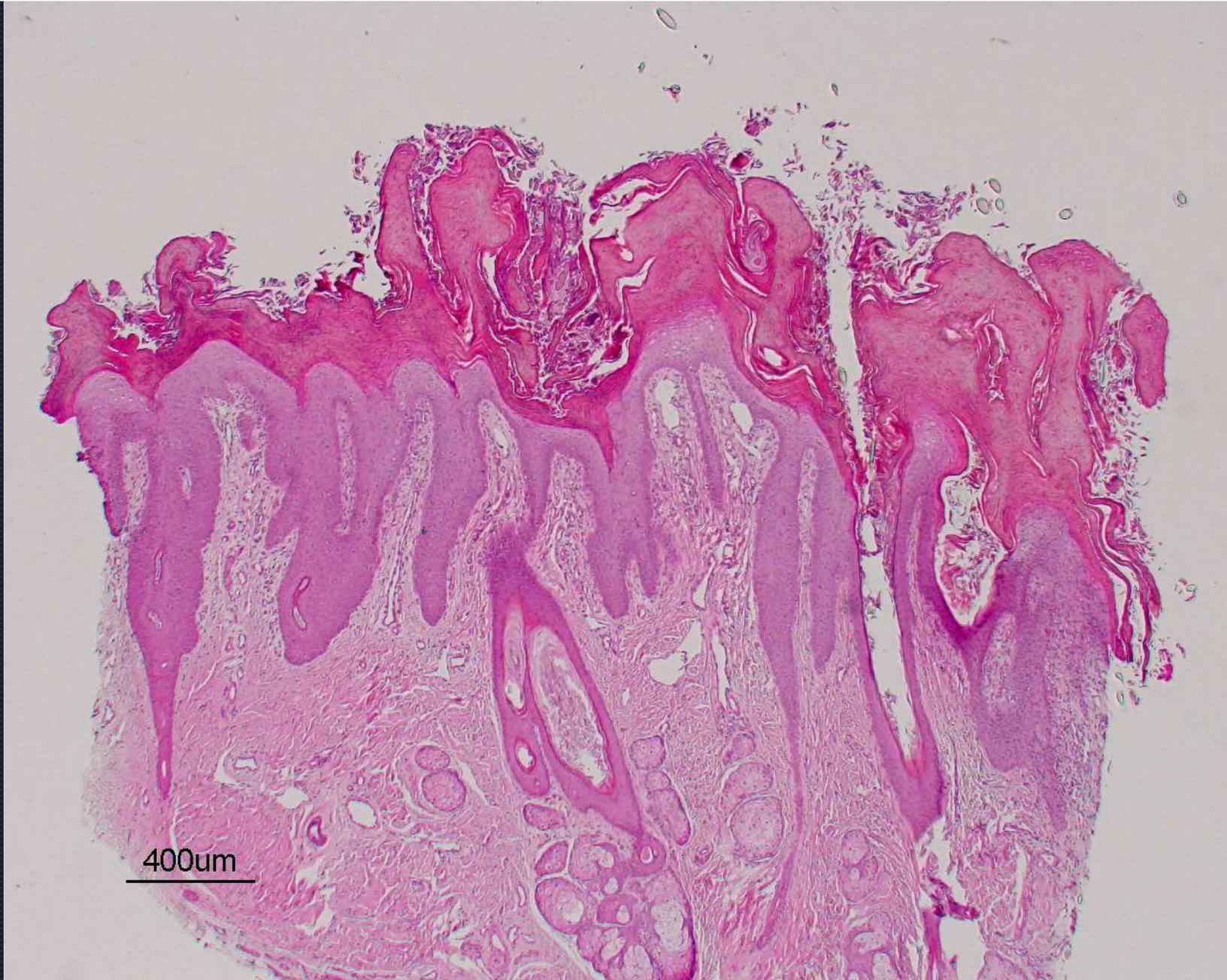

Lethal acrodermatitis



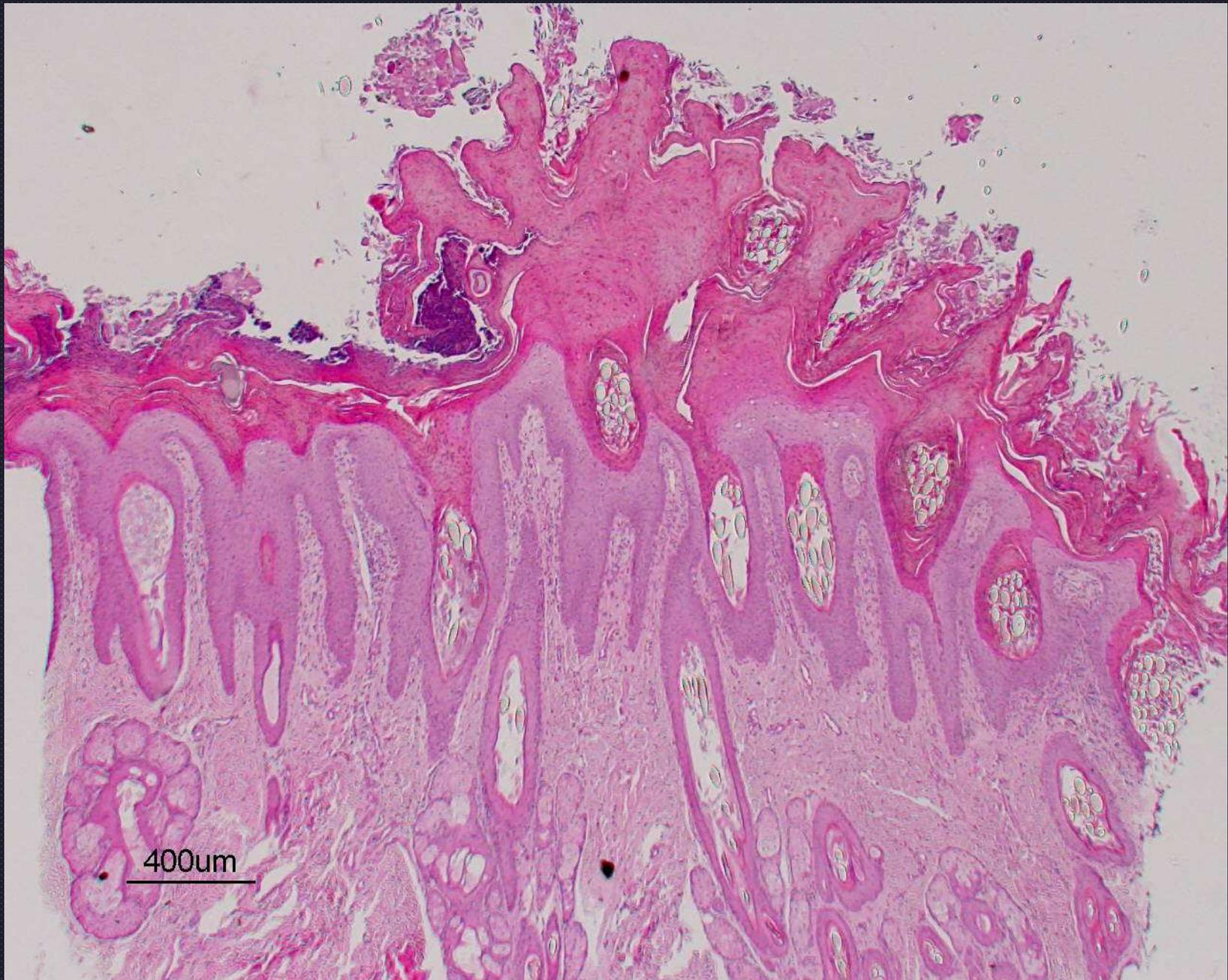

Lethal acrodermatitis



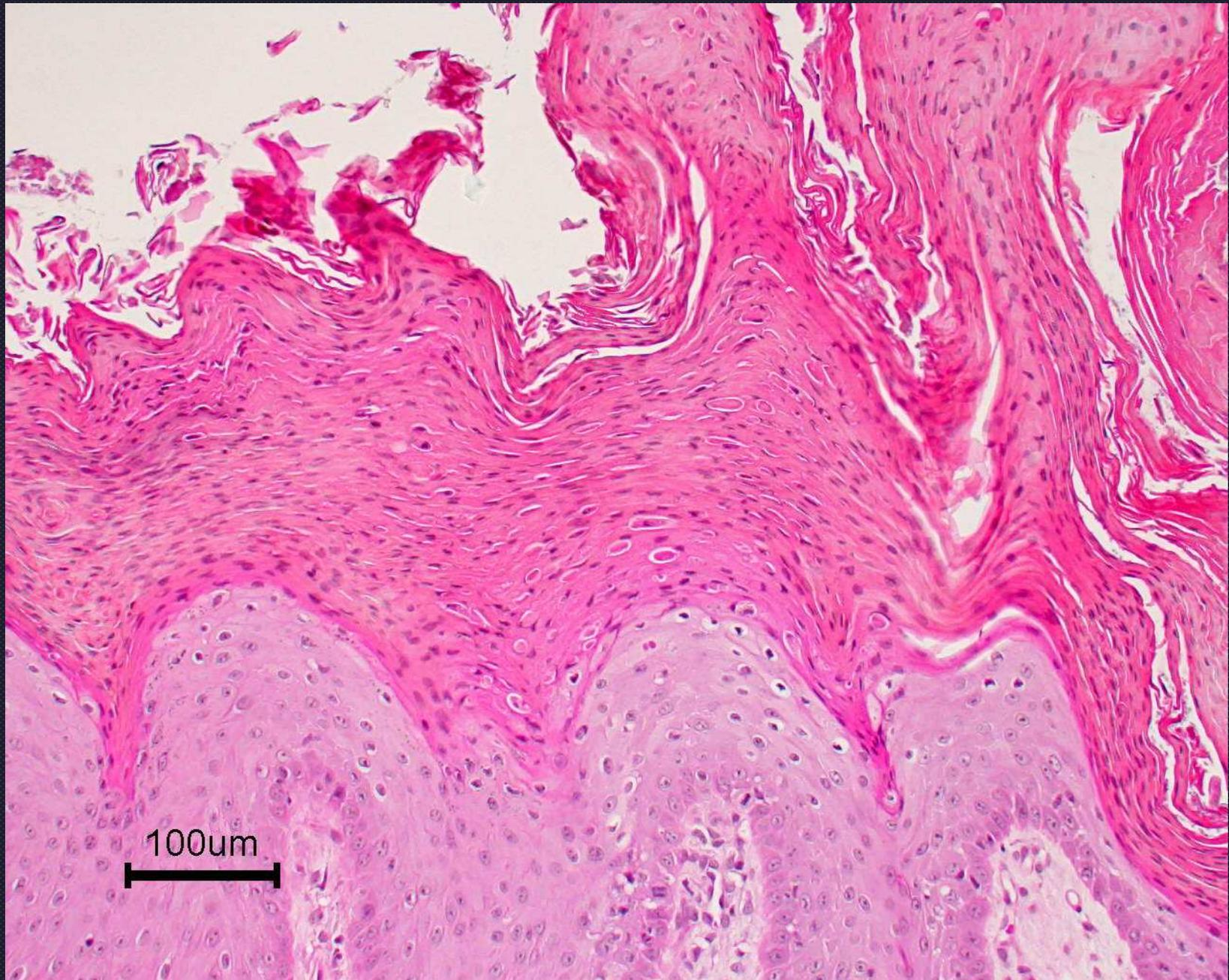

100um

Lethal acrodermatitis



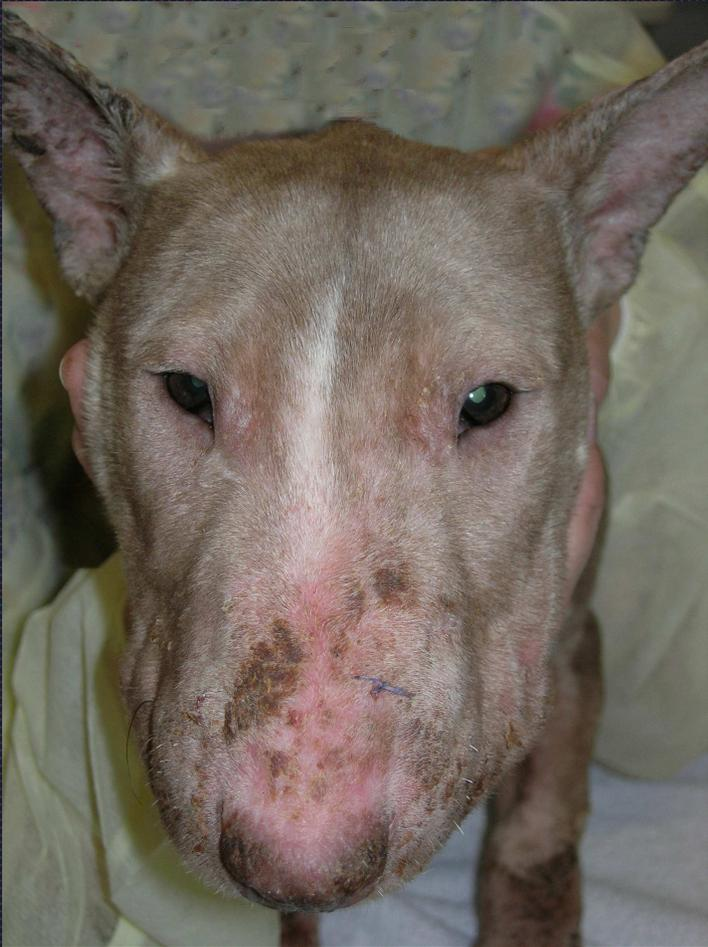

Lethal acrodermatitis of Bull terriers

