

# SEXUAL ABUSE

JODIE GERDIN DVM DACVP AUSTRALIA 2018

### **OVERVIEW**

- Terminology & types of animal sexual abuse (ASA)
- Examination protocol
- DNA & trace evidence collection
- Spectrum of lesions

# **TERMINOLOGY**

- **Bestiality:** Physical contact with an animal, from which the person experiences sexual pleasure
  - The term used in most U.S. laws
- Zoophilia: Sexual preference for/attraction to animals
  - Used by many people who sexually abuse animals
- Animal sexual abuse (ASA): Abuse in which an animal is involved in a sex act with a person
  - New, more encompassing term

# ANIMAL SEXUAL ABUSE (ASA)

- 3 categories
  - Opportunistic / Experimental
    - No available human sexual partners
    - OR "Just curious"



- Perpetrator is preferentially sexually attracted to, & often emotionally attached to, an animal or species
- Sadistic
  - Perpetrator derives pleasure from sexually injuring an animal (includes "crush videos")



### CRUSH VIDEOS

- A fetish in which one is sexually aroused when someone crushes objects with their body
  - Body often the foot, including barefoot, high-heels, sandals, etc.
  - Object food, insects, snails ("Soft Crush") or reptiles, birds, mammals ("Hard Crush")
- It is illegal in the U.S. to own, sell/distribute, or produce videos featuring a person or animal trampling or crushing a smaller animal to death

(Animal Crush Video Prohibition Act of 2010)

### ANIMAL SEXUAL ABUSE

- #1 problem is identifying cases of abuse
  - Animal sexual abuse can result in no or minor physical injuries to either party
  - Animals cannot report abuse themselves
  - Offenders are unlikely to report their abuse
  - Most cases witnessed or caught on video

Florida man arrested for abusing family dog more than 100 times (roommate turned him in)



### WHAT IS ANIMAL SEXUAL ABUSE?

- Vaginal, anal, or oral fondling or penetration of...
  - animal w/ human hands, mouth, genitals, or object
  - human by an animal's mouth or genitals
- Mutilation of an animal's genitals
- Killing or injuring an animal for sexual gratification
  - Chickens- Cloaca penetration by a human male is fatal; terminal convulsions

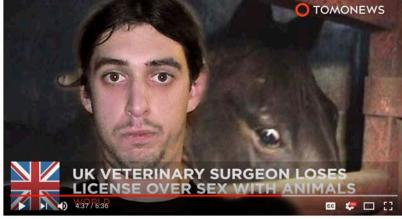

# ASA STATISTICS

- Any animal may be sexually abused, however dogs & horses are the most common species in the US
- Male perpetrators are more common
- Munro 2001: 6% incidence
  - 28 ASA / 448 animal cruelty cases— UK small animal vets
- 75% dogs; 14 female & 7 male
  - 2 dogs died as a result of the injuries
- 18% cats: 3 female, 1 male, 1 unk
  - 1 cat died as a result of the injuries
- 2 species not identified
  - unknown if survived or died



# ANIMAL SEXUAL ABUSE: GOALS

#### 1. Collect trace evidence

- Same procedure every time, regardless of whether there are visible lesions /evidence
  - Absence of findings could the innocent

# 2. Document lesions (if any)

- Careful internal & external exam
- WARNING: Health risks to investigators
  - Wear powder free gloves
    - Don't contaminate swabs with your DNA!
    - Don't come into contact with human fluids!

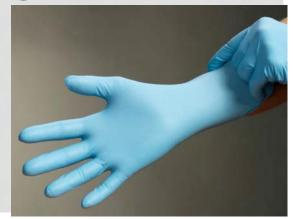

External Exam: Well lit room

**Comb** for foreign material

External Exam: UV / Blacklight (ALS)

DNA swabs:

Genitals, Rectum & Oral cavity

Tox samples & urine (free catch if alive)

Rectal, +/Vaginal
Wash

**Necropsy:** 

- Whole body
- Focusing on pelvis, tail, & os penis
  - Proximal caudal vertebral Fx ("pulled tail")
  - Foreign Bodies- rectal & vaginal
  - •Os penis Fx

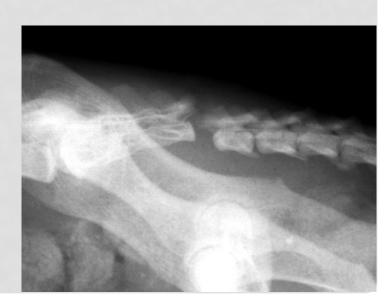

External Exam: Well lit room

**Comb** for foreign material

External Exam: UV / Blacklight (ALS)

DNA swabs:

Genitals, Rectum & Oral cavity

Tox samples & urine (free catch if alive)

Rectal, +/Vaginal
Wash

**Necropsy:** 

# ASA: EXTERNAL EXAM

- Carefully examine haircoat in a well-lit room
  - Foreign hairs, stains, dried or moist material
- Check the nails for fibers / tissue
  - If found, collect the entire nail (cut @ base of P3) & pack in a paper envelope
  - +/- Swab for DNA
- Comb fur around genitals; use white paper to catch any loosened hair or material

# ASA: EXTERNAL EXAM

- Check: external genitalia, perineum, rectum
  - Use clock face to describe lesions of orifices
- Beware of artifacts
  - Flaccid anal sphincter > mild to moderate dilation
  - Abdominal bloating >
    rectal prolapse

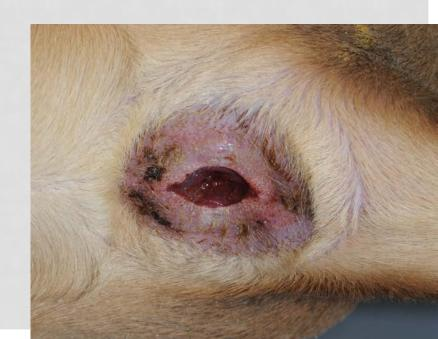

External Exam: Well lit room

**Comb** for foreign material

External Exam: UV / Blacklight (ALS)

**DNA swabs:** Genitals, Rectum

enitals, Rectun

& Oral cavity

Tox samples & urine (free catch if alive)

Rectal, +/Vaginal
Wash

**Necropsy:** 

# ASA: EXTERNAL EXAM -ALS

- Alternative light source (ALS) in a dark room
  - Woods lamp OK but commercial ALS are better
  - Things that fluoresce:
    - Biological fluids
    - Skin cells (inc. animal's own dander)
    - Fibers (including lint)





# ASA: EXTERNAL EXAM -ALS

#### Semen

- Characteristic shiny appearance & tends to flake
- May have yellowish color under UV light
- May appear as smears, streaks, or splash marks
- Moist or recently dried semen may not fluoresce

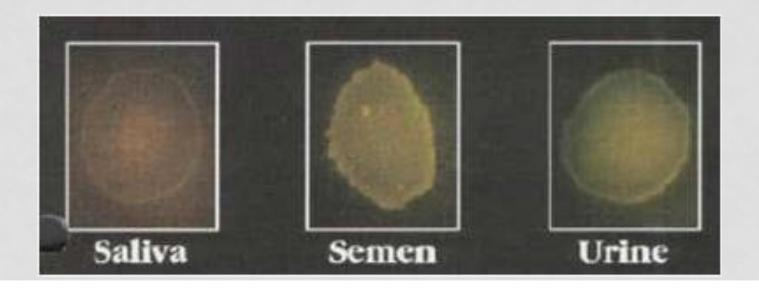

External Exam: Well lit room

**Comb** for foreign material

External Exam: UV / Blacklight (ALS)

#### **DNA swabs:**

Genitals, Rectum & Oral cavity

Tox samples & urine (free catch if alive)

Rectal, +/Vaginal
Wash

#### **Necropsy:**

# DNA EVIDENCE: PURPOSE

- Used to ID the people & animals involved
- Shows the material present
  - Ex: Sperm or not
- Shows the type of contact
  - Ex: "Sperm in vagina"
  - Semen can ID a suspect via DNA
- Prone to contamination by foreign DNA
  - Change gloves frequently, & whenever crosscontamination may have occurred
    - i.e., another source of DNA is touched

# DNA EVIDENCE: WHAT TO SWAB

- Oral cavity
  - Between the gingiva & cheeks, & Under the tongue
- Vestibule/ Vagina OR Penis inc. bulbus glandis
  - Swab with at 1dry & 1 moistened swab
  - Use speculum for female to decrease victim "contaminate" DNA
- Perineum
- Rectum
- Document substances introduced for exam (i.e, lube)

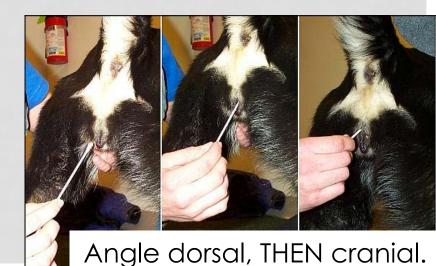

# DNA EVIDENCE: HOW TO SWAB

- Sterile swabs, individually packaged
- If target is wet/moist (ex: mucosa) → dry swab
- Target is dry (ex: haircoat) → moist swab
  - Wet with sterile saline
- Air dry swab 15min out of sun light
- Package each swab
   separately in sterile
   paper sleeves
  - Label w/ anatomic site



# WHEN THERE'S NO SPERM...

- NO semen recovered does NOT mean that ASA did NOT occur.
- Semen may NOT be recovered due to:
  - Condom used
  - Ejaculation elsewhere
  - No ejaculation
  - Aspermia/ Azospermia
  - Object (non-penile) penetration
  - Sperm was removed or washed away
  - Improper collection technique
  - >72 hr (people) between assault & exam
    - Less chance of recovery biologics degrade

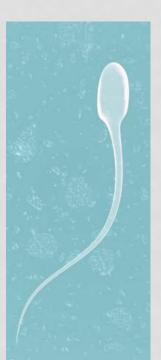

External Exam: Well lit room

**Comb** for foreign material

External Exam: UV / Blacklight (ALS)

DNA swabs:

Genitals, Rectum & Oral cavity

Tox samples & urine (free catch if alive)

Rectal, +/Vaginal
Wash

**Necropsy:** 

# TOXICOLOGY & WASHES

# Toxicology

- Post-Mortem: Tox blood & tissue including urine
- Live: Free catch urine (washes out evidence) & blood

# **Rectal & Vaginal Washes**

- Using a syringe & urinary catheter, infuse sterile saline into the vagina→ aspirate → re-infuse & aspirate 2-3x
- Place wash fluid in Red top tube
- Submit to forensic lab for analysis
  - #1- microscopic exam for sperm

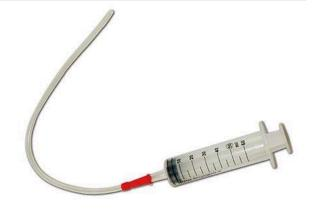

Test	Human Semen	Canine Semen
Hemotoxylin & Eosin	Post-acrosomal region dark purple. Acrosomal cap pale purple. Clear line of demarcation between the two.	Post-acrosomal region pale purple. Acrosomal cap pale purple fading to colorless at the tip.
Christmas tree stain (Nuclear fast red & Picroindigo-carmine)	Post-acrosomal region dark red	Post-acrosomal region red, with a colorless band between it & acrosomal cap.  Acrosomal cap pale red.
Size & shape	Head size 4.6 X 2.6 um	Head size 7X4 um
Acid phosphatase (Screening test; H-Prostate fluid)	+POS	- Neg
Anti-p30 (Confirmatory test; H-Prostate fluid)	+POS	- Neg

External Exam: Well lit room

**Comb** for foreign material

External Exam: UV / Blacklight (ALS)

**DNA swabs:** Genitals, Rectum

& Oral cavity

Tox samples & urine (free catch if alive)

Rectal, +/Vaginal
Wash

**Necropsy:** 

# **ASA: NX EXAM**

- Examine abdomen: Distal colon & repro tract
- Remove repro tract en bloc & examine
- Types of injuries reported (Munro 2001):
  - Vaginal & ano-rectal injuries
    - Penile & non-penile penetration
  - Perianal injury
  - Genital trauma

# MUNRO & THRUSFIELD 2001

- The types & range of severity of canine & feline injuries were similar to human adult & pediatric sexual assault
  - Recurrent or refractory vaginitis
  - Uterine tears, Cervical scarring
  - Intrauterine, intra-cervical, and vaginal foreign bodies
  - Vaginal trauma & hemorrhage
  - Uterine hemorrhage
  - Knife wounds in the vagina
  - Penetrating wounds around the anus, vulva, or perineal area
  - Necrotic anal mucosa
  - Anal dilation & tears
  - · Ligature around genitalia (DIY Castration)

# **SUMMARY**

- Though uncommon, animal sexual abuse does occur
   & physical injury, including fatalities, happen
- WEAR GLOVES to prevent DNA contamination & transmission of infectious (human) diseases
- Procedure
  - Radiographs
  - External exam- daylight
  - Exam-blacklight/ ALS
  - Comb the fur around the genitalia & perineum
  - Collect oral, genital, & rectal DNA swabs
  - Samples for toxicology & urine
  - Vaginal/ rectal washes
  - Necropsy / internal exam

### REFERENCES

- Bradley N, Rasile K. Recognition & Management of Animal Sexual Abuse. Clinician's brief. April 2014:73–75.
- Earls CM and Lalumiere ML. A Case Study of Preferential Bestiality (Zoophilia). Sexual Abuse: A Journal of Research and Treatment, 2002 vol. 14 (1) pp. 83-88.
- Munro HM, Thrusfield MV. Battered pets: sexual abuse. J Small Anim Pract. 2001;42(7):333–337.
- Munro R, and Munro H. (2008). Animal Abuse and Unlawful Killing: Forensic Veterinary Pathology. London: Elsevier.
- Schudel D. Screening for canine spermatozoa. Sci Justice. 2001 Apr-Jun;41(2):117-9.
- Stern AW, Smith-Blackmore M. Veterinary Forensic Pathology of Animal Sexual Abuse. Vet Path 2016. 53(5): 1057-1066.