

## ASVP DIAGNOSTIC EXERCISE NO. 34

**Cathy Shilton**

Berrimah Veterinary Laboratories, NT

### **History:**

Severe respiratory disease causing death in 44/320 young (1½ - 3y.o.) buffalo on a farm in NT. Mortalities were highest during the first few days and tapered thereafter. Early cases (fig.1) either found dead or showing severe respiratory signs and copious watery/foamy nasal discharge.



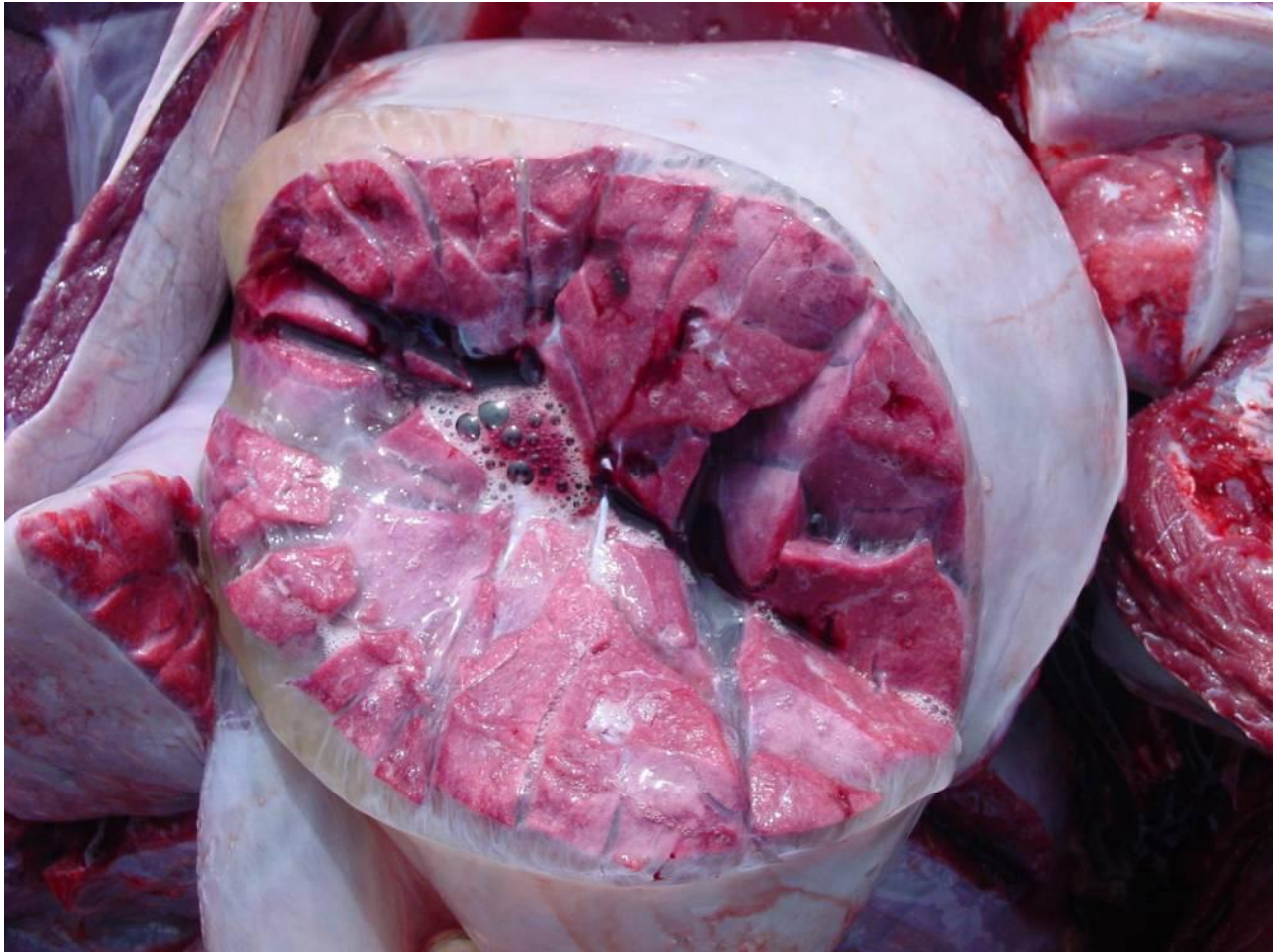

1. Description
2. Morphological diagnosis
3. Most likely cause
4. Suggest steps for further management of the case

As with previous exercises, I will circulate a description and discussion of this case in a couple of weeks, via the Members login pages of the ASVP website <http://www.asvp.asn.au/>

Please advise me at [roger-kelly@aapt.net.au](mailto:roger-kelly@aapt.net.au) if you have any discussion about this case.